



THE UNIVERSITY *of* EDINBURGH

## Edinburgh Research Explorer

### Assessment of beta-amyloid deposits in human brain: a study of the BrainNet Europe Consortium

**Citation for published version:**

Alafuzoff, I, Thal, DR, Arzberger, T, Bogdanovic, N, Al-Sarraj, S, Bodi, I, Boluda, S, Bugiani, O, Duyckaerts, C, Gelpi, E, Gentleman, S, Giaccone, G, Graeber, M, Hortobagyi, T, Hoeflberger, R, Ince, P, Ironside, JW, Kavantzias, N, King, A, Korkolopoulou, P, Kovacs, GG, Meyronet, D, Monoranu, C, Nilsson, T, Parchi, P, Patsouris, E, Pikkarainen, M, Revesz, T, Rozemuller, A, Seilhean, D, Schulz-Schaeffer, W, Streichenberger, N, Wharton, SB & Kretschmar, H 2009, 'Assessment of beta-amyloid deposits in human brain: a study of the BrainNet Europe Consortium', *Acta Neuropathologica*, vol. 117, no. 3, pp. 309-320.  
<https://doi.org/10.1007/s00401-009-0485-4>

**Digital Object Identifier (DOI):**

[10.1007/s00401-009-0485-4](https://doi.org/10.1007/s00401-009-0485-4)

**Link:**

[Link to publication record in Edinburgh Research Explorer](#)

**Document Version:**

Publisher's PDF, also known as Version of record

**Published In:**

Acta Neuropathologica

**Publisher Rights Statement:**

Copyright © Springer-Verlag 2009. Open access article

**General rights**

Copyright for the publications made accessible via the Edinburgh Research Explorer is retained by the author(s) and / or other copyright owners and it is a condition of accessing these publications that users recognise and abide by the legal requirements associated with these rights.

**Take down policy**

The University of Edinburgh has made every reasonable effort to ensure that Edinburgh Research Explorer content complies with UK legislation. If you believe that the public display of this file breaches copyright please contact [openaccess@ed.ac.uk](mailto:openaccess@ed.ac.uk) providing details, and we will remove access to the work immediately and investigate your claim.



## Assessment of $\beta$ -amyloid deposits in human brain: a study of the BrainNet Europe Consortium

Irina Alafuzoff · Dietmar R. Thal · Thomas Arzberger · Nenad Bogdanovic · Safa Al-Sarraj · Istvan Bodi · Susan Boluda · Orso Bugiani · Charles Duyckaerts · Ellen Gelpi · Stephen Gentleman · Giorgio Giaccone · Manuel Graeber · Tibor Hortobagyi · Romana Höftberger · Paul Ince · James W. Ironside · Nikolaos Kavantzias · Andrew King · Penelope Korkolopoulou · Gábor G. Kovács · David Meyronet · Camelia Monoranu · Tatjana Nilsson · Piero Parchi · Efstratios Patsouris · Maria Pikkarainen · Tamas Revesz · Annemieke Rozemuller · Danielle Seilhean · Walter Schulz-Schaeffer · Nathalie Streichenberger · Stephen B. Wharton · Hans Kretzschmar

Received: 26 November 2008 / Revised: 16 January 2009 / Accepted: 17 January 2009 / Published online: 1 February 2009  
© Springer-Verlag 2009

**Abstract**  $\beta$ -Amyloid ( $A\beta$ ) related pathology shows a range of lesions which differ both qualitatively and quantitatively. Pathologists, to date, mainly focused on the assessment of both of these aspects but attempts to correlate the findings with clinical phenotypes are not convincing. It has been recently proposed in the same way as  $\tau$  and  $\alpha$  synuclein related lesions, also  $A\beta$  related pathology may follow a temporal evolution, i.e. distinct phases, characterized by a step-wise involvement of different brain-regions. Twenty-

six independent observers reached an 81% absolute agreement while assessing the phase of  $A\beta$ , i.e. phase 1 = deposition of  $A\beta$  exclusively in neocortex, phase 2 = additionally in allocortex, phase 3 = additionally in diencephalon, phase 4 = additionally in brainstem, and phase 5 = additionally in cerebellum. These high agreement rates were reached when at least six brain regions were evaluated. Likewise, a high agreement (93%) was reached while assessing the absence/presence of cerebral amyloid

A. Rozemuller  
Netherlands Brain Bank,  
Amsterdam, The Netherlands

N. Kavantzias · P. Korkolopoulou · E. Patsouris  
Department of Pathology,  
National and Capodistrian University of Athens,  
Athens, Greece

S. Boluda · E. Gelpi  
Institut de Neuropatologia,  
Universitat de Barcelona, Barcelona, Spain

P. Parchi  
Dipartimento di Scienze Neurologiche,  
Università di Bologna, Bologna, Italy

J. W. Ironside  
Department of Pathology,  
Western General Hospital,  
University of Edinburgh, Edinburgh, UK

W. Schulz-Schaeffer  
Georg-August-Universitaet Goettingen,  
Göttingen, Germany

N. Bogdanovic · T. Nilsson  
Department of Neurobiology,  
Care Sciences and Society, Division of Clinical Geriatrics,  
Karolinska Institutet, Huddinge, Sweden

I. Alafuzoff (✉) · M. Pikkarainen  
Department of Clinical Medicine,  
Section of Neuropathology, Unit of Neurology,  
Kuopio University, PO Box 1627, 70211 Kuopio, Finland  
e-mail: irina.alafuzoff@uku.fi  
URL: <http://www.brainnet-europe.org/>

I. Alafuzoff  
Department of Genetics and Pathology,  
Rudbeck Laboratory, Uppsala University, Uppsala, Sweden

S. Gentleman  
Department of Neuropathology,  
Imperial College, London, UK

S. Al-Sarraj · I. Bodi · T. Hortobagyi · A. King  
Department of Clinical Neuropathology,  
London Institute of Psychiatry, London, UK

T. Revesz  
Queen Square Brain Bank,  
UCL Institute of Neurology, London, UK

M. Graeber  
The Athenaeum, Pall Mall, London, UK

D. Meyronet · N. Streichenberger  
Université Lyon 1 faculté de médecine Laennec,  
Centre de Neuropathologie et Pathologie Est. Bron Lyon,  
Hospices Civils de Lyon, Université de Lyon, Lyon, France

angiopathy (CAA) and the type of CAA (74%) while examining the six brain regions. Of note, most of observers failed to detect capillary CAA when it was only mild and focal and thus instead of type 1, type 2 CAA was diagnosed. In conclusion, a reliable assessment of A $\beta$  phase and presence/absence of CAA was achieved by a total of 26 observers who examined a standardized set of blocks taken from only six anatomical regions, applying commercially available reagents and by assessing them as instructed. Thus, one may consider rating of A $\beta$ -phases as a diagnostic tool while analyzing subjects with suspected Alzheimer's disease (AD). Because most of these blocks are currently routinely sampled by the majority of laboratories, assessment of the A $\beta$  phase in AD is feasible even in large scale retrospective studies.

## Introduction

In 1984, Glenner and Wong purified and characterized a novel amyloid protein and in the same year they reported that patients with both Alzheimer's disease (AD) and Down's syndrome display this unique cerebrovascular amyloid fibril protein that has been called  $\beta$ -amyloid (A $\beta$ ) protein [11, 12]. Later it became evident that the native precursor of this A $\beta$  protein was a membrane associated protein [27]. Subsequently, numerous studies have examined postmortem brains and evaluated the A $\beta$  seen in the

parenchyma or vessel walls. Most often postmortem brain material obtained from aged or demented subjects suffering from clinically presumed AD has been investigated by applying immunohistochemical (IHC) methodology.

It has generally been considered sufficient to verify the existence of A $\beta$ -immunoreactive (IR) aggregates in the parenchyma in only one or at the most few brain regions. When evaluating the severity of A $\beta$  deposition in relation to clinical symptoms or the influence of various risk factors on the propensity towards A $\beta$ -IR aggregation investigators have assessed the type of A $\beta$  aggregates, i.e. diffuse versus dense, the number of aggregates or the extent of deposits by means of morphometry [3, 4, 17, 19]. One common finding in aged subjects is the presence of A $\beta$  deposition in vessel walls, i.e. cerebral amyloid angiopathy (CAA) [25] and this is also generally assessed during a neuropathological examination, particularly in subjects with haemorrhages [31]. In 2002, CAA was divided into two types: type 1—CAA is observed in capillaries with or without CAA in arteries and veins and type 2—CAA is detected in arteries and veins [28]. Interestingly, it has been claimed recently that in particular capillary CAA (type 1), is of significance for cognitive impairment probably by causing alterations in the cerebral blood flow as seen in mouse models for CAA and AD [7, 14, 30].

The assessment of A $\beta$  in the parenchyma and in the vessel walls has thus become a part of the routine procedure while handling brains obtained from aged and particularly demented subjects. In 2008, a large inter-laboratory study reported that the agreement was poor while assessing the type (diffuse vs. dense) or the number of IHC detectable A $\beta$  aggregates and the type of CAA, but instead good results could be achieved by applying a dichotomized strategy, i.e. assessment of the presence or absence of A $\beta$ -IR deposits or CAA [6]. The most disturbing factor was that the above results were not significantly altered even when the same antibody provided good IHC staining [6]. The conclusion was that a more reliable and reproducible method is needed for the assessment of the severity of A $\beta$  deposition and the type of CAA in inter-laboratory setting.

In 2002, Thal and colleagues reported that while analyzing 51 postmortem brains, a distinct pattern of involvement of brain regions with A $\beta$  aggregates could be observed [29]. The regional involvement was divided into five phases, i.e. deposition of A $\beta$  detected exclusively in neocortex was called phase 1, if additionally in allocortex it was phase 2, if also in diencephalon and striatum it was phase 3, if also in brainstem it was phase 4 and finally if also in cerebellum it was termed as phase 5. This stepwise involvement was considered to be typical for AD [29].

It was considered that in comparison to the assessment of the type or the density of A $\beta$ -IR lesions, this kind of dichotomized analysis of A $\beta$ -IR in various regions might

---

O. Bugiani · G. Giaccone  
Fondazione Istituto Neurologico Carlo Besta,  
Milan, Italy

T. Arzberger · H. Kretschmar  
Centre for Neuropathology and Prion Research,  
Ludwig-Maximilians-University, Munich, Germany

C. Duyckaerts · D. Seilhean  
Laboratoire Escourrolle, Assistance Publique des Hôpitaux  
de Paris, Université Pierre et Marie Curie, Paris, France

S. B. Wharton  
Neuroscience Section, University of Sheffield, Sheffield, UK

P. Ince  
Neuropathology, Royal Hallamshire Hospital, Sheffield, UK

D. R. Thal  
Laboratory for Neuropathology, Institute of Pathology,  
University of Ulm, Ulm, Germany

R. Höftberger · G. G. Kovács  
Institute of Neurology,  
Medical University of Vienna, Vienna, Austria

C. Monoranu  
Pathologisches Institut der Universität Würzburg,  
Abteilung für Neuropathologie, Würzburg, Germany

yield reproducible results even in an inter-laboratory setting [6]. Furthermore, assessment of the regional distribution might be even more significant than previously appreciated. Recent studies have indicated that in subjects with the presenilin-1 mutation the A $\beta$  deposition begins in striatum, i.e. it does not follow the above progression [16, 18]. In other studies, A $\beta$  aggregates have been observed first in deep grey matter structures in dementia with Lewy bodies [2, 13, 24], Parkinson disease with dementia [15] and in subjects with stroke [1]. Thus, the assessment of the distribution of A $\beta$  aggregates in a subject with AD related tauopathy might be more than relevant since any alteration from the expected pattern may reflect a genetic alteration or the existence of a significant concomitant disease process.

The objective of this study was to quantify inter-rater agreement of 26 neuropathologists who were asked to rate A $\beta$  deposits in 34 cases by applying the strategy described by Thal and colleagues [29]. The agreement among observers while assessing CAA and in particular the type of CAA was also examined. A second objective was to identify any pitfalls that might have an impact on the agreement rates.

## Materials and methods

The general working schedule is summarized in Fig. 1.

### Sampling of material

Thirty-four cases were included and sampling of blocks was carried out by one neuropathologist (IA). Ten anatomical regions were included in this study: 1—cerebellar hemisphere, 2—midbrain with substantia nigra and central grey, 3—striatum (caudate nucleus and putamen) and insular cortex, 4—basal forebrain (with nucleus basalis of Meynert), amygdala and hypothalamus, 5—cingulate gyrus, 6—hippocampus at the level of lateral geniculate nucleus with CA regions, remnants of entorhinal cortex and temporo-occipital cortex, 7—occipital cortex, visual cortex including calcarine fissure, 8—temporal cortex, superior and middle temporal gyrus, 9—parietal cortex, Brodmann area 39/40 and 10—frontal cortex, Brodmann area 9. In all of the examined cases A $\beta$ -IR deposits were detected.

A total of five sets of 7  $\mu$ m-thick sections were produced from all ten brain areas of the 34 cases. The description of these cases is provided in Table 1.



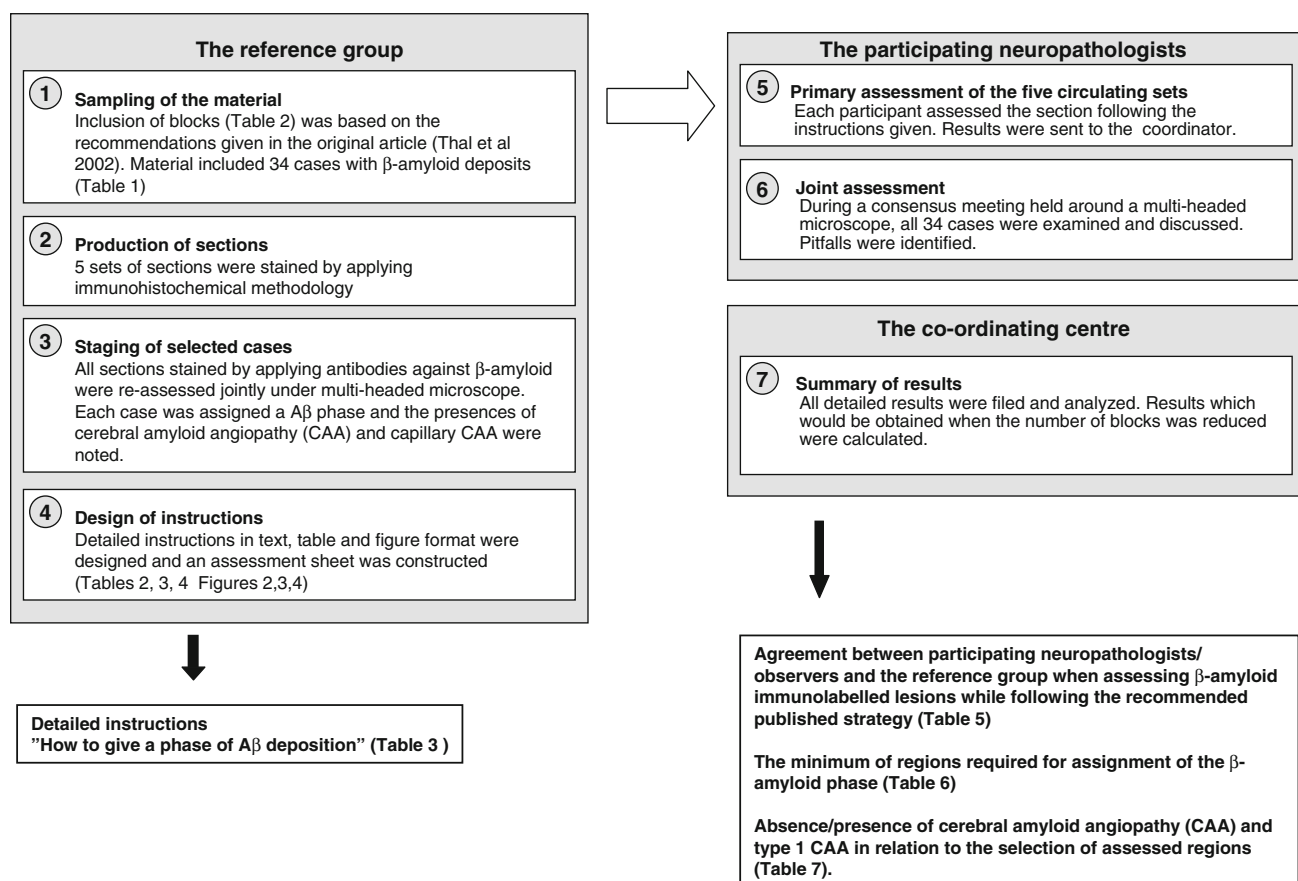

**Fig. 1** General structure of the study

**Table 1** Description of the cases included

Case	Gender	Age at death years	Clinical signs of dementia	Primary cause of death <sup>a</sup>	Brain weight grams	HP-1 Braak stage (10)	$\beta$ -amyloid phase (29)	Type of CAA <sup>b</sup> when present (28)
1	Male	65	No	3	1,290	1	1	0
2	Male	82	No	2	1,595	1	1	0
3	Male	85	No	2	1,605	0	1	0
4	Male	64	No	3	1,510	0	2	0
5	Female	72	Yes	1	1,220	3	3	1
6	Female	88	No	1	1,195	1	3	2
7	Female	92	No	1	1,230	2	3	0
8	Male	70	No	1	1,540	2	3	2
9	Female	80	No	1	1,230	1	3	1
10	Female	90	Yes	2	1,260	3	3	2
11	Male	68	No	1	1,340	2	3	1
12	Male	84	No	2	1,370	1	3	1
13	Female	77	Yes	1	1,240	4	4	2
14	Female	95	Yes	2	1,175	4	4	2
15	Male	79	No	1	1,280	2	4	2
16	Female	76	Yes	2	1,200	3	4	0
17	Male	91	Yes	1	1,115	3	4	1
18	Female	82	Yes	2	1,215	5	4	2
19	Male	81	No	1	1,365	4	4	1
20	Female	84	Yes	1	1,365	4	4	1
21	Female	76	Yes	1	1,275	6	5	1
22	Male	76	Yes	1	1,440	6	5	2
23	Female	64	Yes	1	1,150	3	5	1
24	Female	68	Yes	2	1,400	6	5	1
25	Female	86	Yes	1	1,170	4	5	1
26	Male	73	Yes	2	1,390	3	5	2
27	Male	93	Yes	2	1,380	4	5	1
28	Female	82	Yes	2	1,315	5	5	1
29	Female	82	Yes	1	1,360	5	5	1
30	Female	80	Yes	2	1,250	4	5	1
31	Female	81	Yes	1	1,290	3	5	2
32	Male	72	Yes	1	1,245	3	5	2
33	Female	83	Yes	3	1,285	5	5	2
34	Female	61	No	1	1,425	1	5	1

The phase of  $\beta$ -amyloid deposition and the type of cerebral amyloid angiopathy (CAA) when present as assessed by the reference group

<sup>a</sup> 1—cardiovascular, 2—infections, 3—neoplasia

<sup>b</sup> 0—CAA not present, 1—CAA in capillaries with or without CAA in arteries and or veins, 2—CAA in arteries and veins

## Immunohistochemistry

Five sets of the ten sampled sections were manually stained by applying IHC methodology. In brief, after rehydration, one set was pre-treated with 80% formic acid for 6 h and four sets for 1 h. All five sets were subsequently incubated overnight at 4°C with a monoclonal primary antibody directed against A $\beta$ . The first set with an antibody from Dako, clone 6F/3D, dilution 1:100 (Box 1) and four sets

with an antibody from Signet, clone 4G8, dilution 1:2000 (Box 2-5). The reaction product was visualized using the Power vision detection system (ImmunoVision Technologies Co., MA, USA) with the use of Biosource Romulin AEC as the chromogen (Biocare medical, Walnut Creek, CA, USA).

The members of the reference group (IA, DRT, TA, ND, HK) jointly re-assessed all cases around a multi-headed microscope. The reference group assigned each case a



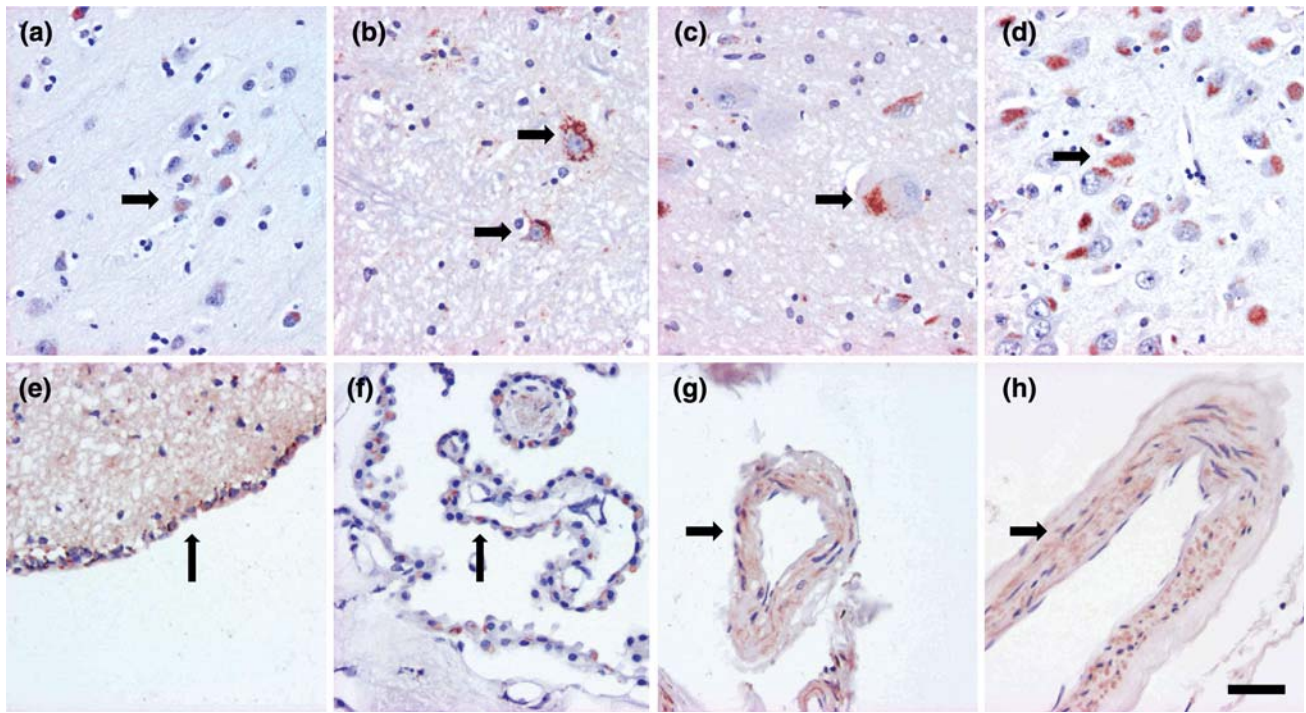

**Fig. 2** Note the brown cytoplasmic amyloid- $\beta$  labeling seen when applying the 4G8 antibody in neurons and glial cells (**a, b, c, d**), ependyma (**e**), choroid plexus (**f**) and vessel walls (**g**). This labeling was not utilized in the classification. Magnification  $\times 400$ , scale bar 10  $\mu\text{m}$

phase of A $\beta$  deposition and stated whether or not CAA and capillary CAA could be seen (Table 1) [28, 29]. Furthermore, the results obtained with the two different antibodies were compared.

Detailed assessment instructions were written by the reference group. The instructions included a description of the samples, pictures of the pathology that was present and expected to be assessed (Figs. 2, 3, 4), general instructions regarding assessment (Table 2) and tabulated guidelines (Table 3) on how to designate an A $\beta$  phase. Furthermore, each participant was urged to read the original publications on which the assessment procedure was based [28, 29].

#### BNE participant efforts

Twenty-six participants assessed each case as instructed, thus each box of five produced sets was assessed by five to six examiners. The results were recorded on sheets (Table 4) which were sent to the coordinating centre. At the coordination centre, all data found in the assessment sheets was collected into one file (MP). These sheets included information on whether or not the participant had identified the required neuroanatomical regions, whether or not A $\beta$ -IR, A $\beta$ -IR plaques, CAA and capillary CAA had been observed and the designated A $\beta$  phase and CAA type of the

case. In addition, each participant stated whether or not the distribution of the pathology seemed to progress as expected, i.e. whether it was a typical or an atypical case.

#### Consensus meeting and joint assessment

A joint assessment of all IHC labelled sections was carried out around a multi-headed microscope. The diagnostic features of each stage were discussed. While studying the stained sections under the multi-headed microscope, the actual observations were compared with the filed results that had been collected from the original sheets. Inconsistencies in these observations were discussed and pitfalls were identified.

#### Analysis of the obtained data

At the coordinating centre, the data found in the assessment sheet was re-evaluated. With respect to CAA the results were calculated if only one or some of the sections had been included. Likewise, the influence of a reduction in the number of brain regions provided on the designation of the A $\beta$  phase was analyzed. These calculations were carried out in order to determine the minimum number of neuro-anatomical regions required to be assessed in order to achieve the desired result.





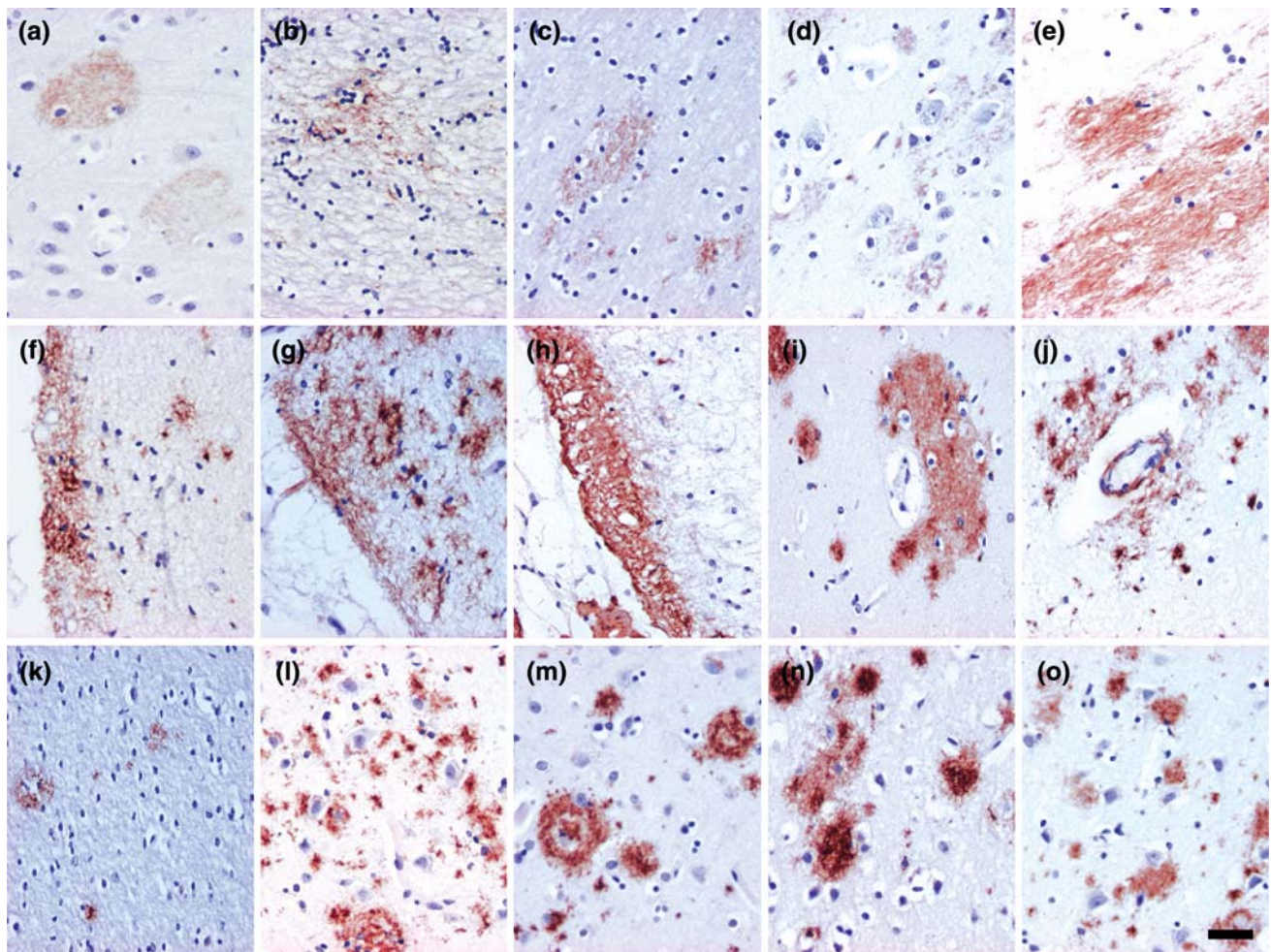

**Fig. 3** Various amyloid- $\beta$  aggregates i.e. plaques, seen here in brown colour. Fleecy and diffuse (a–e), subpial band-like (f–h), perivascular lake-like (i) perivascular amyloid- $\beta$  aggregates that are associated with

amyloid angiopathy (j) and diffuse or dense plaques of various sizes and shapes (k–o). Magnification  $\times 400$ , scale bar 10  $\mu$ m

#### Photomicrograph

Digital images were taken using a Leica DM4000 B microscope equipped with a Leica DFC 320 digital camera.

#### Results

The results when 26 neuropathologists/observers assessed the IHC stained sections of the 34 cases by adhering to the given instructions are summarized in Tables 5 and 6.

The assigned phase while assessing the sections applying clone 6F3D did not differ from the results obtained with clone 4G8. There was only one case in phase 2 (case 4) and this case was unfortunately not optimal. According to the reference group, case four (Table 1) fulfilled phase 2 criteria in one stained set while applying clone 4G8 (absolute agreement 67%) whereas in the remaining 4 sets, the pathology was seen regionally to such an extent that only

phase 1 criteria were fulfilled (absolute agreement 76%). Thus the only phase 2 case has been omitted from Table 5.

A $\beta$ -IR pathology was seen by most raters in all cases. In one case which had been designated as phase 1 by the reference group, two assessors failed to detect any A $\beta$ -IR pathology. The overall agreement while assigning the phase of A $\beta$  deposition in 34 cases was 81% (when case 4 was excluded the value rose to 84%) while assessing all of the ten neuroanatomical regions (Table 5). Most of the cases were considered as being typical, i.e. at least one of the regions required for designation of that phase was affected.

Most of the evaluators participated in the consensus meeting where a joint assessment of the stained sections under a multi-headed microscope and the previous results obtained from the assessors were scrutinized. The group as a whole concluded that all cases were indeed in the phase designated by the reference group.

When assessing the individual results, it was noted that only some of the neuroanatomical regions were required in



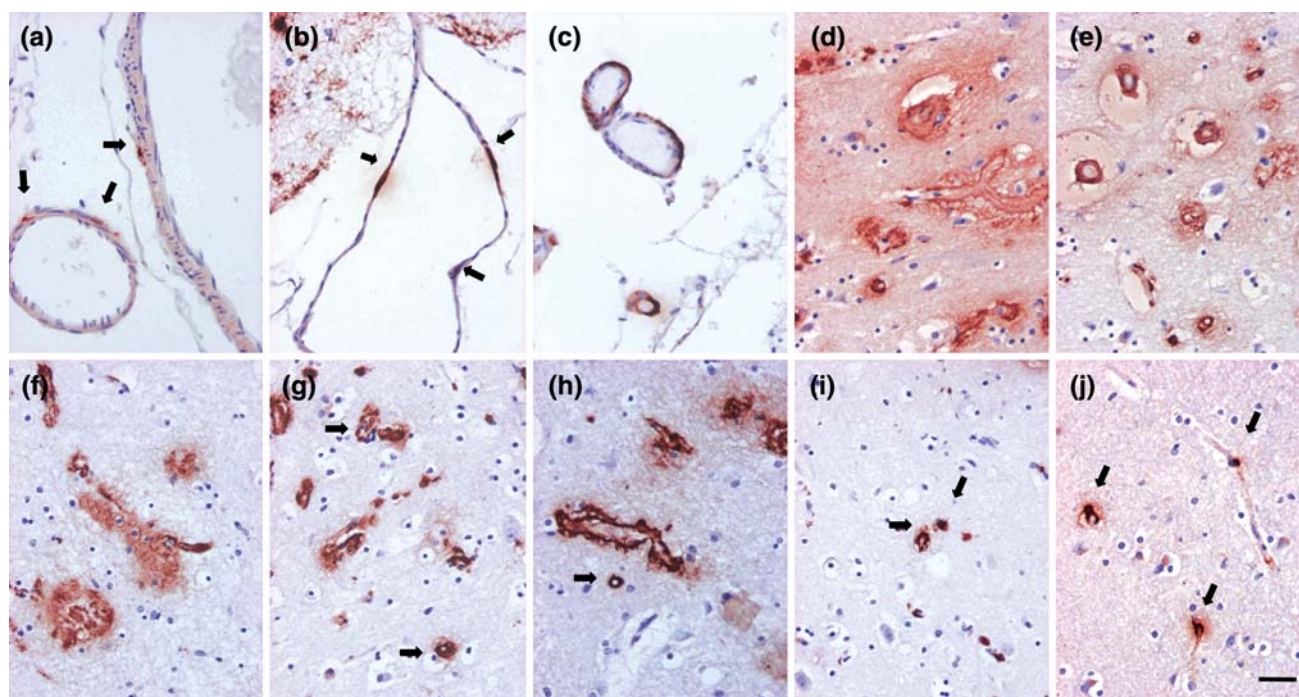

**Fig. 4** Cerebral amyloid angiopathy (CAA). Mild (**a, b**) and moderate (**c**) involvement of leptomeningeal arteries and veins. Primarily arterial and venous (**d–h**) and primarily capillary (**i, j**) CAA in the parenchyma (examples of capillary CAA marked with *arrows*). Note that parenchymal aggregates i.e. plaques are also seen (**d–h**). Magnification  $\times 400$ , scale bar 10  $\mu\text{m}$

**Table 2** Instructions for the assessment of  $\beta$ -amyloid (A $\beta$ ) immunoreactive (IR) deposits

Section 1. Cerebellum, hemisphere

Section 2. Midbrain at the level of substantia nigra

Section 3. Striatum including insular cortex

Section 4. Hippocampus (posterior) at the level of the lateral geniculate nucleus

Section 5. Basal forebrain including amygdaloid nuclei and nucleus basalis of Meynert

Section 6. Gyrus cinguli at the level of nucleus basalis of Meynert

Section 7. Occipital cortex (visual cortex including the *calcarine fissure*)

Section 8. Parietal cortex, Brodmann areas 39,40

Section 9. Temporal cortex, superior temporal gyrus and part of middle temporal gyrus

Section 10. Frontal cortex, Brodmann area 9

State for each sample whether or not (yes/no) the region to be assessed (Table 4) is identified

Note that you should only assess the regions requested and disregard lesions in any other region in a section. In midbrain assess substantia nigra and periventricular grey and disregard lesions in any other area e.g., in the superior and/or inferior colliculus. In the basal forebrain block assess amygdaloid nucleus, nucleus basalis of Meynert and hypothalamus, but not globus pallidus etc.

Always ignore cellular A $\beta$ -IR e.g. neuronal or glial cytoplasm and diffuse cytoplasmic labelling of muscle cells (Fig. 2)

State for each assessable and identified region whether or not (yes/no) A $\beta$ -IR aggregates are seen. A $\beta$  aggregates refers to both various parenchymal A $\beta$  aggregates (fleecy, diffuse, lake like, dense etc.) (Fig. 3) and A $\beta$  deposits in blood vessels (cerebral amyloid angiopathy), i.e. arteries, veins and capillaries (Fig. 4)

State for each identifiable regions whether or not (yes/no) A $\beta$ -IR plaques are seen in the neuropil/parenchyma (Fig. 3)

State for the selected region whether or not (yes/no) CAA is seen (Fig. 4)

State for the selected region whether or not (yes/no) capillary CAA is seen (Fig. 4)

Give a A $\beta$  phase following the instructions given in Table 3. Note, while giving the phase assesses only plaques and ignore CAA

Give a type of CAA, i.e. type 2—CAA is seen in arteries and veins, type 1—CAA is seen in capillaries with or without CAA in veins and arteries



**Table 3** The five phases of  $\beta$ -amyloid deposition (Thal et al. 2002)

Block	Region	Phase of A $\beta$ aggregation				
		1	2	3	4	5
Frontal cortex	Grey/white matter	<b>One or more regions with A<math>\beta</math></b>	One or more regions with A $\beta$	+	+	+
Temporal cortex	Grey/white matter			+	+	+
Parietal cortex	Grey/white matter			+	+	+
Occipital cortex	Grey/white matter			+	+	+
Hippocampus	Adjacent temporal cx grey/white matter			+	+	+
	Molecular layer of the dentate gyrus	–	<b>One or more regions with A<math>\beta</math></b>	+/-	+	+
	CA4	–		+/-	+/-	+
	CA1	–		+	+	+
	Remnants of entorhinal area	–		+	+	+
Gyrus cinguli	Grey/white matter	–		+	+	+
Basal forebrain	Hypothalamus	–	–	<b>One or more regions with A<math>\beta</math></b>	+	+
	Amygdaloid nuclei	–	–		+	+
	Nucleus basalis of Meynert	–	–		+	+
Striatum	Putamen	–	–		+	+
	Caudate nucleus	–	–		+	+
	Insular cortex grey/white matter	–	+/-	+	+	+
Midbrain	Central grey	–	–	–	<b>One or more regions with A<math>\beta</math></b>	One or more regions with A $\beta$
	Substantia nigra	–	–	–		
Cerebellum						<b>One or more regions with A<math>\beta</math></b>

In a typical case detected immunoreactivity should be seen as given in the table. A case that skip's any of the regions is marked as atypical. The anatomical regions that are particularly important for a given phase are marked in bold

order to reach a reliable result (Table 6). In all three cases in phase 1, frontal, occipital or temporo-occipital cortices were assessed by most observers as being affected (absolute agreement 84%), in eight cases in phase 3, remnants of entorhinal cortex (phase 2) and amygdaloid nucleus and nucleus basalis of Meynert (phase 3) were repeatedly affected (absolute agreement 80%).

The agreement while assessing CAA in all ten included sections was as high as 96% (Table 6). Likewise, the agreement was high while assessing leptomeningeal versus parenchymal involvement whereas slightly less harmony was obtained while classifying the type of CAA. There were 16 cases that displayed capillary CAA according to the refer-

ence group and this assessment result was verified at the joint assessment session around the multi-headed microscope. In six of the cases (cases 9, 11, 21, 27, 28 and 29), most of the 26 assessors had assigned the case as being of type 2, i.e. no capillary involvement was noted. In all of these cases only few affected capillaries were detected in one or two regions (hippocampus and or occipital cortex). The agreement rates did not change significantly when the number of blocks to be assessed was reduced, though the overall results were significantly different. The overall detection of CAA dropped from 28 to 22 cases, CAA in parenchyma from 24 to 16 cases and the number of cases with type 1 CAA, from 10 to 7 cases (Table 7). The results while assessing CAA in three brain

**Table 4** Assessment sheet

Section	Anatomical region	Region identified yes/no	A $\beta$ + aggregates yes/no	A $\beta$ plaques yes/no	CAA yes/no	capillary CAA yes/no
1.Cerebellum Cbl	molecular cell layer					
	granular cell layer					
	Purkinje cell layer					
	White matter					
	leptomeninges					
2.Midbrain MB	central grey					
	substantia nigra					
3.Striatum STR	caudate nucleus					
	putamen					
	insular cortex					
4.Hippocampus ant/post HIPP a/p	molecular layer of dentate gyrus					
	CA4					
	CA1					
	remnants of entorhinal cortex					
	adjacent temporal cortex					
	leptomeninges					
5.Basal forebrain BFB	hypothalamus					
	amygdaloid nuclei					
	nucl. basalis of Meynert					
	leptomeninges					
6.Gyrus cinguli GC	grey matter					
	white matter					
	leptomeninges					
7.Occipital cortex Ocx	grey matter					
	white matter					
	leptomeninges					
8.Parietal cortex Pcx	grey matter					
	white matter					
	leptomeninges					
9.Temporal cortex Tcx	grey matter					
	white matter					
	leptomeninges					
10.Frontal cortex Fcx	grey matter					
	white matter					
	leptomeninges					

Note, always ignore cytoplasmic (neurons, glia, muscle cells) staining

Please highlight the phase (see instructions) and mark whether the case is typical or atypical

A $\beta$  phase            0, 1, 2, 3, 4, 5 typical / atypical

Please highlight the type of CAA

CAA type            1        2

regions, i.e. frontal and occipital cortices and hippocampus [8] or in the six regions selected above were almost the same as those obtained while assessing all ten original blocks.

## Discussion

While rating the regional distribution of A $\beta$ -IR, i.e. the phase of A $\beta$ , an 81% agreement was reached when 26

neuropathologists assessed 34 cases all of which displayed A $\beta$ -IR pathology. The agreement increased to 84%, when one case, that in most assessment sets displayed phase 1 and in one set phase 2, was excluded. By following the instructions that were based on the original publication by Thal and colleagues an agreement from 74 up to 90% could be achieved by assessing all ten included brain sections [29]. The lack of a phase 2 case even after a systematic search from a large original sample was unfortunate

**Table 5** The  $\beta$ -amyloid phase reported by 26 observers when following the original instructions and while assessing 10 selected brain blocks

Number of cases	$\beta$ -amyloid phase (Thal et al. 2002) Absolute agreement in percent						
	Reference phase	0	1	2	3	4	5
3	1	2	<b>86</b>	4	2		6
	2						
8	3		1	1	<b>81</b>	11	6
8	4				15	<b>74</b>	11
14	5				2	8	<b>90</b>

The absolute agreement between 26 observers and the reference group is given in bold

**Table 6** Agreements while assessing cerebral amyloid angiopathy (CAA)

Type of pathology	Absolute agreement (ABS) among 26 assessments while assessing various selections of blocks							
	All ten blocks (Table 4)		Three selected blocks <sup>a</sup>		Occipital cortex only		Blocks as listed in Table 7	
	Number of cases	ABS in percent	Number of cases	ABS in percent	Number of cases	ABS in percent	Number of cases	ABS in percent
CAA detected	28	96	28	92	22	89	28	93
Leptomeningeal CAA seen	27	94	27	85	20	92	27	93
Parenchymal CAA seen	24	86	21	90	16	84	21	87
Type 1 CAA seen	10 <sup>b</sup>	76	9 <sup>c</sup>	72	7 <sup>d</sup>	75	9 <sup>e</sup>	74

<sup>a</sup> Frontal and occipital cortices and hippocampus

<sup>b</sup> Cases 5, 12, 17, 19, 20, 23, 24, 25, 30 and 34

<sup>c</sup> Cases 5, 12, 17, 19, 23, 24, 25, 30 and 34

<sup>d</sup> Cases 5, 12, 17, 19, 23, 24, 30

<sup>e</sup> Cases 5, 12, 17, 19, 23, 24, 25, 30 and 34

however; this might indicate that this phase is quite unusual or perhaps even virtually non-existent. Only a systematic assessment of forthcoming cases will resolve this issue.

Interestingly, similar agreement rates and assessment results were obtained when the number of blocks was reduced to six. It is noteworthy that these blocks are the same that are commonly sampled while working with brain specimens that have to be evaluated either due to the high age of the deceased or due to an age related neurodegenerative disorder. The hippocampal section and occipital cortex are assessed when dealing with AD-related tauopathy, basal forebrain section is evaluated when dealing with tauopathies and especially when one needs to deal with synucleinopathy, the midbrain section is examined when dealing with synucleinopathy, the section obtained from frontal cortex is assessed when dealing with TAR DNA binding protein (TDP-43) related pathology and finally cerebellum is evaluated when there is a suspicion of spinocerebellar ataxias [5, 9, 10, 20–23, 26]. Thus, these six brain sections are probably sampled in all laboratories during a routine neuropathological evaluation and consequently the proposed assessment of A $\beta$  phase is quite feasible.

The high agreement here was also related to the fact that the assessors only had to evaluate the absence or presence of A $\beta$ -IR pathology and thus the results were not influenced by the previously reported variability in the assessment of the extent of the pathology [6].

The agreement rates with respect to CAA were also high. Almost all, 96% of observers noted vascular involvement in the 28 cases in the same way as originally characterized by the reference group and confirmed in the joint assessment carried out around a multi-headed microscope. This result was not altered when only six blocks were selected.

The agreement was close to 80% in the classification of the type of CAA, i.e. 76% of assessors had seen capillary involvement in ten of the included cases. It is noteworthy that in six cases, most of the observers had failed to detect capillary CAA and only arterial and/or venous involvement was registered. In all of these cases, only a few capillaries in one or two regions were involved. This result emphasises that mild capillary involvement even after assessing numerous brain regions might easily be overlooked. The reliable assessment of capillary CAA is of particular importance in

**Table 7** The six blocks required while assessing the phases of  $\beta$ -amyloid deposition

Block	Region	Phase of A $\beta$ aggregation				
		1	2	3	4	5
Frontal cortex	Grey matter	<b>One or more regions with A<math>\beta</math></b>	+/-	+/-	+/-	+/-
Occipital cortex	Grey matter					
Hippocampus	Adjacent temporal cx grey matter					
	Molecular layer of the dentate gyrus		–	+/-	+/-	+/-
	CA4	<b>One or more regions with A<math>\beta</math></b>				
	CA1					
Basal forebrain	Remnants of entorhinal area					
	Hypothalamus	–	–	<b>One or more regions with A<math>\beta</math></b>	+/-	+/-
	Amygdaloid nuclei					
	Nucleus basalis of Meynert					
Midbrain	Central grey	–	–	–	<b>One or more regions with A<math>\beta</math></b>	+/-
	Substantia nigra					
Cerebellum	Molecular cell layer					<b>With A<math>\beta</math></b>

In a typical case, the detected immunoreactivity is seen as described in the table. A case that by passes any of the regions is assigned as being atypical

subjects with dementia lacking any other pathological alterations that can be considered as causative with respect to the clinical syndrome.

Here we noted that when only one cortical region was assessed, the agreement rates dropped marginally but more importantly the detection of CAA and particularly capillary CAA did change significantly, declining from 10 to 7 cases. Capillary CAA in one brain region has been assessed by Attems and Jellinger in 2004 [7] and by Jeynes and Provias in 2006 [14]. Both groups reported a significant correlation between capillary CAA and AD lesions. Based on our results, the strong association between AD lesions and capillary CAA should probably be re-evaluated including a larger number of regions. In 2008, Attems and colleagues reported a low prevalence of intracerebral haemorrhage in sporadic CAA when they assessed CAA in frontal and occipital cortices and also hippocampus [8]. While applying their strategy, including these three brain areas in the assessment, all 28 subjects with CAA were identified and in nine out of ten cases type 1 CAA was detected by most of the observers. Thus, by assessing these three blocks essentially equivalent results can be achieved as by assessing all ten blocks.

In epidemiological studies, one may need to assess huge sample sizes, e.g. thousands of cases. This is also the case when searching for risk genes. In both situations, material

obtained from several laboratories will need to be combined. Furthermore, not only numerous samples need to be evaluated but they also have to be reliably and reproducibly characterized. Here we report that a high agreement can be achieved while assessing the regional distribution of A $\beta$ -IR pathology and the absence/presence of CAA. With respect of capillary CAA, it should be borne in mind that a mild focal capillary CAA might be overlooked whereas in those cases where there is moderate involvement, the agreement regarding the detection of type 1 CAA is rather high. This reliable assessment of A $\beta$  phase, presence/absence of CAA and type 1 CAA was reached by staining a standardized set of blocks taken from six neuroanatomical regions and by applying a commercially available reagent. The investigators were requested to follow written instructions. It is noteworthy that most of the blocks included here are currently routinely sampled by the majority of laboratories and thus even large scale retrospective studies could be organized. Therefore, determination of the phase of A $\beta$ -deposition may represent a reliable and reproducible tool to describe and quantify AD related A $\beta$  pathology in post-mortem brain specimens.

**Acknowledgments** We thank Mrs Tarja Kauppinen, Mrs Merja Fäli, Mr Heikki Luukkonen and Mr Hannu Tiainen for technical assistance. This study was supported by European Union grant FP6: BNEII No LSHM-CT-2004-503039. This article reflects only the authors' views



and the European Community is not liable for any use that may be made of the information contained therein. The study has been approved by the Ethics Committee of Kuopio University Hospital.

## References

- Aho L, Jolkonen J, Alafuzoff I (2006)  $\beta$ -Amyloid aggregation in human brains with cerebrovascular lesions. *Stroke* 37:2940–2945
- Aho L, Parkkinen L, Pirttilä T, Alafuzoff I (2008) Systematic appraisal using immunohistochemistry of brain pathology in aged and demented subjects. *Dement Geriatr Cogn Disord* 25:423–432
- Alafuzoff I, Helisalmi S, Mannerman A, Riekkinen P Sr, Soininen H (1999)  $\beta$ -Amyloid load is not influenced by the severity of cardiovascular disease in aged and demented patients. *Stroke* 30:613–618
- Alafuzoff I, Aho L, Helisalmi S, Mannerman A, Soininen H (2009)  $\beta$  amyloid deposition in brains in subjects with diabetes. *Neuropathol Appl Neurobiol* 35:60–68. doi:10.1111/j.1365-2999.2008.00948.x
- Alafuzoff I, Arzberger T, Al-Sarraj S et al (2008) Staging of neurofibrillary Pathology in Alzheimer's disease: a study of the BrainNet Europe consortium. *Brain Pathol* 18:484–496
- Alafuzoff I, Pikkarainen M, Arzberger T et al (2008) Inter-laboratory comparison of neuropathological assessments of  $\beta$ -amyloid protein: a study of the BrainNet Europe consortium. *Acta Neuropathol* 115:533–546
- Attems J, Jellinger K (2004) Only cerebral capillary amyloid angiopathy correlates with Alzheimer pathology—a pilot study. *Acta Neuropathol* 107:83–90
- Attems J, Lauda F, Jellinger KA (2008) Unexpectedly low prevalence of intracerebral hemorrhages in sporadic cerebral amyloid angiopathy. An autopsy study. *J Neurol* 255:70–76
- Braak H, Del Tredici K, Rub U, de Vos RA, Jansen Steur EN, Braak E (2003) Staging of brain pathology related to sporadic Parkinson's disease. *Neurobiol Aging* 24:197–211
- Braak H, Alafuzoff I, Arzberger T, Kretschmar H, Del Tredici K (2006) Staging of Alzheimer disease-associated neurofibrillary pathology using routine sections and immunohistochemistry. *Acta Neuropathol* 112:389–404
- Glenner GG, Wong CW (1984) Alzheimer's disease: initial report of the purification and characterization of a novel cerebrovascular amyloid protein. *Biochem Biophys Res Commun* 16:885–890
- Glenner GG, Wong CW (1984) Alzheimer's disease and Downs' syndrome; sharing of a unique cerebrovascular amyloid fibril protein. *Biochem Biophys Res Commun* 16:1131–1135
- Jellinger KA, Attems J (2006) Does striatal pathology distinguish Parkinson's disease with dementia and dementia with Lewy bodies? *Acta Neuropathol* 112:253–260
- Jeynes B, Provias J (2006) The possible rope of capillary cerebral amyloid angiopathy in Alzheimer's lesion development: a regional comparison. *Acta Neuropathol* 112:417–427
- Kalaitzakis ME, Graeber MB, Gentleman SM, Pearce RK (2008) Striatal beta-amyloid deposition in Parkinson disease with dementia. *J Neuropathol Exp Neurol* 67:155–161
- Klunk WE, Price JC, Mathis CA et al (2007) Amyloid deposition begins in striatum in presenilin-1 mutation carriers from two unrelated pedigrees. *J Neurosci* 27:6174–6184
- Knopman DS, Parisi JE, Salviati A et al (2003) Neuropathology of cognitively normal elderly. *J Neuropathol Exp Neurol* 62:1087–1095
- Koivunen J, Verkkoniemi A, Aalto S et al (2008) PET amyloid ligand [11C]PIB uptake shows predominantly striatal increase in variant Alzheimer's disease. *Brain* 131:1845–1853
- Kraszpulski M, Soininen H, Helisalmi S, Alafuzoff I (2001) The load and distribution of  $\beta$ -amyloid in brain tissue of patients with Alzheimer's disease. *Acta Neurol Scand* 103:88–92
- Leverenz JB, Hamilton R, Tsuang DW et al (2008) Empiric refinement of the pathologic assessment of Lewy-related pathology in the dementia patients. *Brain Pathol* 18:220–224
- Mackenzie IR, Baborie A, Pickering-Brown S et al (2006) Heterogeneity of ubiquitin pathology in frontotemporal lobar degeneration: classification and relation to clinical phenotype. *Acta Neuropathol* 112:539–549
- McKeith IG, Dickson DW, Lowe J et al (2005) Consortium on DLB Diagnosis and management of dementia with Lewy bodies: third report of the DLB consortium. *Neurology* 65:1863–1872
- Müller CM, de Vos RAI, Maurage C-A, Thal DR, Tolnay M, Braak H (2005) Staging of Parkinson disease-related  $\alpha$ -synuclein pathology: inter- and intra-rater reliability. *J Neuropathol Exp Neurol* 64:623–628
- Parkkinen L, Pirttilä T, Tervahauta M, Alafuzoff I (2005) Widespread and abundant  $\alpha$ -synuclein pathology in a neurologically unimpaired subject. *Neuropathology* 25:304–314
- Revesz T, Ghiso J, Lashley T et al (2003) Cerebral amyloid angiopathies: a pathologic, biochemical and genetic view. *J Neuropathol Exp Neurol* 62:885–898
- Sampathu DM, Neumann M, Kwong LK et al (2006) Pathological heterogeneity of frontotemporal lobar degeneration with ubiquitin-positive inclusions delineated by ubiquitin immunohistochemistry and novel monoclonal antibodies. *Am J Pathol* 169:1343–1352
- Selkoe DJ (1989) The deposition of amyloid protein in the aging mammalian brain: implications for Alzheimer's disease. *Ann Med* 121:73–76
- Thal DR, Ghebremedhin E, Rub U, Yamaguchi H, del Tredici K, Braak H (2002) Two types of sporadic amyloid angiopathy. *J Neuropathol Exp Neurol* 61:282–293
- Thal RD, Rub U, Orantes M, Braak H (2002) Phases of A $\beta$ -deposition in the human brain and its relevance for the development of Alzheimer's disease. *Neurology* 58:1791–1800
- Thal DR, Capetillo-Zarate E, Larionov S, Staufenbiel M, Zurbuegg S, Beckmann N (2008) Capillary cerebral amyloid angiopathy is associated with vessel occlusion and cerebral blood flow disturbances. *Neurobiol Aging*. doi:10.1016/j.2008.01.017
- Vonsattel JPG, Myers RH, Hedley-Whyte T, Ropper AH, Bird ED, Richardson EP (1991) Cerebral Amyloid Angiopathy without and with hemorrhages: a comparative histological study. *Ann Neurol* 30:637–649