



THE UNIVERSITY *of* EDINBURGH

Edinburgh Research Explorer

Non-invasive assessment of coronary artery bypass graft patency using 16-slice computed tomography angiography

Citation for published version:

Houslay, ES, Lawton, T, Sengupta, A, Uren, NG, McKillop, G & Newby, DE 2007, 'Non-invasive assessment of coronary artery bypass graft patency using 16-slice computed tomography angiography', *Journal of cardiothoracic surgery*, vol. 2, pp. 27. <https://doi.org/10.1186/1749-8090-2-27>

Digital Object Identifier (DOI):

[10.1186/1749-8090-2-27](https://doi.org/10.1186/1749-8090-2-27)

Link:

[Link to publication record in Edinburgh Research Explorer](#)

Document Version:

Publisher's PDF, also known as Version of record

Published In:

Journal of cardiothoracic surgery

Publisher Rights Statement:

© 2007 Houslay et al; licensee BioMed Central Ltd.

This is an Open Access article distributed under the terms of the Creative Commons Attribution License (<http://creativecommons.org/licenses/by/2.0>), which permits unrestricted use, distribution, and reproduction in any medium, provided the original work is properly cited.

General rights

Copyright for the publications made accessible via the Edinburgh Research Explorer is retained by the author(s) and / or other copyright owners and it is a condition of accessing these publications that users recognise and abide by the legal requirements associated with these rights.

Take down policy

The University of Edinburgh has made every reasonable effort to ensure that Edinburgh Research Explorer content complies with UK legislation. If you believe that the public display of this file breaches copyright please contact openaccess@ed.ac.uk providing details, and we will remove access to the work immediately and investigate your claim.



Research article

Open Access

Non-invasive assessment of coronary artery bypass graft patency using 16-slice computed tomography angiography

Emma S Houslay¹, Tristan Lawton², Anshuman Sengupta¹, Neal G Uren³, Graham McKillop² and David E Newby^{*1}

Address: ¹Centre for Cardiovascular Science, University of Edinburgh, Edinburgh, UK, ²Dept. of Radiology, University of Edinburgh, Edinburgh, UK and ³Dept. of Cardiology, University of Edinburgh, Edinburgh, UK

Email: Emma S Houslay - eshouslay@hotmail.com; Tristan Lawton - tristan.lawton@googlemail.com;

Anshuman Sengupta - anshusg@yahoo.com; Neal G Uren - nealuren@hotmail.com; Graham McKillop - Graham.Mckillop@luht.scot.nhs.uk;

David E Newby* - D.E.Newby@ed.ac.uk

* Corresponding author

Published: 5 June 2007

Received: 11 January 2007

Journal of Cardiothoracic Surgery 2007, **2**:27 doi:10.1186/1749-8090-2-27

Accepted: 5 June 2007

This article is available from: <http://www.cardiothoracicsurgery.org/content/2/1/27>

© 2007 Houslay et al; licensee BioMed Central Ltd.

This is an Open Access article distributed under the terms of the Creative Commons Attribution License (<http://creativecommons.org/licenses/by/2.0>), which permits unrestricted use, distribution, and reproduction in any medium, provided the original work is properly cited.

Abstract

Background: Invasive coronary angiography is the gold standard means of imaging bypass vessels and carries a small but potentially serious risk of local vascular complications, including myocardial infarction, stroke and death. We evaluated computed tomography as a non-invasive means of assessing graft patency.

Methods: Fifty patients with previous coronary artery bypass surgery who were listed for diagnostic coronary angiography underwent contrast enhanced computed tomography angiography using a 16-slice computed tomography scanner. Images were retrospectively gated to the electrocardiogram and two dimensional axial, multiplanar and three dimensional reconstructions acquired. Sensitivity, specificity, positive and negative predictive value, accuracy and level of agreement for detection of graft patency by multidetector computed tomography.

Results: A total of 116 grafts were suitable for analysis. The specificity of CT for the detection of graft patency was 100%, with a sensitivity of 92.8%, positive predictive value 100%, negative predictive value 85.8% and an accuracy of 94.8%. The kappa value of agreement between the two means of measuring graft patency was 0.9. Mean radiation dose was 9.0 ± 7.2 mSv for coronary angiography and 18.5 ± 4 mSv for computed tomography. Pooled analysis of eight studies, incorporating 932 grafts, confirmed a 97% accuracy for the detection of graft patency by multidetector computed tomography.

Conclusion: Computed tomography is an accurate, rapid and non-invasive method of assessing coronary artery bypass graft patency. However, this was achieved at the expense of an increase in radiation dose.

Background

Coronary artery bypass grafting (CABG) was first performed in 1967 by Garrett et al[1], who successfully

employed a saphenous vein graft (SVG) for the treatment of coronary artery disease. This procedure has now become a widespread treatment for intractable angina

and, in high risk patients, improves survival[2]. However, the benefits of surgery may be lost with graft failure or occlusion. Vein graft patency has been found to be reduced to 81% at one year, 75% at 5 years and less than 50% at 15 years[3]. This has led to the increasing use of arterial conduits, such as left internal mammary grafts (LIMA), that are associated with improved long term (10–15 year) patency and survival[4,5].

Vein graft occlusion may occur early or late and is due to three distinct, well described disease processes. Acute graft failure and thrombosis may occur in the first 30 days post-operatively, and affects up to 12% of vein grafts[3]. Neointimal hyperplasia occurs between one month and a year, and is the result of accumulation of smooth muscle cells and extracellular matrix in the intimal compartment. While this rarely causes clinically significant stenosis[6], it provides the foundation for the development of graft atheroma. Late graft failure results from an accelerated form of atherosclerosis called 'graft vasculopathy'. This process predominates beyond the first year after surgery and is present in 17% of grafts at 6 years and 46% of grafts at 11 years[7].

The gold standard method of assessing graft patency is coronary angiography. This invasive procedure carries the small risk (10 in 1000) of potentially serious local vascular complications, including myocardial infarction, stroke and death. Studies have shown that elective coronary angiography in clinically stable patients with saphenous vein grafts carries a 0.08% risk of myocardial infarction, while 0.7% of subjects experienced clinically important complications. The risk of myocardial infarction increased to 1.3% for urgent studies[8]. The assessment of graft patency in a non-invasive readily applicable manner would have major benefits for the management and treatment of patients with prior CABG. The large calibre and more static location of bypass grafts make them particularly suitable for investigation by potential non-invasive imaging modalities. Computed tomography angiography was first described as a means of determining bypass graft patency in 1980[9,10]. With advances in spiral and multidetector computed tomography (MDCT) technology, there has emerged a growing body of evidence to support the use of computed tomography for non-invasive bypass graft assessment [11–20]. Using the reference gold-standard of invasive coronary angiography, we aimed to assess whether contrast enhanced MDCT can reliably predict graft patency in patients who have previously undergone CABG.

Methods

Patient population

Fifty consecutive patients who had undergone previous coronary artery bypass graft surgery and were listed for

diagnostic coronary angiography between June 2004 and June 2005 were recruited into the study. Exclusion criteria were the presence of implanted metallic cardiac devices which may interfere with image quality (prosthetic heart valves, implantable pacemaker or cardioverter-defibrillator), renal impairment, atrial fibrillation or those patients unable to tolerate the supine position. The study was conducted with the approval of the local research ethics committee, in accordance with the Declaration of Helsinki and the written informed consent of each subject.

Coronary angiogram

Invasive coronary angiography was performed by an experienced cardiologist via standard percutaneous approach, using 6 French Judkins catheters. Images were obtained on a Innova digital flat plate system (Advantx, GE Medical Systems) following i.v. bolus injection of iopamidol contrast agent (Niopam, Bracco, Bucks, UK). Selective catheterisation of grafts or graft stumps was performed.

MDCT angiogram

MDCT angiography was performed using a 16-slice MDCT scanner (Aquilion; Toshiba, Tustin, CA). The scan volume was defined based on expected location of the coronary arteries and grafts, following a scout view. In patients with known internal mammary artery grafts, this area was extended to the origin of the IMA at the proximal subclavian arteries. Scanning parameter included a gantry rotation time of 0.5 seconds, 16×1 mm detector collimation, 0.35 to 0.5×0.35 to 1 mm voxel size resulting in 0.35 to 0.5×0.35 to 0.5 mm display voxel size on MPR workstation, 135 kV, 250 to 300 mA, 0.25 pitch, and inspiratory breath hold time 20–30 seconds. Iomeprol, 100 mL (400-strength, Bracco, Bucks, UK) contrast agent was administered intravenously at a flow rate of 3.5 mL/s. The SURECardio acquisition feature was utilised, which monitors the patient's heart rate for five consecutive beats, calculates an average and automatically selects optimal scan parameters. The contrast bolus was monitored using the SUREStart feature to initiate imaging when contrast density in the ascending aorta is 160–180 HU. The images were obtained during inspiratory breath hold and retrospectively cardiac gated.

The reconstruction set was limited to one phase at 75% of the R-R interval. From these images, one slice was selected to demonstrate best the three main coronary arteries at the mid-heart level. The selected slice was then reconstructed for the entire cardiac cycle at 20 ms intervals. From these images, the phase which best demonstrated the coronary arteries at this slice position were selected and the entire volume reconstructed at the selected phase (Figure 1). The images were transferred to a dedicated workstation (Vitrea v3.5; Vital Images, Plymouth, MN).

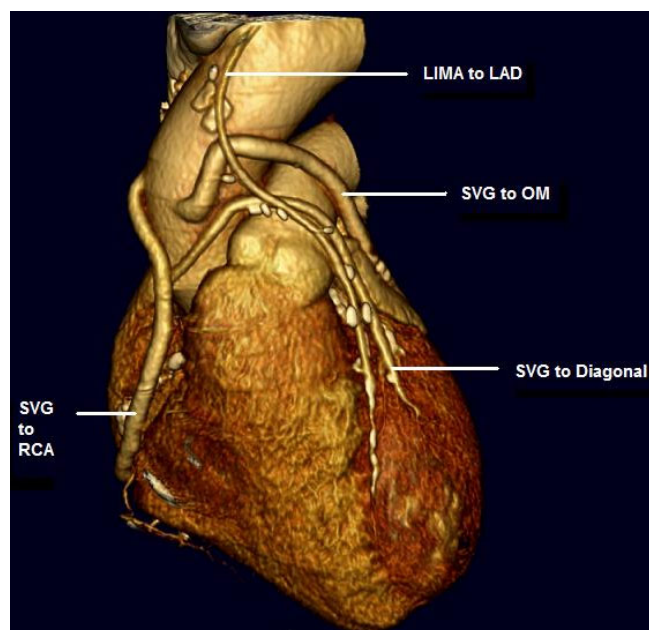

**Figure 1**

Three dimensional reconstruction with volume rendering techniques demonstrating saphenous vein grafts to the first diagonal branch of the left anterior descending artery, obtuse marginal artery and right coronary artery and a left internal mammary graft to the left anterior descending artery.

Data analysis

Two-dimensional axial, multiplanar reconstruction and three-dimensional reconstructions with volume rendering techniques were constructed (Voxar 3D, Voxar) and analysed by a radiologist who was familiar with the cardiac anatomy but blinded to the result of the invasive coronary angiogram. Image quality was graded in terms of eligible or insufficient (motion artefact, artefact caused by surgical clip) and eligible grafts were assessed in terms of patency. The results of MDCT were compared with invasive coronary angiography, the gold standard reference. Sensitivity, specificity, positive and negative predictive value (PPV and NPV respectively) was calculated for the detection of graft *patency* by MDCT. Sensitivity was calculated as true patent/(true patent + false occluded) grafts. Specificity was calculated as the number of true occluded/(true occluded + false patent) grafts. The positive predictive value was a result of true patent/(true patent + false patent), and the negative predictive value as true occluded/(true occluded + false occluded). The accuracy was determined by (true patent + true occluded)/total number of grafts. In addition, accuracy for detection of graft patency was calculated on a per patient basis.

Radiation dose for invasive coronary angiography and MDCT angiography was calculated from the documented

dose area product (cGycm²) and dose length product (mGycm) respectively.

Results

Patients were predominantly male, with a mean graft age of 7 ± 5 years (Table 1) and the majority (66%) were on beta-blockers. Mean heart rate was 67 beats per minute (range 52–89). MDCT angiography was performed on all 50 patients a mean of 55 days following invasive coronary angiography (range 40–74). Of these patients, two studies were not of sufficient diagnostic quality for image reconstruction due to arrhythmia and technical failure, thereby excluding 6 grafts from analysis. Image reconstruction was not possible on a further six grafts due to image artefact and a further one excluded due to stent insertion with subsequent in-stent stenosis between recruitment to the study and time of MDCT. Of 129 grafts, a total of 116 were suitable for image reconstruction and analysis. There were no complications as a result of the MDCT or invasive coronary angiography.

MDCT correctly identified 77 of 83 patent grafts and 33 of 33 occluded grafts (Table 2, Figs. 1 and 2). The sensitivity for detection of graft patency was 92.8%, specificity 100%, positive predictive value 100%, negative predictive value 84.6% and accuracy 94.8%. The main discrepancies lie in the reporting of IMA grafts, where there were a significant proportion of false occlusions (Table 3). There was a very good strength of agreement between the two imaging modalities (Cohen's $\kappa = 0.9$).

Table 1: Baseline Characteristics

No. of patients	50
Sex (% male)	86
Mean age (SD)	66 (9) years
Heart Rate (Mean, Median Range)	67, 68, 52–89
No. of bypass grafts	116
No. of IMA grafts	35
• IMA → LAD	30
• IMA → OM	2
• IMA → Diagonal	2
• IMA → Circumflex	1
No. of SVGs	77
• SVG → OM	26
• SVG → RCA	25
• SVG → LAD	13
• SVG → Diagonal	7
• SVG → posterior descending	6
Radial artery grafts	4
• → OM	3
• → posterior descending	1
Mean graft age (SD)	7 (5) years

IMA: internal mammary artery; SVG: saphenous vein graft; LAD: left anterior descending artery; OM: obtuse marginal artery; RCA: right coronary artery

Table 2: Graft characteristics

	Angiography			MDCT		
	Patent	Occluded	True patent	False patent	True occluded	False occluded
Overall n = 116	83	33	77	0	33	6
IMA n = 35	30	5	25	0	5	5
SVG n = 77	52	25	51	0	25	1
Other n = 4	1	3	1	0	3	0

IMA: internal mammary artery; SVG: saphenous vein graft.

Radiation exposure

The mean radiation exposure for invasive coronary angiography was 9.0 ± 7.2 mSv with mean screening time of 11 ± 7.3 minutes. The mean radiation exposure for MDCT

angiography was 18.5 ± 4 mSv with a mean scan time of 24 s (range 18–26).

Discussion

Invasive coronary angiography of coronary artery bypass grafts, in particular selective catheterisation of arterial conduits, is technically demanding, time consuming and involves day case admission. MDCT provides a highly specific means of detecting coronary artery bypass graft patency in a clinical setting. It is safe and abolishes the need for invasive coronary angiography which is associated with the small but significant risk of major complications. In contrast to invasive coronary angiography, it can be performed on a scheduled out-patient basis rather than requiring admission to a day case unit.

Computed tomography was first investigated as a possible method of determining patency of coronary artery bypass grafts in the early 1980s. Gunthner et al[10] found that they were able to determine patency in 77.5% of left anterior descending (LAD) and right coronary artery (RCA) grafts and 40% of obtuse marginal (OM) grafts. Brundage et al[9] also found 95% correlation between single slice CT and conventional angiographic detection of graft patency. With the advent of spiral and MDCT scanners, image quality has improved and, in line with this, interest in minimally invasive imaging techniques has grown. Since these first studies, further larger scale studies have been undertaken to assess the ability of CT to assess graft patency. Recently, Song and colleagues reported that MDCT imaging resulted in 99.4% specificity and 100% sensitivity, with 100% PPV and 80% NPV for detection of bypass graft patency[20]. This study, however, looked at patients (n=50) immediately post-coronary artery bypass operation, who may be expected to have a high patency rate and no graft vasculopathy, thereby minimising any ambiguity caused by poor flow in chronically diseased grafts. Recent studies (n = 25–65) looking specifically at graft patency in study populations similar to the present, have reported sensitivities of 90–98% and specificities of 88–100% for detection of graft patency[11,15,21]. Consistent with our

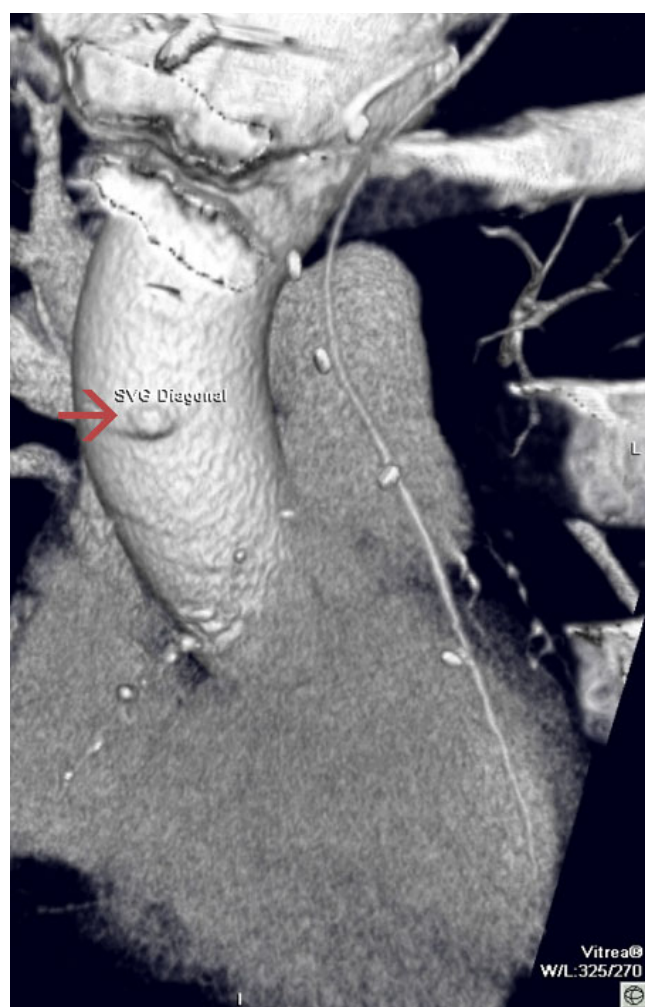

Figure 2
Occluded saphenous vein graft; only graft stump visible (arrow).

Table 3: Diagnostic accuracy of MDCT for detection of graft patency

	Sensitivity (%)	Specificity (%)	PPV (%)	NPV (%)	Accuracy (%)
Overall n = 116	92.8	100	100	84.6	94.8
IMA grafts n = 35	82.8	100	100	50	85.3
SVG n = 77	98.1	100	100	96.3	98.7
Other n = 4	100	100	100	100	100

IMA: internal mammary artery; SVG: saphenous vein graft; PPV: positive predictive value; NPV: negative predictive value.

findings, detection of patency in vein grafts is more reliable than for internal mammary grafts[12,22].

We performed a pooled analysis of all available data from studies investigating CT as a non-invasive means of assessing coronary artery bypass grafts (Table 4)[11,12,14,15,18,23-27]. The paper by Nieman *et al* was not included in the analysis due to incomplete data on detection of graft occlusion by MDCT[28]. The pooled data gave an overall sensitivity of 96% and specificity of 99% (n=1498) for the detection of graft patency. As we have observed, studies with a preponderance of vein grafts displayed more reliable patency rates than those with a large proportion of arterial grafts. Pooled analysis focussing on the breakdown of available data for IMAs (n = 268) gave a sensitivity of 93%, specificity 97%, PPV 99.5%, NPV 67% and an accuracy of 94%[11,12,14,15,18]. Pooled analysis of vein grafts in the same studies (n = 399) gave a sensitivity of 97%, specificity 97%, PPV 99%, NPV 92% and an accuracy of 97%.

Computed tomography has many advantages over invasive coronary angiography, including a lower complication rate, better ostial imaging and easy visualisation of vessels with anomalous origin and those where catheterisation has failed. MDCT in particular has the advantage of shorter breath hold times, faster gantry rotation and reduced slice thickness permitting better temporal and spatial resolution than previous CT scanners. MDCT is widely available in standard Radiology departments, unlike electron beam CT.

The main limitation of CT imaging is the high radiation doses that are incurred. This may be of limited relevance in the population under question as it has been shown that the elderly are less susceptible to the lifetime risk of radiation exposure for any given dose[29]. Nonetheless, the radiation dose is double that of invasive coronary angiography. Whilst there are no national dose limits, the doses such as are incurred with CT angiography equate to more than eight times the annual natural background radiation exposure.

Whilst CT angiography has shown promising results in the detection of bypass graft patency, a recent review arti-

cle concluded that there is a lack of evidence-based data to support its use for evaluation of native vessels in patients presenting with chest pain[30]. CT angiography may be a helpful non-invasive imaging tool in evaluation of bypass grafts on a non-urgent outpatient basis, but clinical trials are needed before it can be used as a tool to evaluate native vessels in patients presenting acutely.

Study limitations

Image quality is highly dependent upon adequate heart rate control, with a great reduction in image quality in subjects with a heart rate of greater than 70 beats per minute, due to diastolic motion artefacts. While bypass grafts are less susceptible to cardiac motion artefacts than native vessels, this can still be an issue, in particular in posterior vessels, such as grafts to the circumflex artery. Not all of the patients who were recruited were on β -blockade therapy, which meant that image quality was in some cases suboptimal due to diastolic motion artefacts. In order to overcome this major limitation, it would have been helpful to have administered a short acting β -blocker prior to scanning. Additionally, in those patients who had IMA grafts, the increased scan volume necessitated a long breath hold. In some patients, this led to a degree of respiratory artefacts towards the end of the scan time, which tended to coincide with the base of the heart and therefore the distal graft anastomoses.

The use of 16 slice CT scanners has been superseded by newer 64 slice scanners, which have the advantage of narrow collimation and reduced scan times. Meyer *et al* report reliable assessment of graft patency and stenoses in unselected populations using 64 slice scanners[31]. Furthermore, Zhang *et al* highlight improved rate of evaluation of proximal anastomosis, graft, distal anastomosis and run off vessel for 64 slice scanners in comparison to 16 slice CT[32].

Conclusion

In line with recent studies, we can confirm that MDCT is highly specific for the detection of bypass graft patency. It provides a safe, fast and efficient means of imaging coronary artery bypass grafts but with the disadvantage of a high radiation dose. The introduction of new 64 slice MDCT scanners will result in shorter scan times and may

Table 4: Characteristics of studies assessing non-invasive imaging of coronary artery bypass grafts.

	Achenbach et al	Engleman et al	Engleman et al	Ropers et al	Ko et al	Marano et al	Schlosser et al	Martuscelli et al	Moore et al	Chiurlia et al	Houslay et al	Pooled data
Year of publication	1997	1997	2000	2001	2003	2004	2004	2004	2005	2005	2005	
Method	Electron beam CT	Spiral CT	Spiral CT	Spiral CT	4 slice CT	4 slice CT	16 slice CT	16 slice CT	4 slice CT	16 slice CT	16 slice CT	
No. of patients	25	49	24	65	39	57	51	96	50	52	50	
Mean age	64	61	61	67	60	65	65	62	69	63	66	
Sex (% male)	92	92	92	82	74	95	76	83%	76	87	86	
No. grafts	54	134	78	182	115	122	131	251	150	165	116	1498
IMA	1	42	20	20	40	95	40	85	38	46	35	462
SVG	53	92	58	162	54	27	91	166	112	117	77	1009
other					21					2	4	27
% vein grafts	98%	69%	74%	89%	47%	22%	69%	66%	66%	70%	66%	
Mean graft age (yrs)	6.9	1.8	2.1	7.6	1.2	4.8	5.6	7	8	7.9	7.0	
Sensitivity	100%	92%	90.1%	97%	93%	93%	96%	100%	91%	100%	93%	96%
Specificity	100%	97%	100%	98%	99%	98%	95%	100%	100%	100%	100%	99%
PPV	100%	99%	100%	97%	93%	93%	81%	100%	100%	100%	100%	99%
NPV	100%	78%	74%	98%	99%	98%	99%	100%	96%	100%	85%	95%
Accuracy	100%	93%	92%	98%	98%	97%	95%	100%	97%	100%	95%	97%

IMA: internal mammary artery; SVG: saphenous vein graft; PPV: positive predictive value; NPV: negative predictive value.

further improve image quality that in turn may enable non-invasive imaging to become the mainstay of assessment of graft patency in the future.

Competing interests

The author(s) declare that they have no competing interests.

Authors' contributions

EH carried out the recruitment and running of the study, performed the statistical analysis and drafted the manuscript. TL performed the CT scans, the post-processing and reconstruction of scan data. AS participated in study recruitment and co-ordination of study patients. NU advised regarding data interpretation. GM interpreted and was involved in post-processing of CT scan data and was involved in study design. DN conceived of the study and participated in its design and co-ordination and helped to draft the manuscript. All authors read and approved the final manuscript.

Acknowledgements

Grant Support: Chief Scientist Office of the Scottish Executive NHS Cardiovascular disease/Stroke program support grant (Ref. No. 906444).

References

- Garrett HE, Dennis EW, DeBaake ME: **Aortocoronary bypass with saphenous vein graft. Seven-year follow-up.** *Jama* 1973, **223**:792-794.
- Davis KB, Chaitman B, Ryan T, Bittner V, Kennedy JW: **Comparison of 15-year survival for men and women after initial medical or surgical treatment for coronary artery disease: a CASS registry study. Coronary Artery Surgery Study.** *J Am Coll Cardiol* 1995, **25**:1000-1009.
- Fitzgibbon GM, Kafka HP, Leach AJ, Keon WJ, Hooper GD, Burton JR: **Coronary bypass graft fate and patient outcome: angiographic follow-up of 5,065 grafts related to survival and reoperation in 1,388 patients during 25 years.** *J Am Coll Cardiol* 1996, **28**:616-626.
- Barner HB, Standeven JW, Reese J: **Twelve-year experience with internal mammary artery for coronary artery bypass.** *J Thorac Cardiovasc Surg* 1985, **90**:668-675.
- Cameron A, Davis KB, Green G, Schaff HV: **Coronary bypass surgery with internal-thoracic-artery grafts--effects on survival over a 15-year period.** *N Engl J Med* 1996, **334**:216-219.
- Lie JT, Lawrie GM, Morris GC Jr.: **Aortocoronary bypass saphenous vein graft atherosclerosis. Anatomic study of 99 vein grafts from normal and hyperlipoproteinemic patients up to 75 months postoperatively.** *Am J Cardiol* 1977, **40**:906-914.
- Bourassa MG, Fisher LD, Campeau L, Gillespie MJ, McConney M, Lesperance J: **Long-term fate of bypass grafts: the Coronary Artery Surgery Study (CASS) and Montreal Heart Institute experiences.** *Circulation* 1985, **72**:V71-8.
- Gobel FL, Stewart WJ, Campeau L, Hickey A, Herd JA, Forman S, White CW, Rosenberg Y: **Safety of coronary arteriography in clinically stable patients following coronary bypass surgery. Post CABG Clinical Trial Investigators.** *Cathet Cardiovasc Diagn* 1998, **45**:376-381.
- Brundage BH, Lipton MJ, Herfkens RJ, Berninger WH, Redington RW, Chatterjee K, Carlsson E: **Detection of patent coronary bypass grafts by computed tomography. A preliminary report.** *Circulation* 1980, **61**:826-831.
- Guthaner DF, Brody WR, Ricci M, Oyer PE, Wexler L: **The use of computed tomography in the diagnosis of coronary artery bypass graft patency.** *Cardiovasc Intervent Radiol* 1980, **3**:3-8.
- Engelmann MG, von Smekal A, Knez A, Kurzinger E, Huehns TY, Hofling B, Reiser M: **Accuracy of spiral computed tomography for identifying arterial and venous coronary graft patency.** *Am J Cardiol* 1997, **80**:569-574.
- Engelmann MG, Knez A, von Smekal A, Wintersperger BJ, Huehns TY, Hofling B, Reiser MF, Steinbeck G: **Non-invasive coronary bypass graft imaging after multivessel revascularisation.** *Int J Cardiol* 2000, **76**:65-74.
- Nieman K, Oudkerk M, Rensing BJ, van Ooijen P, Munne A, van Geuns RJ, de Feyter PJ: **Coronary angiography with multi-slice computed tomography.** *Lancet* 2001, **357**:599-603.
- Ko YG, Choi DH, Jang YS, Chung NS, Shim WH, Cho SY, Yoo KJ, Chang BC, Choi BV: **Assessment of coronary artery bypass graft patency by multislice computed tomography.** *Yonsei Med J* 2003, **44**:438-444.
- Marano R, Storto ML, Maddestra N, Bonomo L: **Non-invasive assessment of coronary artery bypass graft with retrospectively ECG-gated four-row multi-detector spiral computed tomography.** *Eur Radiol* 2004.
- Burgstahler C, Kuettner A, Kopp AF, Herdeg C, Martensen J, Clausen CD, Schroeder S: **Non-invasive evaluation of coronary artery bypass grafts using multi-slice computed tomography: initial clinical experience.** *Int J Cardiol* 2003, **90**:275-280.
- Dewey M, Lembcke A, Enzweiler C, Hamm B, Rogalla P: **Isotropic half-millimeter angiography of coronary artery bypass grafts with 16-slice computed tomography.** *Ann Thorac Surg* 2004, **77**:800-804.
- Schlösser T, Konorza T, Hunold P, Kuhl H, Schmermund A, Barkhausen J: **Noninvasive visualization of coronary artery bypass grafts using 16-detector row computed tomography.** *J Am Coll Cardiol* 2004, **44**:1224-1229.
- Willmann JK, Weishaupt D, Kobza R, Verdun FR, Seifert B, Marincek B, Boehm T: **Coronary artery bypass grafts: ECG-gated multi-detector row CT angiography--influence of image reconstruction interval on graft visibility.** *Radiology* 2004, **232**:568-577.
- Song MH, Ito T, Watanabe T, Nakamura H: **Multidetector computed tomography versus coronary angiogram in evaluation of coronary artery bypass grafts.** *Ann Thorac Surg* 2005, **79**:585-588.
- Hoshi T, Yamauchi T, Kanauchi T, Konno M, Imai K, Suwa J, Onoguchi K, Hashimoto K, Horie T: **[Three-dimensional computed tomography angiography of coronary artery bypass graft with electron beam tomography].** *J Cardiol* 2001, **38**:197-202.
- Ha JW, Cho SY, Shim WH, Chung N, Jang Y, Lee HM, Choe KO, Chung WJ, Choi SH, Yoo KJ, Kang MS: **Noninvasive evaluation of coronary artery bypass graft patency using three-dimensional angiography obtained with contrast-enhanced electron beam CT.** *AJR Am J Roentgenol* 1999, **172**:1055-1059.
- Ropers D, Ulzheimer S, Wenkel E, Baum U, Giesler T, Derlien H, Moshage W, Bautz WA, Daniel WG, Kalender WA, Achenbach S: **Investigation of aortocoronary artery bypass grafts by multislice spiral computed tomography with electrocardiographic-gated image reconstruction.** *Am J Cardiol* 2001, **88**:792-795.
- Achenbach S, Moshage W, Ropers D, Nossen J, Bachmann K: **Non-invasive, three-dimensional visualization of coronary artery bypass grafts by electron beam tomography.** *Am J Cardiol* 1997, **79**:856-861.
- Moore RK, Sampson C, MacDonald S, Moynahan C, Groves D, Chester MR: **Coronary artery bypass graft imaging using ECG-gated multislice computed tomography: comparison with catheter angiography.** *Clin Radiol* 2005, **60**:990-998.
- Martuscelli E, Romagnoli A, D'Eliseo A, Tomassini M, Razzini C, Sperandio M, Simonetti G, Romeo F, Mehta JL: **Evaluation of venous and arterial conduit patency by 16-slice spiral computed tomography.** *Circulation* 2004, **110**:3234-3238.
- Chiurlia E, Menozzi M, Ratti C, Romagnoli R, Modena MG: **Follow-up of Coronary Artery Bypass Graft Patency by Multislice Computed Tomography.** *Am J Cardiol* 2005, **95**:1094-1097.
- Nieman K, Pattynama PMT, Rensing BJ, van Geuns RJM, de Feyter PJ: **Evaluation of Patients after Coronary Artery Bypass Surgery: CT Angiographic Assessment of Grafts and Coronary Arteries** 10.1148/radiol.2293020856. *Radiology* 2003, **229**:749-756.
- Pierce DA, Shimizu Y, Preston DL, Vaeth M, Mabuchi K: **Studies of the mortality of atomic bomb survivors. Report 12, Part I. Cancer: 1950-1990.** *Radiat Res* 1996, **146**:1-27.

30. Schoenhagen P: **The role of coronary CT angiography (CTA) for patients presenting with acute chest pain. Defining problem-specific, evidence-based indications of a novel imaging modality.** *Int J Cardiovasc Imaging* 2007.
31. Meyer TS, Martinoff S, Hadamitzky M, Will A, Kastrati A, Schomig A, Hausleiter J: **Improved noninvasive assessment of coronary artery bypass grafts with 64-slice computed tomographic angiography in an unselected patient population.** *J Am Coll Cardiol* 2007, **49**:946-950.
32. Zhang ZH, Jin ZY, Kong LY, Wang YN, Song L, Wang Y, Wang LH, Zhao WM, Mou WB, Zhang LR, Li DJ, Lin SB, Zhang SY, Miao Q: **[Comparison of coronary artery bypass graft imaging between 64-slice and 16-slice spiral CT].** *Zhongguo Yi Xue Ke Xue Yuan Xue Bao* 2006, **28**:21-25.

Publish with **BioMed Central** and every scientist can read your work free of charge

"BioMed Central will be the most significant development for disseminating the results of biomedical research in our lifetime."

Sir Paul Nurse, Cancer Research UK

Your research papers will be:

- available free of charge to the entire biomedical community
- peer reviewed and published immediately upon acceptance
- cited in PubMed and archived on PubMed Central
- yours — you keep the copyright

Submit your manuscript here:
http://www.biomedcentral.com/info/publishing_adv.asp

