



THE UNIVERSITY *of* EDINBURGH

Edinburgh Research Explorer

Structural brain changes in first episode Schizophrenia compared with Fronto-Temporal Lobar Degeneration: a meta-analysis

Citation for published version:

Olabi, B, Ellison-Wright, I, Bullmore, E & Lawrie, SM 2012, 'Structural brain changes in first episode Schizophrenia compared with Fronto-Temporal Lobar Degeneration: a meta-analysis', *BMC Psychiatry*, vol. 12, ARTN 104. <https://doi.org/10.1186/1471-244X-12-104>

Digital Object Identifier (DOI):

[10.1186/1471-244X-12-104](https://doi.org/10.1186/1471-244X-12-104)

Link:

[Link to publication record in Edinburgh Research Explorer](#)

Document Version:

Publisher's PDF, also known as Version of record

Published In:

BMC Psychiatry

Publisher Rights Statement:

© 2012 Olabi et al.; licensee BioMed Central Ltd.

This is an Open Access article distributed under the terms of the Creative Commons Attribution License (<http://creativecommons.org/licenses/by/2.0>), which permits unrestricted use, distribution, and reproduction in any medium, provided the original work is properly cited.

General rights

Copyright for the publications made accessible via the Edinburgh Research Explorer is retained by the author(s) and / or other copyright owners and it is a condition of accessing these publications that users recognise and abide by the legal requirements associated with these rights.

Take down policy

The University of Edinburgh has made every reasonable effort to ensure that Edinburgh Research Explorer content complies with UK legislation. If you believe that the public display of this file breaches copyright please contact openaccess@ed.ac.uk providing details, and we will remove access to the work immediately and investigate your claim.



RESEARCH ARTICLE

Open Access

Structural brain changes in first episode Schizophrenia compared with Fronto-Temporal Lobar Degeneration: a meta-analysis

Bayanne Olabi^{1*}, Ian Ellison-Wright², Ed Bullmore^{3,4} and Stephen M Lawrie¹

Abstract

Background: The authors sought to compare gray matter changes in First Episode Schizophrenia (FES) compared with Fronto-Temporal Lobar Degeneration (FTLD) using meta-analytic methods applied to neuro-imaging studies.

Methods: A systematic search was conducted for published, structural voxel-based morphometric MRI studies in patients with FES or FTLD. Data were combined using anatomical likelihood estimation (ALE) to determine the extent of gray matter decreases and analysed to ascertain the degree of overlap in the spatial distribution of brain changes in both diseases.

Results: Data were extracted from 18 FES studies (including a total of 555 patients and 621 comparison subjects) and 20 studies of FTLD or related disorders (including a total of 311 patients and 431 comparison subjects). The similarity in spatial overlap of brain changes in the two disorders was significant ($p = 0.001$). Gray matter deficits common to both disorders included bilateral caudate, left insula and bilateral uncus regions.

Conclusions: There is a significant overlap in the distribution of structural brain changes in First Episode Schizophrenia and Fronto-Temporal Lobar Degeneration. This may reflect overlapping aetiologies, or a common vulnerability of these regions to the distinct aetio-pathological processes in the two disorders.

Keywords: Schizophrenia/pathology, FTLD/pathology, Meta-analysis, Magnetic resonance imaging/methods, Humans, Brain/pathology, Brain mapping, Imaging processing, Computer-Assisted/methods

Background

Schizophrenia is a disorder characterised by positive symptoms (hallucinations and delusions), thought disorder and negative symptoms (such as apathy). Brain imaging studies have identified structural changes both early in the presentation of the illness and more extensive changes later in the course of the illness [1]. The distribution of changes has been replicated between studies [2], and may be considered a 'structural signature' of schizophrenia within the brain. However, an adequate explanation for this spatial distribution remains elusive. Models have been proposed involving genetic factors coding neuro-protein variants resulting in abnormal development of limbic and frontal-temporal-

subcortical networks [3]. However, it remains uncertain which neuro-chemical pathways are responsible and how they cause the spatial changes.

FTLD is characterised by declines in social function, interpersonal conduct, emotional blunting, speech and language abnormalities and loss of insight [4]. It is associated with degeneration of the prefrontal and anterior temporal cortices [5]. However, the topographical distribution of structural brain changes is heterogeneous amongst different patient groups, reflecting behavioral and pathological variants. Although the most common histological feature is tauopathy [6], over half of all patients, including those with a family history of the condition, have no abnormality in the tau gene or protein [7], consistent with pathological and aetiological heterogeneity.

In this study, we investigate whether there is overlap in the distribution of brain changes in First Episode

* Correspondence: b.olabi@sms.ed.ac.uk

¹Division of Psychiatry, School of Molecular and Clinical Medicine, University of Edinburgh, Royal Edinburgh Hospital, Edinburgh EH10 5HF, UK
Full list of author information is available at the end of the article

Schizophrenia (FES) and Fronto-Temporal Lobar Degeneration (FTLD). There is evidence for similarities in clinical, neuropsychological and neuroimaging findings in patients with FTLD and schizophrenia [8]. In some cases, patients with FTLD have been diagnosed with a schizophrenia-like psychotic illness years before the dementia diagnosis is made [9]. Echopraxia, echolalia, aprosody of speech, utilisation behavior, 'negative' symptoms, self-neglect, and bizarre, compulsive, and stereotyped behaviors are well recognised in both disorders. Executive dysfunction with relative preservation of visual perception and spatial skills [7,10] and deficits in social cognition, theory of mind, empathy and affect recognition have been identified in both disorders [11].

Frontal, temporal and hippocampal atrophy [12,13] and regionally specific reductions in the anterior corpus callosum [14,15] and anterior hippocampus [16,17] have been described in MRI studies of both FTLD and schizophrenia. Frontal hypoperfusion on single photon emission tomography or positron emission tomography constitutes one of the imaging criteria for the diagnosis of frontotemporal dementia [18], and is also one of the most robust functional imaging findings in the schizophrenia literature in patients with chronic and first-episode illness [19]. There is also recent evidence that schizophrenia and FTLD co-occur in some families, suggesting the possibility of a common vulnerability to these disorders [20]. While the pathology of schizophrenia remains uncertain, there have been considerable advances in elucidating the complex and heterogeneous pathology of FTLD [21,22]. We have chosen to examine FES rather than chronic schizophrenia because the structural changes in FES may more accurately reflect the pathological changes of the disorder, and may minimize the confounding effects of long-term medication and other aspects of chronic illness. Different antipsychotics have individual volumetric effects on brain structure [23,24] and therefore, patients with FES were used in order to reduce heterogeneity.

The aim of this review is to determine the distribution of brain changes in FTLD and FES, by employing an established meta-analytic technique (anatomical likelihood estimation, ALE) [25] that is widely used for coordinate-based meta-analyses of neuroimaging data by converting the co-ordinates of peak gray matter changes from multiple published studies into spatial probability maps. However, the accuracy and extent of these maps is dependent on the total number of peak co-ordinates available from published studies. Therefore, this study employs a new statistical approach to investigate the degree of spatial correspondence between the two disorders, taking into account the greater availability of data co-ordinates for FTLD than FES. The comparison of brain changes between an individual MRI scan and maps

for different disorders may become increasingly important for early diagnosis, as currently, diagnoses of psychiatric disorders are made on the basis of clinical manifestations and associated psychosocial disturbances. There are current initiatives to encourage the classification of mental disorders for research purposes, such as the RDoC (Research Domain Criteria) approach [26]. Several MRI-based studies have attempted to distinguish between patients and healthy subjects with high accuracy (ranging from 75 to 92%) [27]. Therefore, the statistical technique described in this paper for assessing spatial overlap may have wider clinical utility in the future.

Methods

The PRISMA (preferred reporting items for systematic reviews and meta-analyses) guidelines were followed to conduct this review [28].

Literature search

A comprehensive keyword search of EMBASE (from 1980), PsycINFO (from 1801) and Medline (from 1950), was conducted using the following search strategy. The following Boolean phrase was used: {[Magnetic Resonance Imaging] OR [MRI]} AND ([Schizophrenia] OR [schizo*] OR [FTLD] OR [Fronto-Temporal Lobar Degeneration] AND ([Voxel] OR [VBM])). Both free-text and expanded medical subject headings were used. The search strategy was supplemented using a cited reference search, and by inspecting the reference lists of included articles. The search was conducted in January 2011. No time span was specified for date of publication.

Criteria for inclusion/exclusion

Studies were considered for the review using the following inclusion criteria: 1) they were published in English as a peer-reviewed article (rather than a letter, abstract, or case report); 2) they compared a sample of formally diagnosed subjects with a group of unrelated healthy control subjects; 3) they utilized voxel-based analysis of gray matter in structural MRI scans to investigate differences in whole-brain; and 4) they reported the three-dimensional co-ordinates of changes in stereotactic space.

FTLD studies were considered if they consisted of subjects with Fronto-Temporal Lobar Degeneration or related diagnoses, such as Semantic Dementia. FES studies were considered if they included a group of subjects with schizophrenia or related diagnoses, specifically first episode schizoaffective disorder or psychosis. Only first-episode schizophrenia patients were included, therefore, papers must have documented that patients were experiencing symptoms related to psychosis without a prior

diagnosis without administration of prior antipsychotic medication in order to be included in our meta-analysis.

Studies were excluded if: 1) there were insufficient data to extract the number of subjects in each group; 2) there were fewer than five subjects in either the patient group or the comparison group; 3) the comparison groups consisted of patients with minor non-psychiatric illnesses; 4) the patient group in the schizophrenia studies consisted of subjects with child-onset schizophrenia or chronic schizophrenia beyond the stage of first-episode psychosis; 5) the studies used region-of-interest volumetric analyses, or the deformation- or tensor-based volumetric methods for measuring regional brain volumes; and 6) the data contributed to another publication, in which case the publication with the largest group size under study was selected.

Data abstraction

Data were extracted from two independent investigators (BO and IEW) and were double-checked. Information gathered from the studies included the authors, year of publication, demographic variables (number of subjects, age at baseline and gender), illness variables (diagnosis and duration of illness), and the reported stereotactic coordinates related to the comparisons between structural MRI scans of patients and controls from every selected study. Co-ordinates that were reported in the stereotactic space of the Montreal Neurological Institute (MNI) were converted to Talairach coordinates using the Lancaster transform (icbm2tal) in the GingerALE 2.0 program [29]. Talairach co-ordinates that had been generated by the Brett transform applied to statistical parametric mapping MNI co-ordinates were transformed back to MNI space in GingerALE and then to Talairach space using the Lancaster transform.

Statistical analysis

Meta-analyses were performed using the Talairach stereotactic coordinates derived from the included studies. Meta-analyses were carried out using GingerALE 2.0 [29]. This uses the technique of Activation Likelihood Estimation (ALE) [25] and permits weighting of studies in the meta-analysis, e.g. based on sample size. This modification of ALE treats the spatial conjunction of co-ordinates from separate studies as more significant than conjunction of co-ordinates from a single study. The probability values can then be interpreted on an image-wide basis after correction for multiple testing using the False Discovery Rate, a method which controls the proportion of type 1 errors (false positives) among significant results [30].

Descriptive meta-analyses were then performed to identify the distribution of brain changes in FES and

FTLD, when compared to control subjects. The overlap of these two distributions was measured.

Spatial overlap testing

We tested the overlap of the FTLD co-ordinates with the FES spatial map generated by ALE using a randomisation method based on our previous work hybridising ALE spatial techniques with GSMA (Genome Scan Meta-Analysis) statistical methods [31].

For each FTLD study, the reported loci of maximal anatomical difference were modeled as the peaks of three-dimensional Gaussian probability density functions with full-width half-maximum of 7 mm, within a brain mask of size N of linear dimension 2 mm. The voxels in this probability image were then ranked from N (highest probability) to 1 (lowest probability), giving voxels of equal probability a mean rank. This created a rank image for each study which was smoothed with a 7 mm Gaussian filter. This image was masked with the First Episode Schizophrenia spatial map generated by ALE and the total value of ranks within the mask was calculated. The total for all studies of ranks within the mask was calculated ('FES Mask Total').

A null distribution for the FES Mask Total result was derived by 1000 permutations of the same process, but using an equal number of co-ordinates for each study derived from a random uniform distribution of coordinates within the brain mask. The probability of a FES Mask Total under the null hypothesis was calculated as the proportion of permutations giving a value equal or greater than the actual value.

The data set being tested was included in the ranking of all known outcomes. The significance threshold was set at $p < 0.05$.

Results

The electronic literature search of the three databases yielded 396 articles, of which 181 were retrieved in full-text format. 56 studies were identified as being potentially appropriate to be included in the meta-analysis, and the inclusion and exclusion criteria was used throughout the selection process to yield 38 articles appropriate for use in the meta-analysis. Figure 1 displays a flow diagram that shows the reasons for exclusion at each stage of the selection process.

A total of eighteen FES studies and twenty FTLD studies were identified for inclusion in the meta-analysis (Table 1), having published MRI co-ordinates of gray matter changes in FES or FTLD patients and healthy controls [32-69]. The FES studies included a total of 555 patients and 621 comparison subjects, and the FTLD studies included a total of 311 patients and 431 comparison subjects. Among the FES patient group, the smallest size sample was 13 schizophrenia patients [44], and the



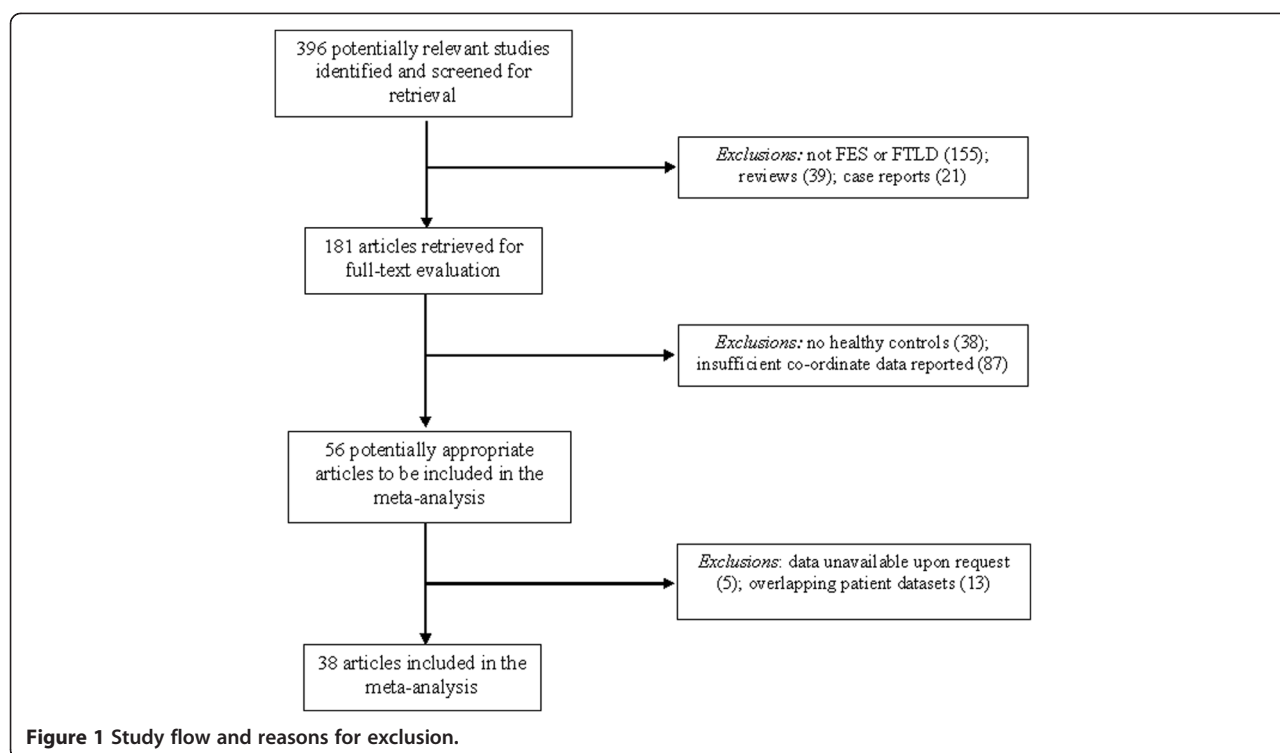

largest size sample was 68 schizophrenia patients [40]. Among the FTLD patient group, the smallest size sample was 6 patients [50,62], and the largest size sample was 51 patients [60]. All included studies were published from 2000 to 2010.

ALE meta-analyses

Eighteen FES studies included 185 co-ordinates of gray matter decreases. Meta-analysis of this data identified gray matter decreases in regions including bilateral head of caudate nucleus, bilateral insula, bilateral amygdala/uncus region and bilateral superior temporal region (Figure 2).

Twenty FTLD studies provided 260 co-ordinates of gray matter decreases. Meta-analysis of this data identified gray matter decreases in regions including bilateral head of caudate nucleus, bilateral insula, bilateral amygdala/uncus region and bilateral superior temporal region (Table 2, Figure 2).

Common changes in FES and FTLD

Gray matter decreases were present in both disorders in regions including bilateral caudate head, left insula and bilateral uncus region (Figure 3).

The spatial congruence between the disorders was estimated by percentage overlap. The FTLD map of gray matter decreases comprised 2450 voxels in a brain mask of 201069 voxels. The FES map of gray matter decreases comprised 888 voxels in a brain mask of 201069 voxels.

The overlap between the FTLD and FES maps was 124 voxels. Therefore the overlap of FTLD within FES was 14% (compared to an expected overlap of 1.2% if the FTLD map was randomly distributed in the brain mask). The overlap of FES within FTLD was 5% (compared to an expected overlap of 0.4% if the FES mask was randomly distributed in the brain mask). Applying the spatial overlap testing method, the overlap of the FTLD co-ordinates with the FES spatial map generated by ALE was significant ($p = 0.001$).

Discussion

In this study, we identified overlap in the distribution of brain changes in First Episode Schizophrenia (FES) and Fronto-Temporal Lobar Degeneration (FTLD). We found that the two disorders involved gray matter deficits in common regions ($p = 0.001$). These included the basal ganglia (bilateral caudate head), paralimbic (left insula) and limbic (bilateral uncus) regions, as shown in Figure 4. To our knowledge, this is the first meta-analysis that compares neuro-structural profiles between FES and FTLD. Our study presents a novel method using ALE analyses to derive a statistical test for the chance overlap of the spatial distribution of the two disorders.

One approach to investigating the spatial distribution of brain changes in schizophrenia involves conceptualising the disorder as affecting several neural sub-systems which are individually affected in other

Table 1 Studies included in the Meta-analyses

First author, Year of publication	Disorder type	Number of patients	Number of controls	Mean age of patients (yrs)	Mean age of controls (yrs)
FIRST EPISODE SCHIZOPHRENIA					
Berge, 2010 [32]	PNOS (FE)	21	20	24.8	25.3
Chua, 2007 [33]	SZ, SZF, BPSY (FE)	26	38	32.0	33.0
Douaud, 2007 [34]	SZ (FE)	25	25	16.5	16.2
Ebdrup, 2010 [35]	SZ (FE)	38	43	26.2	26.9
Jayakumar, 2005 [36]	SZ (FE)	18	18	24.9	25.7
Job, 2002 [37]	SZ (FE)	34	36	21.4	21.2
Kasparak, 2007 [38]	SZ (FE)	22	18	23.7	24.1
Kubicki, 2002 [39]	SZ (FE)	16	18	26.0	24.0
Lui, 2009 [40]	SZ (FE)	68	68	24.2	24.7
Meda, 2008 [41]	WPIC	22	21	25.1	26.2
Molina, 2010 [42]	SZ (FE)	30	41	25.8	29.4
Price, 2010 [43]	SCZ, SZA (FE)	48	47	26.2	24.8
Salgado-Pineda, 2003 [44]	SZ (FE)	13	13	23.8	23.4
Schaufelberger, 2007 [45]	SZ, SZF (FE)	62	94	27.6	30.2
Venkatasubramanian, 2010 [46]	SZ (FE)	30	27	30.1	27.4
Whitford, 2005 [47]	SZ (FES)	41	47	19.8	19.3
Witthaus, 2009 [48]	SZ (FES)	23	29	26.4	25.7
Yoshihara, 2008 [49]	SZ (FES)	18	18	15.8	15.8
Total (mean)		555 (30.8)	621 (34.5)	(24.4)	(24.5)
FRONTO-TEMPORAL LOBAR DEGENERATION					
Adlam, 2006 [50]	FTLD: SD, fPPA	6	12	62.8	65.0
Boccardi, 2005 [51]	FTLD	9	26	62.0	69.0
Boxer, 2003 [52]	FTLD: SD	11	15	66.2	69.6
Chang, 2005 [53]	FTLD: FTLD&ALS vs. ALS	10	10	64.5	49.9
Desgranges, 2007 [54]	FTLD: SD	10	17	65.7	65.8
Gee, 2003 [55]	FTLD	29	12	65.1	68.5
Gorno-Tempini, 2004 [56]	FTLD: SD	10	10	63.0	69.1
Grossman, 2004 [57]	FTLD	29	12	65.1	68.5
Kanda, 2008 [58]	FTLD: bvFTD	13	20	64.9	65.2
Kim, 2007 [59]	FTLD	14	61	63.3	68.0
Libon 2009 [60]	FTLD: bvFTD	51	43	61.3	n/av: age-matched
Massimo 2009 [61]	FTLD: disinhibition-predominant	4	10	63.6	64.1
Mummery 2000 [62]	FTLD: SD	6	14	60.5	62.0
Nestor 2003 [63]	FTLD: PNFA	7	10	71.5	65.9
Pardini 2009 [64]	FTLD: bvFTD	22	12	60.3	n/av: age-matched
Pereira 2009 [65]	FTLD: ubiquitin positive	9	25	64.0	63.8
Rabinovici 2007 [66]	FTLD	18	40	62.5	63.5
Rosen 2002 [67]	FTLD: bvFTD	20	20	61.8	62.3
Seeley 2008 [68]	FTLD: bvFTD CDR2-3	15	45	62.3	68.3

Table 1 Studies included in the Meta-analyses (Continued)

Williams 2005 [69]	FTLD	18	17	60.8	61.7
Total (mean)		311 (15.6)	431 (21.6)	(63.6)	(65.0)

All studies using voxel-based morphometry of gray matter compared a patient group with a comparison group. Abbreviations: *BPSY*, Brief Psychotic Disorder; *FE*, First episode; *PNOS*, Psychosis not otherwise specified; *SZ*, Schizophrenia; *SZA*, Schizo-affective disorder; *SZF*, Schizophreniform disorder; *WPIC*, Patients from the Western Psychiatric Institute and Clinic at the University of Pittsburgh; *FTLD*, Fronto-temporal Lobar Degeneration; *SD*, Semantic Dementia; *fPPA*, Fluent form of Primary Progressive Aphasia; *ALS*, Amyotrophic Lateral Sclerosis; *bvFTD*, behavioural / dysexecutive subtype of FTLD; *PNFA*, Progressive non-fluent Aphasia; *CDR*, Clinical Dementia Rating (range: 0.5 – 3); *n/av*, data not available.

neuro-psychiatric disorders with genetic or syndromal links to schizophrenia. For example, there is evidence that bipolar disorder and schizophrenia share susceptibility genes, and gray matter deficits of bipolar disorder overlap with those of schizophrenia but are more limited to paralimbic regions involved in emotion regulation [70-72]. Temporal lobe epilepsy is also associated with psychotic episodes with similarities to schizophrenia and is associated with gray matter deficits in limbic regions, overlapping with those of schizophrenia [73-75]. Autistic spectrum disorders and schizophrenia share gray matter deficits in the limbo-striato-thalamic circuitry [76], possibly reflecting shared genetic [77,78] and environmental [79-82] risk factors.

Previous results of meta-analyses and structural neuro-imaging studies of FES and FTLD

These results confirm those of previous meta-analyses of the two disorders, using smaller samples of primary studies. Several previous meta-analyses using ‘region-of-interest’ analyses have examined gray matter deficits in schizophrenia [83,84], with consistent findings of medial temporal lobe atrophy [85-88]. Patients with FES also have smaller whole-brain volume, with greater lateral ventricular volume [89]. Frontal [90,91] and temporal

[37] volumes have been reported to be smaller at first episode, and basal ganglia are also affected early in the illness [33,92]. The ALE method has also been used to investigate brain structural abnormalities in schizophrenia derived from studies using voxel-based morphometry analyses [1,93]. In a recent meta-analysis by Chan *et al.*, patients with FES had lower gray matter volumes in frontal, temporal, striatal, and cerebellar regions compared with both control subjects and people who are at genetically high-risk of developing schizophrenia [94]. They mapped progressive changes from the high-risk stage to the first-episode stage, clarifying potential markers for disease risk (anterior cingulate and right insula volume reduction) and for disease onset (caudate volume reduction) [94].

In FTLD, a meta-analysis of voxel-based morphometry studies found predominant frontal and temporal lobe involvement, with specific patterns of atrophy in the three clinical subtypes of FTLD, namely, FTD (frontotemporal dementia), SD (semantic dementia) and PNFA (progressive non-fluent aphasia) [95]. Correspondingly, diagnostic criteria for FTLD create a ‘triple dissociation’ of these subtypes with a high diagnostic accuracy clinically [96]. The clinical characteristics of each subtype of FTLD correspond well with the neuroanatomical deficits found.

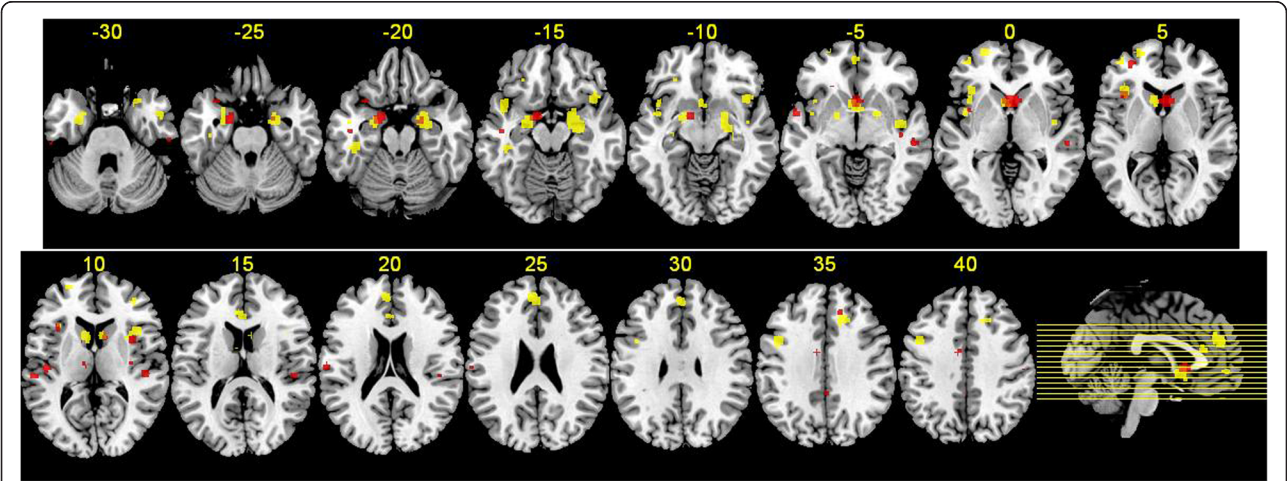

Figure 2 Regions of gray matter change in FES and FTLD subjects. Regions of gray matter decreases in FES subjects compared with controls (red), regions of gray matter decreases in FTLD subjects compared with controls (yellow), and overlapping regions of gray matter decreases controls (orange), displayed on a brain template. The left side of the image represents the left side of the brain. The Talairach level (z co-ordinate) is given above each horizontal slice.

Table 2 Regions of gray matter decreases in FES and FTL subjects compared with controls

Cluster			Region	Talairach coordinates			Value	Volume (mm ³)
				x	y	z		
FIRST EPISODE SCHIZOPHRENIA								
1	R/L	Caudate		2	14	0	0.0046	1624
	R	Caudate		10	10	12	0.0017	
2	L	Uncus		−18	−2	−22	0.0031	1272
	L	Amygdala		−12	0	−14	0.0028	
3	R	Superior temporal gyrus		48	−24	10	0.0019	400
	R	Superior temporal gyrus		48	−26	16	0.0018	
4	L	Insula		−36	20	6	0.0025	376
5	L	Transverse temporal gyrus		−46	−18	10	0.0021	288
6	R	Middle temporal gyrus		54	−26	−2	0.0022	272
7	L	Superior temporal gyrus		−58	−26	12	0.0021	272
8	L	Superior temporal gyrus		−56	2	−4	0.0021	216
9	R	Insula		36	8	10	0.0021	216
10	R	Parietal lobe: Postcentral gyrus		54	−20	44	0.0022	216
11	L	Frontal lobe: Middle frontal gyrus		−30	50	4	0.002	200
12	L	Frontal lobe: Inferior frontal gyrus		−22	28	−6	0.0018	184
13	L	Parietal lobe: Postcentral gyrus		−60	−18	20	0.002	184
14	R	Amygdala / Uncus		20	−4	−22	0.002	168
15	L	Superior temporal gyrus		−32	14	−22	0.0019	152
16	L	Inferior temporal gyrus		−46	−14	−18	0.002	152
17	L	Cingulate gyrus		−8	−4	38	0.002	152
18	R	Insula / Claustrum		34	−14	12	0.0018	136
19	R	Medial frontal gyrus (BA 8)		14	34	36	0.0017	136
20	L	Cingulate gyrus		0	−42	38	0.0016	112
21	R	Medial frontal gyrus (BA 6)		6	6	48	0.0017	112
FRONTO-TEMPORAL LOBE DEGENERATION								
1	R	Amygdala / Uncus		22	−4	−20	0.0029	3744
	R	Globus Pallidus region		20	2	−4	0.0024	
	R	Hippocampus / Parahippocampus		28	−20	−10	0.0015	
2	L	Amygdala / Parahippocampus		−22	−6	−16	0.0027	2336
	L	Globus Pallidus region		−18	0	−6	0.0025	
	L	Uncus		−26	−4	−28	0.002	
3	L	Anterior cingulate		−2	10	−4	0.0024	2144
	L	Caudate		−8	10	10	0.0022	
	L	Caudate		−6	2	14	0.0015	
4	L	Frontal lobe: Medial frontal gyrus (BA 9)		−4	48	24	0.003	1256
5	L	Frontal lobe: Inferior frontal gyrus		−36	24	4	0.0022	936
	L	Insula		−38	14	0	0.0016	
6	L	Superior temporal gyrus		−42	12	−14	0.0021	896
	L	Superior temporal gyrus		−44	2	−12	0.0018	
7	R	Frontal lobe: Inferior frontal gyrus		42	16	−12	0.003	880
8	L	Frontal lobe: Middle frontal gyrus		−44	8	38	0.0032	784
9	R	Frontal lobe: Inferior frontal gyrus		42	16	12	0.0025	768

Table 2 Regions of gray matter decreases in FES and FTLD subjects compared with controls (Continued)

10	L	Frontal lobe: Superior frontal gyrus	-22	60	2	0.0023	704
	L	Frontal lobe: Superior frontal gyrus	-24	56	12	0.0017	
11	R	Cingulate gyrus	16	26	36	0.0025	576
12	R	Insula	42	-6	-4	0.0021	568
13	L	Temporal lobe: fusiform gyrus	-42	-30	-18	0.0027	520
14	L	Frontal lobe: Middle frontal gyrus	-22	18	50	0.0027	496
15	L	Anterior cingulate	-2	32	16	0.002	400
16	R	Caudate	8	12	12	0.0024	376
17	R	Middle temporal gyrus	48	2	-28	0.0024	312
18	L	Frontal lobe: Inferior frontal gyrus	-40	52	2	0.0024	232
19	L	Frontal lobe: Middle frontal gyrus	-28	34	-14	0.002	224
20	L	Insula	-42	2	0	0.0017	216
21	L	Parietal lobe (BA 7)	-20	-46	58	0.0023	216
22	L	Frontal lobe: Medial frontal gyrus (BA 10)	0	54	-4	0.0018	192
23	R	Superior temporal gyrus	28	14	-30	0.0016	176
24	L	Uncus	-34	-16	-34	0.0017	136
25	R	Cerebellum: Anterior lobe	48	-36	-28	0.0023	136
26	R	Frontal lobe: Middle frontal gyrus	36	44	8	0.0017	120
27	R	Uncus	28	-10	-32	0.0016	112

Functional significance of implicated regions and symptoms of FES and FTLD

The involvement of the basal ganglia (bilateral gray matter decreases in the caudate head in both disorders) agrees with Middleton and Strick's prediction that abnormalities within cortico-striatal circuits may

underlie neuropsychiatric symptoms [97,98]. Anatomical studies have revealed discrete connections between the basal ganglia and the cerebral cortex, reciprocally interconnecting a large and diverse set of cortical areas [99]. Dysregulation and abnormal dopaminergic transmission in these loops may contribute to hyperkinetic

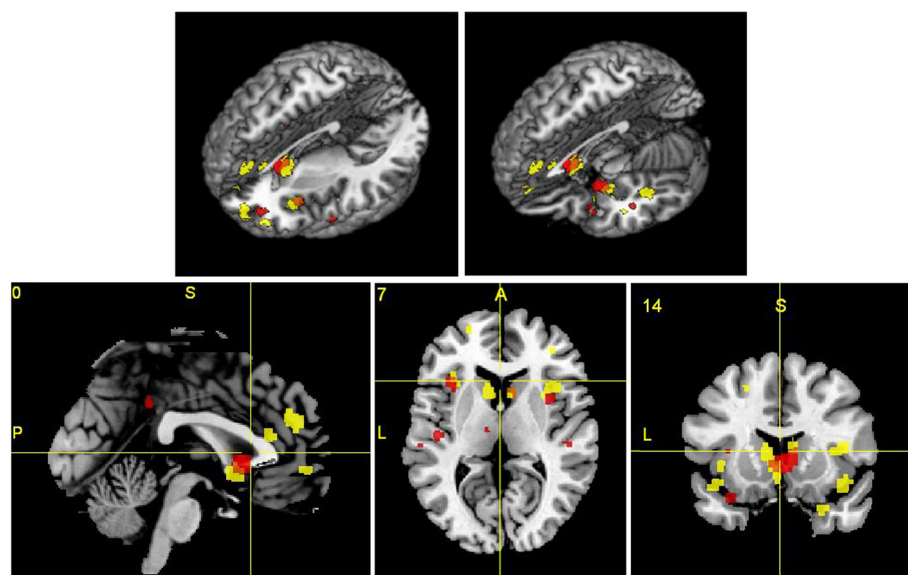

Figure 3 Gray matter deficits in FES subjects (red) and FTLD subjects (yellow). Congruent changes in both disorders are shown in orange. Brain changes are shown in three-dimensional views with brain sections removed (A, B), a sagittal plane (C), an axial plane (D) and a coronal plane (E). The Talairach co-ordinate for each plane is given above each image (C, D, E) (P = posterior, A = anterior, S = superior, L = left).



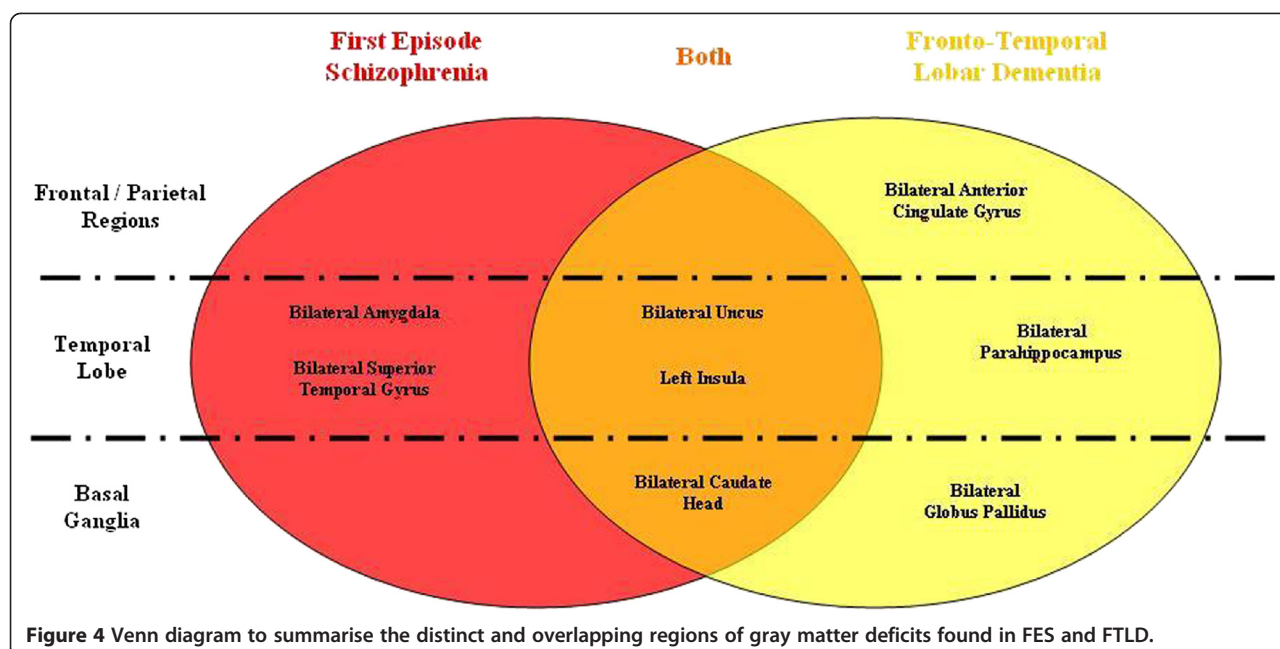

movements as well as cognitive impairments [100-102]. Robbins [103] proposed that the heterogeneous range of core symptoms associated with psychosis, appearing to be associated with a range of structural and functional abnormalities, might be explained by a fronto-striatal hypothesis, where an altered balance in the flow of information between through the basal ganglia could explain the seemingly disparate symptoms and characteristics of schizophrenia and psychotic episodes in FTLD. Our results indicate that the basal ganglia loop in particular incorporating the head of the caudate nucleus, are affected by FES and FTLD, which may at least partly explain their shared symptoms.

Our findings reveal that both disorders are characterised by reduced volumes of various paralimbic and limbic structures. Neuroanatomists and cytoarchitectologists have grouped the regions shown to be affected in FES and FTLD, namely the superior temporal gyrus (temporal pole), rostral and caudal anterior cingulate, posterior cingulate, orbital frontal cortex, insula, and parahippocampal regions, into the paralimbic cortex [104,105]. There is documented evidence to support paralimbic dysfunction in various psychiatric disorders, namely psychopathy [106], bipolar disorder [72], psychotic symptoms in depressive disorder [107] and attention deficit hyperactivity disorder [108]. Our results also indicate that both disorders are characterised by reduced caudate size, lesions of which cause impairments in learning, memory [109] and behaviour through the selection of appropriate sub-goals based on an evaluation of action-outcomes [110]. This may reflect the common symptomatology between the two disorders.

Explanation for congruence

Various explanations need to be considered for the overlap in gray matter deficits between the two disorders. Firstly, the result could be due to coincidence. However, we have applied a statistical test to the spatial congruence which suggests that this is highly unlikely (the p value for the null hypothesis of a random distribution of FTLD co-ordinates within the FES spatial map was $p = 0.001$). Secondly, the symptoms of neuropsychiatric disorders are related to the anatomy of the brain pathology. Therefore, the selection of schizophrenia and FTLD, which share certain symptoms (as described above) may constrain the anatomical findings towards certain brain regions, in the absence of any other more meaningful connection between the neuropathology of the two disorders. The evidence that schizophrenia and FTLD co-occur in some families [6] suggests the possibility of a more fundamental connection between the two disorders. Thirdly, the neuropathology of the two disorders may be (at the neurochemical pathway level) distinct but the common network identified in this study may be 'a final common pathway' in the pathological process of both disorders, or a common reaction to such processes.

Limitations

There are limitations of this meta-analysis. Firstly, by meta-analysing co-ordinates of maximum change from primary studies there is a loss of spatial information. This reduces the spatial resolution of the results. Secondly, as more primary studies are published the distribution of changes in each disorder may become more

extensive as there is improved power to detect changes. Thirdly, there are alternative approaches for investigating spatial overlap of two disorders. For example, Yu *et al.*, used a post-hoc meta-analytic estimation of the extent to which gray matter compares with controls in bipolar disorder and schizophrenia by using a modification of the ALE method [71]. Lastly, the mean age of patients with FES was 24.4 years, whereas in FTLT, the mean age was 63.6 years (Table 1). There are no validated methods to account for these differences in an ALE meta-analysis, and it is possible that some of the results may have been affected by "normal" structural brain aging processes [111]. Anatomical likelihood estimation analyses are a relatively novel and changing technique, and as time progresses, standardisation of meta-analysis techniques will help researchers evaluate results from different studies more objectively.

Future directions

In the future, localized gray matter deficits detected via the above analyses may be combined with those identified in activation studies of cognitive deficits in schizophrenia and FTLT, in order to understand the correlation between functional and structural connectivity in both disorders. For example, the structural MRI gray matter deficits could be used as nodes for a network analysis [112], as can now be done on individual scans [113], which may be utilized to investigate and compare functional connectivity changes in FES and FTLT.

Conclusions

In summary, we reviewed data from 18 FES studies and 20 studies of FTLT that used voxel-based morphometry to identify common structural brain abnormalities. The brain regions found to be significantly affected included gray matter deficits in the bilateral caudate, left insula and bilateral uncus regions. The overlap in distribution of the disorders does not necessarily indicate a fundamental sharing of neurochemical pathology between FES and FTLT. However, we propose that the emerging genetic, pathological and clinical typology of FTLT may provide a model for the deconstruction of subtypes of schizophrenia.

Competing interests

BO, IEW and SML disclose that they have no competing interests. EB is employed half-time by GlaxoSmithKline (GSK) and half-time by the University of Cambridge and is a stockholder in GSK.

Authors' contributions

BO and IEW devised the study and wrote the first draft of the manuscript. BO ascertained the studies and extracted the data. IEW checked and analysed the data. EB and SML participated in the design and coordination and helped to draft the manuscript. All authors read and approved the final manuscript.

Acknowledgements

The listed authors were solely involved in the designing the study, data acquisition, analysis and interpretation, as well as drafting and revising the manuscript, with no external contributions. SML has received financial support from Pfizer (formerly Wyeth) in relation to imaging studies of people with schizophrenia, but this played no role in influencing this study.

Author details

¹Division of Psychiatry, School of Molecular and Clinical Medicine, University of Edinburgh, Royal Edinburgh Hospital, Edinburgh EH10 5HF, UK. ²Avon and Wiltshire Mental Health Partnership NHS Trust, Salisbury, UK. ³Department of Psychiatry, Behavioral & Clinical Neuroscience Institute, University of Cambridge, Cambridge, UK. ⁴Cambridgeshire & Peterborough NHS Foundation Trust, Cambridge, UK.

Received: 29 December 2011 Accepted: 31 July 2012

Published: 7 August 2012

References

1. Ellison-Wright I, Glahn DC, Laird AR, Thelen SM, Bullmore E: **The anatomy of first-episode and chronic schizophrenia: an anatomical likelihood estimation meta-analysis.** *Am J Psychiatry* 2008, **165**(8):1015–23.
2. Keshavan MS, Tandon R, Boutros NN, Nasrallah HA: **Schizophrenia, "just the facts": what we know in 2008 Part 3: neurobiology.** *Schizophr Res* 2008, **106**(2–3):89–107.
3. Goghari VM, Sponheim SR, MacDonald AW 3rd: **The functional neuroanatomy of symptom dimensions in schizophrenia: a qualitative and quantitative review of a persistent question.** *Neurosci Biobehav Rev* 2010, **34**(3):468–86.
4. Neary D, Snowden JS, Gustafson L, Passant U, Stuss D, Black S, Freedman M, Kertesz A, Robert PH, Albert M, Boone K, Miller BL, Cummings J, Benson DF: **Frontotemporal lobar degeneration: a consensus on clinical diagnostic criteria.** *Neurology* 1998, **51**:1546–54.
5. Mohandas E, Rajmohan V: **Frontotemporal dementia: An updated overview.** *Indian J Psychiatry* 2009, **51**(Suppl 1):S65–9.
6. Taniguchi S, McDonagh AM, Pickering-Brown SM, Umeda Y, Iwatsubo T, Hasegawa M, Mann DM: **The neuropathology of frontotemporal lobar degeneration with respect to the cytological and biochemical characteristics of tau protein.** *Neuropath Appl Neurobiol* 2004, **30**:1–18.
7. Neary D, Snowden J, Mann D: **Frontotemporal dementia.** *Lancet Neurol* 2005, **4**:771–80.
8. Momeni P, Wickremaratchi MM, Bell J, Arnold R, Beer R, Hardy J, Revesz T, Neal JW, Morris HR: **Familial early onset frontotemporal dementia caused by a novel S356T MAPT mutation, initially diagnosed as schizophrenia.** *Clin Neurol Neurosurg* 2010, **112**(10):917–20.
9. Velakoulis D, Walterfang M, Mocellin R, Pantelis C, McLean C: **Frontotemporal dementia presenting as schizophrenia-like psychosis in young people: clinicopathological series and review of cases.** *Br J Psychiatry* 2009, **194**(4):298–305.
10. Pantelis C, Barnes TR, Nelson HE, Tanner S, Weatherley L, Owen AM, Robbins TW: **Frontal-striatal cognitive deficits in patients with chronic schizophrenia.** *Brain* 1997, **120**(Pt 10):1823–43.
11. Shamay-Tsoory SG, Aharon-Peretz J, Levkovitz Y: **The neuroanatomical basis of affective mentalizing in schizophrenia: comparison of patients with schizophrenia and patients with localized prefrontal lesions.** *Schizophr Res* 2007, **90**(1–3):274–83.
12. Lawrie SM, Abukmeil SS: **Brain abnormality in schizophrenia. A systematic and quantitative review of volumetric magnetic resonance imaging studies.** *Br J Psychiatry* 1998, **172**:110–20.
13. Velakoulis D, Wood SJ, Wong MT, McGorry PD, Yung A, Phillips L, Smith D, Brewer W, Proffitt T, Desmond P, Pantelis C: **Hippocampal and amygdala volumes according to psychosis stage and diagnosis: a magnetic resonance imaging study of chronic schizophrenia, first-episode psychosis, and ultra-high-risk individuals.** *Arch Gen Psychiatry* 2006, **63**(2):139–49.
14. Kaufner DJ, Miller BL, Itti L, Fairbanks LA, Li J, Fishman J, Kushi J, Cummings JL: **Midline cerebral morphometry distinguishes frontotemporal dementia and Alzheimer's disease.** *Neurology* 1997, **48**(4):978–85.
15. Walterfang M, Wood AG, Reutens DC, Wood SJ, Chen J, Velakoulis D, McGorry PD, Pantelis C: **Morphology of the corpus callosum at different**

- stages of schizophrenia: cross-sectional study in first episode and chronic illness. *Br J Psychiatry* 2008, **192**(6):429–34.
16. Laakso MP, Frisoni GB, Kononen M, Mikkonen M, Beltramello A, Geroldi C, Bianchetti A, Trabucchi M, Soininen H, Aronen HJ: **Hippocampus and entorhinal cortex in frontotemporal dementia and Alzheimer's disease: a morphometric MRI study.** *Biol Psychiatry* 2000, **47**:1056–63.
 17. Velakoulis D, Stuart GW, Wood SJ, Smith DJ, Brewer WJ, Desmond P, Singh B, Copolov D, Pantelis C: **Selective bilateral hippocampal volume loss in chronic schizophrenia.** *Biol Psychiatry* 2001, **50**:531–9.
 18. McKhann GM, Albert MS, Grossman M, Miller B, Dickson D, Trojanowski JQ: **Clinical and pathological diagnosis of frontotemporal dementia: report of the Work Group on Frontotemporal Dementia and Pick's Disease.** *Arch Neurol* 2001, **58**:1803–9.
 19. Velakoulis D, Pantelis C: **What have we learned from functional imaging studies in schizophrenia? The role of frontal, striatal and temporal areas.** *Aust N Z J Psychiatry* 1996, **30**:195–209.
 20. Schoder D, Hannequin D, Martinaud O, Opolczynski G, Guyant-Maréchal L, Le Ber I, Campion D: **Morbid risk for schizophrenia in first-degree relatives of people with frontotemporal dementia.** *Br J Psychiatry* 2010, **197**:28–35.
 21. Pickering-Brown SM: **The complex aetiology of frontotemporal lobar degeneration.** *Exp Neurol* 2007, **206**(1):1–10.
 22. Aswathy PM, Jairani PS, Mathuranath PS: **Genetics of frontotemporal lobar degeneration.** *Ann Indian Acad Neurol* 2010, **13**(Suppl 2):S55–62.
 23. Goghari VM, Lang DJ, Khorram B, Götz J, Vandrope RA, Smith GN, Kopala LC, Barr AM, Honer WG: **Anterior internal capsule volumes increase in patients with schizophrenia switched from typical antipsychotics to olanzapine.** *J Psychopharmacol* 2011, **25**(5):621–9.
 24. Molina V, Reig S, Sanz J, Palomo T, Benito C, Sánchez J, Pascau J, Desco M: **Changes in cortical volume with olanzapine in chronic schizophrenia.** *Pharmacopsychiatry* 2007, **40**(4):135–9.
 25. Eickhoff SB, Laird AR, Grefkes C, Wang LE, Zilles K, Fox PT: **Coordinate-based activation likelihood estimation meta-analysis of neuroimaging data: A random-effects approach based on empirical estimates of spatial uncertainty.** *Hum Brain Mapp* 2009, **30**:2907–2926.
 26. Morris SE, Cuthbert BN: **Research Domain Criteria: cognitive systems, neural circuits and dimensions of behaviour.** *Dialogues Clin Neurosci* 2012, **14**(1):29–37.
 27. Takayanagi Y, Takahashi T, Orikabe L, Mozue Y, Kawasaki Y, Nakamura K, Sato Y, Itokawa M, Yamasue H, Kasai K, Kurachi M, Okazaki Y, Suzuki M: **Classification of first-episode schizophrenia patients and healthy subjects by automated MRI measures of regional brain volume and cortical thickness.** *PLoS One* 2011, **6**(6):e21047.
 28. Liberati A, Altman DG, Tetzlaff J, Mulrow C, Gøtzsche PC, Ioannidis JP, Clarke M, Devereaux PJ, Kleijnen J, Moher D: **The PRISMA statement for reporting systematic reviews and meta-analyses of studies that evaluate healthcare interventions: explanation and elaboration.** *BMJ* 2009, **339**:b2700.
 29. Laird AR, Fox PM, Price CJ, Glahn DC, Uecker AM, Lancaster JL, Turkeltaub PE, Kochunov P, Fox PT: **ALE meta-analysis: controlling the false discovery rate and performing statistical contrasts.** *Hum Brain Mapp* 2005, **25**:155–164.
 30. Verhoeven KJF, Simonsen KL, McIntyre LM: **Implementing false discovery rate control: increasing your power.** *Oikos* 2005, **108**:643–647.
 31. Ellison-Wright I, Ellison-Wright Z, Bullmore E: **Structural brain change in Attention Deficit Hyperactivity Disorder identified by meta-analysis.** *BMC Psychiatry* 2008, **8**:51.
 32. Bergé D, Carmona S, Rovira M, Bulbena A, Salgado P, Vilarroya O: **Gray matter volume deficits and correlation with insight and negative symptoms in first-psychotic-episode subjects.** *Acta Psychiatr Scand* 2011, **123**(6):431–9.
 33. Chua SE, Cheung C, Cheung V, Tsang JT, Chen EY, Wong JC, Cheung JP, Yip L, Tai KS, Suckling J, McAlonan GM: **Cerebral grey, white matter and CSF in never-medicated, first-episode schizophrenia.** *Schizophr Res* 2007, **89**:12–21.
 34. Douaud G, Smith S, Jenkinson M, Behrens T, Johansen-Berg H, Vickers J, James S, Voets N, Watkins K, Matthews PM, James A: **Anatomically related grey and white matter abnormalities in adolescent-onset schizophrenia.** *Brain* 2007, **130**:2375–86.
 35. Ebdurp BH, Glenthøj B, Rasmussen H, Aggernaes B, Langkilde AR, Paulson OB, Lublin H, Skimminge A, Baaré W: **Hippocampal and caudate volume reductions in antipsychotic-naïve first-episode schizophrenia.** *J Psychiatry Neurosci* 2010, **35**(2):95–104.
 36. Jayakumar PN, Venkatasubramanian G, Gangadhar BN, Janakiramaiah N, Keshavan MS: **Optimized voxel-based morphometry of gray matter volume in first-episode, antipsychotic-naïve schizophrenia.** *Prog Neuropsychopharmacol Biol Psychiatry* 2005, **29**:587–91.
 37. Job DE, Whalley HC, McConnell S, Glabus M, Johnstone EC, Lawrie SM: **Structural gray matter differences between first-episode schizophrenics and normal controls using voxel-based morphometry.** *Neuroimage* 2002, **17**:880–9.
 38. Kasperek T, Priekryl R, Mikl M, Schwarz D, Ceskova E, Krupa P: **Prefrontal but not temporal grey matter changes in males with first-episode schizophrenia.** *Prog Neuropsychopharmacol Biol Psychiatry* 2007, **31**:151–7.
 39. Kubicki M, Shenton ME, Salisbury DF, Hirayasu Y, Kasai K, Kikinis R, Jolesz FA, McCarley RW: **Voxel-based morphometric analysis of gray matter in first episode schizophrenia.** *Neuroimage* 2002, **17**(4):1711–9.
 40. Lui S, Deng W, Huang X, Jiang L, Ma X, Chen H, Zhang T, Li X, Li D, Zou L, Tang H, Zhou XJ, Mechelli A, Collier DA, Sweeney JA, Li T, Gong Q: **Association of cerebral deficits with clinical symptoms in antipsychotic-naïve first-episode schizophrenia: an optimized voxel-based morphometry and resting state functional connectivity study.** *Am J Psychiatry* 2009, **166**(2):196–205.
 41. Meda SA, Giuliani NR, Calhoun VD, Jagannathan K, Schretlen DJ, Pulver A, Cascella N, Keshavan M, Kates W, Buchanan R, Sharma T, Pearson GD: **A large scale (N = 400) investigation of gray matter differences in schizophrenia using optimized voxel-based morphometry.** *Schizophr Res* 2008, **101**(1–3):95–105.
 42. Molina V, Sanz J, Villa R, Pérez J, González D, Sarraeja F, Ballesteros A, Galindo G, Hernández JA: **Voxel-based morphometry comparison between first episodes of psychosis with and without evolution to schizophrenia.** *Psychiatry Res* 2010, **181**(3):204–10.
 43. Price G, Cercignani M, Chu EM, Barnes TR, Barker GJ, Joyce EM, Ron MA: **Brain pathology in first-episode psychosis: magnetization transfer imaging provides additional information to MRI measurements of volume loss.** *Neuroimage* 2010, **49**(1):185–92.
 44. Salgado-Pineda P, Baeza I, Perez-Gomez M, Vendrell P, Junque C, Bargallo N, Bernardo M: **Sustained attention impairment correlates to gray matter decreases in first episode neuroleptic-naïve schizophrenic patients.** *Neuroimage* 2003, **19**:365–75.
 45. Schaufelberger MS, Duran FL, Lappin JM, Scazufca M, Amaro E Jr, Leite CC, De Castro CC, Murray RM, McGuire PK, Menezes PR, Busatto GF: **Gray matter abnormalities in Brazilians with first-episode psychosis.** *Br J Psychiatry Suppl* 2007, **51**:s117–22.
 46. Venkatasubramanian G: **Neuroanatomical correlates of psychopathology in antipsychotic-naïve schizophrenia.** *Indian J Psychiatry* 2010, **52**(1):28–36.
 47. Whitford TJ, Farrow TF, Gomes L, Brennan J, Harris AW, Williams LM: **Gray matter deficits and symptom profile in first episode schizophrenia.** *Psychiatry Res* 2005, **139**:229–38.
 48. Witthaus H, Kaufmann C, Bohner G, Ozgürdal S, Gudlowski Y, Gallinat J, Ruhrmann S, Brüne M, Heinz A, Klingebiel R, Juckel G: **Gray matter abnormalities in subjects at ultra-high risk for schizophrenia and first-episode schizophrenic patients compared to healthy controls.** *Psychiatry Res* 2009, **173**(3):163–9.
 49. Yoshihara Y, Sugihara G, Matsumoto H, Suckling J, Nishimura K, Toyoda T, Isoda H, Tsuchiya KJ, Takebayashi K, Suzuki K, Sakahara H, Nakamura K, Mori N, Takei N: **Voxel-based structural magnetic resonance imaging (MRI) study of patients with early onset schizophrenia.** *Ann Gen Psychiatry* 2008, **7**:25.
 50. Adlam AL, Patterson K, Rogers TT, Nestor PJ, Salmon CH, Acosta-Cabrero J, Hodges JR: **Semantic dementia and fluent primary progressive aphasia: two sides of the same coin?** *Brain* 2006, **129**(Pt 11):3066–80.
 51. Boccardi M, Sabatelli F, Laakso MP, Testa C, Rossi R, Beltramello A, Soininen H, Frisoni GB: **Frontotemporal dementia as a neural system disease.** *Neurobiol Aging* 2005, **26**(1):37–44.
 52. Boxer AL, Rankin KP, Miller BL, Schuff N, Weiner M, Gorno-Tempini ML, Rosen HJ: **Cinguloparietal atrophy distinguishes Alzheimer disease from semantic dementia.** *Arch Neurol* 2003, **60**(7):949–56.
 53. Chang JL, Lomen-Hoerth C, Murphy J, Henry RG, Kramer JH, Miller BL, Gorno-Tempini ML: **A voxel-based morphometry study of patterns of brain atrophy in ALS and ALS/FTLD.** *Neurology* 2005, **65**(1):75–80.

54. Desgranges B, Matuszewski V, Piolino P, Chételat G, Mézenge F, Landeau B, de la Sayette V, Belliard S, Eustache F: **Anatomical and functional alterations in semantic dementia: a voxel-based MRI and PET study.** *Neurobiol Aging* 2007, **28**(12):1904–13.
55. Gee J, Ding L, Xie Z, Lin M, DeVita C, Grossman M: **Alzheimer's disease and frontotemporal dementia exhibit distinct atrophy-behavior correlates: a computer-assisted imaging study.** *Acad Radiol* 2003, **10**(12):1392–401.
56. Gorno-Tempini ML, Dronkers NF, Rankin KP, Ogar JM, Phengrasamy L, Rosen HJ, Johnson JK, Weiner MW, Miller BL: **Cognition and anatomy in three variants of primary progressive aphasia.** *Ann Neurol* 2004, **55**(3):335–46.
57. Grossman M, McMillan C, Moore P, Ding L, Glosser G, Work M, Gee J: **What's in a name: voxel-based morphometric analyses of MRI and naming difficulty in Alzheimer's disease, frontotemporal dementia and corticobasal degeneration.** *Brain* 2004, **127**(Pt 3):628–49.
58. Kanda T, Ishii K, Uemura T, Miyamoto N, Yoshikawa T, Kono AK, Mori E: **Comparison of grey matter and metabolic reductions in frontotemporal dementia using FDG-PET and voxel-based morphometric MR studies.** *Eur J Nucl Med Mol Imaging* 2008, **35**(12):2227–34.
59. Kim EJ, Rabinovici GD, Seeley WW, Halabi C, Shu H, Weiner MW, DeArmond SJ, Trojanowski JQ, Gorno-Tempini ML, Miller BL, Rosen HJ: **Patterns of MRI atrophy in tau positive and ubiquitin positive frontotemporal lobar degeneration.** *J Neurol Neurosurg Psychiatry* 2007, **78**(12):1375–8.
60. Libon DJ, McMillan C, Gunawardena D, Powers C, Massimo L, Khan A, Morgan B, Farag C, Richmond L, Weinstein J, Moore P, Coslett HB, Chatterjee A, Aguirre G, Grossman M: **Neurocognitive contributions to verbal fluency deficits in frontotemporal lobar degeneration.** *Neurology* 2009, **73**(7):535–42.
61. Massimo L, Powers C, Moore P, Vesely L, Avants B, Gee J, Libon DJ, Grossman M: **Neuroanatomy of apathy and disinhibition in frontotemporal lobar degeneration.** *Dement Geriatr Cogn Disord* 2009, **27**(1):96–104.
62. Mummery CJ, Patterson K, Price CJ, Ashburner J, Frackowiak RS, Hodges JR: **A voxel-based morphometry study of semantic dementia: relationship between temporal lobe atrophy and semantic memory.** *Ann Neurol* 2000, **47**(1):36–45.
63. Nestor PJ, Graham NL, Fryer TD, Williams GB, Patterson K, Hodges JR: **Progressive non-fluent aphasia is associated with hypometabolism centred on the left anterior insula.** *Brain* 2003, **126**(Pt 11):2406–18.
64. Pardini M, Huey ED, Cavanagh AL, Grafman J: **Olfactory function in corticobasal syndrome and frontotemporal dementia.** *Arch Neurol* 2009, **66**(1):92–6.
65. Pereira JM, Williams GB, Acosta-Cabrero J, Pengas G, Spillantini MG, Xuereb JH, Hodges JR, Nestor PJ: **Atrophy patterns in histologic vs clinical groupings of frontotemporal lobar degeneration.** *Neurology* 2009, **72**(19):1653–60.
66. Rabinovici GD, Seeley WW, Kim EJ, Gorno-Tempini ML, Rascovsky K, Pagliaro TA, Allison SC, Halabi C, Kramer JH, Johnson JK, Weiner MW, Forman MS, Trojanowski JQ, DeArmond SJ, Miller BL, Rosen HJ: **Distinct MRI atrophy patterns in autopsy-proven Alzheimer's disease and frontotemporal lobar degeneration.** *Am J Alzheimers Dis Other Dement* 2007, **22**(6):474–88.
67. Rosen HJ, Gorno-Tempini ML, Goldman WP, Perry RJ, Schuff N, Weiner M, Feiwell R, Kramer JH, Miller BL: **Patterns of brain atrophy in frontotemporal dementia and semantic dementia.** *Neurology* 2002, **58**(2):198–208.
68. Seeley WW, Crawford R, Rascovsky K, Kramer JH, Weiner M, Miller BL, Gorno-Tempini ML: **Frontal paralimbic network atrophy in very mild behavioral variant frontotemporal dementia.** *Arch Neurol* 2008, **65**(2):249–55.
69. Williams GB, Nestor PJ, Hodges JR: **Neural correlates of semantic and behavioural deficits in frontotemporal dementia.** *Neuroimage* 2005, **24**(4):1042–51.
70. Bora E, Fornito A, Yücel M, Pantelis C: **The effects of gender on grey matter abnormalities in major psychoses: a comparative voxelwise meta-analysis of schizophrenia and bipolar disorder.** *Psychol Med* 2011, **11**:1–13.
71. Yu K, Cheung C, Leung M, Li Q, Chua S, McAlonan G: **Are Bipolar Disorder and Schizophrenia Neuroanatomically Distinct? An Anatomical Likelihood Meta-analysis.** *Front Hum Neurosci* 2010, **4**:189.
72. Ellison-Wright I, Bullmore E: **Anatomy of bipolar disorder and schizophrenia: a meta-analysis.** *Schizophr Res* 2010, **117**(1):1–12.
73. Sundram F, Cannon M, Doherty CP, Barker GJ, Fitzsimons M, Delanty N, Cotter D: **Neuroanatomical correlates of psychosis in temporal lobe epilepsy: voxel-based morphometry study.** *Br J Psychiatry* 2010, **197**(6):482–92.
74. Cascella NG, Schretlen DJ, Sawa A: **Schizophrenia and epilepsy: is there a shared susceptibility?** *Neurosci Res* 2009, **63**(4):227–35.
75. Labate A, Cerasa A, Gambardella A, Aguglia U, Quattrone A: **Hippocampal and thalamic atrophy in mild temporal lobe epilepsy: a VBM study.** *Neurology* 2008, **71**(14):1094–101.
76. Cheung C, Yu K, Fung G, Leung M, Wong C, Li Q, Sham P, Chua S, McAlonan G: **Autistic disorders and schizophrenia: related or remote? An anatomical likelihood estimation.** *PLoS One* 2010, **5**(8):e12233.
77. Burbach JP, van der Zwaag B: **Contact in the genetics of autism and schizophrenia.** *Trends Neurosci* 2009, **32**:69–72.
78. Goodman AB: **A family history study of schizophrenia spectrum disorders suggests new candidate genes in schizophrenia and autism.** *Psychiatr Q* 1994, **65**:287–297.
79. McGrath J, Eyles D, Mowry B, Yolken R, Buka S: **Low maternal vitamin D as a risk factor for schizophrenia: a pilot study using banked sera.** *Schizophr Res* 2003, **63**:73–78.
80. Cannell JJ: **Autism and vitamin D.** *Med Hypotheses* 2008, **70**:750–759.
81. Brown AS: **Prenatal infection as a risk factor for schizophrenia.** *Schizophr Bull* 2006, **32**:200–202.
82. Chess S: **Autism in children with congenital rubella.** *J Autism Child Schizophr* 1971, **1**:33–47.
83. Sommer I, Ramsey N, Kahn R, Aleman A, Bouma A: **Handedness, language lateralisation and anatomical asymmetry in schizophrenia: meta-analysis.** *Br J Psychiatry* 2001, **178**:344–351.
84. Konick LC, Friedman L: **Meta-analysis of thalamic size in schizophrenia.** *Biol Psychiatry* 2001, **49**:28–38.
85. Wright IC, Rabe-Hesketh S, Woodruff PWR, David AS, Murray RM, Bullmore ET: **Meta-analysis of regional brain volumes in schizophrenia.** *Am J Psychiatry* 2000, **157**:16–25.
86. Zakzanis KK, Poulin P, Hansen KT, Jolic D: **Searching the schizophrenic brain for temporal lobe deficits: a systematic review and meta-analysis.** *Psychol Med* 2000, **30**:491–504.
87. Nelson MD, Saykin AJ, Flashman LA, Riordan HJ: **Hippocampal volume reduction in schizophrenia as assessed by magnetic resonance imaging: a meta-analytic study.** *Arch Gen Psychiatry* 1998, **55**:433–440.
88. Chance SA, Esiri MM, Crow TJ: **Amygdala volume in schizophrenia: post-mortem study and review of magnetic resonance imaging findings.** *Br J Psychiatry* 2002, **180**:331–338.
89. Vita A, De Peri L: **Hippocampal and amygdala volume reductions in first-episode schizophrenia.** *Br J Psychiatry* 2007, **190**:271.
90. Shenton ME, Dickey CC, Frumin M, McCarley RW: **A review of MRI findings in schizophrenia.** *Schizophr Res* 2001, **49**:1–52.
91. Ananth H, Popescu I, Critchley HD, Good CD, Frackowiak RSJ, Dolan RJ: **Cortical and subcortical gray matter abnormalities in schizophrenia determined through structural magnetic resonance imaging with optimized volumetric voxel-based morphometry.** *Am J Psychiatry* 2002, **159**:1497–1505.
92. Salgado-Pineda P, Baeza I, Pérez-Gómez M, Vendrell P, Junqué C, Bargalló N, Bernardo M: **Sustained attention impairment correlates to gray matter decreases in first episode neuroleptic-naive schizophrenic patients.** *Neuroimage* 2003, **19**:365–375.
93. Leung M, Cheung C, Yu K, Yip B, Sham P, Li Q, Chua S, McAlonan G: **Gray matter in first-episode schizophrenia before and after antipsychotic drug treatment. Anatomical likelihood estimation meta-analyses with sample size weighting.** *Schizophr Bull* 2011, **37**(1):199–211.
94. Chan RC, Di X, McAlonan GM, Gong QY: **Brain anatomical abnormalities in high-risk individuals, first-episode, and chronic schizophrenia: an activation likelihood estimation meta-analysis of illness progression.** *Schizophr Bull* 2011, **37**(1):177–88.
95. Schroeter ML, Raczka K, Neumann J, Yves Von Cramon D: **Towards a nosology for frontotemporal lobar degenerations - a meta-analysis involving 267 subjects.** *Neuroimage* 2007, **36**(3):497–510.
96. Lund T, Groups M: **Clinical and neuropathological criteria for frontotemporal dementia.** *J Neurol Neurosurg Psychiatry* 1994, **57**:416–418.
97. Middleton FA, Strick PL: **Basal ganglia output and cognition: evidence from anatomical, behavioral, and clinical studies.** *Brain Cogn* 2000, **42**:183–200.
98. Middleton FA, Strick PL: **Basal ganglia and cerebellar loops: motor and cognitive circuits.** *Brain Res Rev* 2000, **31**:236–250.

99. DeLong MR, Wichman T: **Circuits and circuit disorders of the basal ganglia.** *Arch Neurol* 2007, **64**(1):20–24.
100. Gao WJ, Wang Y, Goldman-Rakic PS: **Dopamine modulation of perisomatic and peridendritic inhibition in prefrontal cortex.** *J Neurosci* 2003, **23**:1622–1630.
101. Cassidy SL, Adami H, Moran M, Kunkel R, Thaker GK: **Spontaneous dyskinesia in subjects with schizophrenia spectrum personality.** *Am J Psychiatry* 1998, **155**(1):70–5.
102. Fish B, Marcus J, Hans SL, Auerbach JG, Purdue S: **Infants at risk for schizophrenia: Sequelae of a genetic neurointegrative defect.** *Arch Gen Psychiatry* 1992, **49**:221–235.
103. Robbins TW: **The case of frontostriatal dysfunction in schizophrenia.** *Schizophr Bull* 1990, **16**(3):391–402.
104. Garey LJ: *Brodman's Localisation in the Cerebral Cortex.* London: Smith-Gordon; 1994.
105. Mesulam MM: *Principles of Behavioural and Cognitive Neurology.* New York: Oxford University Press; 2000.
106. Kiehl KA: **A cognitive neuroscience perspective on psychopathy: evidence of paralimbic system dysfunction.** *Psychiatry Res* 2006, **142**(2–3):107–28.
107. Skaf CR, Yamada A, Garrido GE, Buchpiguel CA, Akamine S, Castro CC, Busatto GF: **Psychotic symptoms in major depressive disorder are associated with reduced regional cerebral blood flow in the subgenual anterior cingulate cortex: a voxel-based single photon emission computed tomography (SPECT) study.** *J Affect Disord* 2002, **68**(2–3):295–305.
108. Rubia K: **"Cool" inferior frontostriatal dysfunction in attention-deficit/hyperactivity disorder versus "hot" ventromedial orbitofrontal-limbic dysfunction in conduct disorder: a review.** *Biol Psychiatry* 2011, **69**(12):e69–87.
109. Grahm JA, Parkinson JA, Owen AM: **The role of the basal ganglia in learning and memory: neuropsychological studies.** *Behav Brain Res* 2009, **199**(1):53–60.
110. Grahm JA, Parkinson JA, Owen AM: **The cognitive functions of the caudate nucleus.** *Prog Neurobiol* 2008, **86**(3):141–55.
111. Vemuri P, Wiste HJ, Weigand SD, Knopman DS, Trojanowski JQ, Shaw LM, Bernstein MA, Aisen PS, Weiner M, Petersen RC, Jack CR Jr: **Alzheimer's disease neuroimaging initiative: Serial MRI and CSF biomarkers in normal aging, MCI, and AD.** *Neurology* 2010, **75**(2):143–51.
112. Zalesky A, Fornito A, Bullmore ET: **Network-based statistic: identifying differences in brain networks.** *Neuroimage* 2010, **53**(4):1197–207.
113. Tijms BM, Seriès P, Willshaw DJ, Lawrie SM: **Similarity-based extraction of individual networks from gray matter MRI scans.** *Cereb Cortex* 2012, **22**(7):1530–41.

doi:10.1186/1471-244X-12-104

Cite this article as: Olabi et al.: Structural brain changes in first episode Schizophrenia compared with Fronto-Temporal Lobar Degeneration: a meta-analysis. *BMC Psychiatry* 2012 **12**:104.

Submit your next manuscript to BioMed Central and take full advantage of:

- Convenient online submission
- Thorough peer review
- No space constraints or color figure charges
- Immediate publication on acceptance
- Inclusion in PubMed, CAS, Scopus and Google Scholar
- Research which is freely available for redistribution

Submit your manuscript at
www.biomedcentral.com/submit

