



THE UNIVERSITY *of* EDINBURGH

Edinburgh Research Explorer

Computed tomography diagnosis of intermittent type IV paraoesophageal hernia in a dog

Citation for published version:

Lodzinska, J, Culshaw, G, Hall, J, Schwarz, T & Liuti, T 2018, 'Computed tomography diagnosis of intermittent type IV paraoesophageal hernia in a dog', *Veterinary Record*, vol. 6, E000692, pp. 1-4. <https://doi.org/10.1136/vetreccr-2018-000692>

Digital Object Identifier (DOI):

[10.1136/vetreccr-2018-000692](https://doi.org/10.1136/vetreccr-2018-000692)

Link:

[Link to publication record in Edinburgh Research Explorer](#)

Document Version:

Peer reviewed version

Published In:

Veterinary Record

Publisher Rights Statement:

On author's personal website, institutional website or institutional repository immediately upon online publication

General rights

Copyright for the publications made accessible via the Edinburgh Research Explorer is retained by the author(s) and / or other copyright owners and it is a condition of accessing these publications that users recognise and abide by the legal requirements associated with these rights.

Take down policy

The University of Edinburgh has made every reasonable effort to ensure that Edinburgh Research Explorer content complies with UK legislation. If you believe that the public display of this file breaches copyright please contact openaccess@ed.ac.uk providing details, and we will remove access to the work immediately and investigate your claim.



COMPUTED TOMOGRAPHY DIAGNOSIS OF INTERMITTENT TYPE IV PARAOESOPHAGEAL HERNIA IN A DOG.

Journal:	<i>Veterinary Record Case Reports</i>
Manuscript ID	vetreccr-2018-000692.R1
Manuscript Type:	Companion or pet animals
Species:	Dogs
Date Submitted by the Author:	31-Aug-2018
Complete List of Authors:	Lodzinska, Joanna; University of Edinburgh Royal Dick School of Veterinary Studies, Culshaw, Geoff; Royal (Dick) School of Veterinary Studies, Hospital for Small Animals Hall, Jon; University of Edinburgh Royal Dick School of Veterinary Studies, Veterinary medicine Schwarz, Tobias; The University of Edinburgh, Clinical Veterinary Studies Liuti, Tiziana; Royal (Dick) School of Veterinary Studies, Diagnostic Imaging
Keywords:	type IV hiatal hernia, computed tomography, dog
Topics:	Radiology, Surgery, Imaging
Abstract:	In hiatal hernia, elements of the abdominal cavity herniate through the oesophageal hiatus into the mediastinum. Although they are uncommon in both human and veterinary medicine, patients can develop significant clinical complications such as severe gastrointestinal signs, gastric dilatation and volvulus syndrome and, in some cases, death. The most comprehensive classification scheme recognises four types of hiatal hernia. Herein, we describe a first report of a dog with subclinical intermittent type IV paraoesophageal hernia. Computed tomography assisted a rapid, definitive diagnosis and illustrated both the dynamic nature of this type of hernia and the potential for it to lead to severe respiratory compromise. It also facilitated rapid, surgical planning, increasing the likelihood of a successful surgical outcome.

Veterinary Record casereports

Submission template for full cases

All case reports MUST be submitted online using this Word template. Please refer to the [Hints and Tips template](#) so you know what to include in each section

- o <http://mc.manuscriptcentral.com/vetreccr>
- o You will be asked for more detailed information on submission where you can also upload images, multimedia files, etc
- o Further details are available in the [Instructions for authors](#)

For studies using client-owned animals the article must demonstrate a high standard (best practice) of veterinary care and have informed client consent

You, your practice or institution must be a subscriber to Veterinary Record Case Reports in order to submit. Subscribers can submit as many cases as they like, access all the published material, and re-use any published material for personal use and teaching without further permission.

- o For more information on rates and how to purchase your subscription visit <http://vetrecordcasereports.bmj.com/site/about/Subslanding.xhtml>
- o Contact your librarian, head of department or practice owner to see if your institution already has a subscription

TITLE OF CASE <i>Do not include "a case report"</i>
COMPUTED TOMOGRAPHY DIAGNOSIS OF INTERMITTENT TYPE IV PARAOESOPHAGEAL HERNIA IN A DOG.
SUMMARY <i>Up to 150 words summarising the case presentation and outcome (this will be freely available online)</i>
In hiatal hernia, elements of the abdominal cavity herniate through the oesophageal hiatus into the mediastinum. Although they are uncommon in both human and veterinary medicine, patients can develop significant clinical complications such as severe gastrointestinal signs, gastric dilatation and volvulus syndrome and, in some cases, death. The most comprehensive classification scheme recognises four types of hiatal hernia. Herein, we describe a first report of a dog with subclinical intermittent type IV paraoesophageal hernia. Computed tomography assisted a rapid, definitive diagnosis and illustrated both the dynamic nature of this type of hernia and the potential for it to lead to severe respiratory compromise. It also facilitated rapid, surgical planning, increasing the likelihood of a successful surgical outcome.

BACKGROUND *Why you think this case is important – why did you write it up?*

This is the first report of subclinical intermittent type IV paraoesophageal hernia diagnosed using CT. CT provided a definitive diagnosis prior to surgery and demonstrated the highly mobile character of the disease. CT-aided rapid surgical planning and management, potentially contributed to a successful outcome in this patient.

CASE PRESENTATION *Presenting features, clinical and environmental history*

A 1-year 1-month-old, male, French bulldog was presented to our institution's Cardiopulmonary Service for investigation of a heart murmur. There was no history of exercise intolerance or signs consistent with gastrointestinal disease.

On physical examination, there was a left-sided systolic grade III/VI murmur, loudest at the heart base, and a right-sided systolic grade III/VI murmur over the cardiac apex. Otherwise, physical examination was unremarkable.

INVESTIGATIONS *If relevant*

Routine haematology and serum biochemistry were unremarkable. Echocardiography revealed severe type 1 pulmonic stenosis, with moderate pulmonic insufficiency.

Pulmonic balloon valvuloplasty was planned but additional imaging was scheduled to rule out a right 2A (R2A) aberrant coronary artery that would preclude this intervention (1). The femoral arteries in the patient were subjectively very small, so instead of selective coronary angiography, an ECG-gated cardiac computed tomography (CT) was performed using a third-generation helical CT unit (Siemens SOMATOM Definition AS, Siemens AG, Munich, Germany) under general anaesthesia (GA). Pre-contrast images of the thorax were acquired uneventfully and did not reveal any abnormalities in the caudal mediastinum or pleural space. Only mild gas distention of the thoracic oesophagus was present (FIG. 1 Panel A). Following the administration of contrast medium (Niopam™ 340 at a 700mg iodine/kg dose) and during image acquisition, the patient became acutely tachypnoeic, with a restrictive breathing pattern. Under the GA the subclinical condition became clinically apparent. In the contrast-enhanced series (acquired 6 minutes after the first scan) the stomach, spleen and dorsal portion of the left lateral liver lobe had herniated into the paraoesophageal space, and were causing a moderate mass effect on the heart and lungs, displacing them ventrally (FIG.

1 Panel B). The patient was immediately repositioned by elevating the head and thorax with a CT-compatible wedge, and a third series of images was acquired. This scan was extended to include the cranial abdomen. The stomach, spleen and liver had returned to their normal anatomical position, and the oesophagus was now filled with a moderate amount of homogeneous fluid (FIG. 1 Panel C). A diagnosis of intermittent type IV paraoesophageal hernia was made. No coronary artery abnormalities were identified.

DIFFERENTIAL DIAGNOSIS *If relevant*

TREATMENT *If relevant*

Given the extent of abdominal organ displacement and the severity of respiratory compromise it induced, the valvuloplasty procedure was postponed and consent for surgical correction of the diaphragmatic hernia obtained. A routine midline exploratory laparotomy was performed. Mild contusions of the serosa/muscularis layers at the mid-body of the stomach were consistent with recent incarceration within the thorax. A stretched and flaccid phrenico-oesophageal ligament was also identified. The diameter of the oesophageal hiatus was reduced using simple interrupted 3 metric polydioxanone sutures placed through the diaphragm, avoiding excessive constriction of the terminal oesophagus by first advancing an antegrade orogastric tube into the lumen as a guide. An incisional left-sided gastropexy was also performed. Recovery from surgery was uneventful, and the patient was discharged the following day.

OUTCOME AND FOLLOW-UP

Two months after the surgical repair of the hernia, the patient was presented for balloon valvuloplasty. Pulmonic valvuloplasty was performed uneventfully. At the latest follow-up appointment (3 months after initial diagnosis) the patient was exercising normally and remained free from clinical signs.

DISCUSSION *Include a very brief review of similar published cases*

This is the first case report to describe definitive diagnosis of Type IV hiatal hernia in the dog, based on CT images. Hiatal hernia refers to laxity of the oesophageal hiatus that can allow abdominal viscera to displace into the mediastinum or pleural space (2). The most comprehensive classification scheme adapted for veterinary medicine recognises 4 types of hiatal hernias (3). In Type I (sliding hiatal hernia), the most common form, there is a widening of the muscular hiatal tunnel and circumferential laxity of the phreno-oesophageal membrane, allowing a portion of the gastric cardia to herniate cranially. Types II, III and IV all have a para-oesophageal component, but in Type IV, there is a large defect in the phreno-oesophageal membrane that allows other organs, such as colon, spleen, pancreas and small intestine to enter the hernial sac (3) (Fig.2).

In all of the previous veterinary case reports of Type IV hiatal hernia (4-7), the pre-operative

diagnosis was presumptive, based on plain and contrast radiographic examinations, and only confirmed during surgery. Establishing which organs have herniated and the classification of hernia on radiography is challenging. In this case, CT provided high resolution images without the superimposition of abdominal structures, that permitted a definitive diagnosis to be made immediately and without the need for a barium study that carries risks of aspiration pneumonia (8). This had direct clinical benefit in 2 ways. First, the temporal association between the displacement of the abdominal organs and the development of respiratory compromise permitted immediate, repositioning of the dog in an attempt to facilitate return of the herniated viscera into the abdomen and improve respiratory function. Indeed, the success of such a manoeuvre has only been previously described anecdotally in cases of diaphragmatic rupture. Second, the decision to proceed to corrective surgery and accurately plan and prepare for the most appropriate intervention could be made without delay. Hiatal hernias are often surgically corrected by veterinarians who may need to review the technique and instrumentation that they have available prior to attempting a procedure. Whilst it would be unusual that a hiatal defect is so large it cannot be closed primarily, advanced reconstructive techniques are sometimes necessary for large diaphragmatic defects. It is important preoperatively to ensure that relevant instrumentation and materials are available (e.g. long handled instruments, reconstructive mesh) and that appropriate techniques have been reviewed in preparation (e.g. rectus abdominis muscle flap reconstruction, appropriate methods to secure mesh implants). It is similarly important for preoperative patient preparation (clipping and aseptic skin preparation) in case the incision needs extending cranially to facilitate thoracotomy. These benefits would not have been obtained so readily with conventional radiography. Previously published cases have documented hernias on static radiographic images that do not discriminate dynamic from static herniation. In this case, CT clearly demonstrated the ability of the abdominal organs to herniate into the thorax, compromise respiratory function and return into the abdomen within a 10-minute window.

Type IV hernia is reported as having a low incidence in dogs. There have been only 4 previously reported cases (4-7) of paraoesophageal hernias in the veterinary literature and only 2 were type IV hiatal hernias (4, 6). All paraoesophageal hernias occurred in relatively young dogs (4-7) similar to our patient. Two of the previous cases were brachycephalic

breeds (6, 7) and vomiting and regurgitation were the most consistent reasons for presentation (4-7). However, this case illustrates that even severely affected dogs may be free from respiratory and gastrointestinal signs. This is possibly due to the dynamic nature of the hernia, and possibly due to masking of respiratory compromise by co-morbidities such as pulmonic stenosis or airway obstruction due to brachycephalia, although exercise intolerance had not been perceived by the dog's owners. It has been reported that the transdiaphragmatic pressure gradient should be manually increased during endoscopy in order to maximise the opportunity of demonstrating hernias and additional abnormalities of the gastro-oesophageal junction (9). We propose that increased diaphragmatic pressure through application of a transabdominal band or positioning the patient on a wedge during a CT examination could similarly demonstrate herniation and should be considered in predisposed dogs, such as brachycephalic breeds (10), undergoing investigation for respiratory or gastrointestinal disease. The case we describe was free from clinical signs and the hernia was detected by chance. Hiatal hernias in companion animals have also been reported as causing dyspnoea, weakness or collapse, probably due to respiratory or cardiac compromise (11). This case confirms that significant respiratory compromise due to entrapment of abdominal viscera can occur.

In conclusion this is the first report of subclinical intermittent type IV paraoesophageal hernia diagnosed using CT. In addition, CT provided a definitive diagnosis prior to surgery and demonstrated the highly mobile character of the disease. The surgical approach for different types of hernias is different, and the use of CT-aided rapid surgical planning and management, potentially contributed to a successful outcome in this patient.

LEARNING POINTS/TAKE HOME MESSAGES 3 to 5 bullet points – this is a required field

- Hiatal hernias might be subclinical and intermittent
- CT provides a definitive diagnosis and allows detailed characterisation of type of hernia
- CT provides rapid and accurate surgical planning
- CT should be considered in patients with suspicion of hiatal hernia

REFERENCES Vancouver style

1 Buchanan JW. Pathogenesis of Single Right Coronary Artery and Pulmonic Stenosis in
2 English Bulldogs. Journal of Veterinary Internal Medicine. 2001;15(2):101-4.

3 2. Ellison G.W. LDD, Phillips L., Tarvin G.B. Esophageal hiatal hernia in small animals:
4 literature review and a modified surgical technique. Journal of the American Animal Hospital
5 Association 1987;23(4).

6 3. Kahrilas PJ, Kim HC, Pandolfino JE. Approaches to the Diagnosis and Grading of Hiatal
7 Hernia. Best practice & research Clinical gastroenterology. 2008;22(4):601-16.

8 4. Kirkby KA, Bright RM, Owen HD. Paraesophageal hiatal hernia and megaesophagus
9 in a three-week-old Alaskan malamute. J Small Anim Pract. 2005;46(8):402-5.

10 5. Miles KG, Pope ER, Jergens AE. Paraesophageal hiatal hernia and pyloric obstruction
11 in a dog. J Am Vet Med Assoc. 1988;193(11):1437-9.

12 6. Rahal SC, Mamprim MJ, Muniz LM, Teixeira CR. Type-4 esophageal hiatal hernia in a
13 Chinese Shar-pei dog. Vet Radiol Ultrasound. 2003;44(6):646-7.

14 7. Teunissen GH, Happe RP, Van Toorenborg J, Wolvekamp WT. Esophageal hiatal
15 hernia. Case report of a dog and a cheetah. Tijdschrift voor diergeneeskunde.
16 1978;103(14):742-9.

17 8. Johnson V, Schwarz T, Johnson V, British Small Animal Veterinary A. BSAVA manual
18 of canine and feline thoracic imaging. Gloucester: Quedgeley, Gloucester : British Small
19 Animal Veterinary Association; 2008.

20 9. Broux O, Clercx C, Etienne AL, Busoni V, Claeys S, Hamaide A, et al. Effects of
21 manipulations to detect sliding hiatal hernia in dogs with brachycephalic airway obstructive
22 syndrome. Veterinary surgery : VS. 2017.

23 10. Ettinger SJ, Feldman EC, Coté E. Textbook of veterinary internal medicine : diseases
24 of the dog and the cat. Eighth edition.. ed: St. Louis, Missouri : Elsevier; 2017.

25 11. Sivacolundhu RK, Read RA, Marchevsky AM. Hiatal hernia controversies--a review of
26 pathophysiology and treatment options. Aust Vet J. 2002;80(1-2):48-53.

FIGURE/VIDEO CAPTIONS *figures should NOT be embedded in this document*

Figure 1
Transverse, sagittal and dorsal planes of the thorax and cranial abdomen. Panel A is a soft tissue window before contrast injection illustrating normal anatomical positioning of

abdominal organs. Panel B is a post contrast administration study, and shows herniation of the stomach, liver and spleen into the thorax, compromising inflation, particularly, of the left lung. Panel C shows that all abdominal organs have returned to their original anatomical position and the oesophagus is fluid filled. White arrows show the diaphragmatic outline. O- oesophagus, G- stomach, S-spleen, L-liver.

Figure 2

Schematic diagram showing position of the stomach in relation to diaphragm in A- Normal patient, B- type I, C-type II, D- type III, E- type IV hernia.

OWNER'S PERSPECTIVE *Optional*

Copyright Statement

I, Joanna Lodzinska, The Corresponding Author, has the right to assign on behalf of all authors and does assign on behalf of all authors, a full assignment of all intellectual property rights for all content within the submitted case report (other than as agreed with the BMJ Publishing Group Ltd and the British Veterinary Association) ("BMJ" and "BVA")) in any media known now or created in the future, and permits this case report (if accepted) to be published on Veterinary Record Case Reports and to be fully exploited within the remit of the assignment as set out in the assignment which has been read <http://journals.bmj.com/site/misc/vetreccrcopyright.pdf>

Date: 04/07/2018

PLEASE SAVE YOUR TEMPLATE WITH THE FOLLOWING FORMAT:

Corresponding author's last name and date of submission, eg,
Smith_June_2017.doc



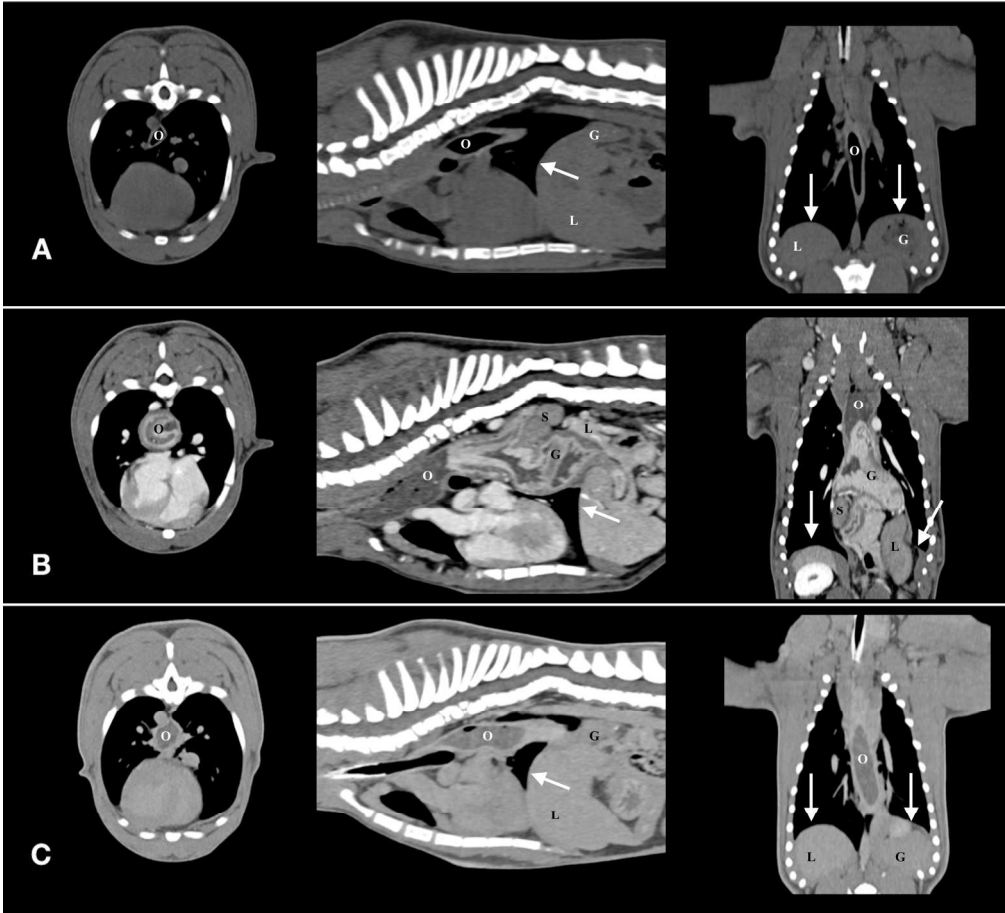

Transverse, sagittal and dorsal planes of the thorax and cranial abdomen. Panel A is a soft tissue window before contrast injection illustrating normal anatomical positioning of abdominal organs. Panel B is a post contrast administration study, and shows herniation of the stomach, liver and spleen into the thorax, compromising inflation, particularly, of the left lung. Panel C shows that all abdominal organs have returned to their original anatomical position and the oesophagus is fluid filled. White arrows show the diaphragmatic outline. O- oesophagus, G- stomach, S-spleen, L-liver.

237x215mm (300 x 300 DPI)



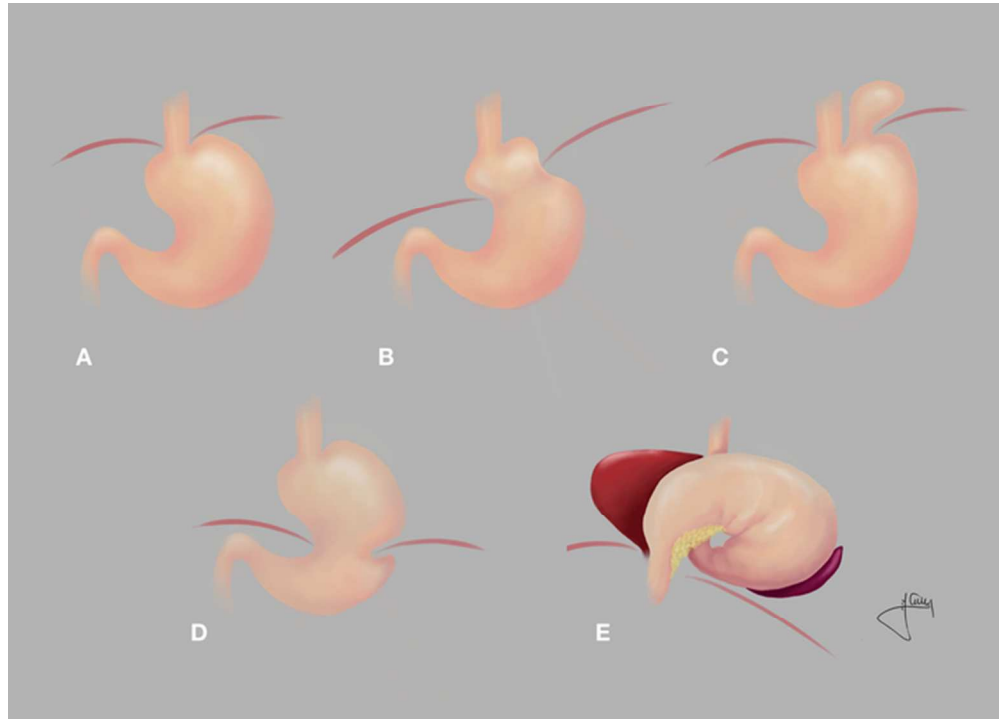

Schematic diagram showing position of the stomach in relation to diaphragm in A- Normal patient, B- type I, C-type II, D- type III, E- type IV hernia.

60x43mm (300 x 300 DPI)