



THE UNIVERSITY *of* EDINBURGH

Edinburgh Research Explorer

Small bowel malignancy in patients undergoing capsule endoscopy at a tertiary care academic center

Citation for published version:

Johnston, CA, Yung, DE, Joshi, A, Plevris, JN & Koulaouzidis, A 2017, 'Small bowel malignancy in patients undergoing capsule endoscopy at a tertiary care academic center: Case series and review of the literature', *Endoscopy International Open*, vol. 5, no. 6, pp. E463-E470. <https://doi.org/10.1055/s-0043-106186>

Digital Object Identifier (DOI):

[10.1055/s-0043-106186](https://doi.org/10.1055/s-0043-106186)

Link:

[Link to publication record in Edinburgh Research Explorer](#)

Document Version:

Publisher's PDF, also known as Version of record

Published In:

Endoscopy International Open

General rights

Copyright for the publications made accessible via the Edinburgh Research Explorer is retained by the author(s) and / or other copyright owners and it is a condition of accessing these publications that users recognise and abide by the legal requirements associated with these rights.

Take down policy

The University of Edinburgh has made every reasonable effort to ensure that Edinburgh Research Explorer content complies with UK legislation. If you believe that the public display of this file breaches copyright please contact openaccess@ed.ac.uk providing details, and we will remove access to the work immediately and investigate your claim.



Small bowel malignancy in patients undergoing capsule endoscopy at a tertiary care academic center: Case series and review of the literature



Authors

Connor A Johnston¹, Diana E Yung², Alka Joshi³, John N Plevris^{1,2}, Anastasios Koulaouzidis²

Institutions

- 1 College of Medicine and Veterinary Medicine, The University of Edinburgh, Edinburgh, UK
- 2 Centre for Liver and Digestive Disorders, The Royal Infirmary of Edinburgh, Edinburgh, UK
- 3 Ninewells Hospital and Medical School, Dundee, UK

submitted 9.9.2016

accepted after revision 2.3.2017

Bibliography

DOI <https://doi.org/10.1055/s-0043-106186> |
Endoscopy International Open 2017; 05: E463–E470
© Georg Thieme Verlag KG Stuttgart · New York
ISSN 2364-3722

Corresponding author

Dr Diana E Yung, Centre for Liver and Digestive Disorders,
The Royal Infirmary of Edinburgh, 51 Little France Crescent,
Edinburgh EH16 4SA
diana.e.yung@gmail.com

ABSTRACT

Background and study aims Small bowel cancer is rare, accounting for <5% of all gastrointestinal neoplasms. Capsule endoscopy has become the procedure of choice for

non-invasive diagnosis of small bowel diseases. Data on capsule endoscopy diagnosis of small bowel cancer are limited. The objective of the study was to determine the frequency, indications and diagnostic work-up of patients with small bowel malignancy found by capsule endoscopy at a Scottish tertiary center.

Patients and methods In this retrospective study, records all patients who underwent small bowel capsule endoscopy at our center over a 10-year period were reviewed for possible malignancy. Further data were gathered on preceding and subsequent investigations, management and outcome of these patients.

Results From 1949 studies, small bowel malignancies were diagnosed in only 7 patients (0.36%; 2F/5M; median age 50, range 34–67). The main indication was iron-deficiency anemia (n=5). Prior to capsule endoscopy, 6 of 7 patients had bidirectional endoscopies and one had gastroscopy. All prior investigations were normal or nondiagnostic. Two of 7 experienced capsule retention. Five of 7 underwent surgery. Four patients died, giving a 5-year survival rate of 42.9%.

Conclusion Small bowel malignancies diagnosed by capsule endoscopy are rare, and the median age of 50 indicates they are more common in relatively younger patients. Capsule endoscopy is effective at diagnosing a rare malignancy when other imaging modalities have failed.

Introduction

Tumors of the small bowel are rare. The small bowel accounts for 75% of the length and over 90% of the mucosal surface of the gastrointestinal tract; however, small bowel cancers represent only 1% to 3% of all primary gastrointestinal malignancies [1–3]. The clinical presentation of small bowel cancers is non-specific with diarrhoea, abdominal pain, bleeding, extraintestinal symptoms (such as paraneoplastic phenomena) or acute small bowel obstruction [4]. Diagnosis of small bowel tumors is often delayed [5, 6], partly due to the fact that they are usually asymptomatic at the early stage [7] and there is low clinical suspicion. By the time a diagnosis is reached, approximately 50% of small bowel cancers have already metastasised [8].

Nowadays, capsule endoscopy (CE) is a widely-accessible and minimally invasive mode for diagnostic investigation of the small bowel [9]. CE also gives detailed and panoramic views of the entire small bowel, therefore it is suitable as first line in the diagnostic workup of small bowel tumors. Since its introduction into clinical practice, the literature on small bowel cancer diagnosis by CE remains limited [10]. This study aims to describe the frequency, indications and diagnostic work-up of patients with small bowel malignancy found by CE at a tertiary referral center in Scotland for small bowel capsule endoscopy (SBCE).

Patients and methods

This retrospective study involved all patients who underwent SBCE between March 2005 and October 2015 at the Centre for Liver and Digestive Disorders, Royal Infirmary of Edinburgh, Scotland. Patients excluded from CE were those with known small bowel obstruction, implanted cardiac pacemakers and/or pregnancy. Patients with risk factors for capsule retention, such as those with a high probability of small bowel stenotic lesion or known small bowel inflammation (e.g. Crohn's disease) underwent CE provided there were no obstructive symptoms. The standard protocol for performing CE involved a 12-hour fast before the procedure, with intake of 2 liters of bowel preparation solution (polyethylene glycol (PEG) before 2013, and sodium picosulphate from 2013). Patients underwent CE using one of two capsule models; either PillCam™ SB (Medtronic, USA) or MiroCam™ (IntroMedic, Seoul, Korea). At our center, all CEs are reported by at least 1 of 3 experienced CE readers (experience with > 100 CEs before the start of this study).

The data were collected from a prospectively-designed database of all patients undergoing SBCE at our center. Patient notes from the centralized patient management platform for our healthcare trust were searched to determine those in whom a small bowel malignancy was confirmed. Further data were then gathered on previous and subsequent diagnostic investigations, management and outcome for these patients.

Data gathered: age, gender, indication for SBCE, SBCE findings, cross-sectional/radiological imaging both before and after SBCE, subsequent clinical outcomes. Iron deficiency anemia (IDA) was defined as per World Health Organisation guidelines: Hb <13 g/dL in males or <12 g/dL in females, with evidence of iron deficiency (MCV <80 fL or ferritin <12–15 µg/L).

A literature review of the databases PubMed and Embase was also conducted for publications reporting the epidemiology of small bowel tumors. This was carried out via a focused search using the terms “small bowel tumors” and “small bowel malignancy” as keywords. Relevant studies were included if they reported the incidence of small bowel tumors in their cohorts.

Results

The total number of SBCE studies carried out between 2005 and 2015 was 1949; 1082 performed with PillCam™ SB and 867 using MiroCam™. Small bowel malignancy was confirmed in 7 patients (0.36%; 5 male/2 female). The median age was 50 years (range 34–67). There were 2 lymphomas, 2 gastrointestinal stromal tumors (GISTs), 2 duodenal adenocarcinomas and 1 jejunal metastasis from a sarcoma of the lung. In this subgroup, indications for CE were IDA (iron-deficiency anemia) (n=5), unexplained diarrhoea (n=1) and clinical suspicion of lymphoma (n=1). The median time from first symptom to diagnosis in our patients was 12 months (range 2–18). All patients with a small bowel malignancy had other investigations carried out prior to SBCE. Six of 7 had prior negative bidirectional gastrointestinal endoscopy. In 2 patients, SBCE was carried out immediately following negative UGIE and colonoscopy.

One patient had a normal upper gastrointestinal endoscopy (UGIE) with no colonoscopy carried out. Other prior investigations before SBCE included: abdominal ultrasound scan (USS) (n=2), computed tomography (CT) imaging of the chest, abdomen and/or pelvis (n=4), small bowel barium follow-through (n=1) and bone marrow aspirate (n=1). The mean number of diagnostic procedures per patient, before CE, was 3. All prior diagnostic procedures were normal or non-diagnostic. Two of the 7 patients experienced asymptomatic capsule retention. Both these patients had duodenal adenocarcinomas; 1 required capsule removal by push enteroscopy and the other by UGIE.

All 7 patients had further investigations following CE. Six had a CT scan of their chest, abdomen, and pelvis carried out for staging. Two patients had push enteroscopy (PE), both of whom had a diagnosis of duodenal adenocarcinoma. One had double balloon enteroscopy (DBE), 2 had colonoscopy, 2 had UGIE; and there was 1 bone marrow aspiration. All patients had histological confirmation of malignancy. The SBCE findings (and subsequent investigations) led to a change in management in all our patients diagnosed with a small bowel malignancy. Three subjects had a small bowel resection. One patient with a GIST was also administered Imatinib following resection. Of the 2 individuals with a duodenal adenocarcinoma, 1 underwent a gastroenterostomy and 1 had an elective Whipple procedure. Four patients died within 1 year of their diagnosis, 2 of whom died after surgery and the other 2 before their planned surgery. Of the 3 surviving patients at the time of writing, 2 are being followed up by the oncology team and one by the gastroenterology team. ► **Table 1** summarizes the findings.

Discussion

Introduction of wireless CE into clinical practice has radically changed diagnostic algorithms for small bowel pathology [9, 11]. However, there is a growing body of evidence suggesting a high miss rate for sinister small bowel pathology using CE [12–15]. Radiological modalities, such as small bowel follow-through, enteroclysis and cross-sectional imaging (CT and magnetic resonance imaging), permit detection of lesions in the whole small bowel but provide inadequate detail of the bowel lumen and mucosa [16]. In our cohort, our patients underwent a similar number of investigations preceding SBCE compared to other studies (range 3.19–4.6) (See ► **Table 2** for a comparison of previous studies on SB malignancy diagnosed by CE) [17–43].

The reported rate of small bowel malignancy diagnosis by CE varies. Our cohort has a very low reported frequency of small bowel malignancy diagnosis at 0.36%. Our results are consistent with other published studies on the detection of SB malignancies by CE, detailed in ► **Table 2**. Notably, in a large multicenter study by Rondonotti et al with 5129 CEs from 29 centers in 10 European countries, the authors observed a significant inverse correlation between the frequency of tumors diagnosed and the number of CE examinations performed at a particular center [10]. In contrast, this single-center study originated at a tertiary hospital serving a large but relatively homogeneous

► **Table 1** Case-based demographics, clinical findings, investigations, management, and outcomes in 7 Patients with small bowel tumor diagnosis

Patient Number	Indication	Time from presentation to diagnosis	Diagnosis and CE appearances	Previous Investigations	Subsequent Investigations	Mode used to confirm diagnosis and findings	Management	Outcome
1	IDA	2 months	Duodenal adenocarcinoma: Stricturing, nodular mucosa, CE retained	Abdominal USS, UGIE, colonoscopy	UGIE, PE, CT CAP	UGIE: Tumor in duodenum and retained CE	Gastroenterostomy and palliative care	Deceased
2	IDA	18 months	GIST (right iliac fossa): Mucosal bulge	CT, UGIE, colonoscopy	CT CAP	CT CAP: Soft tissue nodules with flecks of calcification	Small bowel resection	GI follow-up
3	IDA	2 months	Jejunal metastasis from sarcoma of lung: Multiple infiltrative lesions	CT chest, BMA, UGIE	DBE, CT CAP	DBE: Area of intussusception with jejunal lesions	Small bowel resection and palliative care	Deceased
4	Possible lymphoma	11 months	Lymphoma (diffuse): Extensive pseudopolyp formation at terminal ileum	Small bowel follow through, UGIE, colonoscopy, CT CAP	Colonoscopy	Colonoscopy: Extensive pseudopolyp formation	Planned surgery	Deceased (3 months after diagnosis)
5	IDA	13 months	Duodenal adenocarcinoma: Capacious duodenum, obstructing lesion with infiltrative characteristics in proximal jejunum, CE retained	UGIE, colonoscopy, abdominal USS, CT	PE, CT CAP	PE: Tumor in duodenum and retained CE	Elective Whipple procedure	Oncology follow-up
6	IDA	16 months	GIST (jejunal): Mucosal bulge	UGIE, colonoscopy	CT CAP	CT CAP: Area of mucosal thickening and inflammatory changes at duodenal-jejunal junction, reactive lymph nodes	Small bowel resection and imatinib	Oncology follow-up
7	Diarrhoea	unknown	Lymphoma (diffuse): Infiltrative appearances	UGIE, colonoscopy	UGIE, colonoscopy, CT CAP, BMA	UGIE: Severe rugal hyperplasia	Planned surgery	Deceased (2 months after diagnosis)

BMA, bone marrow aspiration; CE, capsule endoscopy; CT CAP, computed tomography of chest, abdomen and pelvis; IDA, iron deficiency anaemia; PE, push enteroscopy; UGIE, upper gastrointestinal endoscopy; USS, ultrasound scan

population from southeast Scotland. Furthermore, the lower incidence of small bowel malignancy found on CE in our group may also, to some extent, be an artifact of less stringent local CE referral policies due to the accessibility of the CE service. This is reflected by the overall high proportion of normal CEs (971/1949; 49.8%). A significant 51.0% (994/1949) of our referrals were for obscure gastrointestinal bleeding and 41.3% (805/1949) specifically for IDA; the low diagnostic yield is in line with that of previous published studies and systematic reviews on CE in patients with IDA [44].

With 1949 CE reports, our study represents one of the largest single-center studies to date reporting on small bowel malignancies. ► **Fig. 1** shows the forest plot for the rate of small bowel tumors detected by CE in the studies from ► **Table 2**: using the random effects model (DerSimonian-Laird) due to high study heterogeneity, the overall proportion of small bowel tumors diagnosed on CE was 0.05 (95%CI 0.04–0.06), i.e. 5%. When only malignant tumors (if specified by the respective studies) were taken into account, the rate of diagnosis via CE was 0.03 (95%CI 0.02–0.04), or 3%, ► **Fig. 2**.

► **Table 2** Summary of previously published studies on SB tumors diagnosed by CE.

Authors, Year [ref]	Country	Single/Multi-Centre	Prospective/Retro-spective	No. of pts	Average no. of lx before CE	Capsule re-tention (%)	Pts with SB tumors (%)	Benign SB tumors	Malignant SB tumors	Adenocarcinoid	GIST	Lymphoma	Metastases
Caunedo et al, 2004 [17]	Spain	Single	Retro-spective	88	3	1 (1.1%)	6 (6.8)	NS	NS	–			
Delvaux et al, 2004 [18]	France	Single	Prospective	44	NS	NS	10 (22%)	9	1	1	–	–	–
Rastogi et al, 2004 [19]	USA	Single	Retro-spective	43	6.11	1 (2.3%)	1 (2.3%)	0	1	–	–	–	1
Carlo et al, 2005 [20]	USA	Single	Retro-spective	652	NS	12 (1.8%)	37 (5.3%)	NS	NS	–			
Teramoto et al, 2005 [21]	Mexico	Single	Retro-spective	45	NS	NS	2 (4.4%)	NS	NS	–			
Bailey et al, 2006 [22]	Australia	Multi	Prospective	416	3.42	3 (0.7%)	26 (6.3%)	9	18	5	6	3	3
Cobrin et al, 2006 [23]	Italy	Single	Retro-spective	562	4.44	NS	35 (6.2%)	10	25	9	10	–	–
Urbain et al, 2006 [24]	Belgium	Multi	Retro-spective	443	3.6	NS	11 (2.4%)	0	11	4	1	2	–
van Tuyt et al, 2006 [25]	Netherlands	Single	Retro-spective	250	NS	2 (0.8%)	7 (3%)	NS	NS	–			
Baichi et al, 2007 [26]	USA	Single	Retro-spective	300	0.024	2 (0.7%)	9 (3%)	2	8	4	–	2	–
Estévez et al, 2007 [27]	Spain	Single	Retro-spective	320	NS	NS	23 (7.18%)	2	13	3	1	6	–
Schwartz et al, 2007 [28]	USA	Multi	Retro-spective	NS	4.6	NS	86	35	52	18	17	3	4
Rondonotti et al, 2008 [10]	Europe	Multi	Retro-spective	5129	2.82	12 (9.7%)	124 (2.4%)	16	108	23	17	36	12
Spada et al, 2008 [29]	Italy	Single	Retro-spective	380	5	3 (0.8%)	13 (3.4%)	0	13	1	3	2	4
Ersoy et al, 2009 [30]	Turkey	Single	Retro-spective	66	3	NS	4 (6%)	0	4	1	–	1	–
Ren et al, 2009 [31]	China	Single	Retro-spective	155	NS	NS	9 (5.8%)	NS	NS				

► Table2 (Continuation)														
Authors, Year [ref]	Country	Single/ Multi-Centre	Prospective/ Retro-spective	No. of pts	Average no. of lx before CE	Capsule re-tention (%)	Pts with SB tumors (%)	Benign SB tumors	Malignant SB tumors	AdenoCA	Carcinoid	GIST	Lymphoma	Metastases
Cheung et al, 2010 [32]	Korea	Multi	Retro-spective	1332	3.19	1 (0.08%)	57 (4.3%)	24	33	3	–	20	8	2
Sanhueza et al, 2010 [33]	Chile	Single	Retro-spective	69	NS	NS	3 (4.3%)	NS	NS	–				
Sîngeap et al, 2010 [34]	Moldova	Single	Retro-spective	102	NS	0	5 (4.9%)	NS	NS	–				
Trifan et al, 2010 [35]	Romania	Single	Retro-spective	102	3	NS	5 (4.9%)	0	5	1	1	3	–	–
Sidhu et al, 2011 [36]	UK	Single	Retro-spective	1600	4.7	4 (16.6%)	24 (1.5)	8	16	4	2	5	4	1
Achour et al, 2012 [37]	Morocco	Single	Retro-spective	95	3.7	0	13 (13.6%)	0	13	2	2	9	–	–
Urgesi et al, 2012 [38]	Italy	Single	Retro-spective	500	NS	NS	20 (4%)	NS	NS	–	–	9	–	–
Zhang et al, 2012 [39]	China	Single	Prospective	385	2	7 (1.8%)	59 (15.3%)	9	34	1	–	27	4	2
Pongprasobchai et al, 2013 [40]	Thailand	Single	Retro-spective	103	NS	1 (1%)	7 (13%)	NS	NS	–				
Zagorowicz et al, 2013 [15]	Poland	Single	Retro-spective	145	NS	NS	15 (10%)	9	6	2	–	3	–	1
Yang et al, 2014 [41]	China	Single	Retro-spective	243	4	2 (0.8%)	2 (0.82%)	0	2	1	–	1	–	–
Calabrese et al, 2015 [42]	Italy	Single	Retro-spective	849	NS	4 (5.3%)	55 (6.5%)	27	28	14	–	9	5	–
Moneghini et al, 2016 [43]	Italy	Single	Retro-spective	606	NS	1 (5.9%)	17 (2.8%)	0	17	7	5	5	–	–
Johnston et al, 2016 (this study)	UK	Single	Retro-spective	1949	3	NS	7 (0.36%)	0	7	2	–	2	2	1
AdenoCA, adenocarcinoma; CE, capsule endoscopy; GIST, gastrointestinal stromal tumor; lx, investigations; NS, not specified; pts, patients; SB, small bowel														



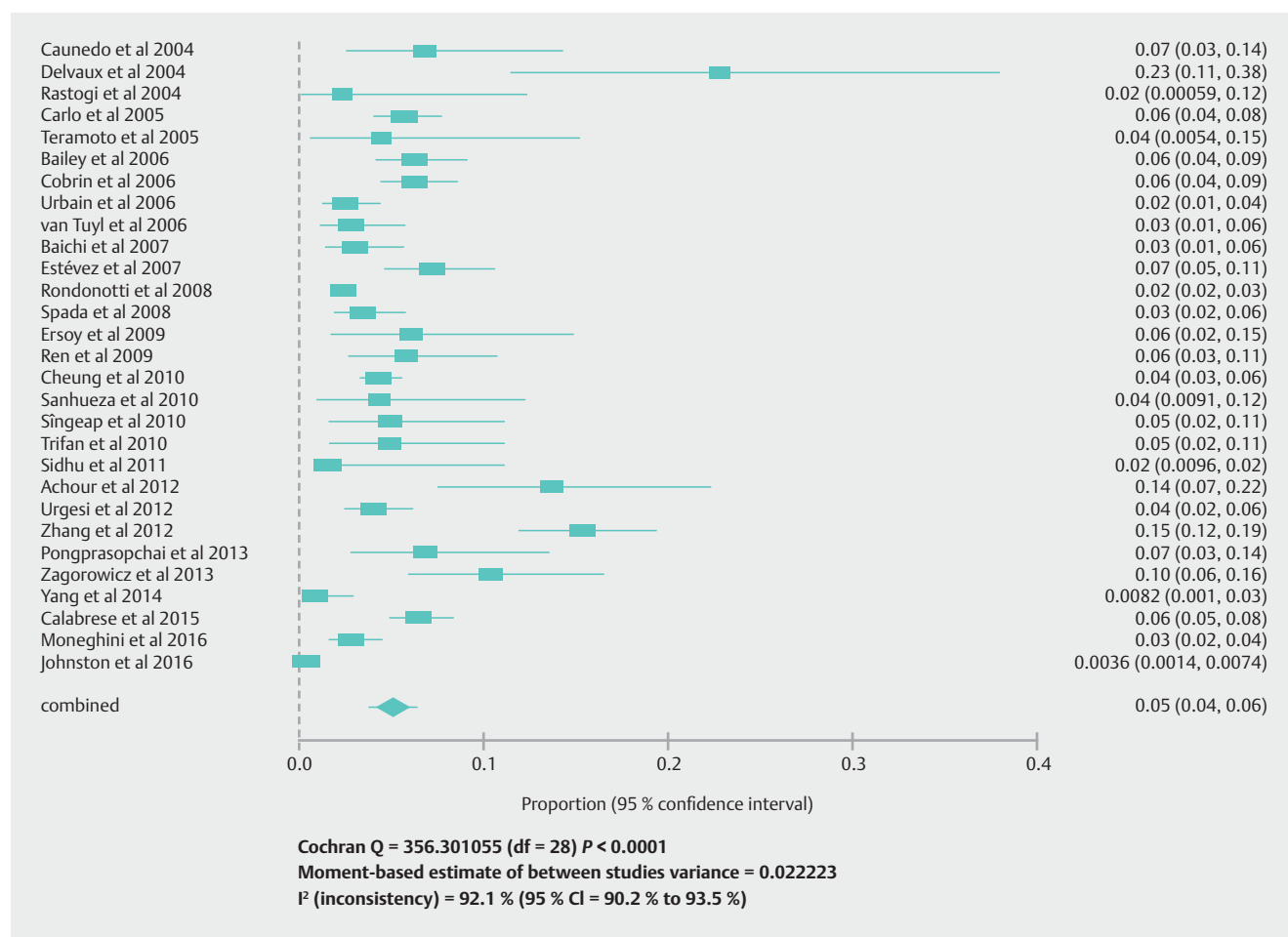

► Fig. 1 Forest plot showing pooled rate of diagnosis of small bowel tumors by CE.

The most common indication for CE in our study was IDA (71.4%). This matches the published reports on small bowel cancers diagnosed through CE, where IDA accounted for 60% to 100% of indications. In our group, malignancy was diagnosed more frequently in younger patients (≤ 55 y) with IDA (3 of 312 CE cases, 0.96%) compared with those older than age 55 years (2 of 682 CE cases, 0.29%). Our findings highlight the importance of keeping small bowel malignancy on the differential diagnosis in younger patients with IDA [44, 45].

Early detection of small bowel malignancy has a positive impact on survival. Overall, the prognosis of small bowel tumors remains poor [46–48] and a diagnostic delay of up to 1.5 years has been estimated for malignant small bowel tumors. Features of small bowel tumors contributing to delayed diagnosis include their slow, extraluminal growth and lack of specific symptoms [10].

The major limitations of this observational study are its retrospective design and the fact that information on follow-up was only available for a limited number of patients in our cohort. This was due to the large catchment area of our tertiary referral center, which meant that a significant proportion of patients were returned to the care of their referring centers fol-

lowing CE. However, it still represents one of the largest studies to date on small bowel cancers diagnosed by CE.

Conclusion

In summary, in our tertiary care center, the rate of diagnosis of small bowel malignancies via CE was 0.36%. This was a low diagnostic yield in comparison to other studies, but possibly a truer figure given our large sample size from a single center. Younger patients referred for CE with IDA were more likely to be diagnosed with small bowel cancer. The mortality rate for patients diagnosed this way was high, with a 5-year survival rate of only 42.9%. The potential diagnostic superiority of CE over other small bowel investigations and the resultant change in management plans suggest that CE is an invaluable third-line diagnostic procedure following negative bidirectional gastrointestinal endoscopy when other imaging modalities have failed.



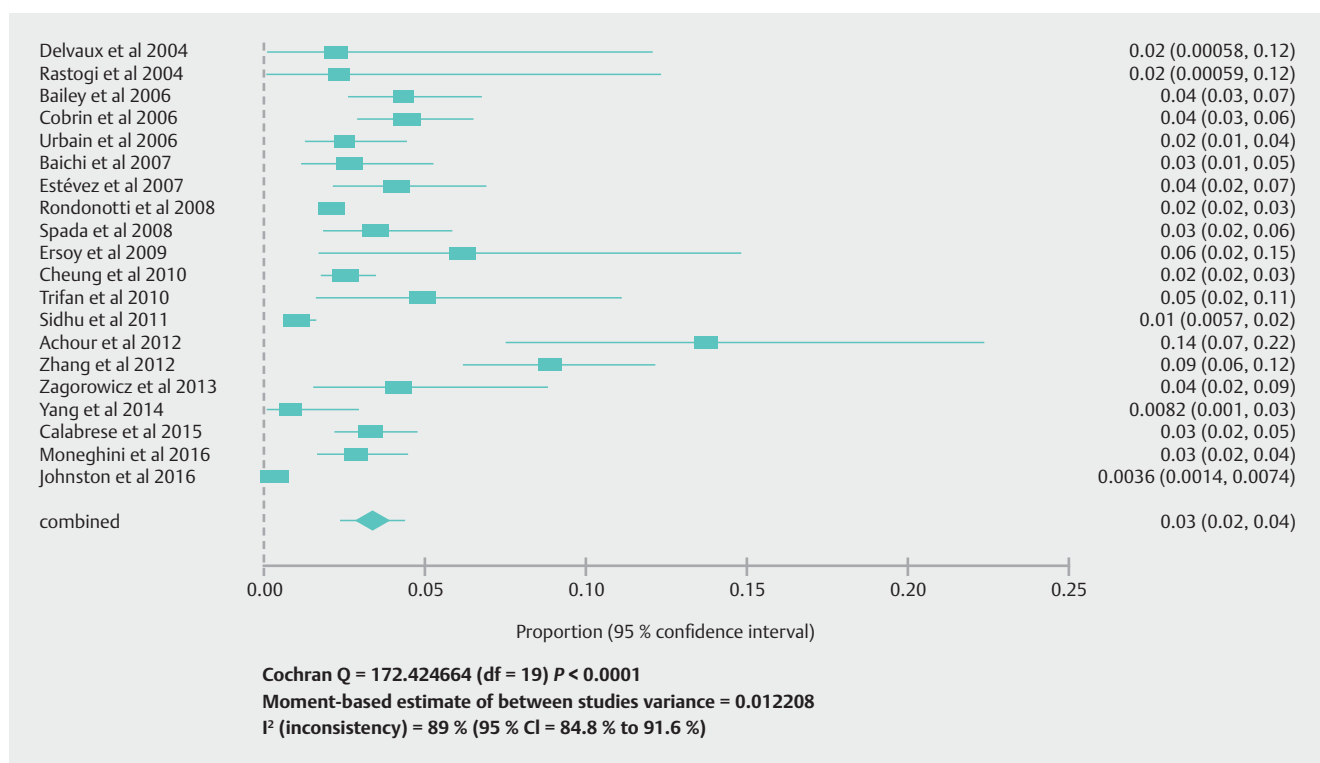

► **Fig. 2** Forest plot showing pooled rate of diagnosis of malignant small bowel tumors by CE.

Competing interests

None

References

- Schottenfeld D, Beebe-Dimmer JL, Vignieu FD. The Epidemiology and Pathogenesis of Neoplasia in the Small Intestine. *Ann Epidemiol* 2009; 19: 58–69
- Pan SY, Morrison H. Epidemiology of cancer of the small intestine. *World J Gastrointest Oncol* 2011; 3: 33–42
- De Franchis R, Rondonotti E, Abbiati C et al. Small bowel malignancy. *Gastrointest Endosc Clin N Am* 2004; 14: 139–148
- Talamonti M, Goetz L, Rao S et al. Primary cancers of the small bowel: analysis of prognostic factors and results of surgical management. *Arch Surg* 2002; 137: 564–570
- Pennazio M, Rondonotti E, de Franchis R. Capsule endoscopy in neoplastic diseases. *World J Gastroenterol* 2008; 14: 5245–5253
- Dabaja BS, Suki D, Pro B et al. Adenocarcinoma of the Small Bowel: Presentation, Prognostic Factor, and Outcome of 217 Patients. 2004; 101: 518–526
- Vagholkar K, Mathew T. Adenocarcinoma of the small bowel: a surgical dilemma. *Saudi J Gastroenterol* 2009; 15: 264–267
- Rangiah DS, Cox M, Richardson M et al. Small bowel tumors: A 10 year experience in four Sydney teaching hospitals. *ANZ J Surg* 2004; 74: 788–792
- Pennazio M, Spada C, Eliakim R et al. Small-bowel capsule endoscopy and device-assisted enteroscopy for diagnosis and treatment of small-bowel disorders: European Society of Gastrointestinal Endoscopy (ESGE) Clinical Guideline. *Endoscopy* 2015; 47: 352–376
- Rondonotti E, Pennazio M, Toth E et al. Small-bowel neoplasms in patients undergoing video capsule endoscopy: A multicenter European study. *Endoscopy* 2008; 40: 488–495
- Wang A, Banerjee S, Barth B et al. TECHNOLOGY STATUS EVALUATION REPORT: Wireless capsule endoscopy. *Gastrointest Endosc* 2013; 63: 539–545
- Rondonotti E, Herrerias JM, Pennazio M et al. Complications, limitations, and failures of capsule endoscopy: A review of 733 cases. *Gastrointest Endosc* 2005; 62: 712–716
- Postgate A, Despott E, Burling D et al. Significant small-bowel lesions detected by alternative diagnostic modalities after negative capsule endoscopy. *Gastrointest Endosc* 2008; 68: 1209–1214
- Chong AKH, Chin BWK, Meredith CG. Clinically significant small-bowel pathology identified by double-balloon enteroscopy but missed by capsule endoscopy. *Gastrointest Endosc* 2006; 64: 445–449
- Zagorowicz ES, Pietrzak AM, Wronska E et al. Small bowel tumors detected and missed during capsule endoscopy: Single center experience. *World J Gastroenterol* 2013; 19: 9043–9048
- Saperas E, Dot J, Videla S et al. Capsule endoscopy versus computed tomographic or standard angiography for the diagnosis of obscure gastrointestinal bleeding. *Am J Gastroenterol* 2007; 102: 731–737
- Caunedo A, Rodríguez-Téllez M, García-Montes JM et al. Usefulness of capsule endoscopy in patients with suspected small bowel disease. *Rev Esp Enferm Dig* 2004; 96: 10–21
- Delvaux M, Fassler I, Gay G. Clinical Usefulness of the Endoscopic Video Capsule as the Initial Intestinal Investigation in Patients with Obscure Digestive Bleeding: Validation of a Diagnostic Strategy Based on the Patient Outcome after 12 Months. *Endoscopy* 2004; 36: 1067–1073
- Rastogi A, Schoen RE, Slivka A. Diagnostic yield and clinical outcomes of capsule endoscopy. *Gastrointest Endosc* 2004; 60: 959–964

- [20] Carlo JT, DeMarco D, Smith BA et al. The utility of capsule endoscopy and its role for diagnosing pathology in the gastrointestinal tract. *Am J Surg* 2005; 190: 886–890
- [21] Teramoto Matsubara O, Zamarripa Dorsey F, López Acosta ME. [Capsule endoscopy: The evolution in the diagnosis of small bowel diseases]. *Rev Gastroenterol México* 2005; 70: 138–142
- [22] Bailey AA, Debinski HS, Appleyard MN et al. Diagnosis and outcome of small bowel tumors found by capsule endoscopy: A three-center Australian experience. *Am J Gastroenterol* 2006; 101: 2237–2243
- [23] Cobrin GM, Pittman RH, Lewis BS. Increased diagnostic yield of small bowel tumors with capsule endoscopy. *Cancer* 2006; 107: 22–27
- [24] Urbain D, De Looze D, Demedts I et al. Video capsule endoscopy in small-bowel malignancy: A multicenter Belgian study. *Endoscopy* 2006; 38: 408–411
- [25] Van Tuyl SAC, Van Noorden JT, Kuipers EJ et al. Results of videocapsule endoscopy in 250 patients with suspected small bowel pathology. *Dig Dis Sci* 2006; 51: 900–905
- [26] Baichi MM, Arifuddin RM, Mantry PS. Small-bowel masses found and missed on capsule endoscopy for obscure bleeding. *Scand J Gastroenterol* 2007; 42: 1127–1132
- [27] Estevez E, Gonzalez-Conde B, Vazquez-Iglesias JL et al. Incidence of tumoral pathology according to study using capsule endoscopy for patients with obscure gastrointestinal bleeding. *Surg Endosc Other Interv Tech* 2007; 21: 1776–1780
- [28] Schwartz GD, Barkin JS. Small-bowel tumors detected by wireless capsule endoscopy. *Dig Dis Sci* 2007; 52: 1026–1030
- [29] Spada C, Riccioni ME, Familiari P et al. Video capsule endoscopy in small-bowel tumors: a single center experience. *Scand J Gastroenterol* 2008; 43: 497–505
- [30] Ersoy O, Harmanci O, Aydinli M et al. Capability of capsule endoscopy in detecting small bowel ulcers. *Dig Dis Sci* 2009; 54: 136–141
- [31] Ren M, Yuan G, Zhu S et al. [Evaluation of capsule endoscopy in the diagnosis of small bowel disease]. *Zhonghua Wei Chang Wai Ke Za Zhi* 2009; 12: 163–166
- [32] Cheung DY, Lee IS, Chang DK et al. Capsule endoscopy in small bowel tumors: A multicenter Korean study. *J Gastroenterol Hepatol* 2010; 25: 1079–1086
- [33] Sanhueza Bravo E, Ibáñez P, Araya R et al. [Experience with capsule endoscopy diagnostic tool for the small intestine]. *Rev Médica Chile* 2010; 138: 303–308
- [34] Singeap A-M, Trifan A, Cojocariu C et al. [Capsule endoscopy role in diagnosis of small bowel tumors]. *Rev Medico-Chirurgicală a Soc Medici Și Nat Din Iași* 2010; 114: 988–992
- [35] Trifan A, Singeap A-M, Cojocariu C et al. Small bowel tumors in patients undergoing capsule endoscopy: a single center experience. *J Gastrointest Liver Dis* 2010; 19: 21–25
- [36] Sidhu R, McAlindon ME. The Use of Capsule Endoscopy for the Investigation of Small Bowel Tumors: Experience from a United Kingdom Single Center. *Dig Dis Sci* 2011; 56: 2763
- [37] Achour J, Serraj I, Amrani L et al. Small bowel tumors: What is the contribution of video capsule endoscopy? *Clin Res Hepatol Gastroenterol* 2012; 36: 222–226
- [38] Urgesi R, Riccioni ME, Bizzotto A et al. Increased diagnostic yield of small bowel tumors with PillCam: The role of capsule endoscopy in the diagnosis and treatment of gastrointestinal stromal tumors (GISTs). Italian single-center experience. *Tumori* 2012; 98: 357–363
- [39] Zhang B, Chen C, Li Y. Capsule endoscopy examination identifies different leading causes of obscure gastrointestinal bleeding in patients of different ages. *Turk J Gastroenterol* 2012; 23: 220–225
- [40] Pongprasobchai S, Chitsaeng S, Tanwandee T et al. Yield, etiologies and outcomes of capsule endoscopy in Thai patients with obscure gastrointestinal bleeding. *World J Gastrointest Endosc* 2013; 5: 122–127
- [41] Yang L, Chen Y, Zhang B et al. Increased diagnostic yield of capsule endoscopy in patients with chronic abdominal pain. *PLoS One* 2014; 9: e87396
- [42] Calabrese C, Gionchetti P, Calafiore A et al. Sporadic small bowel tumors detected by capsule endoscopy in patients with occult gastrointestinal bleeding. *Intern Emerg Med* 2015; 10: 781–785
- [43] Moneghini D, Missale G, Minelli L et al. P.18.1 SMALL BOWEL TUMORS IN PATIENTS UNDERGOING CAPSULE ENDOSCOPY: A SINGLE CENTER EXPERIENCE. *Dig Liver Dis* 2016; 48: e215–e216
- [44] Yung DE, Koulaouzidis A, Avni T et al. Clinical outcomes of negative small-bowel capsule endoscopy for small-bowel bleeding: a systematic review and meta-analysis. *Gastrointest Endosc* 2017; 85: 305–317
- [45] Koulaouzidis A, Yung DE, Lam JHP et al. The use of small-bowel capsule endoscopy in iron-deficiency anemia alone; be aware of the young anemic patient. *Scand J Gastroenterol* 2012; 47: 1094–1100
- [46] Sidhu PS, McAlindon ME, Drew K et al. The Utility of Capsule Endoscopy in Patients under 50 Years of Age with Recurrent Iron Deficiency Anemia: Is the Juice Worth the Squeeze? *Gastroenterol Res Pract* 2015: 948574
- [47] Shack LG, Wood HE, Kang JY et al. Small intestinal cancer in England & Wales and Scotland: time trends in incidence, mortality and survival. *Aliment Pharmacol Ther* 2006; 23: 1297–1306
- [48] Modlin IM, Lye KD, Kidd M. A 5-decade analysis of 13,715 carcinoid tumors. *Cancer* 2003; 97: 934–959