



THE UNIVERSITY *of* EDINBURGH

Edinburgh Research Explorer

Listeria placental infection

Citation for published version:

Vazquez-Boland, J, Kryptou, E & Scortti, M 2017, 'Listeria placental infection', *mBio*.
<https://doi.org/10.1128/mBio.00949-17>

Digital Object Identifier (DOI):

[10.1128/mBio.00949-17](https://doi.org/10.1128/mBio.00949-17)

Link:

[Link to publication record in Edinburgh Research Explorer](#)

Document Version:

Publisher's PDF, also known as Version of record

Published In:

mBio

General rights

Copyright for the publications made accessible via the Edinburgh Research Explorer is retained by the author(s) and / or other copyright owners and it is a condition of accessing these publications that users recognise and abide by the legal requirements associated with these rights.

Take down policy

The University of Edinburgh has made every reasonable effort to ensure that Edinburgh Research Explorer content complies with UK legislation. If you believe that the public display of this file breaches copyright please contact openaccess@ed.ac.uk providing details, and we will remove access to the work immediately and investigate your claim.





Listeria Placental Infection

José A. Vázquez-Boland, Emilia Kryptou, Mariela Scotti

Division of Infection and Immunity, The Roslin Institute and Edinburgh Medical School (Biomedical Sciences), University of Edinburgh, Edinburgh, United Kingdom

ABSTRACT The Gram-positive facultative intracellular bacterium *Listeria monocytogenes* is the causative agent of listeriosis, a severe food-borne infection. Pregnant women are at risk of contracting listeriosis, which can potentially lead to miscarriage, stillbirth, preterm birth, and congenital neonatal infections. While other systemic bacterial infections may result in adverse pregnancy outcomes at comparable frequencies, *L. monocytogenes* has particular notoriety because fetal complications largely occur in the absence of overt illness in the mother, delaying medical intervention. Here, we briefly review the pathophysiology and mechanisms of maternofetal listeriosis, discussed in light of a recent *mBio* report on *Listeria* transplacental infection in a nonhuman primate model.

KEYWORDS *Listeria* miscarriage, *Listeria monocytogenes*, maternofetal listeriosis, placental infection

Although many human systemic bacterial infections may result in miscarriage or stillbirth, unlike *Listeria monocytogenes*, the causative agents are not considered primarily abortifacient. For example, recent data from the United Kingdom show that of a cohort of 75 pregnant women with invasive *Haemophilus influenzae* infection, 63% had fetal loss (1). In comparison, with a similar incidence, only 40% of pregnancy-associated listeriosis cases resulted in spontaneous abortion, stillbirth, or neonatal death in the same geographic area (2). Other examples include *Brucella*, *Campylobacter*, *Coxiella*, or *Salmonella*, to name a few; while not recognized as part of the TORCH (toxoplasmosis, other infections, rubella, cytomegalovirus, and herpes simplex virus) group, all these pathogens may lead to adverse fetal outcome in pregnant women (3–6) and are also well-known causes of septic abortion in farm animals (7). It has been suggested that essentially any invasive bacteria with the ability to survive within host cells can potentially colonize the placenta and fetus via the hematogenous route (8). What then makes *L. monocytogenes* stand out as a notorious miscarriage-associated microbe? One could argue that this is largely due to perception, owing to the inapparent or mild clinical course of maternal infection before the onset of obstetric signs. This is in contrast to other systemic infections, where fetal complications are mainly regarded as secondary to the mother's illness.

The absence of obvious outward manifestations preceding listerial miscarriage has been experimentally observed in a study with intragastrically (i.g.) infected cynomolgus macaques recently published by Wolfe et al. in *mBio* (9). Similar findings were previously reported in rhesus macaques (10, 11), confirming that the lack of specific prodromal signs appears to be characteristic of maternofetal listeriosis. With a similar hemochorial, villous, discoidal placenta and reproductive cycle, nonhuman primates offer a suitable model to study human reproduction and related disorders (12, 13). Macaques are naturally susceptible to *L. monocytogenes* infection, with clinical outcomes in pregnant monkeys mirroring those in human maternofetal listeriosis. This includes miscarriage or stillbirth in late pregnancy (14) (in pregnant women mostly during late second/third trimester [2, 15]).

Timing of listerial miscarriage. The study by Wolfe et al. (9) is interesting in that

Published 27 June 2017

Citation Vázquez-Boland JA, Kryptou E, Scotti M. 2017. *Listeria* placental infection. *mBio* 8:e00949-17. <https://doi.org/10.1128/mBio.00949-17>.

Copyright © 2017 Vázquez-Boland et al. This is an open-access article distributed under the terms of the [Creative Commons Attribution 4.0 International license](#).

Address correspondence to José A. Vázquez-Boland, v.boland@ed.ac.uk.

For the article discussed, see <https://doi.org/10.1128/mBio.01938-16>.

The views expressed in this Commentary do not necessarily reflect the views of this journal or of ASM.

the monkeys were inoculated in early gestation (single i.g. dose of 10^7 CFU between gestation days [GD] 36 to 46, term is GD 165), and all four exposed animals miscarried. In contrast, in an earlier study, Smith et al. (11) observed only six stillbirths among 23 late pregnancies following i.g. exposure of macaques at around GD 110. Wolfe et al. concluded that the macaque's maternal-fetal interface may be particularly sensitive to *Listeria* infection in early pregnancy and that there might be a greater, unrecognized risk of listerial miscarriage in the first trimester of gestation (9).

However, careful analysis of the existing data for macaques indicates that the suggested increased susceptibility in early pregnancy (9) may be more apparent than real, due to the high experimental infection dose used. In late pregnancy monkeys, Smith et al. (11) observed 16.6% stillbirths after i.g. exposure to 10^3 to 10^4 *L. monocytogenes* CFU, 28.6% stillbirths when using 10^5 to 10^6 CFU, whereas the only monkey administered 10^7 CFU, i.e., the same dose as Wolfe et al. (9) used, delivered a stillborn fetus. No adverse fetal outcomes were observed with a 10^2 dose. For a given single-dose *L. monocytogenes* inoculum, a higher rate of blood-borne colonization per tissue mass is to be expected for a smaller uteroplacental unit than for a significantly more-developed one. An overwhelming placental infection in Wolfe et al. is supported by the acute course and short incubation period before fetal demise, only 7 to 13 days postinoculation (9) compared to an average of 47 days until stillbirth in the Smith et al. study (11). The latter is more in keeping with the typical incubation period of maternofetal listeriosis in humans (16), generally associated with lower levels of exposure to *L. monocytogenes* according to outbreak data (5×10^4 CFU/g in the incriminated food [17]; 1.9×10^6 estimated dose for 50% listerial perinatal morbidity [18]).

A number of factors may explain the predominant presentation of maternofetal listeriosis in late pregnancy. For example, the human placenta is thought to become truly hemochorial only in the second trimester (19). This late shift in the nature of the maternofetal interface appears to be unique to great apes. In the macaque, intervillous maternal circulation is established as early as 3 weeks after conception (12, 13), which together with an earlier invasion of spiral arteries by the extravillous trophoblast (EVT) (12) (the primary placental cellular target of *L. monocytogenes*; see below) (Fig. 1) may contribute to explain the exquisite susceptibility noted by Wolfe et al. (9). The importance of the placental configuration is unclear, however, because listerial abortion in ruminants is also predominantly observed in late pregnancy (7, 20) despite having a different type of placentation (epitheliochorial, with the maternal and fetal circulations physically separated by six tissue layers) (13).

Other possible explanations include the following: (i) predominance of low-level infections requiring a protracted incubation period, where the placenta itself may become a reservoir for maternal reinfection and amplification of the bacterial load (21); (ii) progressive increase in uterine blood flow (and hence exposure of the placenta to blood-borne listeriae) (Fig. 2) relative to the overall cardiac output; (iii) possible exacerbation of critical immune tolerance mechanisms at the maternal-fetal interface in late gestation; (iv) physiological burden of advanced pregnancy, as suggested by the observation that pregnant women carrying multiple fetuses are at greater risk of listeriosis (22); and (v) fetal death during early gestation being more likely to go unreported or remaining etiologically undiagnosed.

Mechanism of placental colonization and dissemination to the fetus. The high-dose infection used by Wolfe et al. caused an extensive neutrophilic inflammatory response with disruption of the maternal-fetal barrier of the macaques (9). Vasculitis, thrombosis, and necrosis of the decidual spiral arteries and the presence of bacteria in the intervillous maternal circulation, villous capillaries, and umbilical cord were consistently observed (Fig. 1B). While inflammation-mediated hematogenous transmission to the fetus may prevail in an acute or advanced placental infection, the importance of this dissemination pathway at the initial stages of the process or in cases of low-level infections is less clear. *L. monocytogenes* is an actively invasive pathogen endowed with a stealthy actin-based cell-to-cell spreading mechanism that bypasses the dependency on cell/tissue damage for successful dissemination while allowing escape from immune

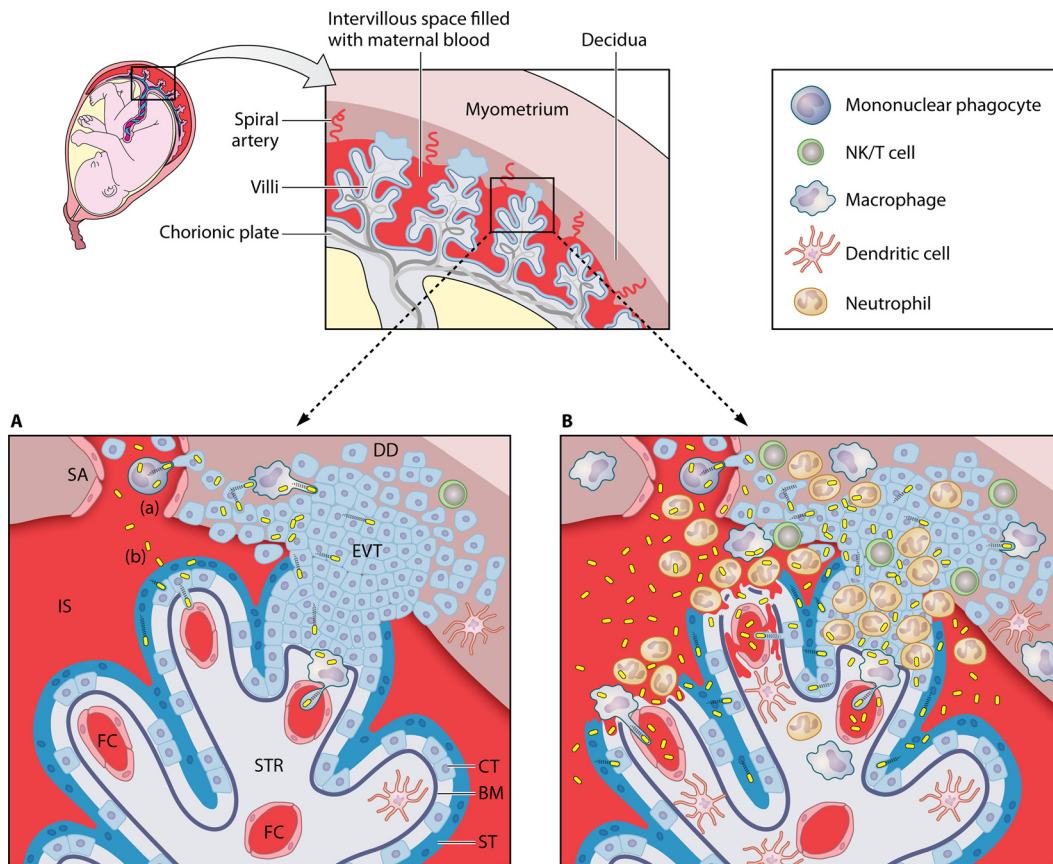

FIG 1 *Listeria* transplacental infection. (Top) A pregnant human uterus and schematic of the maternal-fetal interface. Anchoring and floating villi are represented. (Bottom) Magnified diagrams of an anchoring villus and its main structural and cellular components illustrating two transplacental invasion scenarios. (A) Low-level infection with stealthy, mainly cell-to-cell spread-based transplacental dissemination; (B) acute infection with strong inflammatory response, major disruption of the integrity of the placental barrier with degeneration of syncytiotrophoblast, and significant hematogenous dissemination. The diagram in panel A shows the uterine decidua (DD), the end of a spiral artery (SA) from which maternal blood flows into the intervillous space (IS), and a chorionic villous tree lined by the syncytiotrophoblast (ST) with underlying progenitor cytotrophoblast (CT) cells and a basement membrane (BM). CT cells penetrate into the decidua to anchor the villi in the uterus and invade the maternal arteries to allow blood extravasation into the IS. The villous stroma (STR) contains fetal capillaries (FC) that are located closer to the villous surface as pregnancy advances. Panel A illustrates the two main hematogenous placental invasion pathways: (a) actin-based cell-to-cell spread from infected phagocytes that traffic from primary infectious foci in maternal organs to the placenta (Fig. 2); (b) invasion of the trophoblast by free blood-borne listeriae. Bacteria are shown in yellow (not drawn to scale).

control (23) (Fig. 1A). The key importance of this cell-to-cell spread mechanism in transplacental colonization has been demonstrated *in vivo* in nonprimate animal models using *L. monocytogenes* mutants lacking the virulence factor responsible for it, the actin-polymerizing protein ActA (24, 25).

The primary hematogenous entry route to the placenta (Fig. 2) is more controversial. Studies of guinea pigs, gerbils, and mice show a contributing yet dispensable role for the listerial invasins InlA and InlB (required for internalization into nonphagocytic host cells but not for uptake by professional phagocytes) in placental and fetal colonization (24, 26, 27). Thus, direct invasion by extracellular bacteria seems less likely to be the main mechanism than cell-to-cell spread from infected maternal phagocytes trafficking to the placenta (21) (Fig. 1A). The predominance of one mechanism over the other may critically depend on the infectious dose and degree of infection of the primary target organs (liver and spleen) after listerial intestinal translocation (Fig. 2).

Placental tropism? Wolfe et al. (9) observed substantially larger bacterial loads in the decidua and placenta, umbilical cord, amniotic fluid, and fetal tissues ($>10^7$ to 10^8 CFU) compared to the maternal nonreproductive tissue (liver, spleen, and lymph node; $<10^5$ CFU). This was interpreted as a demonstration of the tropism of *L. mono-*

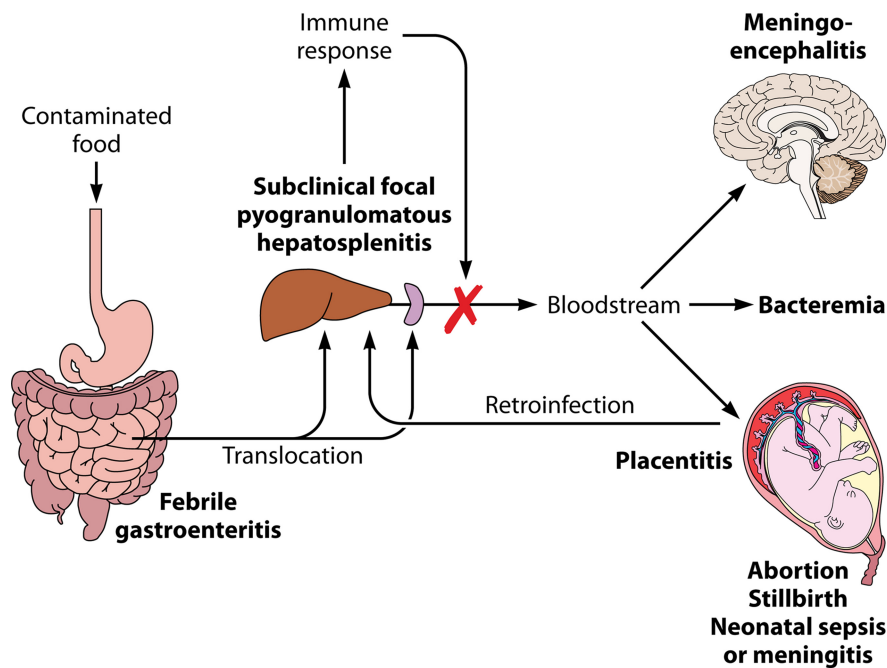

FIG 2 Pathophysiology of food-borne listeriosis. *L. monocytogenes* bacteria cross the epithelial barrier of the intestine, translocate to the mesenteric lymph nodes, and reach their primary target organs, i.e., liver and spleen. There they establish infectious foci that in an immunocompetent individual are efficiently cleared by cell-mediated immunity. In adult people with no predisposing conditions, the process is largely subclinical. In this population, exposure to larger infective doses may cause febrile gastroenteritis and, in rare cases, invasive disease. In immunocompromised adults and elderly people who are unable to mount an efficient T-cell-mediated immune response, the primary infectious foci are inadequately resolved and *Listeria* bacteria may be released to the bloodstream. This results in febrile bacteremia and, eventually, invasive infection of the brain. In pregnant women, *L. monocytogenes* colonizes the uterus in addition to the liver and spleen. While the infection is controlled in the latter organs, the placental immune tolerance mechanisms provide a permissive niche for the proliferation of *L. monocytogenes*. Bacteria from the placental reservoir released to the bloodstream may reinfect the mother's liver and spleen, contributing to infection maintenance and amplification (21). Transplacental dissemination to the fetus results in abortion, stillbirth, or neonatal sepsis. A late-onset congenital form is also observed in neonates, often accompanied by meningitis. Based on an original depiction in reference 38.

cytogenes for the gravid uterus (9). Alternatively, it may simply reflect the relative permissiveness of the placenta to listerial infection compared to other (immunologically) more restrictive maternal tissues and organs, i.e., "passive tropism." The fetally derived cytotrophoblast which forms the maternal-fetal interface, particularly the invading EVT cells that penetrate into the decidua and the maternal spiral arteries from the anchoring villi, appear to be the primary target for *L. monocytogenes* placental colonization (24, 25, 28, 29) (Fig. 1). Trophoblast cells lack class I HLA-A and HLA-B antigens and class II antigens while expressing nonclassical HLA class I molecules, dampening allorecognition by uterine NK cells and T cells (30–32). This and other placental immune tolerance mechanisms prevent the rejection of the semiallogenic fetus but at the same time may provide a protected sanctuary for the proliferation of intracellular pathogens like *L. monocytogenes*, ultimately depending on T-cell-mediated immunity for clearance (33). Consistent with the rare cooccurrence of central nervous system (CNS) involvement in maternofetal listeriosis (0.01%) (15), neurological signs were never observed in experimentally infected pregnant macaques (9–11) despite listerial CNS infection having a shorter incubation period (1 to 14 days) (16). In an immunocompetent pregnant mother, this may reflect competition between a permissive placenta and a less permissive blood-brain barrier in allowing the establishment of limited numbers of circulating listeriae (Fig. 2). The fact that the placenta and fetus are also preferential infection sites for *L. monocytogenes* in ruminants despite the structurally and cellularly distinct interhemal barrier argues against the implication of specific

targeting mechanisms (unless involving a conserved, promiscuous host receptor); it suggests rather that placental invasion depends on general intrinsic features of the *Listeria* host-pathogen interaction (such as, e.g., cell-to-cell spread in an immunologically relatively permissive environment).

The above does not exclude the existence of *L. monocytogenes* determinants facilitating establishment and proliferation in the maternal reproductive tract and placenta. According to recent data in guinea pigs, a listerial protein of the internalin family, InlP, which is generally conserved in *L. monocytogenes*, appears to specifically aid placental colonization (34). Virulence heterogeneity among *L. monocytogenes* isolates is well documented, and specific “hypervirulent” clonal complexes have been epidemiologically and experimentally associated with invasive (placental and CNS indistinctly) listeriosis (35). Anecdotal evidence hints at the possibility that particular strains might be more prone to cause maternofetal infections versus other clinical presentations. Thus, some listeriosis outbreaks, associated with a specific *L. monocytogenes* strain, have an unusually high frequency of maternal-perinatal cases (36, 37). In ruminants, maternofetal and CNS forms of the disease seldom occur simultaneously in the same herd outbreak (20, 38). Interestingly, considered together, the studies by Wolfe et al. (9) and Smith et al. (10, 11) show that two strains associated with maternofetal listeriosis cases in humans or primates consistently caused miscarriage in experimentally infected macaques with an i.g. dose of 10^7 , while two other strains involved in human outbreaks with a low frequency of maternofetal cases did not. Specifically, a *L. monocytogenes* strain (ScottA) from a listeriosis outbreak with few pregnancy-related cases (7 of 42) (39) caused stillbirth at a dose of 10^{10} (1/1) but not 10^8 (0/1) unless as part of a mix with isolates associated with maternofetal infections (2/2) (10). Although based on very limited evidence and far from conclusive, these data show a trend that warrants further investigation.

As briefly outlined here, many areas still remain obscure in our understanding of maternofetal listeriosis. Key points for attention include the impact of the bacterial dose on placental infection dynamics, the pathophysiology and determinants of transplacental invasion, and the potential involvement of tropism factors. Also requiring clarification is the role of early immune signaling events prior to transplacental colonization as a precipitating factor in fetal demise (40). Experiments in relevant animal models, including macaques closely replicating the human system, should prove invaluable for illuminating the detailed mechanisms of placental listeriosis and other aspects of *Listeria* pathogenesis.

ACKNOWLEDGMENTS

We thank the Wellcome Trust (WT074020MA) and BBSRC core funding to The Roslin Institute (BB/J004227/1) for supporting *Listeria* work in our laboratory.

REFERENCES

- Collins S, Ramsay M, Slack MP, Campbell H, Flynn S, Litt D, Ladhani SN. 2014. Risk of invasive *Haemophilus influenzae* infection during pregnancy and association with adverse fetal outcomes. *JAMA* 311: 1125–1132. <https://doi.org/10.1001/jama.2014.1878>.
- Awofisayo A, Amar C, Ruggles R, Elson R, Adak GK, Mook P, Grant KA. 2015. Pregnancy-associated listeriosis in England and Wales. *Epidemiol Infect* 143:249–256. <https://doi.org/10.1017/S0950268814000594>.
- Coughlin LB, McGuigan J, Haddad NG, Mannion P. 2003. *Salmonella* sepsis and miscarriage. *Clin Microbiol Infect* 9:866–868. <https://doi.org/10.1046/j.1469-0691.2003.00605.x>.
- Smith JL. 2002. *Campylobacter jejuni* infection during pregnancy: long-term consequences of associated bacteremia, Guillain-Barre syndrome, and reactive arthritis. *J Food Prot* 65:696–708. <https://doi.org/10.4315/0362-028X-65.4.696>.
- Carpino X, Raoult D, Bretelle F, Boubli L, Stein A. 2009. Q fever during pregnancy: a cause of poor fetal and maternal outcome. *Ann N Y Acad Sci* 1166:79–89. <https://doi.org/10.1111/j.1749-6632.2009.04519.x>.
- Khan MY, Mah MW, Memish ZA. 2001. Brucellosis in pregnant women. *Clin Infect Dis* 32:1172–1177. <https://doi.org/10.1086/319758>.
- Givens MD, Marley MS. 2008. Infectious causes of embryonic and fetal mortality. *Theriogenology* 70:270–285. <https://doi.org/10.1016/j.theriogenology.2008.04.018>.
- Vigliani MB, Bakardjiev AI. 2013. First trimester typhoid fever with vertical transmission of *Salmonella typhi*, an intracellular organism. *Case Rep Med* 2013:973297. <https://doi.org/10.1155/2013/973297>.
- Wolfe B, Wiepz GJ, Schotzko M, Bondarenko GI, Durning M, Simmons HA, Mejia A, Faith NG, Sampene E, Suresh M, Kathariou S, Czuprynski CJ, Golos TG. 2017. Acute fetal demise with first trimester maternal infection resulting from *Listeria monocytogenes* in a nonhuman primate model. *mBio* 8:e01938-16. <https://doi.org/10.1128/mBio.01938-16>.
- Smith MA, Takeuchi K, Brackett RE, McClure HM, Raybourne RB, Williams KM, Babu US, Ware GO, Brodersen JR, Doyle MP. 2003. Nonhuman primate model for *Listeria monocytogenes*-induced stillbirths. *Infect Immun* 71:1574–1579. <https://doi.org/10.1128/IAI.71.3.1574-1579.2003>.
- Smith MA, Takeuchi K, Anderson G, Ware GO, McClure HM, Raybourne

- RB, Mytle N, Doyle MP. 2008. Dose-response model for *Listeria monocytogenes*-induced stillbirths in nonhuman primates. *Infect Immun* 76:726–731. <https://doi.org/10.1128/IAI.01366-06>.
12. de Rijk EPCT, Van Esch E. 2008. The macaque placenta—a mini-review. *Toxicol Pathol* 36:1085–1185. <https://doi.org/10.1177/0192623308326095>.
13. Carter AM. 2007. Animal models of human placentation—a review. *Placenta* 28(Suppl A):S41–S47. <https://doi.org/10.1016/j.placenta.2006.11.002>.
14. Egal ES, Ardesir A, Mariano FV, Gondak RO, Montalli VA, dos Santos HT, Canfield DR, Yee J, Lemoy MJ, Lerche NW, Tarara RP. 2015. Contribution of endemic listeriosis to spontaneous abortion and stillbirth in a large outdoor-housed colony of rhesus macaques (*Macaca mulatta*). *J Am Assoc Lab Anim Sci* 54:399–404.
15. Girard D, Leclercq A, Laurent E, Lecuit M, de Valk H, Goulet V. 2014. Pregnancy-related listeriosis in France, 1984 to 2011, with a focus on 606 cases from 1999 to 2011. *Euro Surveill* 19(38):pii=20909. doi:<https://doi.org/10.2807/1560-7917.ES2014.19.38.20909>.
16. Goulet V, King LA, Vaillant V, de Valk H. 2013. What is the incubation period for listeriosis? *BMC Infect Dis* 13:11. <https://doi.org/10.1186/1471-2334-13-11>.
17. Pérez-Trallero E, Zigorraga C, Artieda J, Alkorta M, Marimón JM. 2014. Two outbreaks of *Listeria monocytogenes* infection, Northern Spain. *Emerg Infect Dis* 20:2155–2157. <https://doi.org/10.3201/eid2012.140993>.
18. FAO/WHO. 2004. Risk assessment of *Listeria monocytogenes* in ready-to-eat foods. Microbiological risk assessment series 5, technical report. Food and Agriculture Organization of the United Nations and World Health Organization, Rome, Italy. http://www.who.int/foodsafety/publications/mra_listeria/en/.
19. Benirschke K, Burton GJ, Baergen RN. 2012. Placental types, p 27–39. *In* Pathology of the human placenta, 6th ed. Springer-Verlag, Berlin, Germany.
20. Low JC, Donachie W. 1997. A review of *Listeria monocytogenes* and listeriosis. *Vet J* 153:9–29. [https://doi.org/10.1016/S1090-0233\(97\)80005-6](https://doi.org/10.1016/S1090-0233(97)80005-6).
21. Bakardjiev AI, Theriot JA, Portnoy DA. 2006. *Listeria monocytogenes* traffics from maternal organs to the placenta and back. *PLoS Pathog* 2:e66. <https://doi.org/10.1371/journal.ppat.0020066>.
22. Mascola L, Ewert DP, Eller A. 1994. Listeriosis: a previously unreported medical complication in women with multiple gestations. *Am J Obstet Gynecol* 170:1328–1332.
23. Portnoy DA, Auerbuch V, Glomski JJ. 2002. The cell biology of *Listeria monocytogenes* infection: the intersection of bacterial pathogenesis and cell-mediated immunity. *J Cell Biol* 158:409–414. <https://doi.org/10.1083/jcb.200205009>.
24. Le Monnier A, Autret N, Join-Lambert OF, Jaubert F, Charbit A, Berche P, Kayal S. 2007. ActA is required for crossing of the fetoplacental barrier by *Listeria monocytogenes*. *Infect Immun* 75:950–957. <https://doi.org/10.1128/IAI.01570-06>.
25. Bakardjiev AI, Stacy BA, Portnoy DA. 2005. Growth of *Listeria monocytogenes* in the guinea pig placenta and role of cell-to-cell spread in fetal infection. *J Infect Dis* 191:1889–1897. <https://doi.org/10.1086/430090>.
26. Bakardjiev AI, Stacy BA, Fisher SJ, Portnoy DA. 2004. Listeriosis in the pregnant guinea pig: a model of vertical transmission. *Infect Immun* 72:489–497. <https://doi.org/10.1128/IAI.72.1.489-497.2004>.
27. Disson O, Grayo S, Huillet E, Nikitas G, Langa-Vives F, Dussurget O, Ragon M, Le Monnier A, Babinet C, Cossart P, Lecuit M. 2008. Conjugated action of two species-specific invasion proteins for fetoplacental listeriosis. *Nature* 455:1114–1118. <https://doi.org/10.1038/nature07303>.
28. Robbins JR, Skrzypczynska KM, Zeldovich VB, Kapidzic M, Bakardjiev AI. 2010. Placental syncytiotrophoblast constitutes a major barrier to vertical transmission of *Listeria monocytogenes*. *PLoS Pathog* 6:e1000732. <https://doi.org/10.1371/journal.ppat.1000732>.
29. Lecuit M, Nelson DM, Smith SD, Khun H, Huerre M, Vacher-Lavenu MC, Gordon JI, Cossart P. 2004. Targeting and crossing of the human maternofetal barrier by *Listeria monocytogenes*: role of internalin interaction with trophoblast E-cadherin. *Proc Natl Acad Sci U S A* 101:6152–6157. <https://doi.org/10.1073/pnas.0401434101>.
30. Moffett A, Colucci F. 2014. Uterine NK cells: active regulators at the maternal-fetal interface. *J Clin Invest* 124:1872–1879. <https://doi.org/10.1172/JCI68107>.
31. Arck PC, Hecher K. 2013. Fetomaternal immune cross-talk and its consequences for maternal and offspring's health. *Nat Med* 19:548–556. <https://doi.org/10.1038/nm.3160>.
32. Warning JC, McCracken SA, Morris JM. 2011. A balancing act: mechanisms by which the fetus avoids rejection by the maternal immune system. *Reproduction* 141:715–724. <https://doi.org/10.1530/REP-10-0360>.
33. Pamer EG. 2004. Immune responses to *Listeria monocytogenes*. *Nat Rev Immunol* 4:812–823. <https://doi.org/10.1038/nri1461>.
34. Faralla C, Rizzuto GA, Lowe DE, Kim B, Cooke C, Shioh LR, Bakardjiev AI. 2016. InlP, a new virulence factor with strong placental tropism. *Infect Immun* 84:3584–3596. <https://doi.org/10.1128/IAI.00625-16>.
35. Maury MM, Tsai YH, Charlier C, Touchon M, Chenal-Francisque V, Leclercq A, Criscuolo A, Gaultier C, Roussel S, Brisabois A, Disson O, Rocha EP, Brisse S, Lecuit M. 2016. Uncovering *Listeria monocytogenes* hypervirulence by harnessing its biodiversity. *Nat Genet* 48:308–313. <https://doi.org/10.1038/ng.3501>.
36. Linnan MJ, Mascola L, Lou XD, Goulet V, May S, Salminen C, Hird DW, Yonekura ML, Hayes P, Weaver R, Audurier A, Plikaytis BD, Fannin SL, Kleks A, Broome CV. 1988. Epidemic listeriosis associated with Mexican-style cheese. *N Engl J Med* 319:823–828. <https://doi.org/10.1056/NEJM198809293191303>.
37. MacDonald PD, Whitwam RE, Boggs JD, MacCormack JN, Anderson KL, Reardon JW, Saah JR, Graves LM, Hunter SB, Sobel J. 2005. Outbreak of listeriosis among Mexican immigrants as a result of consumption of illicitly produced Mexican-style cheese. *Clin Infect Dis* 40:677–682. <https://doi.org/10.1086/427803>.
38. Vázquez-Boland JA, Kuhn M, Berche P, Chakraborty T, Domínguez-Bernal G, Goebel W, González-Zorn B, Wehland J, Kreft J. 2001. *Listeria* pathogenesis and molecular virulence determinants. *Clin Microbiol Rev* 14:584–640. <https://doi.org/10.1128/CMR.14.3.584-640.2001>.
39. Fleming DW, Cochi SL, MacDonald KL, Brondum J, Hayes PS, Plikaytis BD, Holmes MB, Audurier A, Broome CV, Reingold AL. 1985. Pasteurized milk as a vehicle of infection in an outbreak of listeriosis. *N Engl J Med* 312:404–407. <https://doi.org/10.1056/NEJM198502143120704>.
40. Rowe JH, Ertelt JM, Xin L, Way SS. 2012. *Listeria monocytogenes* cytoplasmic entry induces fetal wastage by disrupting maternal Foxp3+ regulatory T cell-sustained fetal tolerance. *PLoS Pathog* 8:e1002873. <https://doi.org/10.1371/journal.ppat.1002873>.