



THE UNIVERSITY *of* EDINBURGH

Edinburgh Research Explorer

Whole brain magnetic resonance image atlases: a systematic review of existing atlases and caveats for use in population imaging

Citation for published version:

Dickie, D, Shenkin, S, Anblagan, D, Lee, JY, Blesa Cabez, M, Rodriguez, D, Boardman, J, Waldman, A, Job, D & Wardlaw, J 2017, 'Whole brain magnetic resonance image atlases: a systematic review of existing atlases and caveats for use in population imaging', *Frontiers in Neuroinformatics*, vol. 11, pp. 1.
<https://doi.org/10.3389/fninf.2017.00001>

Digital Object Identifier (DOI):

[10.3389/fninf.2017.00001](https://doi.org/10.3389/fninf.2017.00001)

Link:

[Link to publication record in Edinburgh Research Explorer](#)

Document Version:

Peer reviewed version

Published In:

Frontiers in Neuroinformatics

General rights

Copyright for the publications made accessible via the Edinburgh Research Explorer is retained by the author(s) and / or other copyright owners and it is a condition of accessing these publications that users recognise and abide by the legal requirements associated with these rights.

Take down policy

The University of Edinburgh has made every reasonable effort to ensure that Edinburgh Research Explorer content complies with UK legislation. If you believe that the public display of this file breaches copyright please contact openaccess@ed.ac.uk providing details, and we will remove access to the work immediately and investigate your claim.



Whole brain magnetic resonance image atlases: a systematic review of existing atlases and caveats for use in population imaging

David A. Dickie^{1*}, Susan D. Shenkin¹, Devasuda Anblagan¹, Ju Young Lee², Manuel Blesa Cabez¹, David Rodriguez¹, James P. Boardman¹, Adam Waldman¹, Dominic Job¹, Joanna M. Wardlaw¹

¹The University of Edinburgh, United Kingdom, ²University of Tübingen, Germany

Submitted to Journal:
Frontiers in Neuroinformatics

ISSN:
1662-5196

Article type:
Review Article

Received on:
25 Aug 2016

Accepted on:
04 Jan 2017

Provisional PDF published on:
04 Jan 2017

Frontiers website link:
www.frontiersin.org

Citation:
Dickie DA, Shenkin SD, Anblagan D, Lee J, Blesa_cabez M, Rodriguez D, Boardman JP, Waldman A, Job D and Wardlaw JM(2017) Whole brain magnetic resonance image atlases: a systematic review of existing atlases and caveats for use in population imaging. *Front. Neuroinform.* 11:1. doi:10.3389/fninf.2017.00001

Copyright statement:
© 2017 Dickie, Shenkin, Anblagan, Lee, Blesa_cabez, Rodriguez, Boardman, Waldman, Job and Wardlaw. This is an open-access article distributed under the terms of the [Creative Commons Attribution License \(CC BY\)](https://creativecommons.org/licenses/by/4.0/). The use, distribution and reproduction in other forums is permitted, provided the original author(s) or licensor are credited and that the original publication in this journal is cited, in accordance with accepted academic practice. No use, distribution or reproduction is permitted which does not comply with these terms.

Provisional

Whole brain magnetic resonance image atlases: a systematic review of existing atlases and caveats for use in population imaging

David Alexander Dickie^{*,a,c,e}, Susan D. Shenkin^{*,a,b,c,e,g}, Devasuda Anblagan^{a,c,d,e}, Juyoung Lee^f, Manuel Blesa^d, David Rodriguez Gonzalez^{a,c,e}, James P. Boardman^{d,e}, Adam Waldman^e, Dominic E. Job^{a,c,e}, Joanna M. Wardlaw^{a,c,e,g}

^aBrain Research Imaging Centre, Neuroimaging Sciences, Centre for Clinical Brain Sciences, The University of Edinburgh, Royal Infirmary of Edinburgh, 51 Little France Crescent, Edinburgh, EH16 4TJ, United Kingdom

^bGeriatric Medicine Unit, The University of Edinburgh, Royal Infirmary of Edinburgh, 51 Little France Crescent, Edinburgh, EH16 4TJ, United Kingdom.

^cScottish Imaging Network, A Platform for Scientific Excellence (SINAPSE) collaboration.

^dMRC Centre for Reproductive Health, Queen's Medical Research Institute, 47 Little France Crescent, Edinburgh EH16 4TJ, United Kingdom.

^eCentre for Clinical Brain Sciences, Chancellor's building, 49 Little France Crescent, EH16 4SB, United Kingdom.

^fGraduate Training Centre of Neuroscience, International Max Planck Research School, University of Tübingen, Tübingen, Germany.

^gCentre for Cognitive Ageing and Cognitive Epidemiology, Department of Psychology, The University of Edinburgh, EH8 9JZ, United Kingdom.

*These authors contributed equally to this work.

Corresponding authors:

David Alexander Dickie, Joanna M. Wardlaw
Brain Research Imaging Centre,
Neuroimaging Sciences,
Centre for Clinical Brain Sciences,
The University of Edinburgh,
Royal Infirmary of Edinburgh,
51 Little France Crescent, Edinburgh,
EH16 4TJ, United Kingdom.

E-mail address: david.dickie@ed.ac.uk, joanna.wardlaw@ed.ac.uk

Abstract

Brain MRI atlases may be used to characterise brain structural changes across the life course. Atlases have important applications in research, e.g., as registration and segmentation targets to underpin image analysis in population imaging studies, and potentially in future in clinical practice, e.g., as templates for identifying brain structural changes out with normal limits, and increasingly for use in surgical planning. However, there are several caveats and limitations which must be considered before successfully applying brain MRI atlases to research and clinical problems. For example, the influential Talairach & Tournoux atlas was derived from a single fixed cadaveric brain from an elderly female with limited clinical information, yet is the basis of many modern atlases and is often used to report locations of functional activation. We systematically review currently available whole brain structural MRI atlases with particular reference to the implications for population imaging through to emerging clinical practice.

We found 66 whole brain structural MRI atlases world-wide. The vast majority were based on T1, T2 and/or proton density (PD) structural sequences, had been derived using parametric statistics (inappropriate for brain volume distributions), had limited supporting clinical or cognitive data, and included few younger (>5 years and <18 years) or older (>60 years) subjects. To successfully characterise brain structural features and their changes across different stages of life, we conclude that whole brain structural MRI atlases should include: more subjects at the upper and lower extremes of age; additional structural sequences, including fluid attenuation inversion recovery (FLAIR) and T2* sequences; a range of appropriate statistics, e.g., rank-based or nonparametric; and detailed cognitive and clinical profiles of the included subjects in order to increase the relevance and utility of these atlases.

1. Introduction

Structural magnetic resonance imaging (MRI) brain atlases, frequently also referred to in the literature as templates, are important tools for research and, increasingly, clinical practice. Individual brain scans from several individuals can be combined to form a brain image bank, which can in turn be used to form a brain atlas - an anatomical representation of the brain showing group-wise or study population global or regional brain features.

The terms “brain atlas” and “brain template” have both been used commonly in the literature to date; while they may have different meanings in some situations, many papers do not make this clear but rather appear to use the terms interchangeably. Therefore, for the interests of this paper, we focus on using the term ‘atlas’ but use both terms interchangeably. Atlases are derived by statistically summarising, e.g., averaging, voxel-wise, regional, or global brain MRI measures from several individuals and they may be used in research as registration targets for functional activation, segmentation, and statistical mapping, for example in analysis of population imaging datasets (Good et al., 2001; Buckner et al., 2004; Avants et al., 2008). In the future, atlases may also be used in clinical practice as reference images to support diagnoses of age-related neurodegenerative disorders (Farrell et al., 2009); therefore their reliability and relevance to the clinical population on which they are being used is paramount.

Brain structure in old age and early life is different to brain structure in younger and middle-aged adults (Gur et al., 1991; Courchesne et al., 2000; Good et al., 2001; Sowell et al., 2003). For example, the developing brain presents specific challenges to atlas construction because of marked variations in head size and shape in early life, maturational processes leading to changes in signal intensity profiles (for example, reducing brain water content and increasing cell density over the perinatal period), relatively lower spatial resolution (cortical patterning at term birth is broadly similar to adult patterns but is approximately one third of the volume at adulthood), and lower contrast between tissue classes (Matsuzawa et al., 2001). In children >5 years, the brain is still developing at an accelerated rate. These issues invalidate the application of adult atlases to data acquired during development, because of misclassification of

1 tissues and structures (Muzik et al., 2000;Yoon et al., 2009), and have led to the
2 development of age-specific atlases for early life studies.

3
4 In older age the ventricles, particularly the lateral ventricles, and sulci spaces are
5 generally larger, the grey matter and white matter atrophy in varying proportions, and
6 white matter hyperintensities (WMH) are often present (Lemaitre et al., 2005;Dickie
7 et al., 2015b;Dickie et al., 2016b). These and the other many features of brain ageing,
8 e.g., lacunes, microbleeds and enlarged perivascular spaces, require specific T2-based
9 sequences, such as fluid attenuated inversion recovery (FLAIR) and T2*, to be
10 captured effectively (Wardlaw et al., 2013). Because of these differences in brain
11 structure, the use of an atlas based on only younger subjects and a limited range of
12 sequences can create a bias in life course population studies, e.g. systematic
13 overexpansion (Buckner et al., 2004) or regional distortion of older brains. Even
14 within restricted age bands brain structure is highly variable due to various factors
15 such as ethnicity, medical history, e.g. hypertension, smoking and cognition (Farrell et
16 al., 2009;Wardlaw et al., 2011). Therefore, population brain atlases must include
17 information on age, sex, ethnicity, relevant medical history and cognitive testing to
18 have broad uses and relevance. Further, brain atlases should be derived using
19 statistical methods that effectively characterise the wide and irregular variance in
20 brain structure across the life course (Dickie et al., 2013). Attempts to understand this
21 variation and create brain atlases have increased exponentially with the advent of MR
22 and other non-invasive imaging techniques but the origins of this pursuit extend back
23 many thousands of years.

24
25 The gyral and sulcal pattern of the human brain is thought to have been first described
26 in 3,000 B.C. by Imhotep, an Egyptian “god” of medicine (Adelman and Smith,
27 1987). Although study of the structure of the brain continued for more than 4,500
28 years, it was not until 1664 when Thomas Willis published *Cerebri Anatome*
29 (“Anatomy of the Brain”) that robust methods for measuring brain structure started to
30 be developed (O'Connor, 2003). Willis directed novel autopsies of the brain in which
31 it was first removed from the skull, in contrast to the traditional *in situ* dissections of
32 the time, and then sliced from the base upwards. The slices were then viewed with a
33 microscope and drawn by Christopher Wren (O'Connor, 2003). These 350 year old

drawings arguably represent the first attempt to create a brain atlas but more detailed atlases of the brains' cyto- and myelo-architecture did not emerge until the late 19th/early 20th century (Betz, 1874; Brodmann, 1909; von Economo and Koskinas, 1925; Brodmann, 1994). Such atlases are useful to understand the distribution of tissue types and fibres, but they have little use in modern clinical practice. One of the first clinically relevant atlases was published by Talairach, Tournoux and colleagues (Talairach et al., 1967), who developed a 3D coordinate system to assist deep-brain surgery.

The subsequent Talairach & Tournoux atlas (Talairach and Tournoux, 1988) has become one of the most influential atlases in brain imaging (Evans et al., 2012). This atlas provides a standardized set of coordinates to determine specific sites within the brain. It has been used to describe the site of a biopsy, or to compare data from structural MRI, functional MRI (fMRI), SPECT, and PET studies. However, the Talairach & Tournoux atlas has been described as “woefully inadequate” (Toga and Thompson, 2007). The reasons for this, including that it was derived from a single fixed cadaveric brain from an elderly female with limited clinical information, have been listed by many and well known since the atlases' inception (Evans et al., 1993; Devlin and Poldrack, 2007; Evans et al., 2012). Indeed, they were noted in the original author's foreword, “this method is valid with precision only for the brain under consideration” (Talairach and Tournoux, 1988), but this may not be commonly known amongst users of this and derived atlases, e.g., Montreal Neurological Institute (MNI)152 (Brett et al., 2001). Population brain atlases, many of which were descended from Talairach (Evans et al., 2012), may therefore be lacking in age-appropriate, clinically and cognitively described subjects that were synthesized via appropriate image analysis and statistical methods. It is for this reason that we undertook the following systematic review to identify, collate and describe existing structural MRI brain atlases.

In this review we aim to summarise the currently available structural MRI brain atlases across the life span – published in journals and/or on the internet - for researchers in population based imaging. Following our review we discuss the

- 1 practical, technical and statistical considerations that should be borne in mind when
- 2 using brain image atlases.
- 3
- 4

Provisional

2. Material and Methods

We followed “Preferred reporting items for systematic reviews and meta-analyses (PRISMA)” reporting guidelines (Moher et al., 2009) in preparation of this manuscript. From October 2010 to April 2015, we systematically searched for “normal” brain structural MRI atlases. From April 2015 to August 2016, we supplemented this search with: hand searching of reference sections in previous review articles and records we included here (e.g., Mazziotta et al., 2001; Toga et al., 2006; Evans et al., 2012); periodical searching of Google with a subset of these terms; review of content alerts distributed by relevant journal articles, e.g., *NeuroImage* (<http://www.journals.elsevier.com/neuroimage/>), *Human Brain Mapping* ([http://onlinelibrary.wiley.com/journal/10.1002/\(ISSN\)1097-0193](http://onlinelibrary.wiley.com/journal/10.1002/(ISSN)1097-0193)), and *Frontiers in Neuroscience* (<http://journal.frontiersin.org/journal/neuroscience>); and, finally, hand searching of neuroimaging data sharing initiatives *NeuroVault* (<http://neurovault.org/>) and *NITRC* (<http://www.nitrc.org/>). Two authors (DAD and JYL) independently and systematically searched PubMed (including MEDLINE; <http://www.ncbi.nlm.nih.gov/pubmed/>), and the internet using Google (<http://www.google.co.uk/>) and Google Scholar (<http://scholar.google.co.uk/>) with the terms: “Magnetic Resonance Imaging” or “Magnetic Resonance Image” or “Magnetic Resonance Images” or “MRI” or “MR” and “brain” and “template” or “atlas” or “stereotactic” or “stereotaxic” and “human”.

October 2010–August 2016 is the time during which we conducted our search, there were no publication date restrictions on eligibility for inclusion and we included all normal MRI atlases of whole brain structures from across the lifespan. We included atlases with “anatomical” or “structural” sequences and probability maps, e.g., T1-, T2-, T2*-, FLAIR-weighted images, and grey matter (GM), white matter (WM), and cerebrospinal fluid (CSF) probability maps. We did not include atlases solely of segmented regional structures (ROI), such as subcortical GM or individual cortical areas (e.g., Westbury et al., 1999; Ahsan et al., 2007), or histological sections (e.g., Eickhoff et al., 2005), but did include atlases that had whole brain and regional structures. We excluded: (1) non-human brain atlases, e.g. macaque; (2) diffusion or functional MRI connectively atlases without anatomical/structural components, e.g.,

1 JHU ICBM-DTI-81 and NTU-90 (Yeh and Tseng, 2011); (3) functional MRI brain
2 atlases only, e.g., <http://www.brainmap.org/>; (4) records that described atlas methods
3 only (e.g., Maldjian et al., 2003; Wilke et al., 2008; Van Leemput, 2009; Chen et al.,
4 2012); and (5) atlases that included patients with known neurological or central
5 nervous system disease, e.g., Alzheimer's disease (Desikan et al., 2006; LONI, 2011).

6

7 We provide information reported in each structural MRI brain atlas on the number,
8 age, and sex of participants; sequences collected; statistical derivation method; and
9 clinical/ cognitive data found.

10

Provisional

3. Results

We identified 543 potentially eligible records (Figure 1) of which 66 met inclusion criteria. Descriptions of each atlas are provided in Table 1.

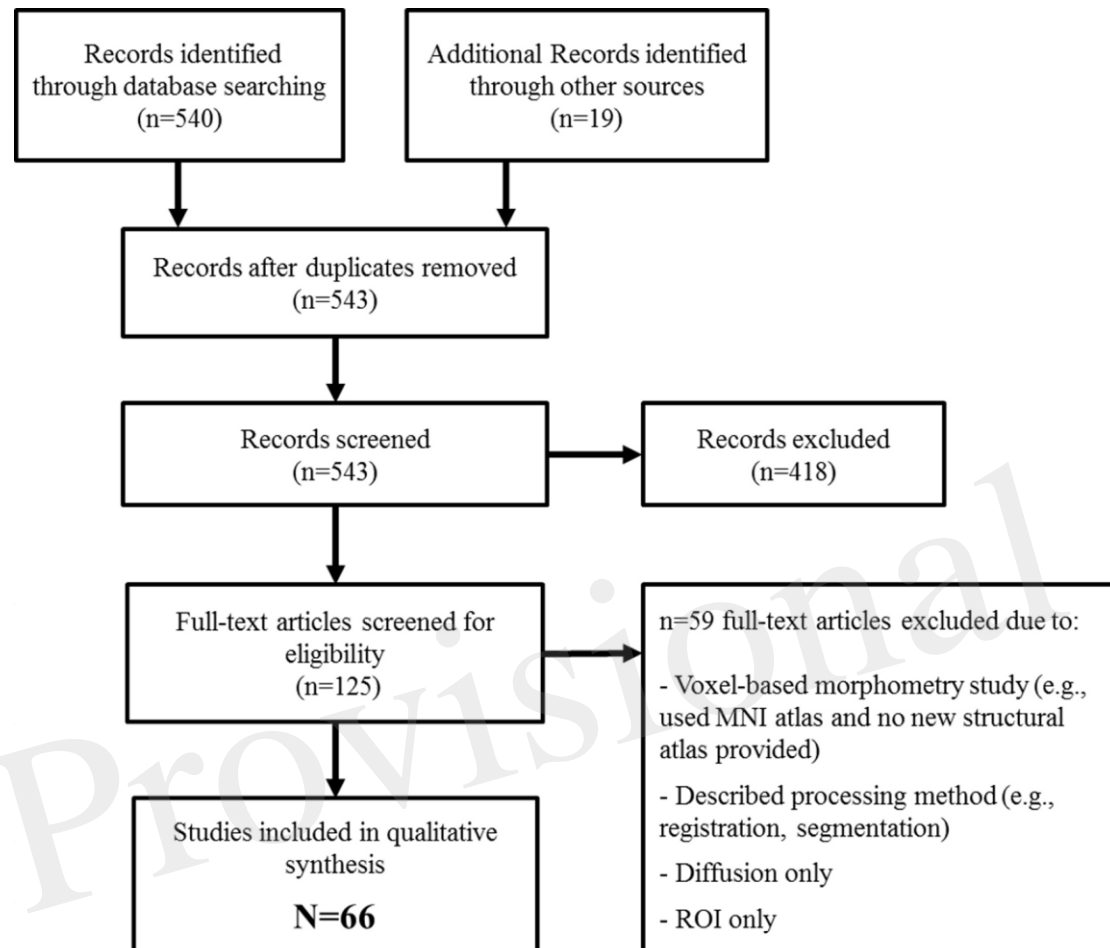

Figure 1. PRISMA flow diagram of systematic identification of whole brain structural MRI atlases

We found 66 structural brain MRI atlases with a total of 10,354 subjects (median=43, mean=157, range=1-2,762), including European, North American, Chinese, Japanese, Korean, Indian and Malay participants.

We identified 19 fetal, neonate and infant (0-5 years); six childhood (5-18 years); 23 young or middle aged adult (18-60 years); seven older adult (aged >60 years); and six

1 life-course atlases including several age groups. Five atlases did not report the age of
2 included subjects.

3
4 Twenty-seven atlases (41%) reported cognitive/ clinical data but this was generally in
5 summary form, e.g., “subjects had no history of neurological, psychiatric or other
6 significant medical illnesses” (Lee et al., 2005) rather than summarised measures from
7 individual subjects. One atlas of the elderly brain reported data on age, handedness,
8 MMSE, education level, and proportion of hypertensive subjects (Lemaitre et al.,
9 2005), but we found no atlas that reported a comprehensive battery of cognitive,
10 medical, and demographic data that are increasingly found in large cohort studies
11 (Wardlaw et al., 2011;Deary et al., 2012).

12
13 All atlases were based on T1, T2 and/or PD structural sequences. No atlas included
14 FLAIR or T2* sequences. Almost all multiple subject atlases (except Farrell et al.,
15 2009;Dickie et al., 2015a); were derived using parametric mean-based methods rather
16 than nonparametric percentile ranks or ranges.

17
18 Some atlases used the same publicly available databases, e.g., Open Access Series of
19 Imaging Studies (OASIS) data were used in at least two atlases (Dickie et al.,
20 2015a;Richards et al., 2016). We were not able to quantify the subject overlap
21 between atlases as subject identifiers were generally not provided. Ten atlases were
22 based on a single subject. We identified 13 atlases (19.7%) that were developed by or
23 descended from Talairach and Tournoux (labelled “T&T” in Table 1).

Table 1. Whole brain structural MRI atlases (alphabetical order by name)

Name	Age ¹	N (Sex)	Sequences/ contents	Derivation method	Clinical/ cognitive data
1. 10–20 sensor placement system structural atlas (Kabdebon et al., 2014)	7.1 weeks	1 (M=0; F=1)	<ul style="list-style-type: none"> • T1 • T2 • Tissue maps • ROI 	Single subject	Not reported
2. 4D dynamic probabilistic atlas of developing brains (Kuklisova-Murgasova et al., 2011)	36.6±4.9 weeks GA	142 (M=70; F=72)	<ul style="list-style-type: none"> • T2 • Tissue maps 	Voxel-wise weighted intensity averaging	Not reported
3. 83 ROI 2-year old atlas (Gousias et al., 2008)	21.4-34.4 (24.8 ± 2.4) months	33 (M=17; F=16)	<ul style="list-style-type: none"> • T1 • T2 • ROI 	Single subjects	Not reported
4. A database of age-appropriate average MRI templates (Fillmore et al., 2015; Richards et al., 2016)	2 weeks-89 years*	2762	<ul style="list-style-type: none"> • T1 • T2 • Tissue maps 	Voxel-wise averaging	Reported
5. A multi-channel 4D probabilistic atlas of the developing fetal brain (Serag et al., 2012b)	29.6 ± 4.6 weeks GA	80	<ul style="list-style-type: none"> • T1 • T2 • Tissue maps 	Voxel-wise weighted intensity averaging	Not reported
6. A multi-modal map of human cerebral cortex (Glasser et al., 2016)	22-35 years	210 (M=80; F=130)	<ul style="list-style-type: none"> • T1 • T2 • tfMRI • rfMRI 	Group average parcellation	Not reported
7. A neonatal atlas template (Kazemi et al., 2007)	39-42 weeks GA	7 (M=4; F=3)	T1	Voxel-wise averaging	Not reported

8.	A spatiotemporal atlas of MR intensity, tissue probability and shape of the fetal brain (Habas et al., 2010)	20.57-24.71 weeks GA	20	<ul style="list-style-type: none"> • SSFSE T2 • Tissue maps • ROI 	<ul style="list-style-type: none"> • Voxel-wise averaging • Single subjects 	Not reported
9.	Adult brain maximum probability map: “Hammers adult atlases” (Hammers et al., 2003)	31.6 ± 9.9 years	30 (M=15; F=15)	<ul style="list-style-type: none"> • T1 • ROI 	Voxel-wise probabilities	Reported
10.	Age-specific MRI templates for pediatric neuroimaging (Sanchez et al., 2012a)	4.5-24 years*	1289 (M=636; F=653)	<ul style="list-style-type: none"> • T1 • T2/ PD 	Voxel-wise averaging	Reported
11.	Allen Human Brain Atlas (Allen Institute for Brain Science, 2009)	24-57 years* (post-mortem)	8 (M=6; F=2)	<ul style="list-style-type: none"> • T1 • T2 	Single subjects	Not reported
12.	Automatic analysis of cerebral atrophy (Subsol et al., 1997)	37 years (mean)	10 (M=10; F=0)	<ul style="list-style-type: none"> • T1 • Ventricle map 	Average and SD feature positions	Reported
13.	Bayesian interference atlases (Van Leemput, 2009)		18	<ul style="list-style-type: none"> • T1 • T2 • Tissue maps • ROI 	Bayesian inference averaging	Not reported
14.	Brain atlas for healthy elderly ^{T&T} (Lemaitre et al., 2005)	63-75 years	662 (M=331; F=331)	<ul style="list-style-type: none"> • T1 • Tissue maps 	Voxel-wise averaging	Reported
15.	Brain Characterization Using Normalized Quantitative Magnetic Resonance Imaging (Warntjes et al., 2013)	26–67 (45±11) years	31 (M=14; F=17)	<ul style="list-style-type: none"> • R₁ • R₂ • PD 	Voxel-wise averaging	Not reported
16.	Brain Imaging of Normal Subjects (BRAINS) age-specific MRI atlases from young adults to the very	25-92 years*	225	<ul style="list-style-type: none"> • T1 • Tissue maps 	Voxel-wise averaging	Reported

	elderly (Dickie et al., 2016a)					
17.	Brain template for children from 2 weeks to 4 years age (Sanchez et al., 2012b)	8 days-4.4 years*	154 (M=83; F=71)	<ul style="list-style-type: none"> • T1 • T2/PD • ROI 	Voxel-wise averaging	Reported
18.	Brainnetome atlas (Fan et al., 2016)	22-35 years	49 (M=17; F=32)	<ul style="list-style-type: none"> • T1 • T2 • Diffusion • rfMRI • ROI 	Voxel-wise probabilities	Not reported
19.	Cerefy brain atlas ^{T&T} (Nowinski, 2005)	60 years	1 (M=0; F=1)	<ul style="list-style-type: none"> • Digitised Talairach plates • ROI 	Single subject	Not reported
20.	Chinese probabilistic atlas (Xing et al., 2013)	18-70 years*	1000	<ul style="list-style-type: none"> • T1 • T2 • Tissue maps 	Voxel-wise averaging	Reported
21.	Chinese_56 ^{T&T} (Tang et al., 2010)	24.46 ± 1.81 years	56 (M=56; F=0)	<ul style="list-style-type: none"> • T1 • ROI 	Voxel-wise averaging	Reported
22.	Clinical toolbox ^{T&T} (Rorden et al., 2007)	72.9±7.63years	50 (M=18; F=32)	<ul style="list-style-type: none"> • T1 • Tissue maps • CT 	Voxel-wise averaging	Not reported
23.	Consistent high-definition spatio-temporal atlas of the developing brain (Serag et al., 2012a)	28-44 (37.3 ± 4.8) weeks PMA	204	<ul style="list-style-type: none"> • T1 • T2 	Voxel-wise averaging	Not reported
24.	Construction of multi-region-multi-reference atlases (Shi et al., 2010)	1.3±0.7 months	68 (M=38; F=30)	<ul style="list-style-type: none"> • T2 • Tissue maps • ROI 	Voxel-wise averaging	Not reported
25.	Contributions to 3D		19	<ul style="list-style-type: none"> • T1 	Voxel-wise averaging	Not reported

Diffeomorphic Atlas Estimation:
Application to Brain Images (Bossa
et al., 2007)

and SD

26.	Cortical grey matter of young adults (Luders et al., 2005)	25 ± 4 years	60 (M=30; F=30)	<ul style="list-style-type: none"> • T1 • Tissue maps • ROI 	Average and SD gyral locations	Not reported
27.	Deformable Spatiotemporal MRI Atlas of the Fetal Brain (Gholipour et al., 2014)	26.14-35.86 (30.50±3.05) weeks GA	40	<ul style="list-style-type: none"> • SSFSE 	• Voxel-wise averaging	Not reported
28.	Digital Pediatric Brain Structure Atlas (Shan et al., 2006)	9 years	1 (M=0; F=1)	<ul style="list-style-type: none"> • T1 • ROI 	Single subject	Reported
29.	EvePM (Lim et al., 2013)	33 years	1 (M=0; F=1)	<ul style="list-style-type: none"> • T1 • Diffusion • ROI • susceptibility 	Single subject	Not reported
30.	FreeSurfer 'Destrieux' cortical atlas (Destrieux et al., 2010)	18-33 years	12 (M=6; F=6)	<ul style="list-style-type: none"> • T1 • ROI 	Vertex-wise probabilities	Not reported
31.	Group-specific brain tissue probability map (Yoon et al., 2005)	26.07±5.32 years	59 (M=36; F=23)	<ul style="list-style-type: none"> • T1 • Tissue maps • ROI 	Voxel-wise averaging	Reported
32.	Harvard brain atlas (Shenton et al., 1995)	25 years	1 (M=1; F=0)	<ul style="list-style-type: none"> • T1 • ROI 	Single subject	Reported
33.	Harvard-Oxford cortical and subcortical structural (FMRIB, 2008)	18-50 years	37 (M=21; F=16)	<ul style="list-style-type: none"> • T1 • ROI 	Voxel-wise probabilities	Not reported
34.	Human cortical development map (Gogtay et al., 2004)	13.0 ± 4.8 years*	13 (M=6; F=7)	<ul style="list-style-type: none"> • T1 • GM map • ROI 	Average gyral locations	Reported

35.	ICBM452 ^{T&T} (Lancaster et al., 2007)	20–40 years (27.8±5.1) years	452	<ul style="list-style-type: none"> • T1 • T2 • Tissue maps • ROI 	Voxel-wise averaging	Not reported
36.	Infant brain atlas (Altaye et al., 2008)	9-15 months	76 (M=31; F=45)	<ul style="list-style-type: none"> • T1 • Tissue maps 	Voxel-wise averaging	Not reported
37.	Japanese pediatric standard brain (Uchiyama et al., 2013)	6-9 years	45 (M=22; F=23)	T1	Voxel-wise averaging	Reported
38.	JHU-neonatal brain atlas (Oishi et al., 2011)	0-4 days	25 (M=15; F=10)	<ul style="list-style-type: none"> • T1 • T2 • Diffusion 	<ul style="list-style-type: none"> • Voxel-wise averaging • Single subject 	Not reported
39.	Korean standard brain template (Lee et al., 2005)	18-77 (44.6±19.4) years*	78 (M=49; F=29)	<ul style="list-style-type: none"> • T1 • F-18-FDG PET 	Voxel-wise averaging	Reported
40.	LPBA40 ^{T&T} (Shattuck et al., 2008)	19-39 (29±6) years	40 (M=20; F=20)	<ul style="list-style-type: none"> • T1 • Tissue maps • ROI 	<ul style="list-style-type: none"> • Voxel-wise averaging • Voxel-wise probabilities 	Reported
41.	Merged young- and old-adult atlas target: “Washington 711” ^{T&T} (Buckner et al., 2004)	49 years	24 (M=9; F=15)	T1	Voxel-wise averaging	Reported
42.	Mindboggle-101 (Klein and Tourville, 2012)	19-61 years	101 (M=57; F=44)	<ul style="list-style-type: none"> • T1 • ROI 	Single subjects	Not reported
43.	MNI/ICBM 152 ^{T&T} (Mazziotta et al., 2001)	18-44 (24±7) years	152 (M=86; F=66)	<ul style="list-style-type: none"> • T1 • T2/ PD • Tissue maps • ROI 	Voxel-wise averaging	Not reported

44.	MNI 305 ^{T&T} (Evans et al., 1993)	23.4±4.1 years	305 (M=239; F=66)	<ul style="list-style-type: none"> • T1 • Brain masks 	Voxel-wise averaging	Not reported
45.	MNI Paediatric atlases ^{T&T} (Fonov et al., 2011)	0-18.5 years*	324	<ul style="list-style-type: none"> • T1 • T2/ PD • Tissue maps • Brain masks 	Voxel-wise averaging and SD	Not reported
46.	MNI-Colin27 ^{T&T} (Holmes et al., 1998; Aubert-Broche et al., 2006)		1 (M=1; F=0)	<ul style="list-style-type: none"> • T1 • T2/ PD • Tissue maps 	Voxel-wise averaging (of repeated single subject scans)	Not reported
47.	Neonatal brain atlas: “ALBERT” (Gousias et al., 2012)	39-45 (41) weeks PMA	5 (M=3; F=2)	<ul style="list-style-type: none"> • T1 • T2 • ROI 	Single subjects	Reported
48.	Neonatal brain template of 1 week newborn (Hashioka et al., 2012)	5.6±17.6 days	14 (M=11; F=3)	T2	<ul style="list-style-type: none"> • Voxel-wise averaging • Single subjects 	Not reported
49.	Neonatal probabilistic models (Kazemi et al., 2008)	39-42 weeks	7 (M=3; F=4)	<ul style="list-style-type: none"> • T1 • Tissue maps 	Voxel-wise averaging	Not reported
50.	Nonparametric percentile rank atlas of the ageing brain (Dickie et al., 2015a)	55-90 years	98 (M=40; F=58)	<ul style="list-style-type: none"> • T1 • GM map 	Voxel-wise nonparametric percentile ranking	Reported
51.	Normal Brain F-18 FDG-PET and MRI Atlas (Schifter et al., 1993)		1	<ul style="list-style-type: none"> • T1 • T2 • FDG-PET 	Co-registration of within subject images	Not reported
52.	Normal reference MR images for ageing brain (Farrell et al., 2009)	65-80 years*	79 (M=61; F=18)	<ul style="list-style-type: none"> • T1 • T2 	<ul style="list-style-type: none"> • Qualitative percentile ranking • Voxel-wise averaging 	Reported
53.	NTU standard Chinese brain template (Jao et al., 2009)	19-42 (25.7) years	95 (M=50; F=45)	T1	Voxel-wise averaging	Reported
54.	Parcellation of the Healthy	39–47 ⁺¹	33	<ul style="list-style-type: none"> • T1 	Voxel-wise majority	Reported

	Neonatal Brain into 107 Regions (Blesa et al., 2016)	(42 ⁺²) weeks		<ul style="list-style-type: none"> • T2 • Diffusion • Tissue maps • ROI 	voting	
55.	Population difference in brain among Chinese, Malay and Indian neonates (Bai et al., 2012)	5-17 days	177 (M=94; F=83)	<ul style="list-style-type: none"> • T2 • Diffusion 	Voxel-wise averaging	Reported
56.	Population-Average, Landmark- and Surface-based (PALS) atlas (Van Essen, 2005)	18-24 years	12 (M=6; F=6)	<ul style="list-style-type: none"> • T1 • Cortical surface 	Selected landmark averaging	Not reported
57.	Regional growth and atlasing of the developing human brain (Makropoulos et al., 2016)	39 ⁺¹ (27 ⁺¹ –44 ⁺⁶) weeks PMA	338	<ul style="list-style-type: none"> • T1 • T2 • Tissue maps • ROI 	Voxel-wise averaging	Not reported
58.	Resource atlases for multi-atlas brain segmentations with multiple ontology levels based on T1-weighted MRI (Wu et al., 2016)	4–82 years*	90	<ul style="list-style-type: none"> • T1 • ROI 	Hierarchical ontology	Not reported
59.	Spatial-temporal fetal atlas (Zhan et al., 2013)	15-22 weeks GA*	34 (M=12; F=22)	T2	Voxel-wise averaging and SD	Reported
60.	SRI24 (Rohlfing et al., 2010)	19-84 (52±5) years	24 (M=12; F=12)	<ul style="list-style-type: none"> • T1 • T2/ PD • Diffusion • Tissue maps • ROI 	Voxel-wise averaging	Reported
61.	Symmetric atlas in normal older adults ^{T&T} (Grabner et al., 2006)	75±6 years	153	<ul style="list-style-type: none"> • T1 • ROI 	Voxel-wise averaging	Not reported

62.	Talairach & Tournoux ^{T&T} (Talairach and Tournoux, 1988; Brett et al., 2001)	60 years	1 (M=0; F=1)	<ul style="list-style-type: none"> • Histological slices • Photographs • Hand drawings • Stereotactic coordinates 	<ul style="list-style-type: none"> • Postmortem slicing • Photography • Drawing 	Not reported
63.	The human brain in 1700 pieces (Nowinski et al., 2012)		1 (M=0; F=1)	<ul style="list-style-type: none"> • T1 • 3D TOF • SWI • Diffusion • ROI 	Single subject	Not reported
64.	The pediatric template of brain perfusion (Avants et al., 2015)	7-18 years	120 (M=59; F=61)	<ul style="list-style-type: none"> • T1 • BOLD • Diffusion • pCASL • ROI • Tissue maps 	<ul style="list-style-type: none"> • Voxel-wise averaging 	Reported
65.	Three-dimensional digitized mono-subject anatomical template (Lalys et al., 2010)	45 years	1 (M=1; F=0)	<ul style="list-style-type: none"> • T1 • T2 	Voxel-wise kappa-sigma clipping average (of repeated single subject scans)	Not reported
66.	UNC Infant 0-1-2 atlases (Shi et al., 2011)	0-2 years	95 (M=56; F=39)	<ul style="list-style-type: none"> • T1 • T2 • Tissue maps • ROI 	<ul style="list-style-type: none"> • Voxel-wise averaging • Voxel-wise majority voting (maximum probability) 	Reported

Table note: Empty or partially empty cells indicate that we could not find relevant data in original manuscripts; * =age-specific atlases generated within age range; ¹=age is reported as in the original manuscript and is shown “range (mean±SD)” if available; MRI=magnetic resonance imaging; SD=standard deviation; ROI=region of interest; PD=proton density; SWI=susceptibility weighted imaging; tfMRI=task-based functional magnetic resonance imaging; rfMRI=resting-state functional magnetic resonance imaging; PMA=post-menstrual age; GA=gestational age; pCASL=pseudo continuous arterial spin labelled; BOLD=blood oxygen level-dependent; SSFSE=single shot fast spin echo; M=male; F=female; T&T=developed by or descended from Talairach and Tournoux.

4. Discussion

Brain atlases are an important resource for neuroanatomical definition and are often the basis for automated image analyses, which are likely to become increasingly used for population imaging studies. It is important that users are aware of the origins and assumptions underlying these atlases. We identified 66 whole brain structural MRI atlases with a total of 10,354 “normal” subjects from 15 weeks gestational age to 92 years. The number of subjects in each atlas was generally rather small (median=43; mean=157; range=1-2,762; $n \geq 100 = 18$; $n \geq 1,000 = 3$) given that several hundreds or even thousands of subjects are required to represent population brain structure adequately (Mazziotta et al., 2001; Toga, 2002; Toga et al., 2006; Evans et al., 2012). Only 622 subjects (6%) had measures of medical, cognitive, and demographic data to support their classification as normal (Lemaitre et al., 2005). Thirteen atlases (~20%) were descended from the Talairach & Tournoux atlas (Talairach and Tournoux, 1988), e.g., MNI, ICBM, and “Brain atlas for healthy elderly”.

Specific populations should be analysed using an atlas derived from other subjects in that population, or a closely relevant population, otherwise systematic errors may be introduced, e.g., the overexpansion of atrophied brains registered to younger subject atlases (Buckner et al., 2004). Relevant to this, we suggest that the most appropriate atlas for a given study (should there be multiple atlases available with similar demographic, clinical and cognitive profiles) is the one which requires the least amount of global or regional warping from native subject space to atlas space (and vice-versa). The consequences of various degrees of processing and warping individual subjects to an atlas space have previously been analysed and discussed (Dickie et al., 2015a). The presence of cognitive deficits and medical conditions, e.g., vascular risk factors, also affect brain structure (Ritchie et al., 2015a; Dickie et al., 2016b) and therefore it is essential for this information to be measured and tabulated in brain atlases. Although we appreciate that such depths of data may be difficult and expensive to acquire their strong influence on brain structure makes them imperative for understanding the appearance and structure of brain atlases. Medical, cognitive, and demographic data that may be useful in understanding the structure of atlases at different stages of life have been described previously (Job et al., 2016). Given the wide variation and features of brain structure across the life course (Good et al.,

2001;Sowell et al., 2003;Allen et al., 2005;Raz et al., 2010), reliable studies, particularly at the extremes of life, require atlases with many more subjects including clinical and cognitive data and additional structural MRI sequences, e.g., T2-based sequences for measuring burden of small vessel disease (Wardlaw et al., 2013).

Such “big-data” approaches including a wide number of imaging sequences and supporting textual information have been successfully applied in studies with limited age ranges such as the “Human Connectome Project” which aims to map structural and functional connections in the healthy brain between ages 22 to 35 years (Van Essen et al., 2012) and UK Biobank (Miller et al., 2016). The challenge is to collect similarly rich and relevant data, including sequences such as T2* and FLAIR and vascular risk factor measures for appropriately characterising cerebrovascular and cognitive development/ ageing effects on brain structure, at the extremes of life. An international collaborative and aggregative approach may be the best way of achieving this goal as was recently agreed by a panel of experts in structural brain mapping in 2014 (Job et al., 2016) and as is evidenced in similar efforts in functional imaging (Zuo et al., 2014). Although there are challenges to aggregating brain MRI from multiple centres/ scanners, particularly in functional connectomics (Zuo and Xing, 2014), these issues have received great attention (e.g., Gountouna et al., 2010;Gradin et al., 2010) and the variability between scanners has often shown to be nominal compared to the great variability in brain structure among even people of the same age, gender, and cognitive status (Dickie et al., 2013;Ritchie et al., 2015b;Miller et al., 2016).

High resolution structural MRI is increasingly used in population imaging to study brain development in fetal (pre-birth), neonatal (birth to 4 weeks corrected gestational age) and paediatric (1 month to 18 years) populations because of its utility to: provide quantitative measures of typical brain growth; map atypical growth following complications such as preterm birth, perinatal asphyxia and stroke; evaluate tissue effects of neuroprotective treatment strategies; identify the neural substrates of long-term neurodevelopmental impairments; and because it has potential to uncover early

1 life origins of adult neurological and psychiatric disease. All of these applications
2 benefit from the anatomic context provided by atlases.

3
4 There are challenges in analysing structural images in early and late life. These begin
5 during image acquisition and extend into image analysis. For example, infant
6 participants are asleep during scanning while adults are usually awake; motion
7 artefacts are generally low in mid-life but increase at the extremes of life; and heart
8 and respiratory rates also vary greatly through life (Zuo et al.). Brain structural
9 patterns also vary greatly through life: in early life growth is rapid and head shape and
10 size varies, with a changes in tissue composition and relatively low spatial resolution
11 (Matsuzawa et al., 2001). In older people there is accelerated brain tissue loss,
12 reduced cortical contrast, white matter disease, enlarged perivascular spaces, stroke
13 infarcts, and microbleeds, among other features (Raz et al., 2010; Wardlaw et al.,
14 2013; Dickie et al., 2016b). There have been several (N=19) fetal, neonate or infant
15 (<age 5) atlases published, but our review found relatively limited age-specific
16 childhood (N=6: >5 years and <18 years) and older adult atlases (N=7: >60 years)
17 compared to young/middle-aged adult atlases (N=23). Despite their current under-
18 representation in the literature, age-specific atlases in childhood and old age may have
19 important uses in research and clinical practice, such as providing targets for aiding
20 classification and diagnoses of developmental and neurodegenerative diseases (Farrell
21 et al., 2009; Dickie et al., 2013; Dickie et al., 2014), particularly since better
22 understanding of normal development, ageing and dementia prevention are major
23 focuses of many large population studies.

24
25 Most atlases we found were based on mean/ parametric statistics and designed to
26 provide a standard space for voxel-wise analyses or support tissue/ ROI volume
27 segmentation. In contrast, the “Normal reference MR images for the brain” atlas was
28 based on qualitatively determined percentile ranks of brain volumes during normal
29 ageing and designed to support clinical diagnoses of whole brain volume loss in
30 ageing (65-70 and 75-80 year old) patients (Farrell et al., 2009). These clinical atlases
31 are designed to “calibrate” differences in perception between neuroradiologists and
32 have been of growing interest and in increased use since their inception in 2009
33 (Farrell et al., 2009; Hoggard, 2009; Job et al., 2016). Additionally, increased interest

1 in use of computational automated image processing in clinical practice, e.g., to assess
2 brain, hippocampus, or white matter lesion volumes, relies on availability of relevant
3 and reliable age-relevant atlases. Atlases based on parametric statistics, e.g., mean and
4 standard deviation, are not suitable to define the irregular brain volume distributions
5 in old age (Dickie et al., 2013; Dickie et al., 2015a). Therefore, nonparametric
6 statistics were recently applied quantitatively to derive voxel-based percentile ranks
7 and limits of normal ageing GM, but this atlas was limited by the use of only T1
8 sequences and a wide age range (Dickie et al., 2015a). Further work in developing
9 nonparametric distributional representations of the brain, including a broad range of
10 sequences in well described (cognitively and medically) age-specific groups, may
11 lead to clinically useful atlases for supporting diagnoses of developmental and
12 neurodegenerative disease (Farrell et al., 2009; Wardlaw et al., 2013; Dickie et al.,
13 2014).

14
15 The strengths of our review include the use of structured methods, that were reported
16 following the PRISMA Guidelines (Moher et al., 2009), over approximately six years.
17 We also conducted an exhaustive manual search of printed and online materials, and
18 provided a structured evaluation of brain atlases according to pre-specified criteria.
19 This allowed us to produce a holistic review of structural MRI brain atlases from
20 across the life course in detail that we have not found previously. But despite these
21 strengths, our review also has some limitations. The atlases we found were openly
22 published, and identified through a formal search thus we may not have identified all
23 relevant atlases, e.g., those described as part of larger studies (and therefore
24 potentially not visible through traditional search methods) or those not published/
25 openly accessible. We report data as described in the paper or website, and it is
26 possible that additional data, e.g., on subjects' age, sex, clinical information, was
27 collected and may have been published elsewhere. We did not contact authors for
28 additional information. Further, we did not investigate potential uses for atlases
29 beyond those described in the original manuscripts/ sources. It could be that any one
30 of these atlases may be modified to serve additional purposes. Related to this, we
31 described the methods and uses of each atlas according to our interpretation of the
32 source manuscripts/ reference manuals, which may differ from the meaning intended
33 by the original authors.

1
2 Notwithstanding these limitations, we have reviewed and described structural MRI
3 brain atlases from across the life course and found that they were mostly of modest
4 size with limited supporting subject information, developed with restricted image
5 sequences for specific processing purposes, and that childhood and elderly
6 populations were under-represented. We conclude that there is a continuing need for
7 multi-sequence structural MRI, and the associated clinical, medical, and demographic
8 data, collected in population imaging studies to be made widely available (with
9 appropriate legal and ethical approvals) to create nonparametric brain atlases that
10 adequately reflect the variability and features of brain changes throughout the life
11 course. Brain image databanks, such as Brain Imaging in Normal Subjects (BRAINS;
12 <https://www.brainsimagebank.ac.uk/>; Job et al., 2016), should work together to
13 maximise sample sizes, generalisability and optimise data use to benefit analyses in
14 population imaging studies and in future clinical practice.

17 **Acknowledgements**

19 The authors would like to gratefully acknowledge and thank the following centres and
20 funders. This work was carried out in The University of Edinburgh Brain Research
21 Imaging Centre (BRIC; <http://www.bric.ed.ac.uk/>) within the Department of
22 Neuroimaging Sciences. BRIC is part of the Scottish Imaging Network, A Platform
23 for Scientific Excellence (SINAPSE) collaboration (<http://www.sinapse.ac.uk/>),
24 funded by the Scottish Funding Council, Scottish Executive Chief Scientist Office,
25 and the six collaborator Universities. Professor Joanna M. Wardlaw was funded by
26 the Scottish Funding Council and Scottish Executive Chief Scientist Office through
27 the SINAPSE collaboration. David Alexander Dickie was funded by a SINAPSE
28 industrial collaboration (SPIRIT) PhD scholarship, a Medical Research Council
29 (MRC) scholarship, and the Tony Watson Scholarship bequest to The University of
30 Edinburgh; and is currently funded by Innovate UK. Dr Dominic E. Job was funded
31 by Wellcome Trust Grant 007393/Z/05/Z. Funding from Edinburgh and Lothians
32 Health Foundation 53/311 and BBSRC Sparking Impact SI 2013-0210 is gratefully
33 acknowledged. The University of Edinburgh Centre for Cognitive Aging and
34 Cognitive Epidemiology (S.D.S) is part of the cross council Lifelong Health and

- 1 Wellbeing Initiative (G0700704/84698). Funding from the Biotechnology and
- 2 Biological Sciences Research Council, Engineering and Physical Sciences Research
- 3 Council, Economic and Social Research Council, Medical Research Council is also
- 4 gratefully acknowledged.

Provisional

References

- Adelman, G., and Smith, B.H. (1987). *Encyclopedia of Neuroscience*. Boston: Birkhäuser.
- Ahsan, R.L., Allom, R., Gousias, I.S., Habib, H., Turkheimer, F.E., Free, S., Lemieux, L., Myers, R., Duncan, J.S., Brooks, D.J., Koepp, M.J., and Hammers, A. (2007). Volumes, spatial extents and a probabilistic atlas of the human basal ganglia and thalamus. *NeuroImage* 38, 261-270.
- Allen Institute for Brain Science (2009). *Allen Human Brain Atlas* [Online]. Available: <http://humancortex.alleninstitute.org> [Accessed 26 August 2013].
- Allen, J.S., Bruss, J., Brown, C.K., and Damasio, H. (2005). Normal neuroanatomical variation due to age: the major lobes and a parcellation of the temporal region. *Neurobiology of Aging* 26, 1245-1260.
- Altaye, M., Holland, S.K., Wilke, M., and Gaser, C. (2008). Infant brain probability templates for MRI segmentation and normalization. *NeuroImage* 43, 721-730.
- Aubert-Broche, B., Evans, A.C., and Collins, L. (2006). A new improved version of the realistic digital brain phantom. *NeuroImage* 32, 138-145.
- Avants, B.B., Duda, J.T., Kilroy, E., Krasileva, K., Jann, K., Kandel, B.T., Tustison, N.J., Yan, L., Jog, M., Smith, R., Wang, Y., Dapretto, M., and Wang, D.J.J. (2015). The pediatric template of brain perfusion. *Scientific Data* 2, 150003.
- Avants, B.B., Epstein, C.L., Grossman, M., and Gee, J.C. (2008). Symmetric diffeomorphic image registration with cross-correlation: Evaluating automated labeling of elderly and neurodegenerative brain. *Medical Image Analysis* 12, 26-41.
- Bai, J., Abdul-Rahman, M.F., Rifkin-Graboi, A., Chong, Y.-S., Kwek, K., Saw, S.-M., Godfrey, K.M., Gluckman, P.D., Fortier, M.V., Meaney, M.J., and Qiu, A. (2012). Population Differences in Brain Morphology and Microstructure among Chinese, Malay, and Indian Neonates. *PLoS ONE* 7, e47816.
- Betz, W. (1874). Anatomischer nachweis zweier gehirncentra. *Zentralbl Med Wiss* 12.
- Blesa, M., Serag, A., Wilkinson, A.G., Anblagan, D., Telford, E.J., Pataky, R., Sparrow, S.A., Macnaught, G., Semple, S.I., Bastin, M.E., and Boardman, J.P. (2016). Parcellation of the Healthy Neonatal Brain into 107 Regions Using Atlas Propagation through Intermediate Time Points in Childhood. *Frontiers in Neuroscience* 10, 220.
- Bossa, M., Hernandez, M., and Olmos, S. (2007). "Contributions to 3D diffeomorphic atlas estimation: application to brain images", in: *Proceedings of the 10th international conference on Medical image computing and computer-assisted intervention - Volume Part I*. (Brisbane, Australia: Springer-Verlag).
- Brett, M., Christoff, K., Cusack, R., and Lancaster, J. (2001). Using the Talairach atlas with the MNI template. *Neuroimage* 13, S85.
- Brodmann, K. (1909). *Vergleichende Lokalisationslehre der Großhirnrinde in ihren Prinzipien dargestellt auf Grund des Zellenbaues*. Leipzig: Barth.
- Brodmann, K. (1994). *The Principles of Comparative Localisation in the Cerebral Cortex Based on Cytoarchitectonics*. London: Smith-Gordon.
- Buckner, R.L., Head, D., Parker, J., Fotenos, A.F., Marcus, D., Morris, J.C., and Snyder, A.Z. (2004). A unified approach for morphometric and functional data analysis in young, old, and demented adults using automated atlas-based head size normalization: reliability and validation against manual measurement of total intracranial volume. *Neuroimage* 23, 724-738.

- 1 Chen, T., Rangarajan, A., Eizenschenk, S.J., and Vemuri, B.C. (2012). Construction
2 of a neuroanatomical shape complex atlas from 3D MRI brain structures.
3 *NeuroImage* 60, 1778-1787.
- 4 Courchesne, E., Chisum, H.J., Townsend, J., Cowles, A., Covington, J., Egaas, B.,
5 Harwood, M., Hinds, S., and Press, G.A. (2000). Normal Brain Development
6 and Aging: Quantitative Analysis at in Vivo MR Imaging in Healthy
7 Volunteers. *Radiology* 216, 672-682.
- 8 Deary, I.J., Gow, A.J., Pattie, A., and Starr, J.M. (2012). Cohort Profile: The Lothian
9 Birth Cohorts of 1921 and 1936. *International Journal of Epidemiology* 41,
10 1576-1584.
- 11 Desikan, R.S., Ségonne, F., Fischl, B., Quinn, B.T., Dickerson, B.C., Blacker, D.,
12 Buckner, R.L., Dale, A.M., Maguire, R.P., and Hyman, B.T. (2006). An
13 automated labeling system for subdividing the human cerebral cortex on MRI
14 scans into gyral based regions of interest. *Neuroimage* 31, 968-980.
- 15 Destrieux, C., Fischl, B., Dale, A., and Halgren, E. (2010). Automatic parcellation of
16 human cortical gyri and sulci using standard anatomical nomenclature.
17 *NeuroImage* 53, 1-15.
- 18 Devlin, J.T., and Poldrack, R.A. (2007). In praise of tedious anatomy. *Neuroimage* 37,
19 1033-1041.
- 20 Dickie, D.A., Job, D.E., Gonzalez, D.R., Shenkin, S.D., Ahearn, T.S., Murray, A.D.,
21 and Wardlaw, J.M. (2013). Variance in Brain Volume with Advancing Age:
22 Implications for Defining the Limits of Normality. *PLoS ONE* 8, e84093.
- 23 Dickie, D.A., Job, D.E., Gonzalez, D.R., Shenkin, S.D., and Wardlaw, J.M. (2015a).
24 Use of Brain MRI Atlases to Determine Boundaries of Age-Related
25 Pathology: The Importance of Statistical Method. *PLoS ONE* 10, e0127939.
- 26 Dickie, D.A., Job, D.E., Rodriguez, D., Robson, A., Danso, S., Pernet, C., Bastin,
27 M.E., Deary, I.J., Shenkin, S.D., and Wardlaw, J.M. (2016a). Brain Imaging of
28 Normal Subjects (BRAINS) age-specific MRI atlases from young adults to the
29 very elderly (v1.0).
- 30 Dickie, D.A., Job, D.E., Sparrow, S., Piyasena, C., Wilkinson, G., Wardlaw, J.M., and
31 Boardman, J.P. (Year). "Preterm infant brain pathology revealed in individuals
32 by voxel ranking against a normal term atlas", in: *Proceedings of the 20th*
33 *Annual Meeting of the Organization for Human Brain Mapping*).
- 34 Dickie, D.A., Karama, S., Ritchie, S.J., Cox, S.R., Sakka, E., Royle, N.A., Aribisala,
35 B.S., Hernández, M.V., Maniega, S.M., Pattie, A., Corley, J., Starr, J.M.,
36 Bastin, M.E., Evans, A.C., Deary, I.J., and Wardlaw, J.M. (2015b).
37 Progression of White Matter Disease and Cortical Thinning Are Not Related
38 in Older Community-Dwelling Subjects. *Stroke*.
- 39 Dickie, D.A., Ritchie, S.J., Cox, S.R., Sakka, E., Royle, N.A., Aribisala, B.S., Valdés
40 Hernández, M.D.C., Maniega, S.M., Pattie, A., Corley, J., Starr, J.M., Bastin,
41 M.E., Deary, I.J., and Wardlaw, J.M. (2016b). Vascular risk factors and
42 progression of white matter hyperintensities in the Lothian Birth Cohort 1936.
43 *Neurobiology of Aging* 42, 116-123.
- 44 Eickhoff, S.B., Stephan, K.E., Mohlberg, H., Grefkes, C., Fink, G.R., Amunts, K., and
45 Zilles, K. (2005). A new SPM toolbox for combining probabilistic
46 cytoarchitectonic maps and functional imaging data. *Neuroimage* 25, 1325-
47 1335.
- 48 Evans, A.C., Collins, D.L., Mills, S.R., Brown, E.D., Kelly, R.L., and Peters, T.M.
49 (Year). "3D statistical neuroanatomical models from 305 MRI volumes", in:

- 1 *IEEE Nuclear Science Symposium and Medical Imaging Conference*), 1813-
2 1817. (1993).
- 3 Evans, A.C., Janke, A.L., Collins, D.L., and Baillet, S. (2012). Brain templates and
4 atlases. *Neuroimage* 62, 911-922.
- 5 Fan, L., Li, H., Zhuo, J., Zhang, Y., Wang, J., Chen, L., Yang, Z., Chu, C., Xie, S.,
6 Laird, A.R., Fox, P.T., Eickhoff, S.B., Yu, C., and Jiang, T. (2016). The
7 Human Brainnetome Atlas: A New Brain Atlas Based on Connectional
8 Architecture. *Cerebral Cortex*.
- 9 Farrell, C., Chappell, F., Armitage, P.A., Keston, P., MacLulich, A., Shenkin, S., and
10 Wardlaw, J.M. (2009). Development and initial testing of normal reference
11 MR images for the brain at ages 65–70 and 75–80 years. *European Radiology*
12 19, 177-183.
- 13 Fillmore, P.T., Phillips-Meek, M., and Richards, J.E. (2015). Age-specific MRI brain
14 and head templates for healthy adults from twenty through eighty-nine years
15 of age. *Frontiers in Aging Neuroscience* 7.
- 16 Fmrib (2008). *Atlases included with FSL* [Online]. Available:
17 <http://www.fmrib.ox.ac.uk/fsl/data/atlas-descriptions.html> [Accessed 25
18 March 2011].
- 19 Fonov, V., Evans, A.C., Botteron, K., Almli, C.R., Mckinstry, R.C., and Collins, D.L.
20 (2011). Unbiased average age-appropriate atlases for pediatric studies.
21 *NeuroImage* 54, 313-327.
- 22 Gholipour, A., Limperopoulos, C., Clancy, S., Clouchoux, C., Akhondi-Asl, A.,
23 Estroff, J.A., and Warfield, S.K. (2014). Construction of a Deformable
24 Spatiotemporal MRI Atlas of the Fetal Brain: Evaluation of Similarity Metrics
25 and Deformation Models. *Med Image Comput Comput Assist Interv* 17, 292-
26 299.
- 27 Glasser, M.F., Coalson, T.S., Robinson, E.C., Hacker, C.D., Harwell, J., Yacoub, E.,
28 Ugurbil, K., Andersson, J., Beckmann, C.F., Jenkinson, M., Smith, S.M., and
29 Van Essen, D.C. (2016). A multi-modal parcellation of human cerebral cortex.
30 *Nature* advance online publication.
- 31 Gogtay, N., Giedd, J.N., Lusk, L., Hayashi, K.M., Greenstein, D., Vaituzis, A.C.,
32 Nugent, T.F., Herman, D.H., Clasen, L.S., Toga, A.W., Rapoport, J.L., and
33 Thompson, P.M. (2004). Dynamic mapping of human cortical development
34 during childhood through early adulthood. *Proceedings of the National*
35 *Academy of Sciences of the United States of America* 101, 8174-8179.
- 36 Good, C.D., Johnsrude, I.S., Ashburner, J., Henson, R.N.A., Friston, K.J., and
37 Frackowiak, R.S.J. (2001). A Voxel-Based Morphometric Study of Ageing in
38 465 Normal Adult Human Brains. *Neuroimage* 14, 21-36.
- 39 Gountouna, V., Job, D., McIntosh, A., Moorhead, T., Lymer, G., Whalley, H., Hall, J.,
40 Waiter, G., Brennan, D., and McGonigle, D. (2010). Functional magnetic
41 resonance imaging (fMRI) reproducibility and variance components across
42 visits and scanning sites with a finger tapping task. *Neuroimage* 49, 552-560.
- 43 Gousias, I.S., Edwards, A.D., Rutherford, M.A., Counsell, S.J., Hajnal, J.V.,
44 Rueckert, D., and Hammers, A. (2012). Magnetic resonance imaging of the
45 newborn brain: Manual segmentation of labelled atlases in term-born and
46 preterm infants. *NeuroImage* 62, 1499-1509.
- 47 Gousias, I.S., Rueckert, D., Heckemann, R.A., Dyet, L.E., Boardman, J.P., Edwards,
48 A.D., and Hammers, A. (2008). Automatic segmentation of brain MRIs of 2-
49 year-olds into 83 regions of interest. *NeuroImage* 40, 672-684.

- 1 Grabner, G., Janke, A.L., Budge, M.M., Smith, D., Pruessner, J., and Collins, D.L.
2 (2006). Symmetric atlasing and model based segmentation: an application to
3 the hippocampus in older adults. *Medical Image Computing and Computer-*
4 *Assisted Intervention* 4191, 58-66.
- 5 Gradin, V., Gountouna, V.E., Waiter, G., Ahearn, T.S., Brennan, D., Condon, B.,
6 Marshall, I., McGonigle, D.J., Murray, A.D., and Whalley, H. (2010).
7 Between-and within-scanner variability in the CaliBrain study n-back
8 cognitive task. *Psychiatry Research: Neuroimaging* 184, 86-95.
- 9 Gur, R.C., Mozley, P.D., Resnick, S.M., Gottlieb, G.L., Kohn, M., Zimmerman, R.,
10 Herman, G., Atlas, S., Grossman, R., Berretta, D., Erwin, R., and Gur, R.E.
11 (1991). Gender differences in age effect on brain atrophy measured by
12 magnetic resonance imaging. *Proceedings of the National Academy of*
13 *Sciences of the United States of America* 88, 2845-2849.
- 14 Habas, P.A., Kim, K., Corbett-Detig, J.M., Rousseau, F., Glenn, O.A., Barkovich,
15 A.J., and Studholme, C. (2010). A spatiotemporal atlas of MR intensity, tissue
16 probability and shape of the fetal brain with application to segmentation.
17 *NeuroImage* 53, 460-470.
- 18 Hammers, A., Allom, R., Koepp, M., Free, S., Myers, R., Lemieux, L., Mitchell, T.,
19 Brooks, D., and Duncan, J. (2003). Three-dimensional maximum probability
20 atlas of the human brain, with particular reference to the temporal lobe.
21 *Human Brain Mapping* 19, 224-247.
- 22 Hashioka, A., Kobashi, S., Kuramoto, K., Wakata, Y., Ando, K., Ishikura, R.,
23 Ishikawa, T., Hirota, S., and Hata, Y. (2012). A neonatal brain MR image
24 template of 1 week newborn. *International Journal of Computer Assisted*
25 *Radiology and Surgery* 7, 273-280.
- 26 Hoggard, N. (2009). Re: Development and initial testing of normal reference MR
27 images for the brain at ages 65–70 and 75–80 years. *European Radiology* 19,
28 1025-1025.
- 29 Holmes, C.J., Hoge, R., Collins, L., Woods, R., Toga, A.W., and Evans, A.C. (1998).
30 Enhancement of MR images using registration for signal averaging. *Journal of*
31 *Computer Assisted Tomography* 22, 324.
- 32 Jao, T., Chang, C.Y., Li, C.W., Chen, D.Y., Wu, E., Wu, C.W., Tsou, C.H., Ho, C.C.,
33 and Chen, J.H. (Year). "Development of NTU standard Chinese brain
34 template: Morphologic and functional comparison with MNI template using
35 magnetic resonance imaging", in: *2009 Annual International Conference of*
36 *the IEEE Engineering in Medicine and Biology Society*), 4779-4782.
- 37 Job, D.E., Dickie, D.A., Rodriguez, D., Robson, A., Danso, S., Pernet, C., Bastin,
38 M.E., Boardman, J.P., Murray, A.D., Ahearn, T., Waiter, G.D., Staff, R.T.,
39 Deary, I.J., Shenkin, S.D., and Wardlaw, J.M. (2016). A brain imaging
40 repository of normal structural MRI across the life course: Brain Images of
41 Normal Subjects (BRAINS). *NeuroImage*.
- 42 Kabdebon, C., Leroy, F., Simmonet, H., Perrot, M., Dubois, J., and Dehaene-
43 Lambertz, G. (2014). Anatomical correlations of the international 10–20
44 sensor placement system in infants. *NeuroImage* 99, 342-356.
- 45 Kazemi, K., Ghadimi, S., Abrishami-Moghaddam, H., Grebe, R., Gondry-Jouet, C.,
46 and Wallois, F. (Year). "Neonatal probabilistic models for brain, CSF and
47 skull using T1-MRI data: Preliminary results", in: *2008 30th Annual*
48 *International Conference of the IEEE Engineering in Medicine and Biology*
49 *Society*), 3892-3895.

- 1 Kazemi, K., Moghaddam, H.A., Grebe, R., Gondry-Jouet, C., and Wallois, F. (2007).
- 2 A neonatal atlas template for spatial normalization of whole-brain magnetic
- 3 resonance images of newborns: Preliminary results. *NeuroImage* 37, 463-473.
- 4 Klein, A., and Tourville, J. (2012). 101 labeled brain images and a consistent human
- 5 cortical labeling protocol. *Frontiers in Neuroscience* 6.
- 6 Kuklisova-Murgasova, M., Aljabar, P., Srinivasan, L., Counsell, S.J., Doria, V.,
- 7 Serag, A., Gousias, I.S., Boardman, J.P., Rutherford, M.A., Edwards, A.D.,
- 8 Hajnal, J.V., and Rueckert, D. (2011). A dynamic 4D probabilistic atlas of the
- 9 developing brain. *NeuroImage* 54, 2750-2763.
- 10 Lalys, F., Haegelen, C., Ferre, J.-C., El-Ganaoui, O., and Jannin, P. (2010).
- 11 Construction and assessment of a 3-T MRI brain template. *NeuroImage* 49,
- 12 345-354.
- 13 Lancaster, J.L., Tordesillas-Gutiérrez, D., Martinez, M., Salinas, F., Evans, A., Zilles,
- 14 K., Mazziotta, J.C., and Fox, P.T. (2007). Bias between MNI and Talairach
- 15 coordinates analyzed using the ICBM-152 brain template. *Human Brain*
- 16 *Mapping* 28, 1194-1205.
- 17 Lee, J.S., Lee, D.S., Kim, J., Kim, Y.K., Kang, E., Kang, H., Kang, K.W., Lee, J.M.,
- 18 Kim, J.-J., Park, H.-J., Kwon, J.S., Kim, S.I., Yoo, T.W., Chang, K.-H., and
- 19 Lee, M.C. (2005). Development of Korean Standard Brain Templates. *J*
- 20 *Korean Med Sci* 20, 483-488.
- 21 Lemaitre, H., Crivello, F., Grassiot, B., Alperovitch, A., Tzourio, C., and Mazoyer, B.
- 22 (2005). Age-and sex-related effects on the neuroanatomy of healthy elderly.
- 23 *Neuroimage* 26, 900-911.
- 24 Lim, I.a.L., Faria, A.V., Li, X., Hsu, J.T.C., Airan, R.D., Mori, S., and Van Zijl,
- 25 P.C.M. (2013). Human brain atlas for automated region of interest selection in
- 26 quantitative susceptibility mapping: application to determine iron content in
- 27 deep gray matter structures. *NeuroImage* 82, 449-469.
- 28 Loni (2011). *Alzheimer's Disease Template* [Online]. Available:
- 29 http://www.loni.ucla.edu/Atlases/Atlas_Detail.jsp?atlas_id=8 [Accessed].
- 30 Luders, E., Narr, K.L., Thompson, P.M., Woods, R.P., Rex, D.E., Jancke, L.,
- 31 Steinmetz, H., and Toga, A.W. (2005). Mapping cortical gray matter in the
- 32 young adult brain: Effects of gender. *NeuroImage* 26, 493-501.
- 33 Makropoulos, A., Aljabar, P., Wright, R., Hüning, B., Merchant, N., Arichi, T., Tusor,
- 34 N., Hajnal, J.V., Edwards, A.D., Counsell, S.J., and Rueckert, D. (2016).
- 35 Regional growth and atlasing of the developing human brain. *NeuroImage*
- 36 125, 456-478.
- 37 Maldjian, J.A., Laurienti, P.J., Kraft, R.A., and Burdette, J.H. (2003). An automated
- 38 method for neuroanatomic and cytoarchitectonic atlas-based interrogation of
- 39 fMRI data sets. *Neuroimage* 19, 1233-1239.
- 40 Matsuzawa, J., Matsui, M., Konishi, T., Noguchi, K., Gur, R.C., Bilker, W., and
- 41 Miyawaki, T. (2001). Age-related Volumetric Changes of Brain Gray and
- 42 White Matter in Healthy Infants and Children. *Cerebral Cortex* 11, 335-342.
- 43 Mazziotta, J., Toga, A., Evans, A., Fox, P., Lancaster, J., Zilles, K., Woods, R., Paus,
- 44 T., Simpson, G., Pike, B., Holmes, C., Collins, L., Thompson, P., Macdonald,
- 45 D., Iacoboni, M., Schormann, T., Amunts, K., Palomero-Gallagher, N., Geyer,
- 46 S., Parsons, L., Narr, K., Kabani, N., Le Goualher, G., Boomsma, D., Cannon,
- 47 T., Kawashima, R., and Mazoyer, B. (2001). A probabilistic atlas and
- 48 reference system for the human brain: International Consortium for Brain
- 49 Mapping (ICBM). *Philosophical Transactions of the Royal Society of London*
- 50 *B Biological Sciences* 356, 1293-1322.

- 1 Miller, K.L., Alfaro-Almagro, F., Bangerter, N.K., Thomas, D.L., Yacoub, E., Xu, J.,
2 Bartsch, A.J., Jbabdi, S., Sotiropoulos, S.N., Andersson, J.L.R., Griffanti, L.,
3 Douaud, G., Okell, T.W., Weale, P., Dragonu, I., Garratt, S., Hudson, S.,
4 Collins, R., Jenkinson, M., Matthews, P.M., and Smith, S.M. (2016).
5 Multimodal population brain imaging in the UK Biobank prospective
6 epidemiological study. *Nat Neurosci* Advance Online Publication.
- 7 Moher, D., Liberati, A., Tetzlaff, J., and Altman, D.G. (2009). Preferred reporting
8 items for systematic reviews and meta-analyses: the PRISMA statement. *PLoS*
9 *Medicine* 6, e1000097.
- 10 Muzik, O., Chugani, D.C., Juhász, C., Shen, C., and Chugani, H.T. (2000). Statistical
11 Parametric Mapping: Assessment of Application in Children. *NeuroImage* 12,
12 538-549.
- 13 Nowinski, W.L. (2005). The cerefy brain atlases. *Neuroinformatics* 3, 293-300.
- 14 Nowinski, W.L., Chua, B.C., Qian, G.Y., and Nowinska, N.G. (2012). The human
15 brain in 1700 pieces: Design and development of a three-dimensional,
16 interactive and reference atlas. *Journal of Neuroscience Methods* 204, 44-60.
- 17 O'connor, J.P.B. (2003). Thomas Willis and the background to Cerebri Anatome.
18 *Journal of the Royal Society of Medicine* 96, 139-143.
- 19 Oishi, K., Mori, S., Donohue, P.K., Ernst, T., Anderson, L., Buchthal, S., Faria, A.,
20 Jiang, H., Li, X., Miller, M.I., Van Zijl, P.C.M., and Chang, L. (2011). Multi-
21 contrast human neonatal brain atlas: Application to normal neonate
22 development analysis. *NeuroImage* 56, 8-20.
- 23 Raz, N., Ghisletta, P., Rodrigue, K.M., Kennedy, K.M., and Lindenberger, U. (2010).
24 Trajectories of brain aging in middle-aged and older adults: regional and
25 individual differences. *Neuroimage* 51, 501-511.
- 26 Richards, J.E., Sanchez, C., Phillips-Meek, M., and Xie, W. (2016). A database of
27 age-appropriate average MRI templates. *NeuroImage* 124, Part B, 1254-1259.
- 28 Ritchie, S.J., Dickie, D.A., Cox, S.R., Valdes Hernandez, M.D.C., Corley, J., Royle,
29 N.A., Pattie, A., Aribisala, B.S., Redmond, P., Muñoz Maniega, S., Taylor,
30 A.M., Sibbett, R., Gow, A.J., Starr, J.M., Bastin, M.E., Wardlaw, J.M., and
31 Deary, I.J. (2015a). Brain volumetric changes and cognitive ageing during the
32 eighth decade of life. *Human Brain Mapping* 36, 4910-4925.
- 33 Ritchie, S.J., Dickie, D.A., Cox, S.R., Valdes Hernandez, M.D.C., Corley, J., Royle,
34 N.A., Pattie, A., Aribisala, B.S., Redmond, P., Muñoz Maniega, S., Taylor,
35 A.M., Sibbett, R., Gow, A.J., Starr, J.M., Bastin, M.E., Wardlaw, J.M., and
36 Deary, I.J. (2015b). Brain volumetric changes and cognitive ageing during the
37 eighth decade of life. *Human Brain Mapping*, n/a-n/a.
- 38 Rohlfing, T., Zahr, N., Sullivan, E., and Pfefferbaum, A. (2010). The SRI24
39 multichannel atlas of normal adult human brain structure. *Human Brain*
40 *Mapping* 31, 798-819.
- 41 Rorden, C., Bonilha, L., and Nichols, T.E. (2007). Rank-order versus mean based
42 statistics for neuroimaging. *Neuroimage* 35, 1531-1537.
- 43 Sanchez, C.E., Richards, J.E., and Almli, C.R. (2012a). Age-Specific MRI Templates
44 for Pediatric Neuroimaging. *Developmental Neuropsychology* 37, 379-399.
- 45 Sanchez, C.E., Richards, J.E., and Almli, C.R. (2012b). Neurodevelopmental MRI
46 brain templates for children from 2 weeks to 4 years of age. *Developmental*
47 *psychobiology* 54, 77-91.
- 48 Schifter, T., Turkington, T.G., Berlangieri, S.U., Hoffman, J.M., Macfall, J.R.,
49 Pelizzari, C.A., Tien, R.D., and Coleman, R.E. (1993). Normal brain F-18
50 FDG-PET and MRI anatomy. *Clin Nucl Med* 18, 578-582.

- 1 Serag, A., Aljabar, P., Ball, G., Counsell, S.J., Boardman, J.P., Rutherford, M.A.,
2 Edwards, A.D., Hajnal, J.V., and Rueckert, D. (2012a). Construction of a
3 consistent high-definition spatio-temporal atlas of the developing brain using
4 adaptive kernel regression. *NeuroImage* 59, 2255-2265.
- 5 Serag, A., Kyriakopoulou, V., Rutherford, M., Edwards, A., Hajnal, J., Aljabar, P.,
6 Counsell, S., Boardman, J., and Rueckert, D. (2012b). A multi-channel 4D
7 probabilistic atlas of the developing brain: application to fetuses and neonates.
8 *Annals of the BMVA*, 1-14.
- 9 Shan, Z.Y., Parra, C., Ji, Q., Ogg, R.J., Zhang, Y., Laningham, F.H., and Reddick,
10 W.E. (2006). "A Digital Pediatric Brain Structure Atlas from T1-Weighted
11 MR Images," in *Medical Image Computing and Computer-Assisted*
12 *Intervention – MICCAI 2006: 9th International Conference, Copenhagen,*
13 *Denmark, October 1-6, 2006. Proceedings, Part II*, eds. R. Larsen, M. Nielsen
14 & J. Sporring. (Berlin, Heidelberg: Springer Berlin Heidelberg), 332-339.
- 15 Shattuck, D.W., Mirza, M., Adisetiyo, V., Hojatkashani, C., Salamon, G., Narr, K.L.,
16 Poldrack, R.A., Bilder, R.M., and Toga, A.W. (2008). Construction of a 3D
17 Probabilistic Atlas of Human Cortical Structures. *NeuroImage* 39, 1064-1080.
- 18 Shenton, M., Kikinis, R., Mccarley, W., Saiviroonporn, P., Hokama, H., Robatino, A.,
19 Metcalf, D., Wible, C., Portas, C., and Iosifescu, D. (1995). "Harvard brain
20 atlas: a teaching and visualization tool", in: *Biomedical Visualisation*.
21 (Atlanta, GA: IEEE Computer Society).
- 22 Shi, F., Yap, P.-T., Fan, Y., Gilmore, J.H., Lin, W., and Shen, D. (2010). Construction
23 of multi-region-multi-reference atlases for neonatal brain MRI segmentation.
24 *NeuroImage* 51, 684-693.
- 25 Shi, F., Yap, P.-T., Wu, G., Jia, H., Gilmore, J.H., Lin, W., and Shen, D. (2011).
26 Infant Brain Atlases from Neonates to 1- and 2-Year-Olds. *PLoS ONE* 6,
27 e18746.
- 28 Sowell, E.R., Peterson, B.S., Thompson, P.M., Welcome, S.E., Henkenius, A.L., and
29 Toga, A.W. (2003). Mapping cortical change across the human life span.
30 *Nature Neuroscience* 6, 309-315.
- 31 Subsol, G., Roberts, N., Doran, M., Thirion, J.-P., and Whitehouse, G.H. (1997).
32 Automatic analysis of cerebral atrophy. *Magnetic Resonance Imaging* 15, 917-
33 927.
- 34 Talairach, J., Szikla, G., Tournoux, P., Prosalenti, A., Bordas-Ferrier, M., Covello,
35 L., Jacob, M., and Mempel, E. (1967). *Atlas d'anatomie stereotaxique du*
36 *telencephale*. Paris: Masson.
- 37 Talairach, J., and Tournoux, P. (1988). *Co-planar Stereotactic Atlas of the Human*
38 *Brain: 3-dimensional Proportional System: An Approach to Cerebral*
39 *Imaging*. Stuttgart: Georg Thieme Verlag.
- 40 Tang, Y., Hojatkashani, C., Dinov, I., Sun, B., Fan, L., Lin, X., Qi, H., Hua, X., Liu,
41 S., and Toga, A. (2010). The construction of a Chinese MRI brain atlas: A
42 morphometric comparison study between Chinese and Caucasian cohorts.
43 *Neuroimage* 51, 33-41.
- 44 Toga, A.W. (2002). Neuroimage databases: the good, the bad and the ugly. *Nature*
45 *Reviews Neuroscience* 3, 302-309.
- 46 Toga, A.W., and Thompson, P.M. (2007). What is Where and Why it is Important.
47 *NeuroImage* 37, 1045-1068.
- 48 Toga, A.W., Thompson, P.M., Mori, S., Amunts, K., and Zilles, K. (2006). Towards
49 multimodal atlases of the human brain. *Nature Reviews Neuroscience* 7, 952-
50 966.

- 1 Uchiyama, H.T., Seki, A., Tanaka, D., Koeda, T., and Group, J.C.S. (2013). A study
2 of the standard brain in Japanese children: Morphological comparison with the
3 MNI template. *Brain and Development* 35, 228-235.
- 4 Van Essen, D.C. (2005). A population-average, landmark-and surface-based (PALS)
5 atlas of human cerebral cortex. *Neuroimage* 28, 635-662.
- 6 Van Essen, D.C., Ugurbil, K., Auerbach, E., Barch, D., Behrens, T.E.J., Bucholz, R.,
7 Chang, A., Chen, L., Corbetta, M., Curtiss, S.W., Della Penna, S., Feinberg,
8 D., Glasser, M.F., Harel, N., Heath, A.C., Larson-Prior, L., Marcus, D.,
9 Michalareas, G., Moeller, S., Oostenveld, R., Petersen, S.E., Prior, F.,
10 Schlaggar, B.L., Smith, S.M., Snyder, A.Z., Xu, J., and Yacoub, E. (2012).
11 The Human Connectome Project: A data acquisition perspective. *NeuroImage*
12 62, 2222-2231.
- 13 Van Leemput, K. (2009). Encoding Probabilistic Brain Atlases Using Bayesian
14 Inference. *Medical Imaging, IEEE Transactions on* 28, 822-837.
- 15 Von Economo, C., and Koskinas, G.N. (1925). *Die Cytoarchitektonik der Hirnrinde*
16 *des Erwachsenen Menschen*. Berlin: Julius Springer.
- 17 Wardlaw, J.M., Bastin, M.E., Valdés Hernández, M.C., Muñoz Maniega, S., Royle,
18 N.A., Morris, Z., Clayden, J.D., Sandeman, E.M., Eadie, E., Murray, C., Starr,
19 J.M., and Deary, I.J. (2011). Brain aging, cognition in youth and old age and
20 vascular disease in the Lothian Birth Cohort 1936: rationale, design and
21 methodology of the imaging protocol. *International Journal of Stroke* 6, 547-
22 559.
- 23 Wardlaw, J.M., Smith, E.E., Biessels, G.J., Cordonnier, C., Fazekas, F., Frayne, R.,
24 Lindley, R.I., O'Brien, J.T., Barkhof, F., Benavente, O.R., Black, S.E., Brayne,
25 C., Breteler, M., Chabriat, H., Decarli, C., De Leeuw, F.-E., Doubal, F.,
26 Duering, M., Fox, N.C., Greenberg, S., Hachinski, V., Kilimann, I., Mok, V.,
27 Oostenbrugge, R.V., Pantoni, L., Speck, O., Stephan, B.C.M., Teipel, S.,
28 Viswanathan, A., Werring, D., Chen, C., Smith, C., Van Buchem, M.,
29 Norrving, B., Gorelick, P.B., and Dichgans, M. (2013). Neuroimaging
30 standards for research into small vessel disease and its contribution to ageing
31 and neurodegeneration. *The Lancet Neurology* 12, 822-838.
- 32 Warntjes, J.B.M., Engström, M., Tisell, A., and Lundberg, P. (2013). Brain
33 Characterization Using Normalized Quantitative Magnetic Resonance
34 Imaging. *PLoS ONE* 8, e70864.
- 35 Westbury, C.F., Zatorre, R.J., and Evans, A.C. (1999). Quantifying Variability in the
36 Planum Temporale: A Probability Map. *Cerebral Cortex* 9, 392-405.
- 37 Wilke, M., Holland, S., Altaye, M., and Gaser, C. (2008). Template-O-Matic: a
38 toolbox for creating customized pediatric templates. *Neuroimage* 41, 903-913.
- 39 Wu, D., Ma, T., Ceritoglu, C., Li, Y., Chotiyanonta, J., Hou, Z., Hsu, J., Xu, X.,
40 Brown, T., Miller, M.I., and Mori, S. (2016). Resource atlases for multi-atlas
41 brain segmentations with multiple ontology levels based on T1-weighted MRI.
42 *Neuroimage* 125, 120-130.
- 43 Xing, W., Nan, C., Zhentao, Z., Rong, X., Luo, J., Zhuo, Y., Dinggang, S., and
44 Kuncheng, L. (2013). Probabilistic MRI Brain Anatomical Atlases Based on
45 1,000 Chinese Subjects. *PLoS ONE* 8, e50939.
- 46 Yeh, F.-C., and Tseng, W.-Y.I. (2011). NTU-90: A high angular resolution brain atlas
47 constructed by q-space diffeomorphic reconstruction. *NeuroImage* 58, 91-99.
- 48 Yoon, U., Fonov, V.S., Perusse, D., and Evans, A.C. (2009). The effect of template
49 choice on morphometric analysis of pediatric brain data. *NeuroImage* 45, 769-
50 777.

- 1 Yoon, U., Lee, J.-M., Koo, B.B., Shin, Y.-W., Lee, K.J., Kim, I.Y., Kwon, J.S., and
2 Kim, S.I. (2005). Quantitative analysis of group-specific brain tissue
3 probability map for schizophrenic patients. *NeuroImage* 26, 502-512.
- 4 Zhan, J., Dinov, I.D., Li, J., Zhang, Z., Hobel, S., Shi, Y., Lin, X., Zamanyan, A.,
5 Feng, L., Teng, G., Fang, F., Tang, Y., Zang, F., Toga, A.W., and Liu, S.
6 (2013). Spatial-temporal atlas of human fetal brain development during the
7 early second trimester. *NeuroImage* 82, 115-126.
- 8 Zuo, X.-N., Anderson, J.S., Bellec, P., Birn, R.M., Biswal, B.B., Blautzik, J., Breitner,
9 J.C.S., Buckner, R.L., Calhoun, V.D., Castellanos, F.X., Chen, A., Chen, B.,
10 Chen, J., Chen, X., Colcombe, S.J., Courtney, W., Craddock, R.C., Di
11 Martino, A., Dong, H.-M., Fu, X., Gong, Q., Gorgolewski, K.J., Han, Y., He,
12 Y., He, Y., Ho, E., Holmes, A., Hou, X.-H., Huckins, J., Jiang, T., Jiang, Y.,
13 Kelley, W., Kelly, C., King, M., Laconte, S.M., Lainhart, J.E., Lei, X., Li, H.-
14 J., Li, K., Li, K., Lin, Q., Liu, D., Liu, J., Liu, X., Liu, Y., Lu, G., Lu, J., Luna,
15 B., Luo, J., Lurie, D., Mao, Y., Margulies, D.S., Mayer, A.R., Meindl, T.,
16 Meyerand, M.E., Nan, W., Nielsen, J.A., O'connor, D., Paulsen, D.,
17 Prabhakaran, V., Qi, Z., Qiu, J., Shao, C., Shehzad, Z., Tang, W., Villringer,
18 A., Wang, H., Wang, K., Wei, D., Wei, G.-X., Weng, X.-C., Wu, X., Xu, T.,
19 Yang, N., Yang, Z., Zang, Y.-F., Zhang, L., Zhang, Q., Zhang, Z., Zhang, Z.,
20 Zhao, K., Zhen, Z., Zhou, Y., Zhu, X.-T., and Milham, M.P. (2014). An open
21 science resource for establishing reliability and reproducibility in functional
22 connectomics. *Scientific Data* 1, 140049.
- 23 Zuo, X.-N., He, Y., Betzel, R.F., Colcombe, S., Sporns, O., and Milham, M.P. Human
24 Connectomics across the Life Span. *Trends in Cognitive Sciences*.
- 25 Zuo, X.-N., and Xing, X.-X. (2014). Test-retest reliabilities of resting-state fMRI
26 measurements in human brain functional connectomics: A systems
27 neuroscience perspective. *Neuroscience & Biobehavioral Reviews* 45, 100-
28 118.
- 29

