



THE UNIVERSITY *of* EDINBURGH

## Edinburgh Research Explorer

### A 56-year-old woman with breathlessness

**Citation for published version:**

Moss, A, Dweck, MR & O'Kane, PD 2016, 'A 56-year-old woman with breathlessness', *Heart*.  
<https://doi.org/10.1136/heartjnl-2016-310611>

**Digital Object Identifier (DOI):**

[10.1136/heartjnl-2016-310611](https://doi.org/10.1136/heartjnl-2016-310611)

**Link:**

[Link to publication record in Edinburgh Research Explorer](#)

**Document Version:**

Publisher's PDF, also known as Version of record

**Published In:**

Heart

**Publisher Rights Statement:**

Open Access

This is an Open Access article distributed in accordance with the terms of the Creative Commons Attribution (CC BY 4.0) license, which permits others to distribute, remix, adapt and build upon this work, for commercial use, provided the original work is properly cited. S

**General rights**

Copyright for the publications made accessible via the Edinburgh Research Explorer is retained by the author(s) and / or other copyright owners and it is a condition of accessing these publications that users recognise and abide by the legal requirements associated with these rights.

**Take down policy**

The University of Edinburgh has made every reasonable effort to ensure that Edinburgh Research Explorer content complies with UK legislation. If you believe that the public display of this file breaches copyright please contact [openaccess@ed.ac.uk](mailto:openaccess@ed.ac.uk) providing details, and we will remove access to the work immediately and investigate your claim.



# A 56-year-old woman with breathlessness

## CLINICAL INTRODUCTION

A 56-year-old female with adult-onset asthma was admitted to the cardiology service with intermittent left-sided chest pain and progressive dyspnoea. Twelve months prior to this admission, she had received a course of prednisolone for bilateral anterior uveitis. Physical examination was unremarkable with blood sampling revealing a marked eosinophilia (eosinophil count  $17.3 \times 10^9/L$ ) and a perinuclear antineutrophil cytoplasmic

antibody staining pattern on indirect immunofluorescence microscopy (myeloperoxidase antibodies 83 IU/mL). ECG demonstrated anterolateral T-wave inversion (see online supplementary figure S1). High-sensitivity troponin T was elevated at 100 ng/L. Invasive coronary angiography showed unobstructed coronary arteries. Echocardiography and cardiac magnetic resonance (CMR) were performed (figure 1).

## QUESTION

What is the most appropriate therapy?

- A. Beta-blockade and ACE inhibition
- B. Methylprednisolone
- C. Intravenous antibiotics
- D. Endocardectomy
- E. Implantable cardioverter defibrillator (ICD)



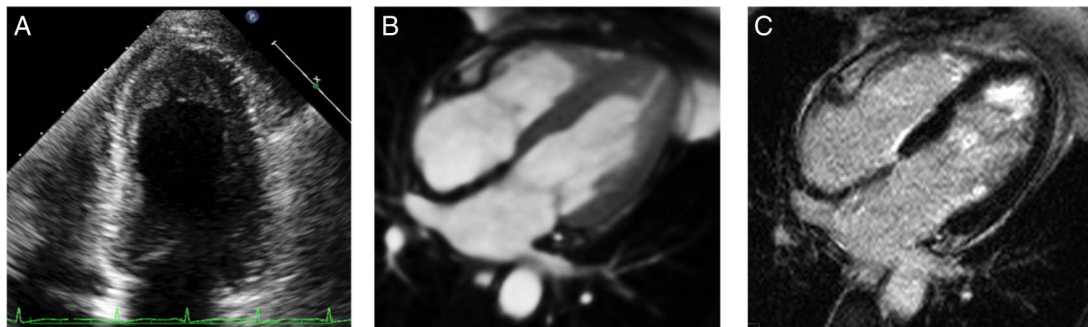

**Figure 1** (A) Two-chamber echocardiogram. (B) Four-chamber steady-state free precession cardiac MRI. (C) Phase-sensitive inversion recovery cardiac MRI following gadolinium contrast.

## Image challenge

## ANSWER: B

The correct answer is methylprednisolone. Echocardiography demonstrated an apical mass with obliteration of the left ventricular apex and extensive apical late gadolinium enhancement confirmed on CMR. Left ventricular function was preserved with no evidence of thrombus formation (see online supplementary movies 1 and 2). In combination with the clinical presentation, these findings were suggestive of acute eosinophilic myocarditis with an apical eosinophilic infiltrate.<sup>1</sup> Myeloperoxidase immunofluorescence pointed towards a unifying diagnosis of eosinophilic granulomatosis with polyangiitis (Churg-Strauss syndrome). This acute presentation differs from the 'classical' subacute appearance on CMR where there is usually ventricular thinning with superimposed endocardial thrombus. The first-line treatment is immunosuppression with methylprednisolone.<sup>2</sup>

Hypereosinophilic syndrome with cardiac involvement has been characterised in three stages: an acute necrotic stage with eosinophilic infiltration, a subacute phase with thrombus formation overlying the disrupted endocardium and chronic fibrotic progression to a restrictive cardiomyopathy. In the acute stage, medical therapy for chronic systolic heart failure is not indicated in the context of preserved left ventricular function. Antibiotics are not indicated in the absence of bacterial infection. Endocardectomy with preservation of the atrioventricular valve apparatus is advocated for advanced endomyocardial fibrosis to reduce ventricular filling pressures; however, it is not warranted during the acute phase.<sup>3</sup> Primary ICD therapy is not indicated in the absence of recurrent ventricular tachyarrhythmias.<sup>4</sup>

The patient was treated with methylprednisolone and cyclophosphamide. After 12 months of treatment, she had fully recovered with resolution of her peripheral eosinophilia and cardiac findings. Eosinophilic myocarditis has a high mortality rate, but early identification and treatment can lead to a regression of fulminant myocardial necrosis.

Alastair J Moss,<sup>1</sup> Marc R Dweck,<sup>1</sup> Peter D O'Kane<sup>2</sup>

<sup>1</sup>Centre for Cardiovascular Science, University of Edinburgh, Royal Infirmary of

Edinburgh, Edinburgh, UK

<sup>2</sup>Dorset Heart Centre, Royal Bournemouth Hospital, Bournemouth, UK

**Correspondence to** Dr Alastair J Moss, Centre for Cardiovascular Science, University of Edinburgh, Chancellors Building, Royal Infirmary of Edinburgh, 47 Little France Crescent, Edinburgh EH16 4TJ, UK; [alastairmoss@gmail.com](mailto:alastairmoss@gmail.com)

**Contributors** AJM and MRD wrote the manuscript and prepared the images. PDO was involved in the clinical care of the patient.

**Competing interests** None.

**Provenance and peer review** Not commissioned; externally peer reviewed.



## OPEN ACCESS

► Additional material is published online only. To view please visit the journal online (<http://dx.doi.org/10.1136/heartjnl-2016-310611>).

**Open Access** This is an Open Access article distributed in accordance with the terms of the Creative Commons Attribution (CC BY 4.0) license, which permits others to distribute, remix, adapt and build upon this work, for commercial use, provided the original work is properly cited. See: <http://creativecommons.org/licenses/by/4.0/>

**To cite** Moss AJ, Dweck MR, O'Kane PD. *Heart* Published Online First: [please include Day Month Year] doi:10.1136/heartjnl-2016-310611

Received 13 September 2016

Revised 19 October 2016

Accepted 3 November 2016

*Heart* 2016;0:1–2. doi:10.1136/heartjnl-2016-310611

## REFERENCES

- 1 Perazzolo Marra M, Thiene G, Rizzo S, *et al.* Cardiac magnetic resonance features of biopsy-proven endomyocardial diseases. *JACC Cardiovasc Imaging* 2014;7:309–12.
- 2 Mankad R, Bonnicksen C, Mankad S. Hypereosinophilic syndrome: cardiac diagnosis and management. *Heart* 2016;102:100–6.
- 3 Joshi R, Abraham S, Kumar AS. New approach for complete endocardectomy in left ventricular endomyocardial fibrosis. *J Thorac Cardiovasc Surg* 2003;125:40–2.
- 4 Coelho-Filho OR, Mongeon FP, Mitchell RN, *et al.* Images in cardiovascular medicine. Löffler endocarditis presenting with recurrent polymorphic ventricular tachycardia diagnosed by cardiac magnetic resonance imaging. *Circulation* 2010;122:96–9.

**Heart**

## A 56-year-old woman with breathlessness

Alastair J Moss, Marc R Dweck and Peter D O'Kane

*Heart* published online November 29, 2016

---

Updated information and services can be found at:

<http://heart.bmj.com/content/early/2016/11/29/heartjnl-2016-310611>

---

*These include:*

### References

This article cites 4 articles, 3 of which you can access for free at:

<http://heart.bmj.com/content/early/2016/11/29/heartjnl-2016-310611>  
#BIBL

### Open Access

This is an Open Access article distributed in accordance with the terms of the Creative Commons Attribution (CC BY 4.0) license, which permits others to distribute, remix, adapt and build upon this work, for commercial use, provided the original work is properly cited. See:

<http://creativecommons.org/licenses/by/4.0/>

### Email alerting service

Receive free email alerts when new articles cite this article. Sign up in the box at the top right corner of the online article.

---

### Topic Collections

Articles on similar topics can be found in the following collections

[Image challenges](#) (88)  
[Open access](#) (216)  
[Clinical diagnostic tests](#) (4779)  
[Echocardiography](#) (2127)

---

### Notes

---

To request permissions go to:

<http://group.bmj.com/group/rights-licensing/permissions>

To order reprints go to:

<http://journals.bmj.com/cgi/reprintform>

To subscribe to BMJ go to:

<http://group.bmj.com/subscribe/>