



THE UNIVERSITY *of* EDINBURGH

## Edinburgh Research Explorer

# **Pathological and Phylogenetic characterisation of Amphibiothecum sp. infection in an isolated amphibian (Lissotriton helveticus) population on the island of Rum (Scotland)**

### **Citation for published version:**

Fiegna, C, Clarke, CL, Shaw, D, Baily, J, Clare, FC, Gray, A, Garner, TWJ & Meredith, A 2017, 'Pathological and Phylogenetic characterisation of Amphibiothecum sp. infection in an isolated amphibian (Lissotriton helveticus) population on the island of Rum (Scotland)', *Parasitology*, vol. 144, no. 4, pp. 484-496. <https://doi.org/10.1017/S0031182016001943>

### **Digital Object Identifier (DOI):**

[10.1017/S0031182016001943](https://doi.org/10.1017/S0031182016001943)

### **Link:**

[Link to publication record in Edinburgh Research Explorer](#)

### **Document Version:**

Peer reviewed version

### **Published In:**

Parasitology

### **General rights**

Copyright for the publications made accessible via the Edinburgh Research Explorer is retained by the author(s) and / or other copyright owners and it is a condition of accessing these publications that users recognise and abide by the legal requirements associated with these rights.

### **Take down policy**

The University of Edinburgh has made every reasonable effort to ensure that Edinburgh Research Explorer content complies with UK legislation. If you believe that the public display of this file breaches copyright please contact [openaccess@ed.ac.uk](mailto:openaccess@ed.ac.uk) providing details, and we will remove access to the work immediately and investigate your claim.



**Pathological and Phylogenetic characterisation of *Amphibiothecum* sp. infection in an isolated amphibian (*Lissotriton helveticus*) population on the island of Rum (Scotland)**

Caterina Fiegna<sup>1</sup>, Charlotte L. Clarke<sup>\*1,2</sup>, Darren J. Shaw<sup>1</sup>, Johanna L. Baily<sup>1</sup>, Frances C. Clare<sup>2</sup>, Alexandra Gray<sup>2</sup>, Trenton W. J. Garner<sup>2</sup>, and Anna L. Meredith<sup>1</sup>

**Addresses**

<sup>1</sup>Royal (Dick) School of Veterinary Studies & The Roslin Institute, University of Edinburgh, Roslin, EH25 9RG, UK

<sup>2</sup>Institute of Zoology, Zoological Society of London, Regent's Park, NW1 4RY London, United Kingdom

**Corresponding Author**

Charlotte L Clarke; E-mail: [charlotte.wood@ioz.ac.uk](mailto:charlotte.wood@ioz.ac.uk)

\*Co-first Authors



16 **SUMMARY**

17 Outbreaks of cutaneous infectious disease in amphibians are increasingly being attributed to an  
18 overlooked group of fungal-like pathogens, the Dermocystids. During the last 10 years on the Isle  
19 of Rum, Scotland, palmate newts (*Lissotriton helveticus*) have been reportedly afflicted by unusual  
20 skin lesions. Here we present pathological and molecular findings confirming that the pathogen  
21 associated with these lesions is a novel organism of the order Dermocystida, and represents the first  
22 formally reported, and potentially lethal, case of amphibian Dermocystid infection in the UK.  
23 Whilst the gross pathology and the parasite cyst morphology were synonymous to those described  
24 in a study from infected *L. helveticus* in France, we observed a more extreme clinical outcome on  
25 Rum involving severe subcutaneous oedema. Phylogenetic topologies supported synonymy  
26 between Dermocystid sequences from Rum and France and as well their distinction from  
27 *Amphibiocystidium spp.* Phylogenetic analysis also suggested that the amphibian-infecting  
28 Dermocystids are not monophyletic. We conclude that the *L. helveticus*-infecting pathogen  
29 represents a single, novel species; *Amphibiothecum meredithae*.

30  
31 **KEYWORDS**

32 Amphibiocystidium, Dermocystidium, Amphibiothecum, Palmate newts, Infection, Pathology,  
33 Phylogenetics

34  
35  
36  
37  
38  
39  
40  
41

42     **KEY FINDINGS**

- 43         • Here we characterise a novel amphibian pathogen infecting an isolated population of
- 44             palmate newts in Scotland.
- 45         • Using gross examination, histopathology, and molecular phylogenetics, we conclude that the
- 46             pathogenic agent belongs to a group of fungal-like organisms within the Dermocystida,
- 47         • Disease described on Rum represents a severe form of Dermocystid infection not previously
- 48             reported.
- 49         • We conclude that this novel organism, synonymous to the parasite described in palmate
- 50             newts in France, is a new species of amphibian infecting Dermocystid, part of the genus
- 51             Amphibiothecum.

52  
53  
54  
55  
56  
57  
58  
59  
60  
61  
62  
63  
64  
65  
66  
67

## 68 INTRODUCTION

69 Amphibian populations have seen a dramatic global decline (Blaustein and Wake, 1990; 1995;  
70 Houlahan *et al.*, 2000; Roelants *et al.*, 2007; Blaustein *et al.*, 2012), and amphibian infectious  
71 diseases are key factors implicated in amphibian population declines (Berger *et al.*, 1998; 1999;  
72 Lips, 1999; Daszak *et al.*, 2000). Most studies of amphibian infections focus on two pathogen  
73 groups—chytridiomycete fungi (Densmore and Green, 2007; Lips *et al.*, 2006; Smith *et al.*, 2009)  
74 and ranaviruses (Daszak *et al.*, 2000; Duffus and Cunningham, 2010). However, a rising number of  
75 reports of amphibian infectious skin diseases have been attributed to a relatively poorly studied  
76 group of organisms belonging to the order Dermocystidia (Class Mesomycetozoea: Pascolini, *et al.*,  
77 2003; González-Hernández *et al.*, 2010; Rowley *et al.*, 2013; Raffel *et al.*, 2008). The order  
78 Dermocystidia consists of pathogens known to infect mammals and birds (*Rhinosporidium* sp.)  
79 (Herr *et al.*, 1999; Vilela and Mendoza *et al.*, 2012), fish (*Dermocystidium* spp. and Rosette agent)  
80 (Ragan *et al.*, 1996; Mendoza *et al.*, 2002) and amphibians (*Amphibiocystidium* and  
81 *Amphibiothecum* spp.) (Pascolini *et al.*, 2003; Feldman *et al.*, 2005). Due to their similar  
82 morphology and explicit affinity to amphibian hosts, the amphibian-infecting Dermocystids were  
83 considered a single genus (Pascolini *et al.*, 2003). However, the use of more advanced molecular  
84 phylogenetics recently saw the reclassification of these pathogens into two distinct genera,  
85 *Amphibiocystidium* and *Amphibiothecum* (Feldman *et al.*, 2005), which include some of the first  
86 pathogens described in amphibians (Pérez, 1907; 1913), and are now known to be associated with  
87 both caudate and anuran species (Pascolini *et al.*, 2003; Raffel *et al.*, 2008; Feldman *et al.*, 2005;  
88 Densmore and Green, 2007).

89 In amphibians, Dermocystid infections manifest as spore-filled cysts (Pascolini *et al.*, 2003; Pereira  
90 *et al.*, 2005; Raffel *et al.*, 2008; González-Hernández *et al.*, 2010) that macroscopically present as  
91 small discrete cysts (~1mm) to larger multi-focal nodules. The limited data available suggests that  
92 Dermocystid infection rarely causes mortality in amphibian hosts or population-level responses  
93 (González-Hernández *et al.*, 2010; Densmore and Green, 2007). However, an association between

94 the presence of *Amphibiocystidium spp.* and declines in populations of *Notophthalmus viridescens*  
95 (Raffel *et al.*, 2008) and *Pelophylax esculentus* (*Rana esculenta*; Pascolini *et al.*, 2003) has been  
96 suggested.

97 In 2006, an unusual skin disease was reported in an isolated population of palmate newts (*L.*  
98 *helveticus*) on the Isle of Rum, Scotland (Gray *et al.*, 2008), although anecdotal reports precede this  
99 (Isle of Rum Rangers, *pers. comm.*, 2006). There are two described *Amphibiocystidium sp.* in  
100 Europe; *A. ranae* known to infect green frogs (*P. lessonae* and *P. esculentus*) and a Dermocystid  
101 infection affecting *L. helveticus* in France (Gonzalez-Hernandez *et al.*, 2010). Skin lesions affecting  
102 newts on Rum bear strong resemblance to the latter. In both cases, newts of the same species  
103 exhibited raised cystic to nodular cutaneous lesions. However, on Rum gross manifestations of  
104 disease can appear more severe than those reported in France, and therefore, despite the similarity,  
105 the pathogenesis and impact of this disease on the palmate newt population of Rum remains poorly  
106 understood. Anecdotal reports from Rum suggest that, whilst some newts succumb to severe  
107 infection, some populations are consistently free from infection (Anderson *et al.*, 2010). Anti-  
108 microbial peptides (AMPs) produced by granular glands present in the skin of amphibians (Rollins-  
109 Smith *et al.*, 2002; Zaslof, 2002) – part of the innate immune response – play an important role in  
110 the first defence against microorganisms, and are increasingly being linked to the resistance of some  
111 species to skin infecting diseases, such as Chytridiomycosis (Woodhams *et al.*, 2007; Rollins-  
112 Smith, 2009). It is conceivable that gland function could extend to other fungal-like organisms and  
113 gland structure should reflect any such interaction (Zaslof, 2002).

114 The classification of amphibian Dermocystids has largely been based on pathogen morphology  
115 (Perez, 1907; Granata, 1919; Poisson, 1937; Jay and Pohley, 1981, Pascolini *et al.*, 2003). The  
116 unusual fungal-like nature of these organisms, and differences in the terminology used in earlier  
117 pathology descriptions, has led to uncertainty in their taxonomic placement. For example,  
118 pathogens now considered to be from the same genus have previously been classified as both  
119 protozoans (*Dermosporidium spp.*) and fungi (*Dermocycoides spp.*) (Perez, 1907; Granata, 1919;

120 Poisson, 1937; Jay and Pohley, 1981). DNA sequencing and molecular phylogenetics have been  
 121 important in resolving the taxonomic relationships of these similar, Dermocystid-like pathogens  
 122 described from amphibian hosts (Pereira *et al.*, 2005; Feldman *et al.*, 2005). Pereira *et al.*, (2005)  
 123 first used these techniques to analyse a small region of 18SrRNA from infected *P. esculenta* and *P.*  
 124 *lessonae*. Recovered topologies confirmed the pathogen to be a member of the Mesomycetozoeans,  
 125 and further supported the creation of a single genus, *Amphibiocystidium* (Pascolini *et al.*, 2003), to  
 126 incorporate amphibian-infecting pathogens previously classified as *Dermocystidium*, *Dermocoides*  
 127 and *Dermosporidium* (Pereira *et al.*, 2005). Feldman *et al.*, (2005) later reclassified this group into 2  
 128 genera, *Amphibiothecum* and *Amphibiocystidium*, based on the placement of *A. penneri* as a  
 129 member of the Mesomycetozoeans but distinct from other *Amphibiocystidium* spp. However, he  
 130 emphasised the limitations of the small gene region used for analysis and the small number of  
 131 known and sequenced Mesomycetozoeans, stating that increased sequence data for the  
 132 Dermocystids might improve the resolution and low bootstrap support (Feldman *et al.*, 2005).  
 133 Here the combined results of gross, histological and molecular investigations are presented,  
 134 characterising a novel dermocystid-like infection causing cutaneous disease in palmate newts on the  
 135 Isle of Rum, and providing phylogenetic support for the consideration of a new species within the  
 136 genus *Amphibiothecum*; *Amphibiothecum meredithae*. We conclude that disease on Rum represents  
 137 a severe case of Dermocystid-infection, and we examine the preliminary investigation into the  
 138 presence or absence of *Amphibiothecum* sp. and possible morphological differences in granular  
 139 glands (linked to AMP production and host innate immunity) that may play a role in the  
 140 susceptibility of skin infection.

141

## 142 MATERIALS AND METHODS

143 This study was carried out in May and June 2014 on the Isle of Rum (N57°00'55.1",  
 144 W006°16'53.3") Scotland, the largest of the Small Isles in the Inner Hebrides. The island is of

145 volcanic origin and contains numerous natural, dystrophic lakes and ponds that are the natural  
146 habitat of the palmate newt (*L. helveticus*), the sole amphibian species present on the island.  
147 One hundred and sixteen live adult newts were dip netted from three static water bodies. The  
148 selection of sample sites was based on a previous study (Anderson *et al.*, 2010) and included one  
149 pond (control site) where infection had not previously been recorded and no macroscopic cutaneous  
150 lesions were observed during our sampling ( $n = 12$  newts). The remaining 104 newts were captured  
151 from the other two water bodies ( $n = 51$  and  $n = 53$ ). In addition, 23 dead newts were observed  
152 around the banks of one infected site. Forty newts (28 from infected ponds and 12 from a control  
153 site) were retained and transported live to the field station where they were euthanized. To do this,  
154 newts were fully immersed in an aqueous solution of tricaine methane sulphonate (MS-222,  
155 solution of 0.2% buffered with sodium bicarbonate) in accordance with the schedule 1 method  
156 under the Animals (Scientific Procedures) Act 1986 and the American Veterinary Medical  
157 Association guidelines and recommendations for ethical euthanasia of amphibians (AVMA, 2007).  
158 Dermocystid lesions have previously been described on the skin of amphibian hosts, and on rare  
159 occasions on the liver (Pascolini *et al.*, 2003; Raffel *et al.*, 2008; Feldman *et al.*, 2005; González-  
160 Hernández *et al.*, 2010). A detailed external examination was performed where macroscopic dermal  
161 lesions were recorded, detailing the size, colour and texture (Table 1), as well as noting their  
162 abundance and distribution across the newt body. In order to retain the anatomical location of  
163 visceral organs, a partial necropsy examination was performed and the coelomic cavity was  
164 accessed via a ventral midline incision. The liver was fully exposed and, if present, cystic lesions  
165 were recorded. Newts were then individually fixed by full body immersion in neutral buffered 10%  
166 formalin. A further six newts with suspected Dermocystid-like lesions were humanely euthanised  
167 by anaesthetic overdose as previously described and were immediately stored in 100% ethanol for  
168 molecular analysis.

169 A subsample of 30 formalin-fixed newts, were processed for histological examination: 20 from  
170 infected ponds (18 with lesions and 2 without) and 10 from the control site. Six axial sections of the

171 whole body were taken at predefined intervals; carcasses were sliced across the head (rostral to the  
172 eyes and at the base of the skull), and across the trunk (at the level of the pectoral and pelvic girdles  
173 and with two extra sections in between). The proximal third section of the tail, including the cloaca,  
174 and fore- and hind-limbs were longitudinally oriented. Tissues were sectioned at 5 µm thick and  
175 stained with hematoxylin and eosin (H&E) and examined by a light microscope for the presence of  
176 parasitic cysts.

177 For transmission electron microscopy (TEM) analysis, one formalin-fixed skin tissue sample  
178 containing multiple subcutaneous cystic lesions was deparaffinised, post-fixed in 1% osmium  
179 tetroxide and processed routinely by dehydration through graded acetones prior to embedding in  
180 araldite resin. Ultrathin sections (60 nm thick) were counterstained with uranyl acetate and lead  
181 citrate and viewed with a Philips CM120 TEM. Images were taken on a GatanOrius CCD camera.  
182 To investigate the distribution and condition of cutaneous granular glands, across diseased ( $n=16$ )  
183 and control newts ( $n=8$ ), a standardised position was located in the tail dorsum (a segment just  
184 caudal to the cloaca), that provided clear visibility of epidermal and dermal tissue in all newts and  
185 adequate coverage of granular glands. These histological sections were photographed with a digital  
186 camera (Olympus DP72) at 4 x magnification (approximately 2 mm long segment). The number  
187 and diameter of all cutaneous granular glands in this section were assessed using Cell<sup>^</sup>D software  
188 (Olympus Soft Imaging Solutions). Granular glands were considered mature when more than  $\frac{3}{4}$  of  
189 the gland alveolus was filled with bright eosinophilic granular material.

190

## 191 **Data analysis**

192 A logistic regression analysis was performed in R version 3.2.1 (R Core Team, 2015) to test the  
193 hypothesis that cutaneous granular glands of the dorsal tail were different in those animals with  
194 disease. The analysis was based on the infection status of the ponds (control,  $n=8$ ; infected,  $n=16$ )  
195 using a forward stepwise approach where the independent variables were: the number of cutaneous

196 granular glands, their diameters and the relative percentages of full glands, were entered into the  
197 model with  $p \leq 0.1$  and excluded with  $p \geq 0.2$  (Hosmer and Lemeshow, 2000).

198

## 199 **Molecular Phylogenetics**

200 A sample of oedematous tissue (1mm<sup>2</sup>), a single dermal cyst or a single liver cyst was excised from  
201 each of the 6 ethanol-preserved newts respectively. Excised tissue and cysts were washed in  
202 deionized water and dried. DNA was extracted using DNeasy® Blood & Tissue Kit (Qiagen, UK)  
203 according to the manufacturer's instructions.

204 Primers specific to the mesomycetozoean clade were designed, targeting a 1400bp region of 18s  
205 rRNA, from an alignment of 5 Dermocystidia and Ichthyophonida 18s rRNA sequences sourced  
206 from GenBank (Dermocystidium sp. CM-2002, AF533950; *Rhinosporidium seeberi*, AF118851;  
207 *Ichthyophonus irregularis*, AF232303; *Ichthyophonus hoferi*, U25637, *Pseudoperkinsus tapestis*,  
208 AF192386). Sequences were aligned using ClustalW (Larkin *et al.*, 2007). Conserved regions were  
209 identified across the sequences to act as primers, ensuring enough variability in the target amplicon  
210 to provide phylogenetic information. Both primers were compared to the online Basic Local  
211 Alignment Search Tool (BLAST) (NCBI, online), confirming 100% homology with the  
212 Mesomycetozoan species listed above and weaker homology with *L. helveticus* (84%, e-value  
213 0.026). Polymerase chain reactions (PCRs) were performed in 25µl volume containing 1µg DNA,  
214 0.3µM of each forward (5'-GTAGTCATATGCTTGTCTC-3') and reverse (5'-  
215 TATTGCCTCAAACCTCCAT-3') primer, 200 µM dNTPs (Bioline, London, UK), and 2.5 units of  
216 HotStarTaq Plus (Qiagen, Crawley, UK). Two µL of each PCR product were electrophoresed on  
217 0.6% agarose gel, stained with GelRed™ Nucleic Acid Gel Stain (Biotium) alongside 2.5µL of a  
218 1kb DNA Hyperladder™ (BioLine) to assess amplicon size. Amplification products of the correct  
219 size were cleaned using Polyethylene glycol (PEG) precipitation, and commercially sequenced by  
220 GATC Biotech. Sequences were manually edited in BioEdit (Hall, 1999) by trimming the outermost  
221 5' and 3' ends near the sequencing primer site, where read quality was poor or ambiguous.



222 Edited sequences were aligned with all twenty-six 18S rRNA mesomycetozoean sequences  
 223 submitted in GenBank. Non-Mesomycetozoean out-group sequences were chosen based on high  
 224 query cover (98% ident.) but weaker similarity to the Rum isolate than the mesomycetozoan  
 225 sequences (<93%); JN054684.1, DQ9958071.1, KC488361.1. Sequences were aligned using  
 226 multiple sequence alignment in ClustalX2.1 (Thompson *et al.*, 1997).

227 Maximum likelihood analysis and Bayesian analysis have different strengths and may return  
 228 different topologies due to random errors in tree reconstruction (Svennblom *et al.*, 2006; Yang and  
 229 Rannala, 2012). For that reason, phylogenetic relationships were generated using both Maximum  
 230 Likelihood and Bayesian analysis to compare the topologies recovered and therefore offer more  
 231 support to the relationships and clades recovered by both analyses. MrModelTest (Posada and  
 232 Crandall, 1998) was performed in PAUP\* 4.0 (Swofford, 2002), testing 56 different models of  
 233 DNA evolution against a starting Neighbour-joining tree. The best-fit nucleotide model as  
 234 determined by the Bayesian information criterion (BIC) (Schwarz, 1978; Ripplinger and Sullivan,  
 235 2007) was Hasegawa-Kishino-Yano (Hasegawa *et al.*, 1985) with gamma distributed rate variation  
 236 and invariable sites (HKY+G+I). Maximum likelihood analysis was performed in Paup\*4.0  
 237 (Swofford, 2001) setting parameter values as detailed above, and specifying the outgroup. Analysis  
 238 was run with 1000 bootstrap iterations of a heuristic search and tree-bisection-reconnection (TBR)  
 239 branch swapping (Posada and Crandall, 1998). So as not to restrict model selection to named (*i.e.*  
 240 Jukes and Cantor) or pre-specified models, model averaging was implemented for Bayesian  
 241 analysis, sampling among the 203 general time reversible (GTR) models (Huelsenbeck *et al.*, 2004).  
 242 This was achieved by running analysis using the reversible-jump Markov chain Monte Carlo (rj-  
 243 mcmc) in MrBayes 3.1.2 (Ronquist and Huelsenbeck, 2003), specifying gamma distributed rate  
 244 variation, running 2 independent metropolis-coupled MCMC with 4 chains each, terminating after  
 245 10,000 replications when the standard deviation between the split frequencies reached <0.01  
 246 (indicating that the trees being sampled have converged), sampling every 100. Final consensus trees

247 were edited in FigTree v1.4.2 (Rambaut, 2014) adding bootstrap values or bipartition posterior  
248 probabilities.

249

250 **RESULTS**

251 **Gross Pathology**

252 A total of 66 newts with macroscopic cutaneous lesions, suggestive of Dermocystid-like infection  
253 as described by González-Hernández et al., (2010), were recovered from two ponds; prevalence of  
254 47% (95%CI [34, 60]) and 76% (95%CI [64, 87]) respectively. Of the 23 dead newts found, six  
255 were sufficiently well preserved to see that they had extensive dermal lesions, similar to those seen  
256 in live newts described hereafter.

257 Ninety-three per cent (26/28) of newts (15 male and 13 female) subject to detailed external  
258 examination had macroscopic lesions of all types (*e.g.* A, B, C and D; Table 1). The shape of skin  
259 lesions varied depending on the number and size of parasitic cysts and the associated subcutaneous  
260 oedema, whereas the shape of parasitic cysts were consistently spherical and pale grey/white.

261 Additionally, subcutaneous haemorrhage and circular skin ulcers (up to 6 mm in diameter) were  
262 observed affecting fourteen (54%) newts; these were clustered over the tail, limb insertions and  
263 subgular regions. Parasite cysts and skin lesions were most frequently observed on the dorsal  
264 surface of the body ( $n = 23$ ). More specifically, cysts were located on the heads ( $n = 16$ ), tails ( $n =$   
265  $20$ ), limbs ( $n = 20$ ) and subgular regions ( $n = 18$ ) along with solitary or multiple type A lesions on  
266 the liver ( $n = 11$ ). Four newts (2 female and 2 male) (15%) had additional, severe and diffuse  
267 subcutaneous oedema associated with cutaneous depigmentation and presence of numerous type D  
268 lesions. These animals were moribund or showed limited body movements prior to euthanasia.

269

270 **Histology and TEM**

271 Histopathological examination confirmed the presence of parasite cysts, or related pathological  
272 changes in newts ( $n=20$ ) from infected ponds including the two individuals that had no  
273 macroscopic skin lesions.

274 Single or multiple, intact or ruptured spheroid parasite cysts were consistently present expanding  
275 the *strata spongiosum* and *compactum* of the dermis (Fig. 1). Cysts were also present in the  
276 subjacent skeletal muscular layers (epi- and perimysium;  $n=10$  newts), oral mucosa ( $n=5$  newts),  
277 gastrointestinal lumen ( $n=1$  newt), liver ( $n=7$  newts) and cloaca stroma ( $n=3$  newts). See  
278 Supplementary figure 1A-D.

279 Based on cyst morphology and the associated host's inflammatory response (Fig. 2A-D) we could  
280 identify 3 different developmental stages: 1) developing (intact), 2) mature (intact and ruptured) and  
281 3) degenerating and degenerated parasite cysts. All stages were observed concurrently affecting the  
282 same individual. Developing cysts were associated with no, or a mild, host cellular response (Fig.  
283 2A) whereas ruptured and mature cysts were associated with tissue oedema and moderate to severe  
284 focal chronic-active inflammatory cell infiltrate. In addition, multinucleated giant cells (foreign  
285 body-type cells) and focal tissue necrosis (Fig. 2B) were occasionally present. In cases of severe  
286 subcutaneous swelling, numerous and generally ruptured parasitic cysts were present (up to 55),  
287 surrounded by a moderate chronic-active inflammatory cell infiltrate and tissue oedema.

288 Degenerating cysts (Fig. 2C) were comparatively smaller and were characterised by a corrugated  
289 and convoluted cyst wall, partially or fully detached from the host connective tissue. A focal  
290 chronic-active inflammatory host response surrounded degenerating cysts and their lumen  
291 contained an amphophilic to brightly eosinophilic granular matrix admixed with irregular islands of  
292 pale basophilic material reminiscent of endospore formations. The advanced stage of cyst  
293 degeneration (degenerated cyst) (Fig. 2D) was characterised by a focal granulomatous lesion  
294 formed by packed mononuclear cells admixed with multinucleated giant cells, centred on a remnant  
295 of collapsed cyst wall. The majority of the parasitic cysts observed in the liver (84%) were either

296 ruptured or degenerated, and were surrounded by a dense chronic inflammatory cell infiltrate  
297 admixed with several multinucleated giant cells (foreign body-type cells)(Fig. 2E-F).  
298  
299 Intradermal developing cysts appeared as spherical sporangia ranging in size from 250  $\mu$ m to 1.7  
300 mm in diameter separated from the host connective tissue by 2-6  $\mu$ m thick eosinophilic cyst walls  
301 (Fig. 3A). These contained a myriad of basophilic developing immature endospores (IE). IE were  
302 polygonal to crescent shaped, measured approx. 6  $\mu$ m in diameter and had amphophilic to  
303 basophilic, occasional vacuolated, protoplasm depending on the stage of development. IE were  
304 packed within round to oval and refractile (“mucoid-like”) chambers ranging in size from 10 to 40  
305  $\mu$ m in diameter (average approx. 24  $\mu$ m), formed by clusters of dividing and budding elements  
306 further separated by internal faintly distinguishable septa (Fig.3 B). Depending on the stage of cyst  
307 maturation, IE were present along with a variable number of mature endospores (ME); clusters of  
308 IE or ME were observed either at the centre or at the inner periphery of the cyst wall within the  
309 same cyst (Fig. 3C). ME were located within less well-demarcated and comparatively smaller  
310 internal chambers, were round to ovoid measuring on average approx. 15  $\mu$ m in diameter and were  
311 stained deeply basophilic. In the later stage of cyst maturation, ME (hereafter granular mature  
312 spore) were characterised by eosinophilic protoplasm swamped by numerous sub-spherical (approx.  
313 1  $\mu$ m in diameter) basophilic granular bodies. Granular mature spores were found within the lumen  
314 of mature cysts or were noted as free forms or engulfed by macrophages in the contiguous host  
315 tissues (Fig 3 C and D). When observed at higher magnification, granular mature spore resembled  
316 clusters of merozoite elements budding from the surface of mature shizonts (Fig 3 D). No flagellae  
317 or other motility organelles were observed.

318 Ultrastructural (TEM) examination of an intradermal cyst revealed endospores as an individual unit  
319 enclosed in a thick electron dense fibrous and granular matrix delimiting outer endospore capsule  
320 (Fig. 4). The endospore protoplasm was further enclosed by an additional, non-uniformly  
321 distributed granular coat formed by convoluted membranes. The protoplasm of larger endospores

322 was further subdivided through a process of invagination of these internal delimiting membranes,  
323 where the outer matrix eventually enclosed them into distinct subunits. Dividing endospores  
324 contained between 2 to 4 daughter cells (Fig. 4A, insert).

325

### 326 **Tail granular Glands**

327 The number of cutaneous granular glands of the dorsal tail skin in the control group ( $n=8$ ) ranged  
328 from 7 to 14 (mean  $10.4 \pm 2.5$ ). On average, 79% of tail glands were mature. Gland diameters  
329 ranged from  $53.3 \mu\text{m}$  to  $401.0 \mu\text{m}$  (average  $204 \pm 80 \mu\text{m}$ ). The number of glands in infected newts  
330 ( $n=16$ ) ranged from 8 to 28 (mean  $13.4 \pm 4.3$ ) with their diameter ranging from  $27.1$  to  $489.8 \mu\text{m}$   
331 (mean  $147 \pm 90$ ). On average 50% of glands in the tail skin of infected animals were classified as  
332 mature. Step-wise regression analysis indicated that infected newts had marginally smaller glands  
333 than non-infected newts ( $(\beta = -0.025, 95\% \text{ CI } [-0.047, -0.023], p < 0.031)$ ).

334

### 335 **Molecular analysis**

336 Successful amplification of a 1400bp DNA fragment was achieved from all DNA extractions.  
337 Retrieved sequences from samples representative of liver and dermal cysts and subcutaneous  
338 oedema were identical, confirming that each of these distinct pathologies are associated with the  
339 presence of the same pathogen. These sequences shared high nucleotide similarity ( $>94\%$   
340 similarity,  $>81\%$  query cover) to members of the Mesomycetozoeans. Upon alignment with all  
341 Mesomycetozoean 18srRNA sequences archived in Genbank, nearly complete consensus was  
342 observed (1bp difference) between Rum and two Dermocystid sequences isolated from infected *L.*  
343 *helveticus* in France (Dermocystid-Larzac; accession numbers GU232542.1 and GU232543.1).  
344 Overall the topologies obtained by Bayesian and Maximum Likelihood techniques were congruent,  
345 although some differences in the internal relationships between *Dermocystidium sp.* and  
346 *Amphibiocystidium sp.* were recovered. Both Bayesian and Maximum Likelihood analysis  
347 confirmed the Rum parasite to be a member of the Dermocystids, forming a well-supported clade

348 with sequences from infected *L. helveticus* sampled in Larzac (Fig 5: BS = 99.4%; PP = 0.7.)  
349 Whilst the *Rhinosporidium sp.* formed a monophyletic clade, the amphibian-infecting  
350 Mesomycetozoeans were polyphyletic. Under both analyses a clade was recovered suggesting a  
351 sister relationship between *A. penneri* and sequences from Rum and Larzac. Despite relatively weak  
352 confidence in this relationship (PP = 0.7; BS = 58.2%), support for a split between this clade and  
353 the rest of the Mesomycetozoeans was extremely high (BS = 100%; PP = 1.0.).

## 354 **DISCUSSION**

355 This study reports combined gross, histopathological, ultrastructural (TEM) and molecular findings  
356 that characterise *Amphibiothecum sp.* infection in a geographically isolated population of palmate  
357 newts on the Isle of Rum (Scotland). Whilst we can say little about the prevalence of infection  
358 across the island from our sample of three water bodies, 63.5% of sampled live newts from infected  
359 ponds showed signs of disease, indicating that infection is likely to be common in palmate newts on  
360 the island.

361 As observed microscopically and ultrastructurally, intradermal parasitic cysts shared many common  
362 features with other Dermocystic organisms (Broz and Privora, 1952; Jay and Pohley, 1981;  
363 Gonzalez-Hernández *et al.*, 2010), in particular with that described in palmate newts in France  
364 (Gonzalez-Hernández *et al.*, 2010). Similar to their observation, we also noted the presence of  
365 numerous endospores organised in internal, septated chambers enclosed by a cyst wall. Within the  
366 same cyst, clusters of endospores were observed at different developmental stages where the  
367 smallest compartmented chambers enclosed 2-4 single endospore elements. However, the  
368 arrangement of IE within mature cysts differed from that described by Gonzalez-Hernández *et al.*,  
369 (2010) where the authors propose a centrifugal fashion of endospores maturation. Instead, in this  
370 study, IE were present in clusters closer to the inner cyst wall of developed cysts and not  
371 exclusively at the centre of the cyst (Fig. 2C). This finding therefore suggests a different pattern of  
372 endospore maturation and a potential mechanism of endospores release. One possibility is that fully  
373 matured endospores escape in a “programmed” pattern as described for *Rhinosporidium seeberi*

374 (Mendoza *et al.*, 1999), where endospores might develop toward the cyst's pore from where they  
375 are discharged. However, we were unable to identify a cyst pore in any of the histological sections.  
376 In agreement with other amphibian-specific Dermocystid infections (Pascolini *et al.*, 2003; Pereira  
377 *et al.*, 2005; Raffel *et al.*, 2008; Hernandez-Gonzales *et al.*, 2010 and Courtois *et al.*, 2013),  
378 diseased newts on Rum had macroscopic distinctive, raised, pale-white cystic skin lesions. In  
379 contrast to what was observed from *Dermocystidim* spp. infection of *Rana temporaria* and *P.*  
380 *esculenta* (Guyénot and Naville, 1922; Pascolini *et al.*, 2003) and *Amphibiocystidium* sp. infection  
381 in Eastern red-spotted newt (Raffel *et al.*, 2008), here no "U" or bent "C" shaped cysts were seen.  
382 In addition, we frequently observed unusually large subcutaneous fluid filled vesicles/bulla (e.g.  
383 type D lesion) accompanied with full body oedema as a result of *Amphibiothecum* sp. infection.  
384 Similarly to *Amphibiocystidium* sp. infected newts in France (Gonzalez-Hernández *et al.*, 2010), we  
385 observed skin lesions primarily distributed over the newt dorsum, limbs and tail, and only  
386 occasionally over the ventral trunk. This is in contrast to other *Amphibiocystidium* spp. infections  
387 where cyst distribution was often concentrated on the ventral surface (Broz and Privora, 1951;  
388 Densmore and Green, 2007; Pascolini *et al.*, 2003; Pereira *et al.*, 2005; Raffel *et al.*, 2008).  
389 The presence of parasitic cysts at different developmental stages, and the related pathological  
390 changes (as observed grossly and histologically), are together suggestive of infection progression.  
391 While intact developing cysts were characterised by absent or a mild host inflammatory response,  
392 fully mature and ruptured cysts were always associated with a discrete inflammatory response. In  
393 the latter stages of cyst degeneration, granuloma formation resulted in reduced tissue inflammation  
394 and the restoration of surrounding tissues. Similarly, following the hepatic dissemination,  
395 granulomatous lesions commonly occurred. Although not the primary focus of this study, we  
396 suggest that the cyst wall plays a crucial role in protecting the parasite from the host immune  
397 system during its development. In fact the virtual absence of an inflammatory response surrounding  
398 intact developing cysts is noteworthy in comparison to the inflammation surrounding ruptured and  
399 degenerating cysts. Clinical manifestation of *Amphibiothecum* spp. infection in palmate newts on

400 Rum varied from subclinical (*e.g.* apparently healthy individuals with only few microscopic  
401 subcutaneous parasitic cysts), up to severe generalised infection. While the processes causing  
402 different clinical outcomes remain unclear, these observations suggest that whilst some newts may  
403 recover from *Dermocystid* infection (*e.g.* presence of microscopic dermal resolving lesions), other  
404 individuals develop a generalised and potentially fatal disease.

405 Here we described animals with microscopic parasite cysts, without the presence of gross lesions.  
406 Gonzalez-Hernandez *et al* (2010) found no evidence of asymptomatic or carrier-state individuals  
407 from infected palmate newts in France, however, the presence of *A. viridescens* cysts were observed  
408 on the livers of apparently uninfected Easter red-spotted newts (Raffel *et al.*, 2008). This suggests  
409 that subclinical infection might be more common than expected and the observation of macroscopic  
410 skin lesions alone may not be a good proxy to determine infection prevalence. The detection of  
411 pathogen genomic DNA from toe or tail clippings, and skin, oral or cloacal swabs, offer alternative  
412 detection methods extensively employed for Bd and Ranavirus surveillance (Annis *et al.*, 2004;  
413 Hyatt *et al.*, 2007; Skerratt *et al.*, 2008; Goodman *et al.*, 2013). However, the validity and accuracy  
414 of these methods are being questioned. Whilst swabbing techniques have been found to  
415 underestimate both infection prevalence and parasite burden in Chytridiomycosis (Shin *et al.*, 2014;  
416 Clare *et al.*, 2016), they will often miss subclinical Ranvirus infections (Greer and Collins, 2007;  
417 Gray *et al.*, 2012). Detailed histopathological examination therefore represents an important  
418 diagnostic tool, particularly in cases of seemingly healthy individuals with only subclinical disease.

419

420 Severe full body oedema was microscopically associated with a high parasite burden along with a  
421 generalised form of infection evidenced by concurrent presence of cysts in the liver. To the authors’  
422 knowledge, this is the first published report of a generalised *Dermocystid spp.* infection, which  
423 results in severe subcutaneous oedema as confirmed by both histopathological and molecular  
424 analysis. Subcutaneous oedema would likely result from osmotic and electrolytic imbalances



425 caused by extensive breaches in skin integrity due to numerous presence of parasite  
426 cysts in the liver might also result in hepatic insufficiency and systemic disease.  
427

428 In addition to skin (mainly present within the dermis) and hepatic lesions, parasite cysts were also  
429 found in previously unreported body sites such as oral mucosa, intestinal lumen, cloaca and  
430 infiltrating within the skeletal muscle bundles. Secondary skin lesions were also occasionally  
431 observed from infected newts and consisted of skin ulcers and haemorrhages as previously reported  
432 (Gonzalez-Hernandez *et al.*, 2010). We consider that secondary lesions resulted from self-induced  
433 trauma, and from weakening or breaches of the epidermis associated with parasite cysts.

434 Altogether these findings suggest that the intensity of infection may be critical in determining the  
435 outcome of disease. Severe infection could increase mortality either directly, or indirectly by  
436 compromising newt fitness (*e.g.* reducing foraging and motility capabilities)\_or by rendering  
437 diseased newts more vulnerable to predation by compromising locomotion (Lindstrom, *et al.*,  
438 2003). The presence of lesions in the oral mucosa could impact food intake, whereas cysts and  
439 oedema on the cloaca could have an impact on breeding and courtship. If cysts and oedema on the  
440 cloaca are a common finding the ability of male to produce spermatophores may be compromised.  
441 Similarly breeding success may also be reduced in other ways; male newts rely on tail fanning to  
442 entice females and lead them over deposited spermatophors (Halliday, 1990; Griffiths, 1996),  
443 behaviours that may be hindered considerably by the presence of tail oedema or significant lesions.

444 Since the majority of *Amphibiothecum spp.* cysts were found within the dermis or adjacent tissues  
445 (*e.g.* skeletal muscles bundles), parasite transmission is likely to occur by direct skin exposure to  
446 contaminated sediment/water or infected newts. Infectious elements are likely to be released onto  
447 the skin surface and/or surrounding environment after mature cysts rupture as suggested by others  
448 (Perez, 1913; Broz and Privora, 1952; Jay and Pohley, 1981). The transmission mechanisms of  
449 *Dermocystidium spp.* between their fish hosts are well documented, where all species produce  
450 zoospores to facilitate waterborne transmission (Perkins, 1976; Olson *et al.*, 1991). However, in this

451 study, both histological and TEM examinations consistently showed no sign of parasite spores  
452 developing flagellae. In addition to direct skin exposure, the possibility of oral transmission cannot  
453 be ruled out due to the microscopic observation of parasite cysts within the digestive system. This  
454 might also explain the presence of liver cysts, which could pass through the bile duct following  
455 ingestion as hypothesised previously (Raffel *et al.*, 2008). However, due to the anatomical location  
456 of the liver, it is possible that parasite spores migrate through the sub-adjacent dermal-muscle layers  
457 and into the liver.

458 Further studies are necessary to confirm the mode of parasite transmission and also to investigate  
459 whether multiple infections, characterised by different developmental cyst stages within the same  
460 individual, resulted from intra-tissue spread of mature infectious elements (*i.e.* merozoites type  
461 elements released from mature cysts), or repeated external exposure where each cyst represents a  
462 ‘discrete infection event’ as proposed by Raffel *et al.*, (2008).

463  
464 To explore the variation in disease susceptibility several studies have considered the role played by  
465 the innate immunity provided by antimicrobial peptides (AMPs) (Zaslof, 2002). Amphibian AMPs,  
466 released from granular cutaneous glands are increasingly recognised as a first-line of defence  
467 against pathogens that use the skin as their route of infection (Rollins-Smith *et al.*, 2002; Rollins-  
468 Smith, 2009; Woodhams *et al.*, 2006; 2007). We speculate that the reduced diameter of granular  
469 glands in infected newts, along with a partial depletion of these glands, could have a negative  
470 impact on the production of AMPs, resulting in a partially compromised innate immune response  
471 and increased susceptibility/severity to infection. Whilst we cannot allude to the mechanisms  
472 leading to this difference, or the order of cause and effect, it is an interesting observation that may  
473 deserve more investigation.

474 Based on the high sequence identity and phenotypic similarities, the pathogen observed here is the  
475 same pathogen described from *L. helveticus* in Southern France (Gonzalez-Hernandez *et al.*, 2010).  
476 Phylogenetic analysis not only emphasises their affiliation but also highlights their distinctiveness

477 from other species of Dermocystid. The well-supported and distinct clade containing the Rum and  
478 France sequences, and the short branch lengths recovered under Bayesian analysis, are indicative of  
479 a single species. Whilst the internal relationships between *Amphibiocystidium*, *Dermocystidium* and  
480 *Rhinosporidium* species were not consistent across ML and Bayesian analysis, the amphibian and  
481 fish infecting pathogens are not monophyletic. *Rhinosporidium sp.* formed a discrete clade  
482 suggesting one evolutionary host-shift to mammalian hosts. However, the nested arrangement of  
483 *Dermocystidium sp.* and *Amphibiocystidium spp.* suggests that pathogens can undergo host-shifts,  
484 resulting in several, independent amphibian-specific lineages. Whilst host shifts between the lower  
485 invertebrates are not uncommon (Densmore and Green, 2007; Bandín and Dopazo, 2011, Price *et*  
486 *al.*, 2014), the presence of multiple host-shifts from fish to amphibians, but not the converse, is  
487 atypical and appears to contradict previous theories on host-shifts (Jancovich *et al.*, 2010). In  
488 agreement with Feldman *et al.* (2005) our analysis distinguished *A. penneri* from other  
489 Mesomycetozoeans with high confidence, supporting its consideration as a separate genus.  
490 Sequences from Rum and Larzac were also distinct from *Amphibiocystidium sp.*, instead forming a  
491 clade with *A. penneri*, a pathogen of *B. americanus* in Northern America. The *L. helveticus*  
492 infecting pathogens are therefore not members of *Amphibiocystidium*, but instead should be  
493 consider a novel species within the genus *Amphibiothecum*; *Amphibiothecum meredithae*.

494

#### 495 **ACKNOWLEDGEMENTS**

496 We gratefully acknowledge all the staff of the Easter Bush Pathology unit at the Royal (Dick)  
497 School of Veterinary Studies for their technical assistance, in particular we are grateful to Ms  
498 Jennifer Harris for performing microbiology tests. We are also grateful to Stephen Mitchell (Kings  
499 Building) for assistance in TEM sample preparation and for support with TEM.

500

#### 501 **FINANCIAL SUPPORT**

502 Work was supported by The Natural Environment Research Council (Grant number S055). Funding for  
503 microbiology analysis came from The Royal (Dick) School of Veterinary Studies.

## 504 REFERENCES

- 505 Anderson, L. (2010) *Investigating the distribution and prevalence of a recently emerged parasite threatening*  
506 *palmate newts (Lissotriton helveticus) on the Isle of Rum.* (Unpublished master's thesis) Institute of Zoology,  
507 London.
- 508 Annis, S. L., Dastoor, F. P., Ziel, H., Daszak, P., Longcore, J. E. (2004) A DNA-based assay identifies  
509 *Batrachochytrium dendrobatidis* in amphibians. *Journal of Wildlife Diseases*, **40**(3), 420-428.
- 510 AVMA (2007) *American Veterinary Medical Association Guidelines on Euthanasia.* (Formerly the Report  
511 of the AVMA Panel on Euthanasia) [http://www.avma.org/issues/animal\\_welfare/euthanasia.pdf](http://www.avma.org/issues/animal_welfare/euthanasia.pdf)
- 512 Bandín, I. and Dopazo, C. (2011) Host range, host specificity and hypothesized host shift events among  
513 viruses of lower vertebrates. *Veterinary Research* **42**(1), 1-16  
514
- 515 Berger, L. Speare, R. Daszak, P., Green, D. E., Cunningham, A. A., Goggin, C. L., Slocombe, R. Ragan, M.  
516 A. Hyatt, A. D., McDonald, K. R. Hines, H. B., Lips, K. R., Marantelli, G. and Parkes, H. (1998)  
517 Chytridiomycosis causes amphibian mortality associated with population declines in the rainforests of  
518 Australia and Central America. *Proceedings of the National Academy of Sciences*, **95**, 9031-9036.  
519
- 520 Berger, L., Speare, R. and Hyatt, A. (1999) Chytrid fungi and amphibian declines: overview, implications  
521 and future directions. In *Declines and Disappearances of Australian Frogs* (ed. A. Campbell), pp. 21–31.  
522 Environment Australia, Canberra, Australia.  
523
- 524 Blaustein, A. R. and Wake, D. B. (1990) Declining amphibian populations - a global phenomenon. *Trends in*  
525 *Ecology & Evolution* **5**, 203-204.  
526
- 527 Blaustein, A.R., and Wake, D. B. (1995) The puzzle of declining amphibian populations. *Scientific American*.  
528 **272**, 52-57.  
529
- 530 Blaustein, A. R., Gervasi, S. S., Johnson, P. T. J., Hoverman, J. T., Belden, L. K., Bradley, P. W. and Xie, G.  
531 Y. (2012) Ecophysiology meets conservation: understanding the role of disease in amphibian population  
532 declines. *Philosophical Transactions of the Royal Society Biological Sciences*. **367**(1596), 1688-1707.  
533
- 534 Broz, O., and Privora, M. (1952) Two skin parasites of *Rana temporaria*: *Dermocystidium ranae* Guyenot et  
535 Naville and *Dermosporidium granulorum* n. sp. *Parasitology* **42**, 65-69.  
536
- 537 Clare, F., Daniel, O., Garner, T., and Fisher, M. (2016) Assessing the ability of swab data to determine the  
538 true burden of infection for the amphibian pathogen *Batrachochytrium dendrobatidis*. *Ecohealth*, **13**(2),  
539 360-367  
540
- 541 Courtois, E. A., Cornuau, J. H., Loyau, A., and Schmeller, D. S. (2013) Distribution of *Amphibiocystidium*  
542 sp. in palmate newts (*Lissotriton helveticus*) in Ariege, France. *Herpetology Notes*, **6**, 539-543.  
543
- 544 Daszak, P., Berger, L., Cunningham, A. A., Hyatt, A. D., Green, D. E., and Speare, R. (1999) Emerging  
545 infectious diseases and amphibian population declines. *Emerging Infectious Diseases* **5**, 735-748.  
546
- 547 Daszak, P., Cunningham, A. A., and Hyatt, A. D. (2000) Emerging infectious diseases of wildlife threats to  
548 biodiversity and human health. *Science* **287**, 443-449.  
549
- 550 Densmore, C. L., and Green, D. E. (2007) Disease of Amphibians. *Institute for Laboratory Animal Research*  
551 *Journal* **48**(3), 235-54.  
552
- 553 Duffus, A. L. J. and Cunningham, A. A. (2010) Major Disease Threats To European Amphibians.  
554 *Herpetological Journal*. **20**(3), 117-127.  
555

556 Feldman, S. H., Wimsatt, J. H., and Green D. E. (2005) Phylogenetic classification of the frog pathogen  
557 *Amphibiothecum (Dermosporidium) penneri* based on small ribosomal subunit sequencing. *Journal of*  
558 *Wildlife Disease*. **41**, 701-706.

559

560 Goodchild C. G., (1953) A subcutaneous, cyst-parasite of Bullfrogs: *Histocystidium ranae*, n. g. n. sp. *J.*  
561 *Parasitol.***39**, 395-405.

562

563 Goodman, R. M., Miller, D. L., and Ararso, Y. T. (2013) Prevalence of Ranavirus in Virginia Turtles as  
564 Detected by Tail-Clip Sampling versus Oral-Cloacal Swabbing. *Northeastern Naturalist*, **20(2)**, 325-332

565

566 González-Hernández, M., Denoël, M., Duffus, A.J.L., Garner, T.W.J., Cunningham, A.A., Acevedo-  
567 Whitehouse, K. (2010) Dermocystid infection and associated skin lesions in free-living palmate newts  
568 (*Lissotriton helveticus*) from Southern France. *Parasitology International* **59**, 344–350.

569

570 Greer, A. L., and Collins, J. P. (2007) Sensitivity of a diagnostic test for amphibian Ranavirus varies with  
571 sampling protocol. *Journal of Wildlife Diseases*, **43(3)**, 525-532.

572

573 Gray, A. (2006) Infection of the palmate newt (*Triturus helveticus*) by a novel species of  
574 *Amphibiocystidium* on the Isle of Rum, Scotland (Unpublished Master's Thesis). Institute of Zoology,  
575 London.

576

577 Gray, M. J., Miller, D. L., and Hoverman, J. T. (2012) Reliability of non-lethal surveillance methods for  
578 detecting Ranavirus infection. *Diseases of Aquatic Organisms*, **99(1)**, 1-6

579

580 Green, K., Converse, A., and Schrader, A. K., (2002) Epizootiology of sixty-four amphibian morbidity and  
581 mortality events in the USA, 1996–2001. *Annals New York Academy of Sciences*, **969**, 329-339

582

583 Griffiths, R. A. (1996) Newts and Salamanders of Europe. London: T. & A.D. Poyser. 188 p.

584

585 Halliday T. R. (1990) The Evolution of Courtship Behavior in Newts and Salamanders. In: Peter, J. B.,  
586 Slater J. S.R., and Colin B, editors. *Advances in the Study of Behavior* 19. San Diego: Academic Press, Inc.  
587 pp 137–169.

588

589 Hall, T. A. (1999) BioEdit: a user-friendly biological sequence alignment editor and analysis program for  
590 Windows 95/98/NT. *Nucliec Acids Symposium Series*, **41**, 95-98.

591

592 Han, B. A., Searle, C. L., Blaustein, A. R. (2011) Effects of an Infectious Fungus, *Batrachochytrium*  
*dendrobatidis*, on Amphibian Predator-Prey Interactions. *PLoS ONE*, **6(2)**: e16675.

593

594 Hanlon, S. M., Lynch, K. J., Kerby, J., Parris, M. J. (201) *Batrachochytrium dendrobatidis* exposure effects  
on foraging efficiencies and body size in anuran tadpoles. *Diseases of Aquatic Organisms*, **112**, 237–242

595

596 Herr, R. A., Ajello L., Taylor J.W., Arseculeratne S.N., and Mendoza L. (1999) Phylogenetic analysis of  
597 *Rhinosporidium seeberi*'s 18S small-subunit ribosomal DNA groups this pathogen among members of the  
protocystid myxomycetozoon clade. *Journal of Clinical Microbiology*, **3**, 2750–54

598

599 Hosmer, D. W., and Lemeshow, S. (2000) *Applied Logistic Regression*. New York, USA: John Wiley and  
Sons.

600

601 Houlahan, J. E., Findlay, S. C., Schmidt, B. R., Meyer, A. H., and Kuzmin, S. L., (2000) Quantitative  
Evidence For Global Amphibian Population Declines. *Nature*. **404**, 752-755.

602

603 Hyatt, A. D., Boyle, D. G., Olsen, V., Boyle, D. B., Berger L., Obendorf, D., Dalton A, Kriger, K., Hero, M.,  
Hines H, Phillott R, Campbell, R., Marantelli, G., Gleason, F., and Colling, A. (2007) Diagnostic assays and

604 sampling protocols for the detection of *Batrachochytrium dendrobatidis*. *Diseases of Aquatic Organisms*, **73**,  
605 175-192.

606 Jancovich, J. K., Bremont, M., Touchman, J. W., and Jacobs, B. L (2010) Evidence for Multiple Recent Host  
607 Species Shifts among the Ranaviruses (Family *Iridoviridae*). *Journal of Virology*. **84**(6), 2636-2647.  
608

609 Larkin, M. A., Blackschiled, G., Brown, N. P., Chenna, R., McGettigan, P. A., McWilliam, H., Valentin, F.,  
610 Wallace, I. M., Wilm, A., Lopez, R., Thompson, J. D., Gibson, T. J., and Higgins, D. G. (2007) Clustal W  
611 and Clustal X version 2.0. *Bioinformatics*, **23**(21), 2947-2948.  
612

613 Lips, K. R. (1999) Mass mortality and population declines of anurans at an upland Site in Western Panama.  
614 *Conservation Biology* **13**,117-25.  
615

616 Lips, K. R., Brem, F., Brenes, R., Reeve, J. D., Alford, R. A., *et al.* (2006) Emerging infectious disease and  
617 the loss of biodiversity in a Neotropical amphibian community. *Proceedings of the National Academy of*  
618 *Sciences of the United States of America* **103**(9), 3165–3170

619 Lindström K.M., van der Veen, I.T., Legault, B-A. and Lundström. J. O. (2003) Activity and predator escape  
620 performance of Common Greenfinches *Carduelis chloris* infected with Sindbis virus. *Ardea* **91**(1),103-111.

621 Longo, A. V., Burrowes, P. A., and Jogler, R. L. (2010) Seasonality of *Batrachochytrium dendrobatidis*  
622 infection in direct-developing frogs suggests a mechanism for persistence. *Diseases of Aquatic Organisms*,  
623 **92**, 253-60

624 Mendoza, L., Herr, R. A., Arseculerante, S. N., Ajello, L. (1999) In vitro studies on the mechanisms of  
625 endospore release by *Rhinosporidium seeberi*. *Mycopathologia*, **148**(1), 9-15  
626

627 Mendoza, L., Taylor, J. W., and Ajello, L., (2002) The class Mesomycetozoea: a heterogeneous group of  
628 microorganisms at the animal-fungal boundary. *Annual Reviews of Microbiology* **56**, 315–344.  
629

630 Møller, A.P., Allander, K. and Dufva, R. (1990) Fitness effects of parasites on passerine birds: a  
631 review. In: *Population Biology of passerine birds: An integrated approach*. (Blondel, J., Gosler, A.,  
632 Lebreton, J.D. and McCleery, R.H. eds) pp 269-280. Berlin: Springer Verlag.  
633

634 Olson, R.E., Dungan, C.F., and Holt, R.A. (1991) Water-borne transmission of *Dermocystidium salmonis* in  
635 the laboratory. *Diseases of Aquatic Organisms* **12**, 41–48.  
636

637 Pascolini, R., Daszak, P., Cunningham, A. A., Tei, S., Vagnetti, D., Bucci, S., Fagotti, A., and Di Rosa., I.  
638 (2003) Parasitism by *Dermocystidium ranae* in a population of *Ranaesculenta* complex in Central Italy and  
639 description of *Amphibiocystidium* n. gen. *Diseases of Aquatic Organisms* **56**, 65-74.  
640

641 Pereira, C. N., Di Rosa, I., Fagotti, A., Simoncelli, F., Pascolini, R., and Mendoza, L. (2005) The pathogen  
642 of frogs *Amphibiocystidium ranae* is a member of the order Dermocystida in the class Mesomycetozoea.  
643 *Journal of Clinical Microbiology* **43**, 192-198.  
644

645 Perez, C. (1907) *Dermocystidium pusula*, organismenouveau parasite de lapeaudestritons. *Comptesrendus de*  
646 *seances de societe de biologie* **63**, 445-446.  
647

648 Perez, C. (1913). *Dermocystidium pusula*: Parasite de la peau des Tritons. *Archives de Zoologie*  
649 *Experimentale et Generale* **52**, 343–357.  
650

651 Perkins, F. O. (1976) Zoospores of the oyster pathogen *Dermocystidiummarinum*. I. Fine structure of the  
652 conoid and other sporozoan-like organelles. *Journal of Parasitology* **62**, 959-974.  
653

654 Posada, D., and Crandall, K. A. (1998) ModelTest: testing the model of DNA substitution. *Bioinformatics*,  
655 **14**(9), 817-818.

Price, S. J., Garner, T. W. J., Nichols, R. A., Balloux, F., Ayres, C., Mora-Cabello de Alba, A. and Bosch, J (2014) Collapse of amphibian communities due to an introduced Ranavirus. *Current Biology* **24**, 2586-2591.

R Core Team (2015) R: A language and environment for statistical computing. R Foundation for Statistical Computing. Vienna, Austria

Rambaut, A. (2014) Figtree, a graphical viewer of phylogenetic trees. Available from: <http://tree.bio.ed.ac.uk/software/figtree>.

Raffel, T. R., Bommarito, T., Barry, D. S., Witiak, S. M., and Shackelton, L.A. (2008) Widespread infection of the Eastern red-spotted newt (*Notophthalmus viridescens*) by a new species of *Amphibiocystidium*, a genus of fungus-like Mesomycetozoon parasites not previously reported in North America. *Parasitology* **135**, 203-215.

Ragan, M. A., Goggin, C. L., Cawthorn, R.J., Cerenius, I., Jamieson, A. V. C., Plourde, S. M., Rand, T. G., Soderhall, K., and Gutell, R. R. (1996). A novel clade of protistan parasites near the animal-fungal divergence. *Proceedings of National Academy of Sciences USA*, **93**, 11907-11912.

Roelants, K., Gower, D. J., Wilkinson, M., Loader, S. P., Biju, S. D., Guilaume, K., Moriau, L., and Bossuyt, F. (2007) Global Patterns of Diversification in the History of modern Amphibians. *Proceedings of the National Academy of Sciences* **104**(3), 887-892.

Rollins-Smith, L. A., Doersam, J. K., Longcore, J. E., Taylor, S. K., Shamblin, J. C., Carey, C., and Zasloff, M. A. (2002) Antimicrobial peptide defenses against pathogens associated with global amphibian declines. *Developmental and Comparative Immunology*, **26**(1), 63-72

Rollins-Smith, L. A. (2009) The role of amphibian antimicrobial peptides in protection of amphibians from pathogens linked to global amphibian declines. *Biochimica et Biophysica Acta - Biomembranes*, **1788**(8), 1593-1599.

Ronquist, F., and Huelsenbeck, J. P. (2003) MrBayes 3: Bayesian phylogenetic inference under mixed models. *Bioinformatics*, **19**(12), 1572-1574.

Rowley, J.J.L., Gleason, F.H., Andreou, D., Marshall, W., Lilje, O., and Goslan, R. (2013) Impacts of Mesomycetozoon parasites on amphibian and freshwater fish populations. *Fungal Biology Reviews* **27**, 100-111.

Schloegel, L.M., Daszak, P., Cunningham, A. A., Speare, R., Hill, B. (2010) Two amphibian diseases, chytridiomycosis and ranaviral disease are now globally notifiable to World Organization for Animal Health (OIE): an assessment. *Diseases of Aquatic Organisms*, **92**, 101-108.

Shin, J., Bataille, A., Kosch, T. A., and Waldman, B. (2014) Swabbing often fails to detect amphibian Chytridiomycosis conditions of low infection load. *PLoS One*, **9**(10): e111091

Smith, K.G., Lips, K. R., and Chase, J. M. (2009) Selecting for extinction: nonrandom disease-associated extinction homogenizes amphibian biotas. *Ecology Letters*, **12**, 1069-1078.

Skerratt, L.F., Berger, L., Speare, R., Cashins, S., McDonald, K.R., Phillott, A., Hines, H., and Kenyon, N. (2007) Spread of chytridiomycosis has caused the rapid global decline and extinction of frogs. *EcoHealth* **4**, 125-134

St-Amour, V., and Lesbarreres, D. (2006) Genetic evidence of Ranavirus in toe clips: an alternative to lethal sampling methods. *Conservation Genetics*, **8**, 1247-1250

Swofford, D. L. (2002) PAUP\*. Phylogenetic Analysis Using Parsimony (\*and Other Methods). Version 4. Sinauer Associates, Sunderland, Massachusetts.

709  
710  
711  
712  
713  
714  
715  
716  
717  
718  
719  
720  
721  
722  
723  
724  
725  
726  
727  
728  
729  
730  
731  
732  
733  
734  
735  
736  
737  
738  
739  
740  
741  
742  
743  
744  
745  
746

Svennblom, B., Erixon, P., Oxelman, B and Britton, T. (2006) Fundamental differences between the methods of maximum likelihood and maximum posterior probability in phylogenetics. *Systematic Biology*, **55**(1), 116-121

Thompson, J.D., (1997) The CLUSTAL\_X windows interface: flexible strategies for multiple sequence alignment aided by quality analysis tools. *Nucleic Acids Research*, **25**,4876-4882.

Vilela, R., and Mendoza, L. (2012). The taxonomy and phylogenetics of the human and animal pathogen *Rhinosporidium seeberi*: A critical review. *Revista Iberoamericana de Micología*, **29** (4), 185–199

Whitaker, B. R., and Wright, K. Eds. (2001) *Amphibian Medicine and Captive Husbandry*. Krieger Pub. Co, Florida p 89-110.

Woodhams, D.C., Rollins-Smith, L.A., Carey, C., Reinert, L. K., Tyler, M. J., Alford, R. A. (2006) Population trends associated with skin peptide defenses against Chytridiomycosis in Australian frogs. *Oecologia*, **146**(4), 531-540

Woodhams, D. C., Rollins-Smith, L. A., Alford, R. A., Simon, M. A. and Harris, R. N. (2007) Innate immune defenses of amphibian skin: antimicrobial peptides and more. *Animal Conservation*, **10**(4), 425-428

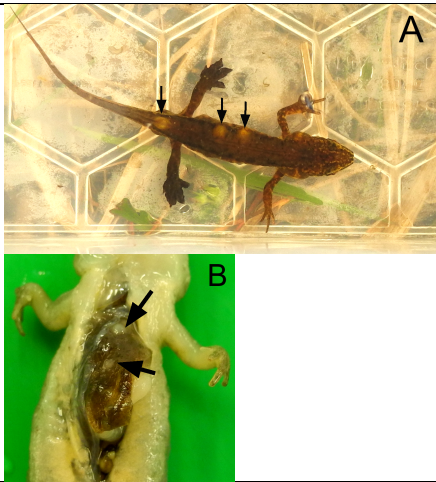

Yang, Z., and Rannala, B. (2012) Molecular phylogenetics: principles and practice. *Nature Reviews Genetics*, **13**, 303-314.

Zasloff, M. (2002) Antimicrobial peptides of multicellular organisms. *Nature*, **415**, 389 - 395



747 **TABLE LEGEND**

748 **Table 1. Description and gross lesions of *Amphibiothecum* sp. infection in *L. helveticus* on Rum**  
749

Type of lesions	Lesions description	Gross appearance
Type A	Spherical, 1- 3mm diameter, firm and raised clear to pale grey cystic lesions (arrows). Single or multiple, scattered or rarely clustered together. Present subcutaneously (A) and in the liver (B)	
Type B	Subcutaneous, firm, well-defined nodular swelling (from 1 up to 4 mm in diameter) associated with clusters of variable size (approx. <0.5mm to 1mm) white cysts (arrows).	
Type C	Subcutaneous irregular swelling up to 1 x 5 x 8 mm, with thinning of the skin and occasional cutaneous depigmentation, associated with cluster of pint-point (<1mm in diameter), slightly raised white lesions. Generally clustering (arrows)	
Type D	Subcutaneous clear fluid-filled vesicle/bullae (arrows) (up to 4 x 5 x 17 mm) with occasional <1mm diameter intralesional white cysts. Single but generally multiloculated. Often associated with severe widespread body oedema	

750  
751

752

753

754 **FIGURE LEGENDS**

755 **Figure 1**



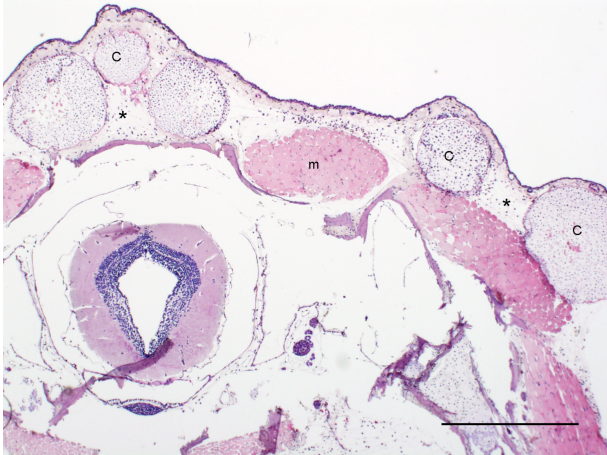

756  
757 **Intradermal *Amphibiothecum* sp. cysts in palmate newt (*L. helveticus*).**

758 **A)** Cross-section of the trunk. Microscopic appearance of multiple spheroid cysts expanding and  
759 distorting the *strata spongiosum* and *compactum* of the dermis. Cysts are surrounded by diffuse  
760 and moderate subcutaneous oedema (\*) associated with mild mixed inflammatory infiltrates. Scale  
761 bar = 500 µm. Specific features: (C) cyst; (m) muscular fibers.

762 **Figure 2**



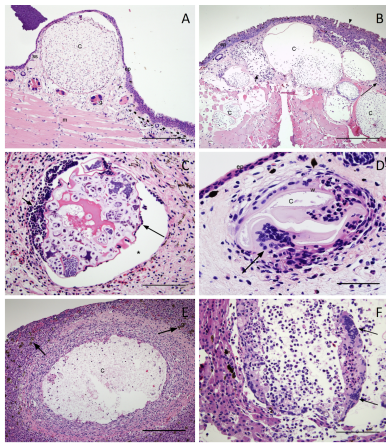

763  
764 **A)** Longitudinal section of the tail. A large single developing *Amphibiothecum* sp. cyst expands the  
765 *stratum spongiosum* of the dermis. The cyst lumen is filled with a myriad of basophilic immature  
766 endospores. Note the absence of inflammatory cell infiltrate.  
767 **B)** Cross-section of the trunk. The dermis and axial musculature are markedly expanded by the  
768 presence of multiple coalescing cysts. Focal necrosis and moderate chronic inflammatory cell  
769 infiltrate accumulates around (long arrow) or within (short arrow) the cysts. There is focal  
770 epidermal hyperplasia (arrowhead).  
771 **C)** Degenerating intradermal cyst surrounded by chronic active inflammation (arrows). The cyst  
772 wall is distorted and partially detached from the host tissue by the presence of a clear space. Within

773 the cyst lumen, embedded in amorphous eosinophilic matrix, there are isolated islands of  
 774 polymorphic basophilic endospores and scattered endospores (arrowhead) which still retain the  
 775 morphological features observed in developing and mature cysts. Scale bar = 200  $\mu$ m

776 **D)** Advanced stage of an intradermal degeneratated cyst characterised by a granulomatous lesion.  
 777 Multinucleated giant cells (arrow), plasma cells and reactive fibroblasts surround a collapsed,  
 778 empty ellipsoid cyst.

779 **E)** Liver. Large hepatic granuloma consisting of a central empty cyst surrounded by concentric  
 780 layers of proliferating fibroblasts forming a fibrous wall. Admixed there are macrophages, scattered  
 781 lymphocytes and occasional multinucleated giant cells. There are subjectively increased number of  
 782 melanomacrophages (arrows) within the surrounding hepatic parenchyma.

783 **F)** Liver. Hepatic granulomatous lesion. The cyst lumen is partially replaced by moderate number  
 784 of foamy macrophages along with numerous multinucleated giant cells (arrows) and occasional  
 785 granulocytes. Few granular mature spores are observed within the cyst lumen or within local  
 786 macrophages. Inflammatory mixed cell infiltrate expands the surrounding oedematous hepatic  
 787 parenchyma.

788 Specific features: (C) Cyst; (ep) Epidermis; (g) Cutaneous granular gland; (ss) *Stratum spongiosum*  
 789 of the dermis; (w) Cyst wall; (m) Skeletal muscular fibers. Scale bar A, B, E= 500  $\mu$ m; C, D, F=200  
 790  $\mu$ m  
 791





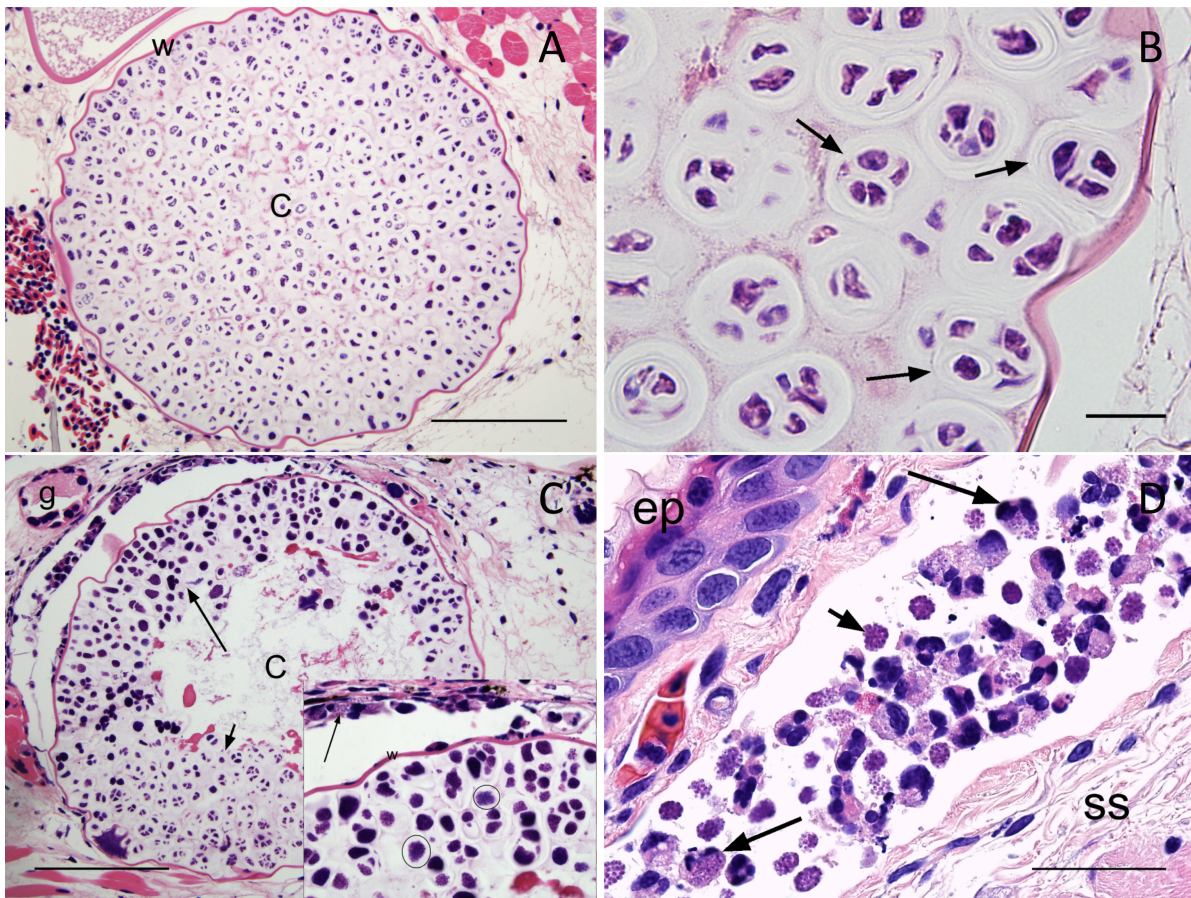

793

794 **A)** Cross-section of a developing intradermal *Amphibiothecum* sp.\_cyst containing myriad immature  
 795 endospores (IE). **B)** High power magnification of the inner lumen of a mature cyst. IE contained in  
 796 septate chambers (arrows) clustering at the inner periphery of the cyst wall.

797 **C)** Cross-section of intradermal *Amphibiothecum* sp.\_cyst containing both IE and ME. Clusters of  
 798 ME (long arrow) are opposite to IE (short arrow). Insert: ME and granular mature spores (circled).

799 Note few macrophages containing intracytoplasmic granular mature spores surrounding the outer  
 800 cyst wall (arrow). **D)** Subcutaneous dilated lymphatic vessel adjacent to a ruptured cyst. Granular

801 mature spores are free within the lumen (short arrows) or within macrophages (long arrows).  
 802 Specific features are indicated with lower case letters: (c) Cyst; (ep) Epidermis; (g) Cutaneous

803 granular gland; (ss) *Stratum spongiosum* of the dermis; (w) Cyst wall. Scale bar A, C= 200  $\mu$ m;  
 804 B=20  $\mu$ m; D= 50  $\mu$ m

805

806 **Figure 4**

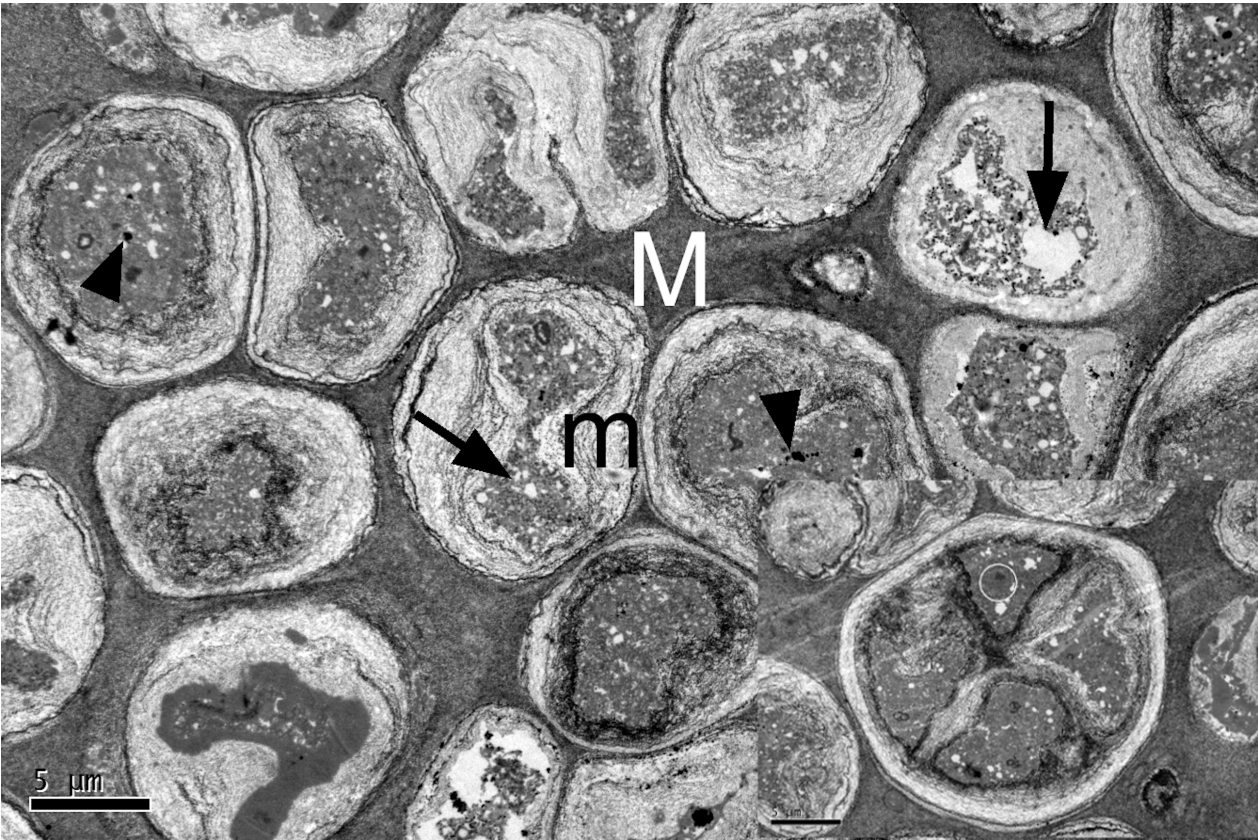

807  
808 **Transmission electron microscope microphotograph of *Amphibiothecum* sp. intradermal cyst**  
809 **from an infected palmate newt.**

810 Multiple endospores embedded in a thick electron dense fibrous and granular matrix (endospore  
811 capsule) (M). Variable sized food vesicles (long arrows) and multiple dense round coarsely  
812 osmiophilic granular inclusion bodies (short arrows) are occasionally present in cells protoplasm.  
813 Membranous granular-fibrillar membranes (endospore membranes) forming concentric rings  
814 around the protoplasm of each individual endospore (m). The right lower insert shows one  
815 endospore dividing into four “daughter” cells. Encircled one visible nucleus with prominent  
816 nucleolus.

817

818 **Figure 5**



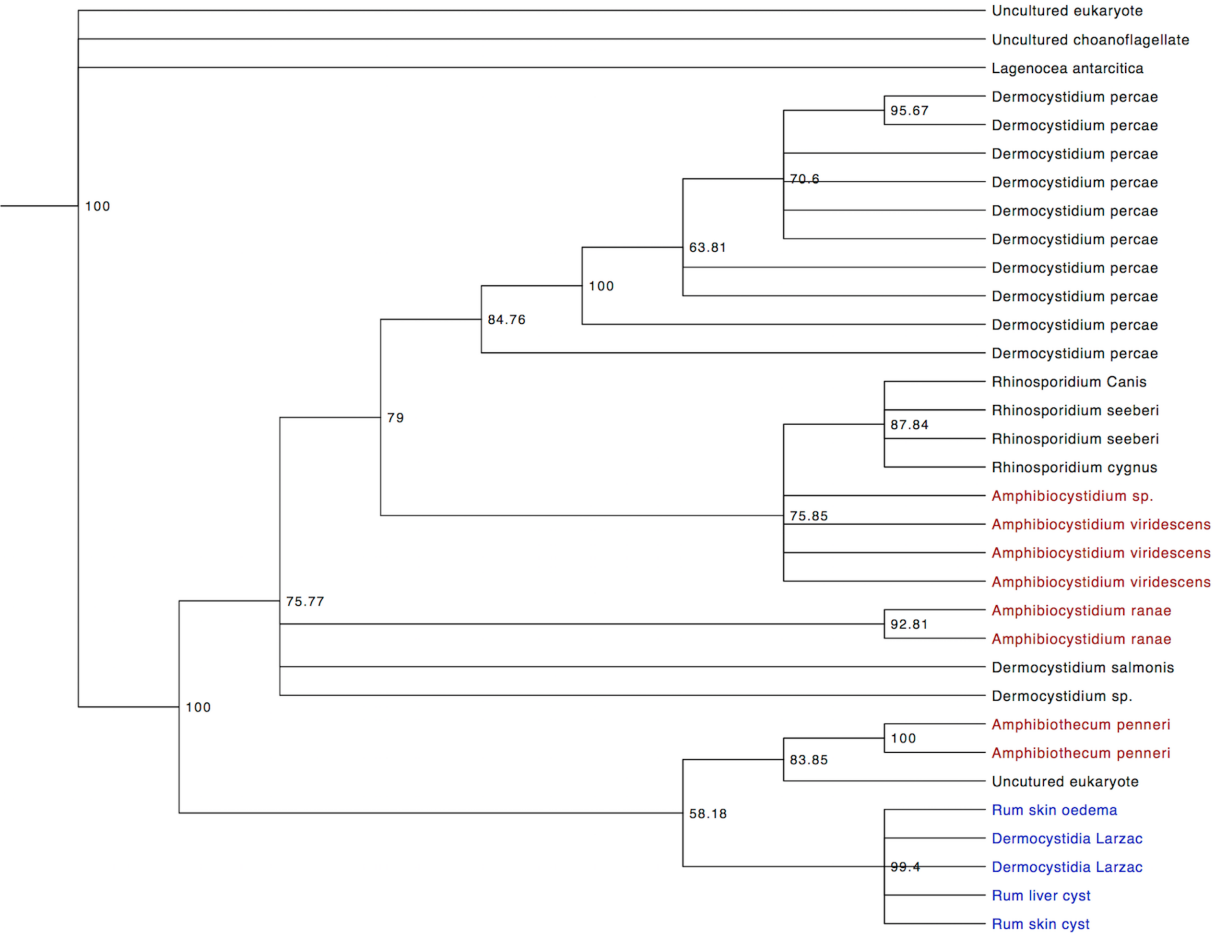

819  
820 **Consensus trees representing phylogenetic relationships of Mesomycetozoeans based on**  
821 **18srRNA sequences.**

822 A) Maximum likelihood analysis implementing HKY+G+I with node support shown using  
823 bootstrap support values; B) Bayesian inference run using reversible-jump MCMC to average over  
824 the GTR models, with node support displayed as posterior probabilities; Amphibian-infecting  
825 species are highlighted in red whilst sequences from Rum and Larzac are coloured blue.

826

827 **Supplementary materials:**  
828 **Supplementary Figure 1A-D**





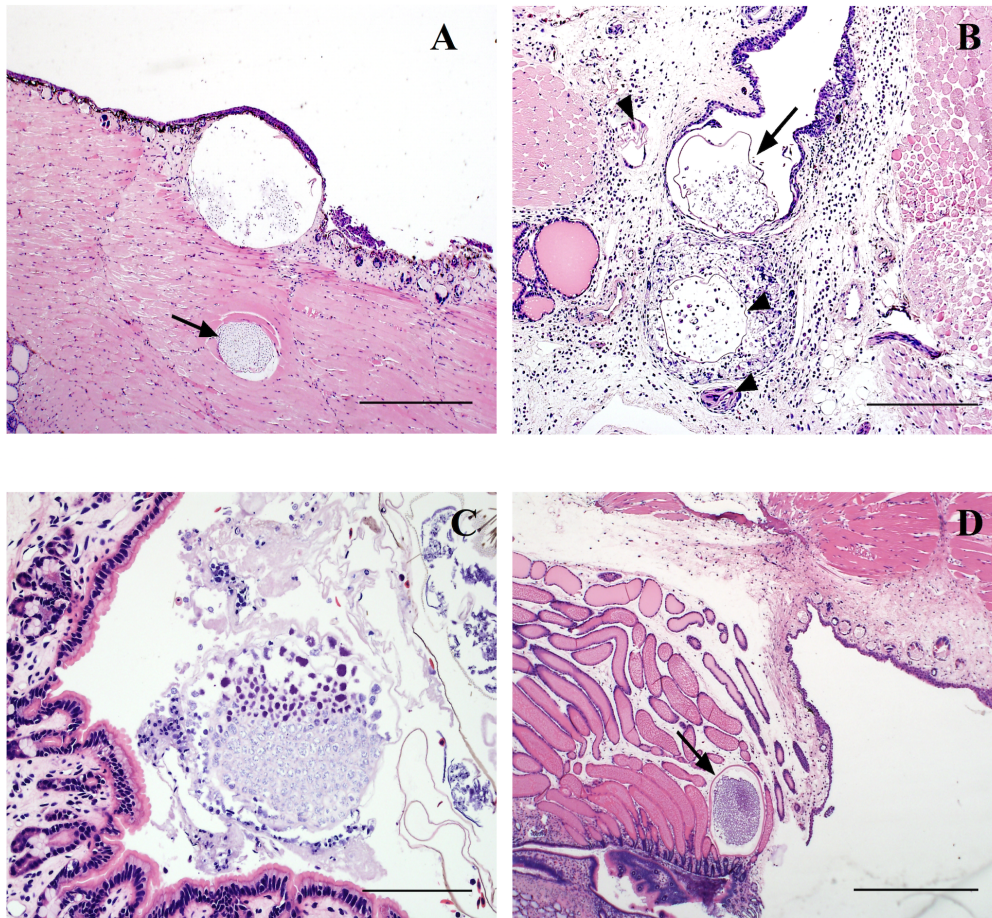

**Supplementary Figure 1. Representative H&E stained section of extracutaneous locations of *Amphibiotheicum* sp. cysts**

a) Parasite cyst within skeletal muscular fibres (arrow). b) Parasite cysts of the oral mucosa. Single intraluminal cyst (arrow) and several degenerating or degenerated sub-epithelial stromal cysts (arrowheads). c) Parasite cyst within the gastrointestinal lumen. d) Parasitic cyst within the stroma of a male cloaca (arrow). Scale bar a,d=1000 µm; b=500 µm ;c=200 µm

829

830 **Representative H&E stained section of extracutaneous locations of *Amphibiotheicum* sp. cysts**



831 a) Parasite cyst within skeletal muscular fibres (arrow). b) Parasite cysts of the oral mucosa. Single  
 832 intraluminal cyst (arrow) and several degenerating or degenerated sub-epithelial stromal cysts  
 833 (arrowheads). c) Parasite cyst within the gastrointestinal lumen. d) Parasite cyst within the stroma  
 834 of a male cloaca (arrow). Scale bar A, D=1000 µm; B=500 µm; C=200 µm

835

836 **Supplementary Table 1: Microbiological findings from 25 skin swabs obtained from control**  
 837 **site (n=6) and from the infected sites (n=19).**

838

Type of culture	Intensity of colonies	Sample	<i>Pseudomonas fluorescens</i>	<i>P. luteola</i>	<i>Pseudomonas</i> sp.	<i>Burkholderia cepacia</i>	<i>Acinetobacter</i> sp.
MIXED	+	CTR (n=5)	1 (16.7%)	-	-	4 (66.7%)	-
	++		4 (66.7%)	-	-	-	-
	+++		-	-	-	1 (16.7%)	-
	+	INF (n=13)	-	5 (26.3%)	-	1 (5.3%)	1 (5.3%)
	++		10 (52.6%)	-	1 (5.3%)	5 (26.3%)	-
	+++		2 (10.5%)	1 (5.3%)	-	1 (5.3%)	-
PURE	+	CTR (n=1)	-	-	-	-	-
	++		-	-	-	-	-
	+++		-	-	-	1(5.3%)	-
	+	INF (n=6)	-	-	-	-	-
	++		4 (21%)	-	-	-	-
	+++		1 (5.3%)	-	-	1 (5.3%)	-

839

CTR=control site group; INF=infected sites group.

840

Observed intensity of colonies growth: +=few; ++=moderate; +++=heavy

841

Results are reported as percentage of observed growth

842

843 Skin swab samples from 6 newts in the control group and 19 from infected sites were used to

844 inoculate Horse blood agar (Oxoid PB0122A) and MacConkey agar (Oxoid PO0148A) plates.

845 Horse blood agar plates were incubated aerobically and anaerobically at 37 °C and Room

846 temperature and MacConkey agar plates were incubated aerobically as the same temperatures as

847 described above.

848 After 24 hours plates were examined and, if any predominant organisms was observed, these were

849 subbed onto fresh Horse Blood agar plates and incubated either at 37 °C or Room Temperature. The

850 following day the pure colonies were stained by Gram Stain and all were Gram negative bacilli.

851 These were subbed onto Nutrient agar plates for oxidase tests and used to inoculate API 20NE

852 (Biomérieux 20050) for identification.

853

854

### 855 **GenBank sequences used for sequence alignment and phylogenetic reconstruction**

856 *Dermocystida* sp. Larzac/B-m, GU232542.1; *Dermocystidia* sp. Larzac/C-f, GU232543.1;

857 *Rhinosporidium* sp. ex *Canis familiaris*, AY372365.1; *Rhinosporidium seeberi*, AF158369.1;

858 *Rhinosporidium cygnus*, AF399715.2; *Rhinosporidium seeberi*, AF118851.2; *Dermocystidium* sp.,  
859 U21336.1; *Amphibiocystidium ranae* 2-04, AY692319.1; *Amphibiocystidium ranae*, AY550245.1;  
860 *Amphibiocystidium* sp. C107, EU650666.1; *Dermocystidium* sp. CM-2002, AF533950.1;  
861 *Dermocystidium salmonis*, U21337.1; *Amphibiocystidium* sp. *viridescens* LA1, EF493030.1;  
862 *Amphibiocystidium* sp. *viridescens* MA1, EF493028.1; *Amphibiocystidium* sp. *viridescens* MA3,  
863 EF493029.1; *Amphibiocystidium penneri*, AY772000.1; *Amphibiocystidium penneri*, AY772001.1;  
864 *Dermocystidium percae* 35, AF533948.1; *Dermocystidium percae* 33, AF533946.1;  
865 *Dermocystidium percae* 6, AF533944.1; *Dermocystidium percae* 1, AF533941.1; *Dermocystidium*  
866 *percae* 5, AF533943.1; *Dermocystidium percae* 34, AF533947.1; *Dermocystidium percae* 9,  
867 AF533945.1; *Dermocystidium percae* 4, AF533942.1; *Dermocystidium percae* 52, AF533949.1;  
868 Uncultured eukaryote, AB275066.1.  
869  
870