



THE UNIVERSITY *of* EDINBURGH

Edinburgh Research Explorer

Whole body cardiovascular magnetic resonance imaging to stratify symptomatic and asymptomatic atherosclerotic burden in patients with isolated cardiovascular disease

Citation for published version:

Weir-McCall, JR, Duce, SL, Gandy, SJ, Matthew, SZ, Martin, P, Cassidy, DB, McCormick, L, Belch, JJF, Struthers, AD, Colhoun, HM & Houston, JG 2016, 'Whole body cardiovascular magnetic resonance imaging to stratify symptomatic and asymptomatic atherosclerotic burden in patients with isolated cardiovascular disease', *BMC medical imaging*, vol. 16, no. 1. <https://doi.org/10.1186/s12880-016-0121-4>

Digital Object Identifier (DOI):

[10.1186/s12880-016-0121-4](https://doi.org/10.1186/s12880-016-0121-4)

Link:

[Link to publication record in Edinburgh Research Explorer](#)

Document Version:

Publisher's PDF, also known as Version of record

Published In:

BMC medical imaging

Publisher Rights Statement:

This article is distributed under the terms of the Creative Commons Attribution 4.0 International License (<http://creativecommons.org/licenses/by/4.0/>), which permits unrestricted use, distribution, and reproduction in any medium, provided you give appropriate credit to the original author(s) and the source, provide a link to the Creative Commons license, and indicate if changes were made. The Creative Commons Public Domain Dedication waiver (<http://creativecommons.org/publicdomain/zero/1.0/>) applies to the data made available in this article, unless otherwise stated.

General rights

Copyright for the publications made accessible via the Edinburgh Research Explorer is retained by the author(s) and / or other copyright owners and it is a condition of accessing these publications that users recognise and abide by the legal requirements associated with these rights.

Take down policy

The University of Edinburgh has made every reasonable effort to ensure that Edinburgh Research Explorer content complies with UK legislation. If you believe that the public display of this file breaches copyright please contact openaccess@ed.ac.uk providing details, and we will remove access to the work immediately and investigate your claim.



RESEARCH ARTICLE

Open Access



Whole body cardiovascular magnetic resonance imaging to stratify symptomatic and asymptomatic atherosclerotic burden in patients with isolated cardiovascular disease

Jonathan R. Weir-McCall^{1,2,5*}, Suzanne L. Duce¹, Stephen J. Gandy^{2,3}, Shona Z. Matthew¹, Patricia Martin², Deirdre B. Cassidy¹, Lynne McCormick¹, Jill J. F. Belch¹, Allan D. Struthers¹, Helen M. Colhoun⁴ and J. Graeme Houston^{1,2}

Abstract

Background: The aim of this study was to use whole body cardiovascular magnetic resonance imaging (WB CMR) to assess the heart and arterial network in a single examination, so as to describe the burden of atherosclerosis and subclinical disease in participants with symptomatic single site vascular disease.

Methods: 64 patients with a history of symptomatic single site vascular disease (38 coronary artery disease (CAD), 9 cerebrovascular disease, 17 peripheral arterial disease (PAD)) underwent whole body angiogram and cardiac MR in a 3 T scanner. The arterial tree was subdivided into 31 segments and each scored according to the degree of stenosis. From this a standardised atheroma score (SAS) was calculated. Cine and late gadolinium enhancement images of the left ventricle were obtained.

Results: Asymptomatic atherosclerotic disease with greater than 50 % stenosis in arteries other than that responsible for their presenting complaint was detected in 37 % of CAD, 33 % of cerebrovascular and 47 % of PAD patients. Unrecognised myocardial infarcts were observed in 29 % of PAD patients. SAS was significantly higher in PAD patients 24 (17.5-30.5) compared to CAD 4 (2-11.25) or cerebrovascular disease patients 6 (2-10) (ANCOVA $p < 0.001$). Standardised atheroma score positively correlated with age (β 0.36 $p = 0.002$), smoking status (β 0.34 $p = 0.002$), and LV mass (β -0.61 $p = 0.001$) on multiple linear regression.

Conclusion: WB CMR is an effective method for the stratification of cardiovascular disease. The high prevalence of asymptomatic arterial disease, and silent myocardial infarctions, particularly in the peripheral arterial disease group, demonstrates the importance of a systematic approach to the assessment of cardiovascular disease.

Keywords: Whole body magnetic resonance angiography, Atherosclerosis, Coronary artery disease, Peripheral arterial disease, Cerebrovascular disease, Atheroma burden

* Correspondence: j.weirmccall@dundee.ac.uk

Jonathan R. Weir-McCall and Suzanne L. Duce are joint first authors.

¹Division of Cardiovascular and Diabetes Medicine, Medical Research Institute, University of Dundee, DD1 9SY, UK

²NHS Tayside Clinical Radiology, Ninewells Hospital, Dundee DD1 9SY, UK

Full list of author information is available at the end of the article



Background

Atherosclerosis with subsequent plaque formation is the underlying pathophysiological process in the leading causes of morbidity and mortality in the western world [1]. The widely distributed nature of atherosclerosis across the body has been appreciated for decades [2], however routine stratification or quantification of whole body disease burden is not routinely performed. Multimodal imaging studies of patients presenting with coronary artery disease [3, 4], cerebrovascular disease [5, 6] and peripheral arterial disease [7–9], have shown a high prevalence of atherosclerotic disease in other sites in addition to the presenting disease. Multimodal studies by their nature involved multiple examinations and typically require visits to different healthcare departments. An alternative option is whole body cardiovascular magnetic resonance imaging (WB CMVR), which can assess the heart and arterial network in a single examination, has the advantages of being non-invasive and avoids ionising radiation.

WB CMVR comprises of a suite of cardiac magnetic resonance (CMR) and whole body MR angiography (WB-MRA) sequences, allowing the systemic assessment of whole body atheroma burden, with cardiac structure, function and the detection of myocardial scarring, in a single imaging session. Global atheroma burden has been shown to correlate well with traditional cardiac risk factors, the prevalence of coronary artery disease and future major adverse cardiovascular events [10–13]. Previous studies have assessed the ability of WB-MRA to assess extra-site disease in coronary arterial disease, peripheral arterial disease and vasculitis [14–16]. However a direct comparison of extra-site disease and atheroma burden between cardiovascular disease groups has not been previously conducted. The aim of the study was therefore to determine the yield of WB CMVR in detecting asymptomatic cardiovascular disease, at sites other than at the clinically apparent location in different patient cohorts, and to compare atheroma burden between the groups.

Methods

Ethics

The protocols were reviewed and approved by the East of Scotland Research Ethics Committee and was conducted in accordance with the Declaration of Helsinki. All volunteers gave written informed consent to participate in this study.

Participants

Patients with isolated coronary, cerebrovascular or peripheral vascular disease were identified from existing clinical databases and from local cardiology, stroke, and vascular clinics. Sixty-four participants with a prior diagnosis of single territory vascular disease attended MRI

appointments between March 2009 and December 2012. The subjects were categorised based on their history of cardiovascular disease; their demographics are summarised in Table 1. Group 1 contained those with clinical evidence of coronary artery disease ($n = 38$). Group 2 contained those who had had a cerebrovascular event ($n = 9$). Group 3 contained those with clinical evidence of peripheral arterial disease ($n = 17$).

Coronary arterial disease (Group 1) included non-fatal acute myocardial infarction, hospitalised acute coronary syndrome, resuscitated cardiac arrest (not attributed to a non CAD causes), coronary artery bypass graft (CABG) or any other coronary revascularisation procedure. Cerebrovascular disease (Group 2) inclusion criteria were non-fatal strokes or transient ischemic attacks (TIA) confirmed by a specialist stroke physician. Peripheral arterial disease (Group 3) inclusion criteria was ankle-brachial pressure index (ABPI) <0.9 with intermittent claudication, walking distance of not more than 200 yards, or abnormal toe systolic pressure. Volunteers were excluded if they had a clinical history of arterial disease at any site other than their primary diagnosis location. Other exclusion criteria included the possibility of metallic implants, history of claustrophobia, pregnancy, renal replacement therapy, end stage renal disease, therapy for any chronic inflammatory disease, atrial fibrillation or malignancy.

Table 1 Demographics and clinical characteristics in the study population

	Group 1 CAD	Group 2 CVD	Group 3 PAD
Number	38	9	17
Male [%]	31 (81.6)	4 (44.4)	13 (76.5)
Age [years]	66.0 ± 8	61.2 ± 8	68.7 ± 10
Weight [kg]	87.2 ± 13	77.4 ± 12	89.7 ± 28
Height [m]	1.69 ± 0.1	1.64 ± 0.1	1.7 ± 0.1
BMI [kg/m^2]	30.6 ± 4	28.7 ± 2	28.8 ± 4
Systolic BP [mmHg]	135 ± 15	132 ± 12	137 ± 14
Diastolic BP [mmHg]	76 ± 9	74 ± 8	78 ± 8
Hypertension	32 (84.2)	6 (66.7)	13 (76.5)
Antiplatelet	34 (89)	9 (100)	15 (88)
Antihypertensive	37 (97)	8 (89)	14 (82)
Statin prescription	30 (79)	8 (89)	16 (94)
Type 2 Diabetes	19 (50)	5 (55.6)	6 (35.3)
Non-Smokers	16 (42)	1 (11)	1 (6)
Former-Smokers	20 (53)	8 (89)	11 (65)
Smokers	2 (5)	0 (0)	5 (29)

Values expressed as Mean \pm SD, or N (%)

BMI body mass index, BP blood pressure, CAD coronary artery disease, CVD cerebrovascular disease, PAD peripheral arterial disease

Magnetic resonance imaging

Images were acquired on a 32 RF receiver channel, 3 Tesla MRI scanner (Magnetom Trio, Siemens, Erlangen, Germany) equipped with high-performance gradient system and electrocardiograph (ECG)-gating. For whole body coverage, a combination of six RF coils were used: head matrix (12 elements); neck matrix (4 elements); spine matrix (up to 24 elements); two body matrix (6 elements each); and peripheral angiography phased array RF surface coils (16 elements). Subjects were placed head first into the magnet bore and were examined in the supine position. Total scan time was of the order of 45 min.

Whole body magnetic resonance angiography protocol

For localisation, four low-resolution images were acquired from head to foot using gradient echo fast low angle shot (FLASH) sequences with 500 mm field of view (FOV). Whole body magnetic resonance angiography (WB-MRA) images involved the acquisition of 4 overlapping 3D data sets using a coronal spoiled FLASH (fast low angle shot) sequence (see Table 2 for acquisition parameters). Four anatomically distinct stations with field of view of 500 mm were: head and thorax (station 1), thorax and abdomen (station 2), abdomen and upper legs (stations 3) and lower legs (station 4). These were positioned with an overlap of at least 75 mm between each field of view. Anatomical paired images were acquired pre- and post-contrast. A standard dose of 25 ml gadoterate meglumine contrast agent (Dotarem, Guerbet, Villepinte, France) was administered by intravenous injection in the antecubital fossa in 2 separate boluses (10 ml and 15 ml respectively) using a Spectris Solaris power injector (MedRad, Pittsburgh, USA) at a rate of 1.5 ml/sec, each followed by a 20 ml bolus of saline. For station 1 and 4 imaging, post-contrast images were acquired after an injection of 10 ml of 0.5 mmol/ml gadoterate meglumine contrast agent. Station 1 image acquisition commenced when the bolus of contrast agent arrived at the top of the aortic arch in the '2D Care Bolus' images (Siemens, Erlangen, Germany). Station 4 image acquisition followed immediately after this, with three consecutive volumes of station 4 acquired

to ensure that peak arterial enhancement was caught. There was a delay before stations 2 and 3 image acquisition of at least 10 min to allow contrast washout and minimise venous contamination during the second injection and image acquisition [17]. Post-contrast images were acquired after an injection of 15 ml of 0.5 mmol/ml gadoterate meglumine contrast agent, again followed by a 20 ml saline bolus. Acquisition commenced once the contrast agent bolus was seen in the descending aorta in the coronal 2D Care Bolus image. Station 3 imaging commenced immediately after the completion of the acquisition of station 2.

Cardiac magnetic resonance (CMR) protocols

Cardiac magnetic resonance (CMR) imaging utilised a spine matrix and six-element body array matrix RF coils. Left ventricular assessment involved the acquisition of short axis, multi-slice 2D images from the atrio-ventricular ring to the apex using a CINE TrueFISP sequence with retrospective ECG-gating, with repeated end-expiratory breath-holds (Table 2). The slice thickness was 6 mm and inter-slice gap was 4 mm. Ten minutes after the injection of the first dose of contrast agent, the ECG-gated, breath-hold, end-diastole, short-axis, multi-slice late gadolinium enhanced (LGE) CMR images were acquired using a 2D phase sensitive inversion recovery (PSIR) sequence (Table 2).

WB-MRA image analysis

Researchers were blind to the participants' clinical history during image analysis. The 3D WB-MRA datasets were viewed offline as source images using both multi-planar reconstruction (MPR) and maximum intensity projections (MIP) (Carestream PACS Client Suite Version 10.1 sp1, Rochester, NY, USA) by a radiologist with experience of reporting over 400 whole body magnetic resonance angiograms. Based on previous pilot work, the arterial network was divided into 31 vessel segments extending from the internal and external carotid arteries to the trifurcation vessels of the lower limb (Fig. 1). Each arterial segment was scored according to maximal luminal stenosis within the vessel lumen. Categorical MRA scores from 0-4 were

Table 2 Imaging parameters for MRI sequences used for the combined CMR and WB-MRA protocol

	Location	Sequence	Plane	TR (ms)	TE (ms)	Flip Angle (°)	Pixel size (mm)	Slice thickness (mm)
WB-MRA	Station 1	FLASH	Coronal	2.68	1	19	1.1x1	1.1
WB-MRA	Station 2	FLASH	Coronal	2.6	0.96	16	1.3x1.1	1.3
WB-MRA	Station 3	FLASH	Coronal	3.47	1.21	37	1.5x1	1.4
WB-MRA	Station 4	FLASH	Coronal	2.61	0.96	22	1.2x1.1	1
LVA	Heart LV	TrueFISP	Short axis	3.40	1.48	50-60	1.9x1.4	6
LGE-CMR	Heart LV	PSIR	Short axis	846.4/5.21	1.99	20	1.9x1.4	6

WB-MRA whole body magnetic resonance angiography, LVA left ventricular analysis, LGE-CMR Late gadolinium enhanced cardiac magnetic resonance images, TR repetition time, TE echo time

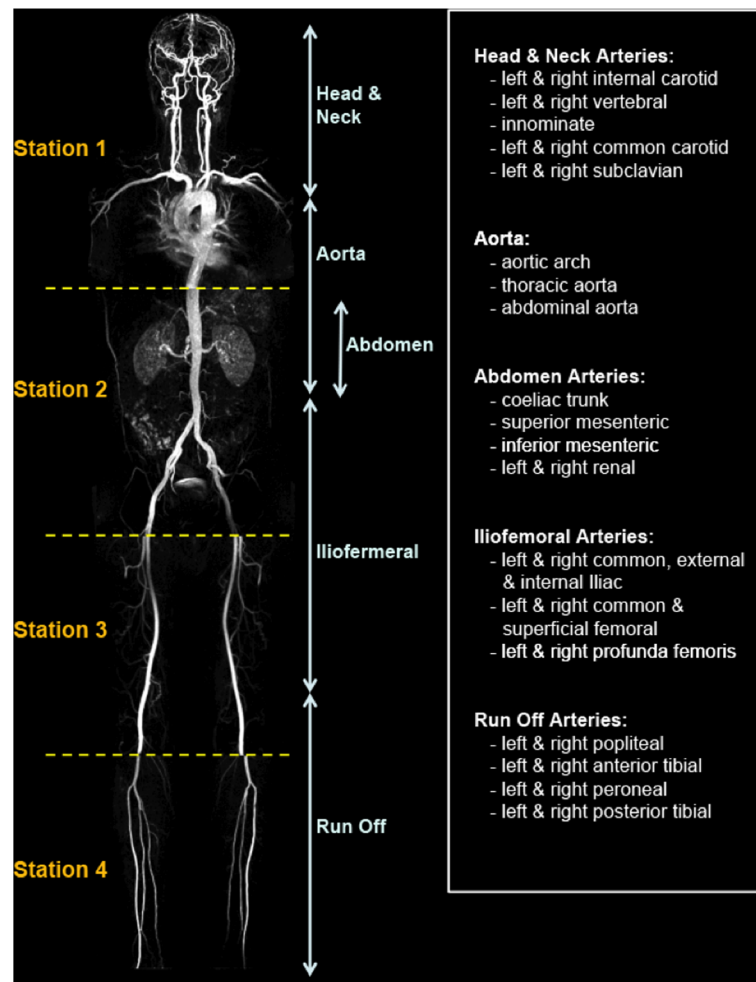

Fig. 1 Whole body magnetic resonance angiogram showing the acquisition stations 1 to 4 (left of image) and the 5 arterial territories (right of image). The 31 vessel segments are listed (far right box)

allocated to each vessel segment, where 0 = healthy segment with no stenosis, 1 = <50 % stenosis, 2 = 51-70 % stenosis, 3 = 71-99 % stenosis, 4 = vessel occlusion. For each participant, the 'standardised atheroma score' (SAS) was calculated using equation [1] where n is the number of diagnostic segments [18].

$$SAS = \left[\left(\frac{\sum MRA \text{ scores}}{n} \right) \div 4 \right] \times 100 \quad (1)$$

The 31 vessel segments were subdivided into 5 anatomical territories: (i) the head and neck arteries, (ii) the aorta, (iii) the abdominal arteries, (iv) the ilio-femoral arteries and (v) the run off arteries in the lower limbs (Fig. 1). Regional standardised atheroma scores were calculated for each anatomical territory. For each patient the individual vessel segments that had MRA scores of 3 or 4 were noted, with the number of vessels with stenosis greater than 70 % being counted and their location

recorded, as luminal narrowing of greater than 70 % is considered clinically significant. In addition a moderate stenosis assessment recorded the number and location of vessel segments that had MRA scores equal to 2 (50-70 % stenosis), in a similar manner to that of the severe stenosis assessment.

(ii) CMR image analysis

Left ventricular analysis images were analysed offline using Argus software (Siemens, Erlangen, Germany) by two experienced CMR researchers. The manual 3D digital segmentation involved tracing endocardial and epicardial contours on the short-axis left ventricle images at end-diastolic and end-systolic phases of the cardiac cycle. Papillary muscles were treated as part of the blood pool volume unless they were indistinguishable from the myocardial wall, and then they were assigned as left ventricle muscle. The left ventricular mass (LVM), stroke volume (SV), ejection fraction (EF), end-diastolic

(EDV) and end-systolic volumes (ESV) were determined using an algorithm based on the Simpson rule [19]. Results were normalised to body surface area. Left ventricular hypertrophy was defined as an indexed LVM above the normal range for sex [19]. Late gadolinium enhanced images of the left ventricle were inspected for evidence of myocardial signal enhancement using a Carestream PACS workstation (Rochester, NY, USA). The location was recorded according to the AHA 17 segment model [20]. Delayed enhancement was defined as <50 % or >50 % wall thickness according to the maximum depth of delayed enhancement in any segment.

Statistical methods

Descriptive statistics were used for the analysis of the demographic and clinical features of the cohorts with data expressed as mean \pm standard deviation (sd) for normally distributed data, and median (interquartile range) for non-normal distributed data. Normality tests were performed; if the test failed, where possible standard transformations such as square root, reciprocal or logarithmic transforms were used to generate a Gaussian distribution. To test the null hypothesis to determine if samples originated from the same distribution, one-way analysis of variance (ANOVA) with the Bonferroni post hoc adjustment was used for the parametric data, and Kruskal–Wallis ANOVA by ranks was used for the non-parametric data. ANCOVA was performed to confirm differences between the groups with the WB-SAS as the dependant variable. MANCOVA was used to determine the relations of the LV metrics to the demographic data with the LV metrics entered as the dependant variables. Pearson correlation coefficients between WB-SAS, LVA and population demographic metrics were reported. All variables with a *p*-value <0.3 on univariate analysis were entered into a multivariate regression analysis with the WB-SAS as the dependent variable and the remainder as independent variables. All data were analysed using SPSS statistical package (version 21.0, SPSS Inc. Chicago, Illinois). Significance was assumed when *p* < 0.05. A local statistician provided statistical support.

Results

CMR and whole body MRA images were acquired from 64 participants (75 % male, age 66.1 ± 8.5) with single site cardiovascular disease. There were no statistically significant differences in the demographic metrics between each of the diseased groups (Table 1), except for smoking status with significantly more people in the PAD group being current smokers than in either the CAD or cerebrovascular groups.

In the WB-MRA analysis, 1978 of the 1984 vessel segments (99.7 %) were interpretable. 6 segments in 4 of the 64 examinations were rated as 'non-diagnostic' due to movement artefact or incomplete vessel visualisation.

619 (31.3 %) of the 1978 arterial segments had evidence of luminal narrowing: 453 (22.9 %) had stenosis below 50 %, 61 (3.1 %) had stenosis between 50–70 %, 63 (3.2 %) had stenosis between 70–90 %, and 42 (2.1 %) had complete occlusion.

The PAD group had the highest whole body standardised atheroma score (WB-SAS) of 24.8 ± 9.9 and the CAD group had the lowest WB-SAS of 7.0 ± 6.2 . The WB-SAS of the PAD patients was statistically significantly higher than those of either the CAD or cerebrovascular disease patients (ANOVA test: $P \leq 0.001$). Differences between the groups persisted on ANCOVA ($F = 15.18$, $p < 0.001$), accounting for age, gender, smoking status, blood pressure, BMI and statin prescription. There was no significant difference in the WB-SAS between the CAD and cerebrovascular disease groups. Across all 5 anatomical territories, the PAD subjects' regional SAS were consistently higher compared to either the CAD or cerebrovascular groups' scores (Table 3). There were no statistically significant differences between any of the regional SAS of CAD and cerebrovascular group. On univariate analysis, there were positive correlations of SAS with age ($r = 0.37$ $P = 0.002$), smoking status ($r = 0.397$ $P = 0.002$), LV ejection fraction ($r = -0.26$ $P = 0.034$) and LV mass ($r = -0.42$ $P = 0.001$) and a trend towards an association with diastolic blood pressure ($r = -0.23$ $P = 0.052$) (Table 4). On multivariate analysis, age (β 0.36 $p = 0.002$), smoking status (β 0.34 $p = 0.002$), and LV mass (β -0.61 $p = 0.001$) continued to demonstrate a significant association with WB-SAS.

For each patient, the extent of stenosis was further investigated by counting the number of vessel segments that had either (a) severe stenosis with MRA score of 3 or 4 (associated with luminal narrowing of greater than 70 %) or (b) moderate stenosis with MRA score of 2 (associated with luminal narrowing of between 50 and 70 %). The results are summarised in Table 5. 100 % of PAD patients have severe stenosis detectable in at least one arterial vessel, with the ilio-femoral arteries being most affected. A third of the CAD patients had severe stenosis present in their MRA images, with the run off arteries most commonly affected (18.4 % of patients), while severe arterial stenosis was detected in only 22 % of the cerebrovascular patients. With luminal narrowing of greater than 70 % considered clinically significant, this analysis is useful for screening patients and highlighting those who require follow-up investigations.

The left ventricular assessment (Table 3) revealed that the PAD group have the largest mean left ventricular mass (LVM), end-diastolic (EDV), end-systolic volume (ESV), cardiac ejection fraction (EF) and stroke volume (SV), and these differences reached statistical significance for the LVM, EDV and SV values (ANOVA $P \leq 0.007$). These differences persisted on MANCOVA ($F = 8.87$, $p = 0.001$ for

Table 3 Whole body cardiovascular magnetic resonance imaging (WB CMR) data for each group including magnetic resonance angiography (MRA) scores, standardised stenosis scores (SAS), left ventricular analysis (LVA) and left ventricular late gadolinium enhancement (LGE) results

	Group 1 CAD	Group 2 CVD	Group 3 PAD
WB-SAS	4 (2–11.25)	6 (2–10)	24 (17.5–30.5)
Head/Neck-SAS	2.8 (0–5.6)	8.3 (1.4–9.7)	19.4 (9.7–25)
Aorta-SAS	8.3 (0–16.7)	8.3 (8.3–12.5)	8.3 (8.3–16.7)
Abdomen-SAS	8.3 (0–10)	0 (0–5)	20 (5–27.5)
Ilio-Femoral-SAS	6.25 (0–20.8)	4.2 (2.1–14.6)	37.5 (27.1–52.1)
Run Off-SAS	0 (0–10.2)	0 (0–18.7)	31.3 (11–48.5)
LVM (g/m ²)	59.1 (54.1–64.5)	53.4 (47.4–71.1)	105.7 (67.8–124.5)
EDV (ml/m ²)	74.7 ± 18.8	72.4 ± 15.2	104.1 ± 34.9
ESV (ml/m ²)	25.3 (18.3–29.7)	22.4 (17.8–35.8)	33.8 (22.8–42.8)
EF (%)	64.5 ± 9.8	64.7 ± 13.4	66.4 ± 11.8
SV (ml/m ²)	46.8 (40.4–52)	46 (40.2–52.7)	73.7 (39.4–92.7)
LGE	16 (42.1 %)	0 (0 %)	5 (29.4 %)

Values expressed as Mean ± SD, Median (Interquartile range) or N (%)

CAD coronary artery disease, CVD cerebrovascular disease, PAD peripheral arterial disease, SAS standardised atheroma score, WB whole body, LVM indexed left ventricular mass, EDV indexed end diastolic volume, ESV indexed end systolic volume, EF ejection fraction, SV indexed stroke volume, LGE Late gadolinium enhancement

LVM, $F = 3.27$, $p = 0.047$ for EDV and $F = 4.43$, $p = 0.018$ for LVM). The differences between the CAD and cerebrovascular disease cohorts were relatively small and did not reach statistical significance. Left ventricular hypertrophy was detected in 16 % of the study population, while impaired left ventricular systolic function was present in 13 %.

Late gadolinium enhancement (LGE) was observed in 21 (32.8 %) of the 64 subjects. All subjects with LGE had

scarring in a subendocardial location with a territorial distribution typical of an ischaemic aetiology. The majority of the enhancement occurred in the CAD group, with 16 (42.1 %) CAD participants displaying evidence of myocardial scarring, affecting a total of 91 AHA segments. No myocardial LGE was observed in the cerebrovascular disease group images. Five (29.4 %) of the PAD group had evidence of unrecognised myocardial infarction (UMI), affecting a total of 21 AHA segments (See Figure 2). UMIs tended to occur in the inferior wall with 9/21 UMIs occurring in the inferior segments, with the second most common location being the inferoseptal segment with 4/21 UMIs occurring in this region. Recognised MIs demonstrated no territorial predominance. UMIs were smaller, involving an average of 4.2 AHA segments, compared with 6.1 AHA segments in the recognised MI group. 40 % of UMIs involved less than 50 % of the myocardial thickness in the affected segments while the remaining 60 % involved greater than 50 % of the myocardial thickness. In comparison, 73 % of recognised MIs involved >50 % of the myocardial thickness. No correlation was observed between WB-SAS and either the presence or the severity of the late gadolinium myocardial enhancement.

Table 4 Correlation of whole body standardised atheroma score with demographic and left ventricular parameters

	Pearson correlation	P-value
Age	0.461	<0.001
Gender	-0.19	0.091
Systolic BP	0.19	0.095
Diastolic BP	-0.23	0.052
BMI	-0.22	0.06
Hypertension	0.13	0.18
History of Smoking	0.4	0.002
T2DM	0.05	0.37
Statins	0.008	0.48
Left ventricular metrics		
LV End diastolic volume	0.11	0.22
LV End systolic volume	0.17	0.11
LV stroke volume	-0.18	0.11
Ejection fraction	-0.26	0.03
LV mass	-0.42	0.001

Discussion

We have shown that whole body cardiovascular MRI is a feasible solution to stratify the extent of atherosclerosis in arteries and the extent of cardiac dysfunction and myocardial scarring in a 45-min exam. This is also the first study to show a positive correlation between the

Table 5 The percentage of patients in each group that have at least one vessel segments with (a) severe stenosis (MRA score = 3 or 4) and (b) moderate stenosis (MRA score = 2) for the different anatomical territories. The bracketed number is the total number of vessel segments with the relevant degree of stenosis

Anatomical Territories	(a) Severe stenosis			(b) Moderate stenosis		
	Group 1	Group 2	Group 3	Group 1	Group 2	Group 3
	CAD	CVD	PAD	CAD	CVD	PAD
Whole body (%)	34.2 (26)	22.2 (6)	100 (73)	37 (21)	56 (6)	88 (34)
Head/Neck (%)	5.3 (4)	0 (0)	29.4 (8)	11 (4)	33 (3)	29 (7)
Aorta (%)	0 (0)	0 (0)	5.9 (1)	3 (1)	0 (0)	6 (1)
Abdomen (%)	7.9 (4)	11.1 (1)	52.9 (11)	18 (7)	0 (0)	12 (2)
Ilio-Femoral (%)	10.5 (6)	0 (0)	76 (28)	8 (5)	11 (1)	59 (15)
Run off (%)	18.4 (12)	22.2 (5)	58.8 (25)	8 (4)	22 (2)	41 (9)

CAD coronary artery disease, CVD cerebrovascular disease, PAD peripheral arterial disease

whole body atherosclerotic stenotic burden and left ventricular mass.

Stratified medicine has become a topic of increasing importance [21, 22]. This is as important in cardiovascular disease as it is in cancer, and requires accurate definition and quantification of disease. This is especially important given findings that polyvascular disease is

associated with significantly higher rates for major adverse cardiovascular events than in single site vascular disease [23]. In our study we have demonstrated the ability of WB-MRA to stratify and quantify atherosclerotic burden throughout the body. Significant undetected arterial stenoses were found to be present in multiple sites in all disease groups. We found a 37 % prevalence

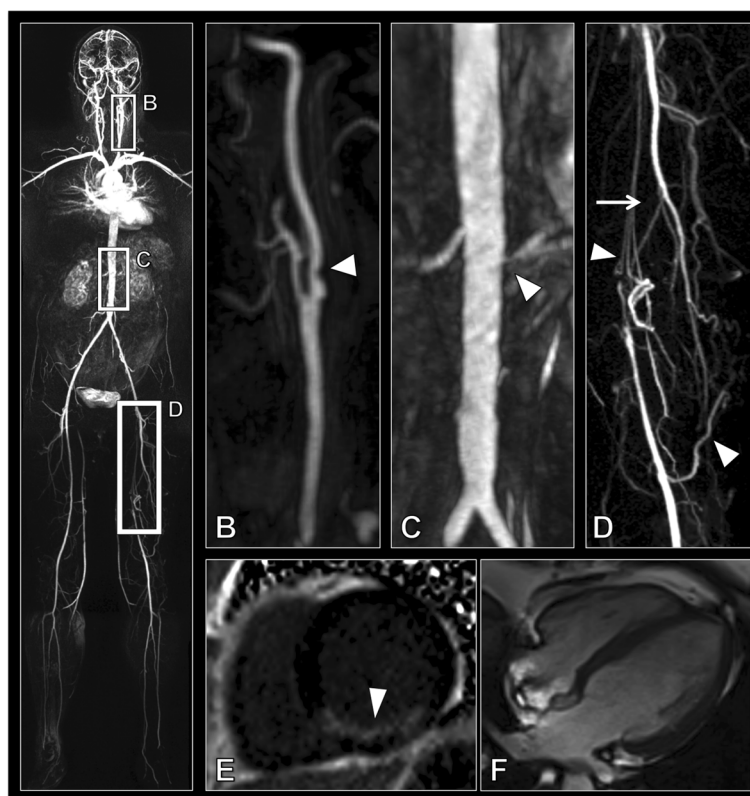

Fig. 2 **a** Whole body angiogram of a peripheral arterial disease patient. **b** Sagittal MIP (maximum intensity projection) of the bifurcation of the left carotid artery showing >50 % stenosis of the internal carotid artery (arrow head). **c** Coronal MIP of the renal arteries showing a normal right renal artery but a >70 % stenosis of the left renal artery (arrow head). **d** Coronal MIP showing a long segment occlusion of the left superficial femoral artery (arrow) with extensive collateral formation (arrow heads) with reformation distally. **e** Short axis late gadolinium enhancement showing a large unrecognised myocardial infarct (arrow head). **f** 4 chamber view of the heart showing normal dimensions of the ventricles

of extra-coronary arterial disease in CAD. This is lower than the 50 % reported in one study although this latter study did not exclude patients with known extra-coronary disease [16]. It is also lower than the 55 % reported in a more recent study [12], although this was performed at 1.5 T with a lower spatial resolution than obtained in the current study, thus the improved arterial definition may have led to a more accurate quantification of the degree of stenosis due to improved spatial resolution found at 3 T. We found that 33 % of cerebrovascular disease patients had significant disease outwith the head and neck. This is significantly lower than that reported by Paraskevas et al. [5], however their study only looked at patients with known unilateral internal carotid artery occlusion which is at the extreme end of the carotid disease spectrum, while our study used prior cerebrovascular events as inclusion criteria. Our PAD cohort demonstrated significant disease above the level of the abdominal aortic bifurcation in 47 % which is slightly higher than that previously reported on WB-MRA [15].

The standardised atheroma score was significantly higher in the peripheral arterial disease group than either the cerebrovascular or the coronary arterial disease group. Previous epidemiological studies have shown that patients with PAD have a 33 % higher composite risk of CV death, myocardial infarction, stroke, or hospitalisation for atherothrombotic event(s) than either cerebrovascular or coronary arterial disease groups [24]. As well as the intrinsic risk of arterial stenosis, part of the causative mechanism may be the effect the atherosclerotic burden has on the heart. We have shown for the first time the association between whole body arterial atheroma burden and left ventricular mass, which is known to be strongly associated with future cardiovascular events [25]. This may be due to the stiffening nature of the atherosclerosis on the arteries, as total atheroma burden has been shown to correlate with arterial stiffness, [26] which in turn is associated with left ventricular hypertrophy [27]. Given that both left ventricular mass and atheroma burden are associated with increased future risk of cardiac events, further work is required to extricate the interaction between these measures, to ascertain whether these need to be targeted individually, or whether there is a single linking aetiology which can be targeted.

Unrecognised myocardial infarctions are present in 29.4 % of patients with peripheral arterial disease. The rate in peripheral arterial disease patients is significantly higher than the 6 % reported in a previous PAD population using ECG and echocardiography during pre-operative work-up [28], or the 14 % reported in a series of patients undergoing pre-operative coronary angiography screening [29]. However ECG has been shown to only detect 6-29 % of unrecognised myocardial infarcts revealed on late

gadolinium enhancement [30, 31]. Our observed incidence is closer to that expected from a previous study looking at whole body cardiovascular MR in a population cohort study which showed rates of unrecognised myocardial infarction in 19.7 % of 70 year olds and 30 % in 75 year olds [30, 32]. That the prevalence in the PAD population was on par with a 75 year old cohort despite having a mean age of 68 is in keeping with the higher prevalence of risks factors in our population, although a recent study has called into question the link between unrecognised myocardial infarctions and traditional risk factors [33]. None of the patients with cerebrovascular disease had evidence of unrecognised myocardial infarcts. This is surprising given the results of previous studies showing unrecognised myocardial infarcts in 32 %-52 % of patients but may be due to the small numbers of this group in the current study.

Recognition of unrecognised myocardial infarction is important as these have the same prognostic implications as recognised myocardial infarcts [34]. Furthermore these patients respond well to both conventional secondary prevention medication and percutaneous coronary intervention [35-37].

It could be argued that since patients with clinically apparent cardiovascular disease in one site will result in patients being treated for atherosclerotic risk factors that further information about disease elsewhere is superfluous. However this ignores several factors. Despite our study showing comparable rates of statin prescriptions between the different groups, a previous population study has shown that community prescription of risk modifying agents is markedly different between disease groups, with fewer patients with PAD being prescribed statins and anti-platelet agents compared with stroke or coronary artery disease groups [38]. This suggests poor appreciation of the extensive disease present elsewhere in the body, indeed, in our study the PAD population had the most extensive extra-primary site disease. The second is the additional prognostic information this provides. Multisite disease is associated with a significantly raised risk of future major adverse cardiac and cerebrovascular events (MACCE) compared with single site disease, and had a greater detrimental effect on future prognosis than the presence of diabetes [23, 38]. While these studies have focused on symptomatic disease, the significance of asymptomatic disease is supported by recent studies showing increased risk of MACCE in patients with higher global atherosclerotic burden on whole body MR angiography [10, 11]. Thus patients with polyvascular disease may warrant more intensive management and follow-up as well as being ideal candidates for future novel therapeutic agents [24]. For those being referred for a clinical MRA of a specific vascular territory, extension of this to a whole body cardiovascular MR would be a logical step, and indeed the

added cost of extending a clinically indicated MRA to include the rest of the body is small when considered in relation to the high cost of the baseline exam, and in a peripheral arterial disease population has been shown to be cost effective due to its reductions in requirements for other imaging investigations (such as echocardiography and carotid Doppler) and alterations in patient management, although other cardiovascular disease cohorts have still to be assessed [39].

The limitations of the current study are: The study groups are unequal in size with a relatively small number of cerebrovascular patients and large number of coronary arterial disease. In addition the cerebrovascular group demonstrates a disproportionate number of females which could bias the results, however we demonstrated no significant correlation between SAS and sex, and accounting for sex using an analysis of covariance did not change the results. An intrinsic limitation of WB-MRA is its ability to only provide information on the prevalence of stenotic atherosclerosis, and will thus miss the earliest stages of the disease including vessel stiffening and remodelling. Additionally, while the prognostic effect of symptomatic multisite atherosclerosis is known, the effect of asymptomatic multisite disease still requires further work to elucidate.

Conclusion

WB CVMR is an effective method for the stratification of cardiovascular disease. The high prevalence of asymptomatic arterial disease, and silent myocardial infarctions, particularly in the peripheral arterial disease group, demonstrates the importance of a systematic approach to the assessment of cardiovascular disease.

Abbreviations

AHA: American Heart Association; CAD: coronary artery disease; CMR: cardiac magnetic resonance imaging; CVD: cerebrovascular disease; EDV: end diastolic volume; ESV: end systolic volume; LGE-CMR: late gadolinium enhanced cardiac magnetic resonance images; LVA: left ventricular analysis; LVH: left ventricular hypertrophy; LVM: left ventricular mass; MRA: magnetic resonance angiography; PAD: peripheral arterial disease; SAS: standardised atheroma score; SV: stroke volume; UMI: unrecognised myocardial infarct; WB-CVMR: whole body magnetic cardiovascular magnetic resonance; WB-MRA: whole body magnetic resonance angiography.

Competing interests

JWM has received monies from Guerbet for attending symposia, and for running educational meetings. HMC received monies from Pfizer for attending symposia, a speaker's bureau, as a member of staff and for consultancy. HMC has received research funds from Pfizer, Roche, Eli-Lilly, Boehringer Ingelheim (BI) and Astra Zeneca. HMC has shares in Roche. GH is director and Shareholder of Vascular Flow Technologies Ltd, and has received research funds from Guerbet.

Authors' contributions

JWM, SLD, HMC, JJF, ADS and GH conceived the study. JWM, SLD and SM analysed the MRI studies. JWM, SLD, DC analysed and interpreted the data. PM, SG and LM worked on the development of the MRI protocol. JWM and SLD drafted the manuscript. All authors revised the manuscript critically for important intellectual content, and read and approved the final manuscript.

Acknowledgements: Funding, disclosures

This is sub study of the multicentre SUMMIT study. SUMMIT receives support from the Innovative Medicines Initiative (IMI) Joint Undertaking under the grant agreement n° [115006], resources of which are composed of financial contribution from the European Union's Seventh Framework Programme (FP7/2007-2013) and EFPIA companies' in kind contribution. JRWM is supported by the Wellcome Trust through the Scottish Translational Medicine and Therapeutics Initiative (Grant no. WT 085664) in the form of a Clinical Research Fellowship. Neither groups had any role in: study design, the collection, analysis, and interpretation of data; in the writing of the manuscript; nor in the decision to submit the manuscript for publication.

Author details

¹Division of Cardiovascular and Diabetes Medicine, Medical Research Institute, University of Dundee, DD1 9SY, UK. ²NHS Tayside Clinical Radiology, Ninewells Hospital, Dundee DD1 9SY, UK. ³NHS Tayside Medical Physics, Ninewells Hospital, Dundee DD1 9SY, UK. ⁴Division of Population Health Sciences, Medical Research Institute, The Mackenzie Building, University of Dundee, DD2 4BF, UK. ⁵Division of Cardiovascular and Diabetic Medicine, Level 7, Ninewells Hospital, Dundee DD1 9SY, UK.

Received: 22 November 2014 Accepted: 16 February 2016

Published online: 29 February 2016

References

- Rosamond W, Flegal K, Furie K, Go A, Greenlund K, Haase N, Hailpern SM, Ho M, Howard V, Kissela B, Kissela B, Kittner S, Lloyd-Jones D, McDermott M, Meigs J, Moy C, Nichol G, O'Donnell C, Roger V, Sorlie P, Steinberger J, Thom T, Wilson M, Hong Y. Heart disease and stroke statistics—2008 update: a report from the American Heart Association Statistics Committee and Stroke Statistics Subcommittee. *Circulation*. 2008;117:e25–146.
- Mitchell JR, Schwartz CJ. Relationship between arterial disease in different sites. A study of the aorta and coronary, carotid, and iliac arteries. *Br Med J*. 1962;1:1293–301.
- Rigatelli G. Aortoiliac angiography during coronary artery angiography detects significant occult aortoiliac and renal artery atherosclerosis in patients with coronary atherosclerosis. *Int J Cardiovasc Imaging*. 2004;20:299–303.
- Newman AB, Shemanski L, Manolio TA, Cushman M, Mittelmark M, Polak JF, Powe NR, Siscovick D. Ankle-arm index as a predictor of cardiovascular disease and mortality in the Cardiovascular Health Study. The Cardiovascular Health Study Group. *Arterioscler Thromb Vasc Biol*. 1999;19:538–45.
- Paraskevas KI, Mikhailidis DP, Liapis CD. Internal carotid artery occlusion: association with atherosclerotic disease in other arterial beds and vascular risk factors. *Angiology*. 2007;58:329–35.
- Kawarada O, Yokoi Y, Morioka N, Nakata S, Higashius S, Mori T, Iwahashi M, Hatada A. Carotid stenosis and peripheral artery disease in Japanese patients with coronary artery disease undergoing coronary artery bypass grafting. *Circ J*. 2003;67:1003–6.
- Wachtell K, Ibsen H, Olsen MH, Laybourn C, Christoffersen JK, Nørgaard H, Manton M, Lund JO. Prevalence of renal artery stenosis in patients with peripheral vascular disease and hypertension. *J Hum Hypertens*. 1996;10:83–5.
- Alexandrova NA, Gibson WC, Norris JW, Maggiano R. Carotid artery stenosis in peripheral vascular disease. *J Vasc Surg*. 1996;23:645–9.
- Von Kemp K, van den Brande P, Peterson T, Waegeneers S, Scheerlinck T, Danau W, van Tussenbroek F, Debing E, Staelens I. Screening for concomitant diseases in peripheral vascular patients. Results of a systematic approach. *Int Angiol*. 1997;16:114–22.
- Bamberg F, Parhofer KG, Lochner E, Marcus RP, Theisen D, Findeisen HM, Hoffmann U, Schönberg SO, Schlett CL, Reiser MF, Weckbach S. Diabetes mellitus: long-term prognostic value of whole-body MR imaging for the occurrence of cardiac and cerebrovascular events. *Radiology*. 2013;269:730–7.
- Lundberg C, Johansson L, Barbier CE, Lind L, Ahlström H, Hansen T. Total atherosclerotic burden by whole body magnetic resonance angiography predicts major adverse cardiovascular events. *Atherosclerosis*. 2013;228:148–52.
- Lehrke S, Egenlauf B, Steen H, Lossnitzer D, Korosoglou G, Merten C, Ivandic BT, Giannitsis E, Katus H a. Prediction of coronary artery disease by a systemic atherosclerosis score index derived from whole-body MR angiography. *J Cardiovasc Magn Reson*. 2009;11:36.
- Hansen T, Ahlström H, Wikström J, Lind L, Johansson L. A total atherosclerotic score for whole-body MRA and its relation to traditional cardiovascular risk factors. *Eur Radiol*. 2008;18:1174–80.

14. Lin J, Chen B, Wang J-H, Zeng M-S, Wang Y-X. Whole-body three-dimensional contrast-enhanced magnetic resonance (MR) angiography with parallel imaging techniques on a multichannel MR system for the detection of various systemic arterial diseases. *Heart Vessels*. 2006;21:395–8.
15. Goyen M, Herborn CU, Kröger K, Ruehm SG, Debatin JF. Total-body 3D magnetic resonance angiography influences the management of patients with peripheral arterial occlusive disease. *Eur Radiol*. 2006;16:685–91.
16. Ladd SC, Debatin JF, Stang A, Bromen K, Moebus S, Nuefer M, Gizewski E, Wanke I, Doerfler A, Ladd ME, Benemann J, Erbel R, Forsting M, Schmermund A, Jöckel K-H. Whole-body MR vascular screening detects unsuspected concomitant vascular disease in coronary heart disease patients. *Eur Radiol*. 2007;17:1035–45.
17. Waugh SA, Ramkumar PG, Gandy SJ, Nicholas RS, Martin P, Belch JJF, Struthers AD, Houston JG. Optimization of the contrast dose and injection rates in whole-body MR angiography at 3.0 T. *J Magn Reson Imaging*. 2009;30:1059–67.
18. Weir-McCall JR, Khan F, Lambert MA, Adamson CL, Gardner M, Gandy SJ, Ramkumar PG, Belch JJF, Struthers AD, Rauchhaus P, Morris AD, Houston JG. Common carotid intima media thickness and ankle-brachial pressure index correlate with local but not global atheroma burden: a cross sectional study using whole body magnetic resonance angiography. *PLoS One*. 2014;9:e99190.
19. Natori S, Lai S, Finn JP, Gomes AS, Hundley WG, Jerosch-Herold M, Pearson G, Sinha S, Arai A, Lima JAC, Bluemke DA. Cardiovascular function in multi-ethnic study of atherosclerosis: normal values by age, sex, and ethnicity. *AJR Am J Roentgenol*. 2006;186(6 Suppl 2):S357–65.
20. Cerqueira MD, Weissman NJ, Dilsizian V, Jacobs AK, Kaul S, Laskey WK, Pennell DJ, Rumberger JA, Ryan T, Verani MS. Standardized myocardial segmentation and nomenclature for tomographic imaging of the heart. A statement for healthcare professionals from the Cardiac Imaging Committee of the Council on Clinical Cardiology of the American Heart Association. *Circulation*. 2002;105:539–42.
21. The Academy of Medical Sciences. Realising the potential of stratified medicine. 2013.
22. Trusheim MR, Berndt ER, Douglas FL. Stratified medicine: strategic and economic implications of combining drugs and clinical biomarkers. *Nat Rev Drug Discov*. 2007;6:287–93.
23. Bhatt DL, Eagle KA, Ohman EM, Hirsch AT, Goto S, Mahoney EM, Wilson PWF, Alberts MJ, D'Agostino R, Liao C-S, Mas J-L, Röther J, Smith SC, Salette G, Contant CF, Massaro JM, Steg PG. Comparative determinants of 4-year cardiovascular event rates in stable outpatients at risk of or with atherothrombosis. *JAMA*. 2010;304:1350–7.
24. Steg PG, Bhatt DL, Wilson PWF, D'Agostino R, Ohman EM, Röther J, Liao C-S, Hirsch AT, Mas J-L, Ikeda Y, Pencina MJ, Goto S. One-year cardiovascular event rates in outpatients with atherothrombosis. *JAMA*. 2007;297:1197–206.
25. Bluemke DA, Kronmal RA, Lima JAC, Liu K, Olson J, Burke GL, Folsom AR. The relationship of left ventricular mass and geometry to incident cardiovascular events: the MESA (Multi-Ethnic Study of Atherosclerosis) study. *J Am Coll Cardiol*. 2008;52:2148–55.
26. Lind L, Andersson J, Hansen T, Johansson L, Ahlström H. Atherosclerosis measured by whole body magnetic resonance angiography and carotid artery ultrasound is related to arterial compliance, but not to endothelium-dependent vasodilation - the Prospective Investigation of the Vasculature in Uppsala Seniors (PIV). *Clin Physiol Funct Imaging*. 2009;29:321–9.
27. Laurent S, Cockcroft J, Van Bortel L, Boutouyrie P, Giannattasio C, Hayoz D, Pannier B, Vlachopoulos C, Wilkinson I, Struijker-Boudier H. Expert consensus document on arterial stiffness: methodological issues and clinical applications. *Eur Heart J*. 2006;27:2588–605.
28. Roghi A, Palmieri B, Crivellaro W, Faletra F, Puttini M. Relationship of unrecognized myocardial infarction, diabetes mellitus and type of surgery to postoperative cardiac outcomes in vascular surgery. *Eur J Vasc Endovasc Surg*. 2001;21:9–16.
29. Hertzner NR, Beven EG, Young JR, O'Hara PJ, Ruschhaupt WF, Graor RA, Dewolf VG, Maljovec LC. Coronary artery disease in peripheral vascular patients. A classification of 1000 coronary angiograms and results of surgical management. *Ann Surg*. 1984;199:223–33.
30. Barbier CE, Bjerner T, Johansson L, Lind L, Ahlström H. Myocardial scars more frequent than expected: magnetic resonance imaging detects potential risk group. *J Am Coll Cardiol*. 2006;48:765–71.
31. Schelbert EB, Cao JJ, Sigurdsson S, Aspelund T, Kellman P, Aletras AH, Dyke CK, Thorgeirsson G, Eiriksdottir G, Launer LJ, Gudnason V, Harris TB, Arai AE. Prevalence and prognosis of unrecognized myocardial infarction determined by cardiac magnetic resonance in older adults. *JAMA*. 2012;308:890–6.
32. Barbier CE, Nylander R, Themudo R, Ahlström H, Lind L, Larsson E-M, Bjerner T, Johansson L. Prevalence of unrecognized myocardial infarction detected with magnetic resonance imaging and its relationship to cerebral ischemic lesions in both sexes. *J Am Coll Cardiol*. 2011;58:1372–7.
33. Ebeling Barbier C, Bjerner T, Hansen T, Andersson J, Lind L, Hulthe J, Johansson L, Ahlström H. Clinically unrecognized myocardial infarction detected at MR imaging may not be associated with atherosclerosis. *Radiology*. 2007;245:103–10.
34. Sheifer SE, Gersh BJ, Yanez ND, Ades PA, Burke GL, Manolio TA. Prevalence, predisposing factors, and prognosis of clinically unrecognized myocardial infarction in the elderly. *J Am Coll Cardiol*. 2000;35:119–26.
35. Erne P, Schoenenberger AW, Burckhardt D, Zuber M, Kiowski W, Buser PT, Dubach P, Resink TJ, Pfisterer M. Effects of percutaneous coronary interventions in silent ischemia after myocardial infarction: the SWISSI II randomized controlled trial. *JAMA*. 2007;297:1985–91.
36. Erne P, Schoenenberger AW, Zuber M, Burckhardt D, Kiowski W, Dubach P, Resink TJ, Pfisterer M. Effects of anti-ischaemic drug therapy in silent myocardial ischaemia type I: the Swiss Interventional Study on Silent Ischaemia type I (SWISSI I): a randomized, controlled pilot study. *Eur Heart J*. 2007;28:2110–7.
37. Faglia E, Manuela M, Antonella Q, Michela G, Vincenzo C, Maurizio C, Roberto M, Alberto M. Risk reduction of cardiac events by screening of unknown asymptomatic coronary artery disease in subjects with type 2 diabetes mellitus at high cardiovascular risk: an open-label randomized pilot study. *Am Heart J*. 2005;149:e1–6.
38. Hirsch AT, Criqui MH, Treat-Jacobson D, Regensteiner JG, Creager MA, Olin JW, Krook SH, Hunninghake DB, Comerota AJ, Walsh ME, McDermott MM, Hiatt WR. Peripheral arterial disease detection, awareness, and treatment in primary care. *JAMA*. 2001;286:1317–24.
39. Gassull D, Schulthess D, Suttie S, Houston G. Whole-Body Magnetic Resonance Angiography (WBMRA) as a tool for driving efficiency in the cost and treatment of Claudication Co-morbidities. *Heal Policy Technol*. 2013;2:181–7.

Submit your next manuscript to BioMed Central and we will help you at every step:

- We accept pre-submission inquiries
- Our selector tool helps you to find the most relevant journal
- We provide round the clock customer support
- Convenient online submission
- Thorough peer review
- Inclusion in PubMed and all major indexing services
- Maximum visibility for your research

Submit your manuscript at
www.biomedcentral.com/submit

