



THE UNIVERSITY *of* EDINBURGH

Edinburgh Research Explorer

COX-2 Silencing in Canine Malignant Melanoma Inhibits Malignant Behaviour

Citation for published version:

Silveira, T, Pang, L, Di Domenico, A, Veloso, ES, Silva, IL, Del Puerto, HL, Ferreria, E & Argyle, D 2021, 'COX-2 Silencing in Canine Malignant Melanoma Inhibits Malignant Behaviour', *Frontiers in Veterinary Science*, vol. 8, 633170. <https://doi.org/10.3389/fvets.2021.633170>

Digital Object Identifier (DOI):

[10.3389/fvets.2021.633170](https://doi.org/10.3389/fvets.2021.633170)

Link:

[Link to publication record in Edinburgh Research Explorer](#)

Document Version:

Publisher's PDF, also known as Version of record

Published In:

Frontiers in Veterinary Science

General rights

Copyright for the publications made accessible via the Edinburgh Research Explorer is retained by the author(s) and / or other copyright owners and it is a condition of accessing these publications that users recognise and abide by the legal requirements associated with these rights.

Take down policy

The University of Edinburgh has made every reasonable effort to ensure that Edinburgh Research Explorer content complies with UK legislation. If you believe that the public display of this file breaches copyright please contact openaccess@ed.ac.uk providing details, and we will remove access to the work immediately and investigate your claim.





COX-2 Silencing in Canine Malignant Melanoma Inhibits Malignant Behaviour

Tatiany L. Silveira^{1,2†}, Lisa Y. Pang^{2*†}, Alexandra Di Domenico², Emerson S. Veloso¹, Istéfani L. D. Silva¹, Helen L. Del Puerto¹, Enio Ferreria¹ and David J. Argyle²

¹ Department of Pathology, Federal University of Minas Gerais, Belo Horizonte, Brazil, ² Royal (Dick) School of Veterinary Studies, Roslin Institute, The University of Edinburgh, Edinburgh, United Kingdom

OPEN ACCESS

Edited by:

Chiara Brachelente,
University of Camerino, Italy

Reviewed by:

Elena De Felice,
University of Camerino, Italy
Maria Gärtner,
University of Porto, Portugal
Anudep Rungsiipat,
Chulalongkorn University, Thailand

*Correspondence:

Lisa Y. Pang
lisa.pang@ed.ac.uk

[†]These authors have contributed
equally to this work

Specialty section:

This article was submitted to
Comparative and Clinical Medicine,
a section of the journal
Frontiers in Veterinary Science

Received: 24 November 2020

Accepted: 27 July 2021

Published: 26 August 2021

Citation:

Silveira TL, Pang LY, Di Domenico A,
Veloso ES, Silva ILD, Puerto HLD,
Ferreria E and Argyle DJ (2021)
COX-2 Silencing in Canine Malignant
Melanoma Inhibits Malignant
Behaviour. *Front. Vet. Sci.* 8:633170.
doi: 10.3389/fvets.2021.633170

Metastatic melanoma is a very aggressive form of cancer in both humans and dogs. Dogs primarily develop oral melanoma of mucosal origin. Although oral melanoma in humans is rare, both diseases are highly aggressive with frequent metastases. This disease represents a “One Health” opportunity to improve molecular and mechanistic understanding of melanoma progression. Accumulating evidence suggests that cyclooxygenase-2 (COX-2) may play a critical role in the malignant behaviour of melanoma. In this study we analysed 85 histologically confirmed melanomas from canine patients and showed that COX-2 is overexpressed in both oral and cutaneous melanomas and that COX-2 expression correlates with established markers of poor prognosis. To determine the role of COX-2 in melanoma we developed two melanoma cell lines with stable integration of an inducible doxycycline-regulated expression vector containing a COX-2 targeted micro-RNA (miRNA). Using this system, we showed that cellular proliferation, migration and invasion are COX-2 dependent, establishing a direct relationship between COX-2 expression and malignant behaviour in canine melanoma. We have also developed a powerful molecular tool to aid further dissection of the mechanisms by which COX-2 regulates melanoma progression.

Keywords: melanoma, COX-2, canine, malignant, one health

INTRODUCTION

In humans, melanoma is one of the most aggressive types of cancer, every year killing ~50,000 people worldwide (1). Cutaneous forms represent the most common cases and are responsible for 65% of all skin malignancy-related deaths (2). Melanomas of the oral cavity are rarer but are associated with aggressive behaviour, including a tendency to repeated relapse and to metastasise, and poor patient outcomes (3). In contrast, the majority of melanomas forming in dogs are of mucosal origin, and most commonly seen in Scottish terriers, golden retrievers, poodles and dachshunds indicating a genetic predisposition to this disease. Canine oral melanoma is very aggressive and highly metastatic, with frequent metastases to local lymph nodes and lungs (4). Therefore, there is potential to adopt a “One Health” approach to improve molecular and mechanistic understanding of melanoma progression. Accumulating evidence suggests that cyclooxygenase-2 (COX-2) expression may be considered as a prognostic biomarker and as a potential therapeutic target in both human melanoma (5, 6) and canine melanocytic neoplasms (7).

COX-2, also known as prostaglandin-endoperoxide synthase 2 (PTGS2), is an inducible form of the rate-limiting enzyme in the metabolic conversion of arachidonic acid to prostaglandins, including prostaglandin E₂ (PGE₂), a significant mediator of inflammation and angiogenesis. Previously, COX-2 overexpression has been described in multiple human cancers including skin, bone, oesophageal, breast, lung, pancreatic, colon, cervical, prostate and bladder cancer, and is inversely associated with patient survival (8). At the molecular level the COX-2/PGE₂ axis modulates a number of signal transduction pathways in human cancer cell lines that affect tumour cell proliferation, apoptosis, immune evasion, angiogenesis, cellular adhesion, differentiation and invasion (9). In canine osteosarcoma, we have previously shown that COX-2 expression is 141-fold higher in the cancer stem cell population compared to the non-cancer stem cell population, and that COX-2 plays a major role in tumour initiation (10). Consistently, inhibition of COX-2 with either non-steroidal anti-inflammatory drugs (NSAIDs) or with specific COX-2 inhibitors (COXIBs) can reduce the mortality of several types of cancer (11) and can switch the immune response from a tumour-promoting profile to a tumour-destructive one, re-ordering the tumour microenvironment (12). However, despite ample epidemiological evidence supporting an inverse relationship between NSAID use and the incidence and progression of cancer the clinical application of these drugs for cancer prevention remains controversial. NSAIDs and COXIBs have been shown to have off-target effects and to suppress the biosynthesis of other physiologically relevant prostaglandins that are associated with the adverse side-effects of these drugs on the GI tract and cardiovascular system, including elevated risk of myocardial infarction and stroke (13, 14). We have previously shown that mavacoxib (TrocoxilTM), a clinically relevant COXIB in veterinary medicine, which is currently licenced to treat pain and inflammation in canine osteosarcoma, can exert anti-tumourigenic effects on a panel of canine cancer cell lines with low COX-2 expression indicating that this drug may act in a COX-2 independent manner (15).

In the context of canine melanoma, the exact role of COX-2 in the progression of the disease has not been fully elucidated. Previous studies have examined the association between COX-2 expression and prognostic factors, such as Ki-67 proliferation index and survival time after diagnosis, in melanocytic tumours and concluded that COX-2 may be associated with malignancy and may be a potential prognostic marker (7, 16, 17). *In vitro*, COX-2 inhibition by celecoxib in two canine melanoma cell lines has been shown to suppress cell growth and have anti-tumour effects (18). One of the limitations of veterinary research is a lack of molecular tools to dissect the contribution of COX-2 to tumour progression. A model system in which reversible loss of COX-2 function could be controlled in space and time would be of significant value. In this study we have correlated the expression level of COX-2 in samples from canine patients with established markers linked to poor prognosis, and we describe the development of two melanoma cell lines with stable integration of a doxycycline-regulated expression vector containing a COX-2 targeted micro-RNA (miRNA), to enable us to reversibly suppress endogenous COX-2 gene expression. We utilised this

system to show that COX-2 is an essential driver of cellular proliferation, migration and invasion of canine melanoma cells.

MATERIALS AND METHODS

Retrospective Case Material and Histologic Classification

Eighty-five cases from canine patients in which melanoma was diagnosed were retrieved from the archive of the Comparative Pathology Laboratory, Department of Pathology, Universidade Federal de Minas Gerais, Belo Horizonte, Brazil. Informed client consent was obtained for all patient samples used in this study. Of these, 29 cases were oral melanomas and 56 were cutaneous melanomas. To confirm the primary diagnosis each sample was re-examined independently by two pathologists (E.F. and T.S.) according to the criteria, established by the World Health Organisation (WHO), of the International Histological Classification of Tumours of Domestic Animals (19), using a Olympus BX41 microscope. Formalin-fixed and paraffin-embedded (FFPE) tissues were cut into sections (4 µm) using a Leica RM2245 microtome. Deparaffinised samples were used for Hematoxylin and Eosin (H&E) staining. Clinicopathological features were evaluated: (1) presence of ulceration; (2) degree of pigmentation; (3) morphology of neoplastic cells (spindle, epithelioid or mixed); (4) mitotic index (MI); and (5) tumoural vascular invasion. The MI was determined by counting all the mitoses within 10 random, non-overlapping high-power fields (HPFs) (×400), FN 22/40x objective (2.37 mm²) (20). A MI was attributed according to the number of mitoses: low MI (<4 mitoses per 10 HPFs); high MI (≥4 mitoses per HPFs) (21). The degree of pigmentation was estimated using a subjective scale from 0 (no pigmentation), 1 (pigmentation in 25% of neoplastic cells), 2 (pigmentation in 25–50% of neoplastic cells) to 3 (pigmentation in >50% of neoplastic cells).

Immunohistochemical Analysis

FFPE tissue samples were cut into 4 µm sections and processed for immunohistochemical (IHC) analysis of S-100, melan-A, PNL-2, COX-2 and Ki-67. All immunostainings utilised the streptavidin-biotin-peroxidase complex method with a commercial detection anti-mouse/anti-rabbit system (Novolink Polymer Detection System; Leica Biosystems, Newcastle upon Tyne, UK) according to the manufacturer's instructions. Antigen retrieval was performed by Pascal[®] in citrate buffer pH 6.0 (DakoCytomation Target Retrieval Solution) at 125°C for 2 min, followed immediately by 20 min at room temperature (RT). All sections were incubated with the primary specific antibody: S-100 (1:100 dilution, Clone S100, Dako, Glostrup, Denmark), melan-A (1:100 dilution, Clone A103, Dako, Glostrup, Denmark), Melanoma Antigen (1:100 dilution, Clone PNL-2, Santa Cruz Biotechnology, Dallas, Texas, USA), COX-2 (1:80 dilution, Clone SP21, Thermo Fisher Scientific, Waltham, MA, USA) or Ki-67 (1:50 dilution, Clone MIB-1, Dako, Glostrup, Denmark) for 18 h at 4°C. The antibody reactions were visualised with chromogen 3,3'-diaminobenzidine tetrachloride (DAB) diluent (Dako, Code K3468), incubated for 3 min at RT. The samples were washed 3x times in distilled water for 5 min at RT, then counterstained with

Giemsa for 30 min at RT, dehydrated and mounted (22). Sections treated with isotype-matched primary antibodies mouse anti-human IgG were used as negative controls and this study also included adequate positive controls: canine mammary tumour for COX-2; and canine epidermis for melan-A, PNL-2, and Ki-67. Images were captured on BX41 Olympus microscope. A subjective scale was then used to establish the degree of positive staining for S-100, melan-A and PNL-2 (23, 24). For COX-2 staining a distribution score and intensity were multiplied to obtain a total score, which ranged from 0 to 12. Distribution was estimated as the percentage of positive cells in 10 HPFs ($\times 400$): 0 (absent); 1 ($< 10\%$ stained cells); 2 (10–30% stained cells); 3 (> 30 –60% stained cells); and 4 ($\geq 60\%$ stained cells). For staining intensity: 0 (absent); 1 (weak); 2 (moderate); and 3 (strong). The samples with a final score 0–5 were considered to have COX-2 low expression, and samples with a score of 6–12 were considered to have high COX-2 expression (24). The Ki-67 index was evaluated by counting 500 tumour cells within a microscopic grid at high magnification ($\times 400$) and the index was expressed as a percentage.

RNA Extraction and Real-Time Quantitative PCR From FFPE Samples

RNA was extracted from FFPE tissue samples using the RecoverAll™ Total Nucleic Acid Isolation Kit (Thermo Fisher Scientific, Waltham, MA, USA, Code AM1975), according to the manufacturer's instructions. Extracted RNAs were quantified and 260/280 nm absorbance determined by NanoDrop Nucleic Acid Quantification (Thermo Fisher Scientific, Waltham, MA, USA). Total RNA was reverse transcribed using the M-MLV kit (Invitrogen, CA, USA, Code 280250-13) according to the manufacturer's instructions. The RNA integrity was evaluated by conventional RT-PCR analysis with the amplification of a 120 base pair fragment of the dog GAPDH reference gene, using the forward 5'-TTCCACGGCACAGTCAAG-3 and reverse 5'-ACTCAGCACCAGCATCAC-3' primers. For quantitative real-time PCR 90 ng of cDNA was used in a final qPCR reaction with SYBR Green® PCR Master Mix Kit according to manufacturer's instructions (Invitrogen, CA, USA) and ABI PRISM® 7500 Sequence Detection System (Carlsbad, CA, USA). For the RT-qPCR the cycling conditions used were: (stage 1) 1 cycle of 50°C for 2 min; (stage 2) 1 cycle at 95°C for 10 min.; (stage 3) 40 cycles of 95°C for 15 s then 55°C for 1 min. After completion of the amplification reaction, melt-curve analysis was carried out at 95°C for 15 s to produce a dissociation curve. Relative gene expression levels were obtained by normalisation to the expression level of a housekeeping gene (HPRT) (25). Primer sequences are shown in Table 1.

Cell Culture

The panel of canine melanoma cell lines used in this study included CMGD2, CMGD-5, CML-10 and TLM1 (Kerafast, Boston, MA, USA), cultured in Dulbecco's modified Eagle's medium (DMEM) supplemented with 10% foetal bovine serum, 100 $\mu\text{g}/\text{ml}$ streptomycin (ThermoFisher Scientific) and 5% HEPES (ThermoFisher Scientific). Canine transitional cell carcinoma of the urinary bladder cell line (K9TCC) (a

TABLE 1 | Primer sequences for the amplification of qRT-PCR products from canine FFPE tissue samples.

Gene	Forward primer (5'-3')	Reverse Primer (5'-3')
COX-2	CCTGACACCTTGCAAATAG	ATTCCACAACTGGGTAAAGG
HPRT	CCTTGGTCAAGGAGCATAATC	GTCAGGGCATATCCTACAAC

TABLE 2 | Primer sequences for the amplification of qRT-PCR products from canine cell lines.

Gene	Forward primer (5'-3')	Reverse Primer (5'-3')
COX-2	GCCCTATACATGATTGGAAGAAC	CACCATAAAGGGCCTCCAA
GAPDH	GGGAAGATGTGGCGTGAC	GAAGGCCATGCCAGTGAG

kind gift from Deborah Knapp and Jane Stewart, Purdue University) was grown in DMEM/F-12 (ThermoFisher Scientific) containing HEPES and L-glutamine and supplemented with 10% FBS and 100 $\mu\text{g}/\text{mL}$ penicillin/streptomycin. All cells were maintained at 37°C in a humidified atmosphere with 5% CO₂.

Real-Time Quantitative PCR

RNA was extracted from cells using the RNeasy Kit (Qiagen, CA USA) according to the manufacturer's instructions. Real-time PCR was executed using 50 ng of amplified RNA and the Stratagene Mx3000p qPCR system (Aligent, CA, USA), using the Platinum® SYBR® Green qPCR SuperMix-UDG according to manufacturer's instructions (Invitrogen, CA, USA). For the RT-qPCR the cycling conditions used were: (stage 1) 1 cycle of 95°C for 2 min; (stage 2) 40 cycles of 95°C for 5 s followed by 60°C for 10 s. After completion of the amplification reaction, melt-curve analysis was carried out according to the instrument's instructions. Relative gene expression levels of COX-2 were obtained by normalisation to the expression level of a housekeeping gene (GAPDH) (25). Primer sequences are shown in Table 2.

Construction of a Canine Inducible COX-2 miRNA Expression Vector

The generation of inducible vectors expressing COX-2 miRNAs were constructed using custom designed complementary canine COX2 oligos (Invitrogen's RNAi Designer, USA), with each containing 4 nucleotide overhangs necessary for directional cloning. The complementary COX2 oligos were annealed and the resulting double-stranded oligo was cloned into pcDNA™6.2-GW/EmGFP-miR vector (pcDNAGFPmiRNACOX2-346) according to the Block-iT™ PolII miR RNAi expression vector kit manual (Invitrogen). A negative control plasmid, pcDNATM6.2-GW/EmGFP-miRneg (included in the kit), containing a miRNA insert predicted not to target any known vertebrate gene, was also used for the subsequent cloning steps.

Custom designed canine double-strand COX2-346 oligo, with 4 nucleotide overhangs (bold), cloned into pcDNA™6.2-GW/EmGFP-miR vector:

TGCTGTGGACTCTCAATCAAATGTGAGTTTTGGCCACT
GACTGACTCACATTTTTGAGAGTCCA
CACCTGAGAGTTAGTTTACACTCAAACCGGTGACTG
ACTGAGTGTA AAAA ACTCTCAGGTGTCC

The pcDNAGFPmiRNACOX2-346 and pcDNATM6.2-GW/EmGFP-miRNeg vectors are Gateway[®] compatible due to the presence of attB sites flanking the COX-2 miRNA insert and can be transferred to other Gateway[®] adapted destination vectors that contain attR sites. After removal of emGFP, canine COX-2 miRNAs and miRNeg expression cassettes were transferred to the pTRIPZdest destination vector (a kind gift from Dr Peter Hohenstein, Roslin Institute) using the rapid Invitrogen BP/LR protocol (Invitrogen). The destination vector pTRIPZdest is a lentiviral inducible vector engineered to be Tet-On. Following transfer of the COX2miRNA in the pTRIPZdest, the tetracycline response element (TRE), placed upstream of a minimal promoter, will drive the co-expression of a TurboRFP reporter gene and the COX2miRNA if the transactivator (rtTA3) binds to TRE which only occurs in the presence of doxycycline (DOX). The induced expression of TurboRFP allows tracking of transfection efficiency, TRE promoter activity and COX2miRNA expression. The pTRIPZdestmiRCOX2 vectors contain the puromycin resistance gene (puro) which allows for puromycin selection of any mammalian cell lines that are stably transfected with the vectors.

Transfection of Inducible COX-2 miRNA Expression Vector and the Generation of Stable Cell Lines

CMGD-2, CMGD-5, CML-10 and TLM-1 cells were seeded at 2×10^5 in 6-well plates and incubated for 24 h. At 80% confluency cells were transfected with 2.5 μ g DNA (pTRIPZdestmiRCOX2-346 expression vector) per well at a final concentration of 1 μ g/ μ l using 12.5 μ l (CMGD-2 and CMGD-5), 9 μ l (CLM-10) and 6 μ l (TLM-1) Lipofectamine[®] 2000 reagent (ThermoFisher Scientific, USA) according to the manufacturer's instructions. pTRIPZdestmiRNeg plasmid negative control plasmid was used as a negative control in subsequent experiments. To establish stable transfection, cells were exposed to 2 μ g/ml of puromycin 48 h post-transfection. After 10–14 days of selection, puromycin-resistant colonies were pooled and expanded.

Proliferation Assay

Transfected cells were seeded in triplicate in opaque 96-well plates (Corning, CA, USA) at 2,000 cells/well. Cells were incubated 37°C, 5% CO₂ and cell viability was assayed 48 h later using the CellTiterGlo[®] Luminescent Cell Viability Assay (Promega, Madison, USA, Code G7570) according to the manufacturer's instructions. Luminescence was recorded using a Viktor3 luminometer (PerkinElmer, Massachusetts, USA). Data was averaged, and then normalised against the average signal of untreated/negative control treated samples.

Colony Formation Assay

Transfected cells were seeded at 500 cells/10 cm plate and immediately treated with the indicated dose of DOX. Plates were

incubated until colonies were visible at 37°C in a humidified CO₂ incubator. Growth media was changed approximately once a week. The colonies were fixed by incubating for 5 min with ice-cold methanol at RT. Colonies were air dried and then stained with Giemsa (Invitrogen, Paisley, UK) for 20 min at RT. The total number of colonies were counted.

Invasion Assay

Invasion assays were performed using transwell system with two compartments separated by 8 μ m pore polycarbonate philtres coated with Matrigel (BD Biosciences). In the upper compartment $\sim 2 \times 10^4$ cells were seeded in serum-free media, and the lower compartment contained media spiked with 5% FBS. Cells were allowed to transmigrate for 24 h. Non-migrated cells on the upper side of the transwell were removed. Cells on the underside of the transwell were fixed with methanol and stained with 0.1% crystal violet. These represented cells that had migrated through the philtre. Ten different fields (x200) were counted in triplicate experiments.

Cellular Migration Assay

Transfected cells were incubated at 37°C in humidified 5% CO₂ incubator grown until 80–90% confluent in 6-well plates. A scratch was made in the confluent monolayer of cells with a pipette tip. The gap was visualised using the Axiovert 40 CFL microscope coupled with an AxioCAM HRm camera (Carl Zeiss Ltd, Cambridge, UK) and measured at 6 points/gap and an average taken. Measurements were made over the indicated time course. Scratch width was converted to “relative migration distance” of cells, where the distance is a percentage of the initial wound width.

Statistical Analysis

Data were expressed as a mean \pm S.D. Statistical analysis was performed with GraphPad Prism version 5.0 for Windows (GraphPad software, CA USA) using Spearman's correlation for non-parametric analysis test, analysis of variance and Student's *t*-test or mann-whitney test. The criterion for significance was $p < 0.05$ for all comparisons.

RESULTS

Immunohistochemical Analysis of Canine Melanoma Samples

A total of 85 melanoma tumours (29 orals and 56 cutaneous) were included in this study and classified accordingly: 23 spindle cell, 53 epithelioid cell and nine mixed. High pigmentation level is inversely correlated with overall survival time in human patients and is an important marker of the disease (26). Here the degree of pigmentation was estimated using a subjective scale from 0 (no pigmentation) to 3 (pigmentation in >50% of neoplastic cells). Of the 85 samples: 20 had no pigmentation; 42 scored 1; 7 scored 2; and 16 scored 3. Regarding the mitotic index (MI), 74 cases were evaluated (24 orals and 50 cutaneous), of those, 14 oral and 20 cutaneous melanomas had a high MI (≥ 4 mitoses per 10 HPF) (Table 3). The MI could not be evaluated on 11 other cases due to high pigmentation.

TABLE 3 | Clinicopathological parameters of the oral and cutaneous melanomas.

	Oral	Cutaneous
Histological type		
Epithelioid cells	23	30
Spindle cells	3	20
Mixed	3	6
Pigmentation		
0 (no pigmentation)	12	8
1 (25% of cells)	12	30
2 (25–50%)	1	6
3 (>50%)	4	12
Mitotic index		
<4 mitoses	10	30
≥4 mitosis	14	20

TABLE 4 | Immunohistochemical positivity of oral and cutaneous melanomas by S-100, melan-A, PNL-2, and COX-2 antibodies.

Molecular markers	Oral	Cutaneous
S-100	100% (29/29)	100% (56/56)
melan-A	93% (27/29)	100% (56/56)
PNL-2	100% (12/12)	100% (8/8)
COX-2		
Score 0	7% (2/29)	12% (7/56)
Score 1–5	59% (17/29)	45% (25/56)
Score 6–12	34% (10/29)	43% (24/56)

The immunoreactivity for S-100, melan-A, and PNL-2 was observed as brown cytoplasmic staining. All samples were positive for S-100 protein and PNL-2, and 75 of 85 were positive for melan-A. Of the 10 cases that were negative for melan-A the diagnosis was confirmed by positive staining for PNL-2 (Table 4). Overall, a high COX-2 expression revealed a statistically significant correlation with Ki-67 ($p = 0.03$), however when oral and skin melanomas were analysed independently only the skin tumours presented statistical significance ($p = 0.01$) (representative images of Ki-67, melan-A, PNL-2 and COX-2 staining are shown in Figure 1).

We found that COX-2 was located in the cellular membrane, cytoplasm, and nuclear membrane in a diffuse and homogeneous pattern. In the primary tumour the labelling intensity of COX-2 was comparable to that of neoplastic intravascular emboli, however, the extension of COX-2 staining in neoplastic intravascular emboli was always diffuse. These results confirmed that COX-2 was expressed, at some degree, in 90% of all tumours examined (Figures 1E,F) and that 34 of 85 of these tumours had a combined distribution and intensity score of 6–12. Of the 29 oral melanomas, 10 showed a COX-2 score of 6–12, whereas 24 of 56 of cutaneous melanomas scored 6–12 (Table 4).

The high COX-2 expression revealed a statistically significant correlation with both oral and cutaneous tumours with Ki-67 ($r = 0.45$; $p = 0.03$), MI ($r = 0.49$; $p < 0.001$), lymphatic invasion ($r = 0.41$; $p = 0.04$) and the histological type of tumour

(epithelioid and mixed) ($r = 0.51$; $p = 0.003$). In the cutaneous tumours the presence of skin ulceration ($r = 0.49$; $p = 0.02$) was also statistically correlated with high COX-2 levels. Thus, these results suggest that high COX-2 protein levels could be associated clinicopathological aggressiveness parameters. To correlate this data to COX-2 gene expression we isolated RNA from the FFPE samples and determined COX-2 gene expression by qRT-PCR. The samples were divided according to the previous IHC results into low and high COX-2 protein levels. The gene expression revealed a statistically significant inverse correlation with the COX-2 protein expression ($r = 0.64$; $p = 0.0008$) (Figure 1G).

Construction of an Inducible COX-2 miRNA Expression Vector

Artificial miRNAs were engineered to have 100% homology to the target COX-2 sequence and result in cleavage. To test the candidate miRNAs for suppression of COX-2 expression, three canine COX-2miRNA vectors were transiently transfected by lipofection into a canine bladder cancer cell line (K9TCC) that highly expresses COX-2. The vector contains a CMV promoter-driven puromycin resistance gene and a green fluorescent protein (GFP) gene to select and identify transfected cells. EmGFP/COX-2miRNA and EmGFP/miRNeg expressing cells were sorted 48 h post-transfection by fluorescence-activated cell sorting (FACS). COX-2 down-regulation was assessed by qRT-PCR using the comparative CT ($2^{-\Delta\Delta CT}$) method. The pcDNAemGFPmiRCOX2 vectors are Gateway® compatible (Figure 2A(i)). After removal of emGFP, canine COX-2miRNAs and miRNeg expression cassettes were transferred to the pTRIPZdest destination vector (a kind gift from Dr Peter Hohenstein, Roslin Institute) (Figure 2A(ii)). This is an inducible system activated by DOX. COX-2 down-regulation was assessed by qRT-PCR in K9TCC inducible clones grown over a week in DOX (2 µg/ml) (Data not shown).

Generation and Characterisation of Melanoma Cell Lines Stably Expressing an Inducible COX-2 miRNA Vector

The basal gene expression of COX-2 in each cell line was determined by qRT-PCR. COX-2 expression was highest in CMGD2, whereas the lowest level COX-2 expression was detected in CML10 cells (Figure 2B). The CMGD2 and TLM1 melanoma cell lines were stably transfected with the pTRIPZdestmiRCOX2-346 vector and control cells with the pTRIPZdestmiRNeg plasmid. Puromycin was applied 48 h post-transfection to select for stable expression of the plasmid. CMGD2 and TLM1 puromycin-resistant colonies were pooled 10–14 days following transfection, expanded and frozen for subsequent experiments. To test the inducible system, CMGD2 and TLM1 puromycin-resistant pools expressing the pTRIPZdestmiRCOX2-346 (miRNACOX2-346) vector or miRNeg control vector were exposed to 1 µg/ml of DOX. The pTRIPZdestmiRCOX2-346 vector contains a tetracycline-dependent promoter which in the presence of DOX drives the expression of the miRNA and the expression of a TurboREP reporter, allowing assessment of promoter activity. Here

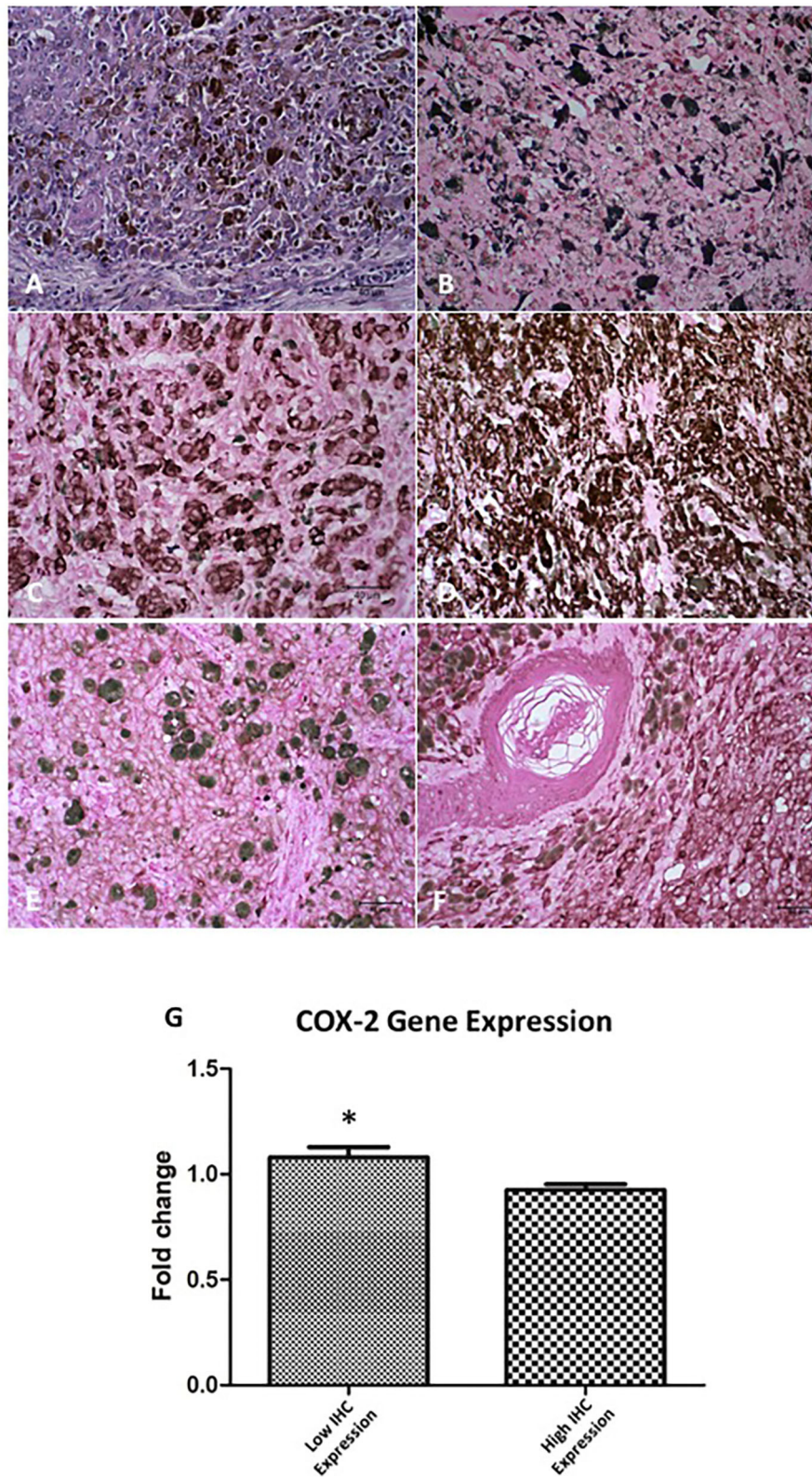

FIGURE 1 | COX-2 expression in oral and skin melanoma in the dog. **(A)** Oral, mucosal melanoma, no pigmentation. H&E staining. **(B)** Skin. Ki-67 staining in the nucleus of neoplastic cells. DAB staining of chromogen. Giemsa counterstain. **(C)** Oral. Melan-A staining in the cytoplasm of neoplastic cells. DAB staining of (Continued)

FIGURE 1 | chromogen. Giemsa counterstain. **(D)** Skin. Melanoma Antigen (PNL-2) staining in the cytoplasm of neoplastic cells. DAB staining of chromogen. Giemsa counterstain. **(E)** Oral. COX-2 staining, low expression (score 4) in neoplastic cells. DAB staining of chromogen. Giemsa counterstain. **(F)** Skin. COX-2 staining, high expression (score 12) in neoplastic cells. DAB staining to chromogen. Giemsa counterstain. All images are objective 40x. Scale bar represents 40 μ M. **(G)** Relative COX-2 mRNA expression comparing IHQ samples with low and high COX-2 immunostaining ($p = 0.02^*$).

TurboRFP expression was assessed by fluorescence microscopy. We confirmed that COX-2 gene expression was decreased in CMGD2 cells expressing miRNACOX2-346 +DOX and TLM1 cells expressing miRNACOX2-346 +DOX compared to cells expressing the miR negative control (**Figure 2C**(i) and (ii), respectively).

Effects of COX-2 Knockdown on Cell Proliferation

To determine if COX-2 has an effect on cell viability of melanoma cell lines we used the CMGD2 and TLM1 cell lines stably expressing the miRNACOX2-346 or the miR negative control. Here we induced knock-down of COX-2 by treating cells with 1 μ g/ml DOX (+) or water (–) as a vehicle control. Cell viability was assayed 72 h after treatment. Here we showed that cell viability is COX-2 dependent in both CMGD2 (**Figure 3A**(i)) and TLM1 cell lines (**Figure 3A**(ii)). Clonogenic survival analysis, as a measure of cell reproductive death after treatment, shows that only cells expressing the miRNACOX2-346 vector and treated with DOX have a reduction in colony-forming ability (**Figure 3B**). Taken together, these results indicate that COX-2 may be an important driver of melanoma cell survival.

Invasiveness and Migration Are COX-2 Dependent

The invasive capacity of CMGD2 and TLM1 cells stably expressing miRNACOX2-346 was determined using a Boyden chamber assay. CMGD2 miRNACOX2-346 and TLM1 miRNACOX2-346 cells treated with 1 μ g/ml DOX (+) showed a significant reduction in invasiveness compared to both the vehicle control and the miRNeg control (**Figures 4A,B**). Similarly, we assessed migration potential using a standard scratch assay and showed that induced silencing of COX-2 reduced the ability of both TLM1 (**Figure 5**) and CMGD2 (data not shown) to close the wound. These results indicate that COX-2 enhances the migration and invasion capabilities of canine melanoma cells.

DISCUSSION

The COX-2 pathway is the evolutionarily conserved master switch that activates the inflammatory response. Under normal conditions, acute inflammation is a short-term, self-limited process activated by an inflammatory stimulus. However, tumours co-opt a level of “smouldering” inflammation within their microenvironment and as such over-expression of COX-2 is a prominent feature of several human cancers, and has been associated with tissue re-modelling, angiogenesis, cancer

cell survival, metastasis, and immune evasion (8). In human melanoma COX-2 expression has been linked to malignant behaviour. In this study we examined the relationship between COX-2 expression and canine melanoma. Here we present evidence that COX-2 is overexpressed in both oral and cutaneous melanomas and that this is related to the degree of pigmentation, MI, Ki-67 proliferation index and the expression of validated melanoma markers including S-100 and melan-A. We also developed a novel inducible COX-2 miRNA vector to effectively knock-down COX-2 expression in a panel of canine melanoma cell lines, and showed that a number of aggressive phenotypes are COX-2 dependent.

Our data is consistent with the notion that canine melanoma is an effective model for comparative oncology. Spontaneous melanocytic neoplasms arise in many domestic animals including dogs, cats, horses and pigs. However, malignant melanoma is more common in the domestic dog than other species and a majority of cases arise in either the oral cavity or the skin (4). Canine oral melanomas are highly aggressive and frequently metastasise, principally to local lymph nodes and lungs, whereas cutaneous melanomas are most often benign. In contrast to dogs, cutaneous melanomas are more common in humans, and melanoma of the oral cavity is extremely rare but exceedingly aggressive, metastatic and associated with poor patient outcomes (27). Because of their rareness, accounting for <1% of all melanomas in humans, there is currently a lack of knowledge regarding pathogenesis including etiological factors, risk factors and molecular drivers (28). We propose that there is a significant opportunity to utilise the dog model to improve molecular and mechanistic understanding of melanoma progression.

Previously, overexpression of COX-2 has been correlated with the development and progression of human cutaneous melanoma (29, 30) and has been proposed as a prognostic marker. In oral melanoma, COX-2 is highly expressed but negative in oral nevi indicating that COX-2 is a valuable marker to distinguish melanocytic lesions of the oral cavity (31), and elevated COX-2 expression is correlated with poor prognosis (32). Similarly, in canine melanoma COX-2 levels are related to Ki-67 proliferation index and survival rate indicating that COX-2 is related to the acquisition of malignancy (7, 16, 33, 34). These results are consistent with our own findings that are presented here; where 89% of all tumours (76 of 85) express some degree of COX-2, with 34% of oral melanomas (10 of 29) and 42% of cutaneous tumours (24 of 56) expressing the highest level of combined distribution and intensity. We also show that COX-2 protein level correlates with Ki-67 proliferation rate, MI and the expression of established melanoma markers.

A mouse model of ovarian cancer has shown a COX-2 gene dosage effect in promoting tumour development, and

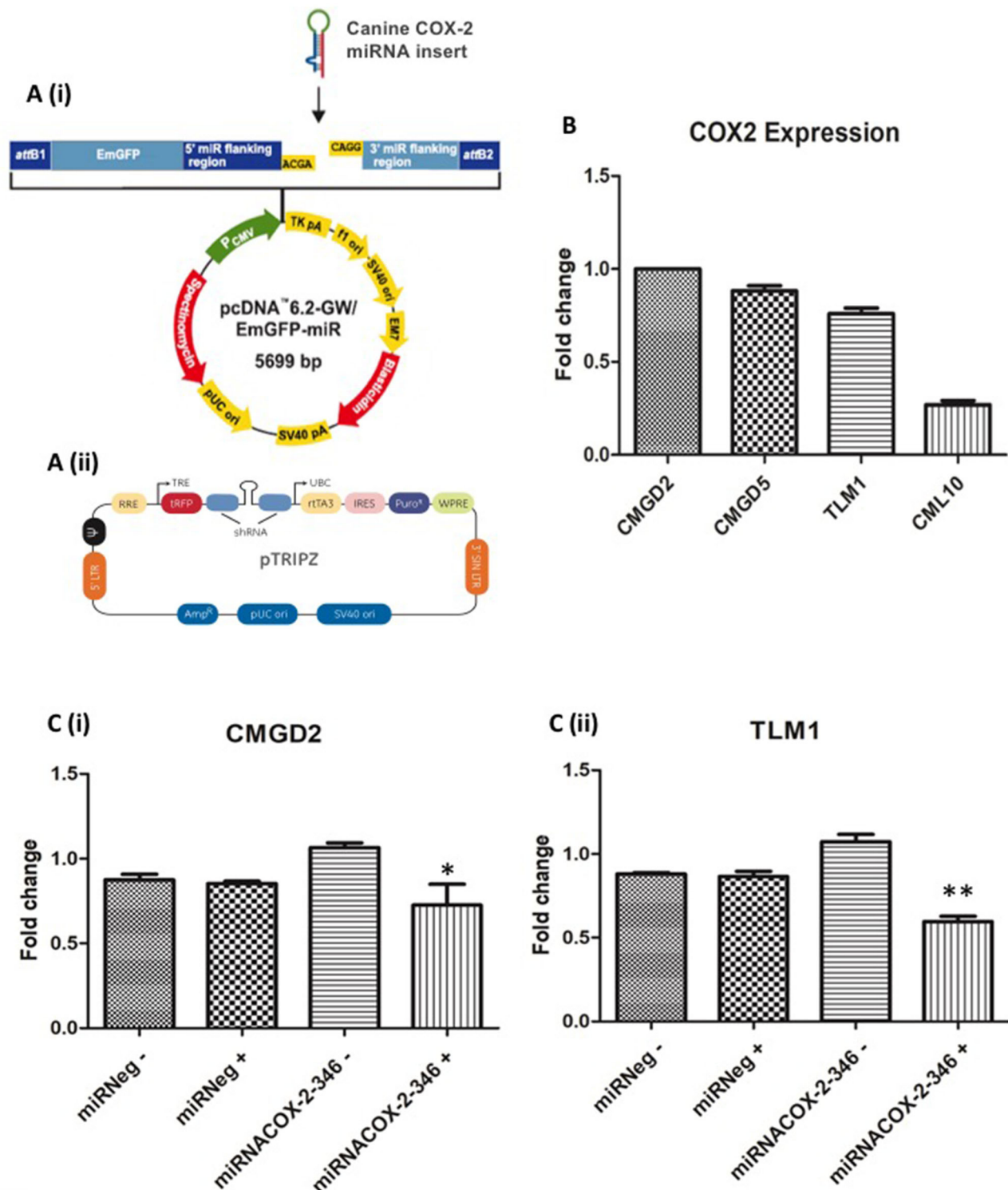

FIGURE 2 | Construction of an inducible COX-2 miRNA expression vector in canine melanoma cell lines. **(A)** Canine double-stranded COX-2 miRNAs were generated and cloned into (i) pcDNATM6.2-GW/EmGFP-miR vector (Invitrogen) and transferred to (ii) pTRIPZdest destination vector. **(B)** Basal expression level of COX-2 in CMGD2, CMGD5, TLM1, and CML10 canine melanoma cell lines. **(C)** Validation of inducible COX-2 mi-RNA expression: (i) CMGD2 cells and (ii) TLM1 cells were transfected with 2.5 μ g of the vector or negative control after 24 h cells were treated with 1 μ g/ml DOX (+) or vehicle control (-) and COX-2 expression was determined by qRT-PCR. Data shown as fold change relative to miRNeg (+) expression ($p = 0.03^*$, $p = 0.002^{**}$).



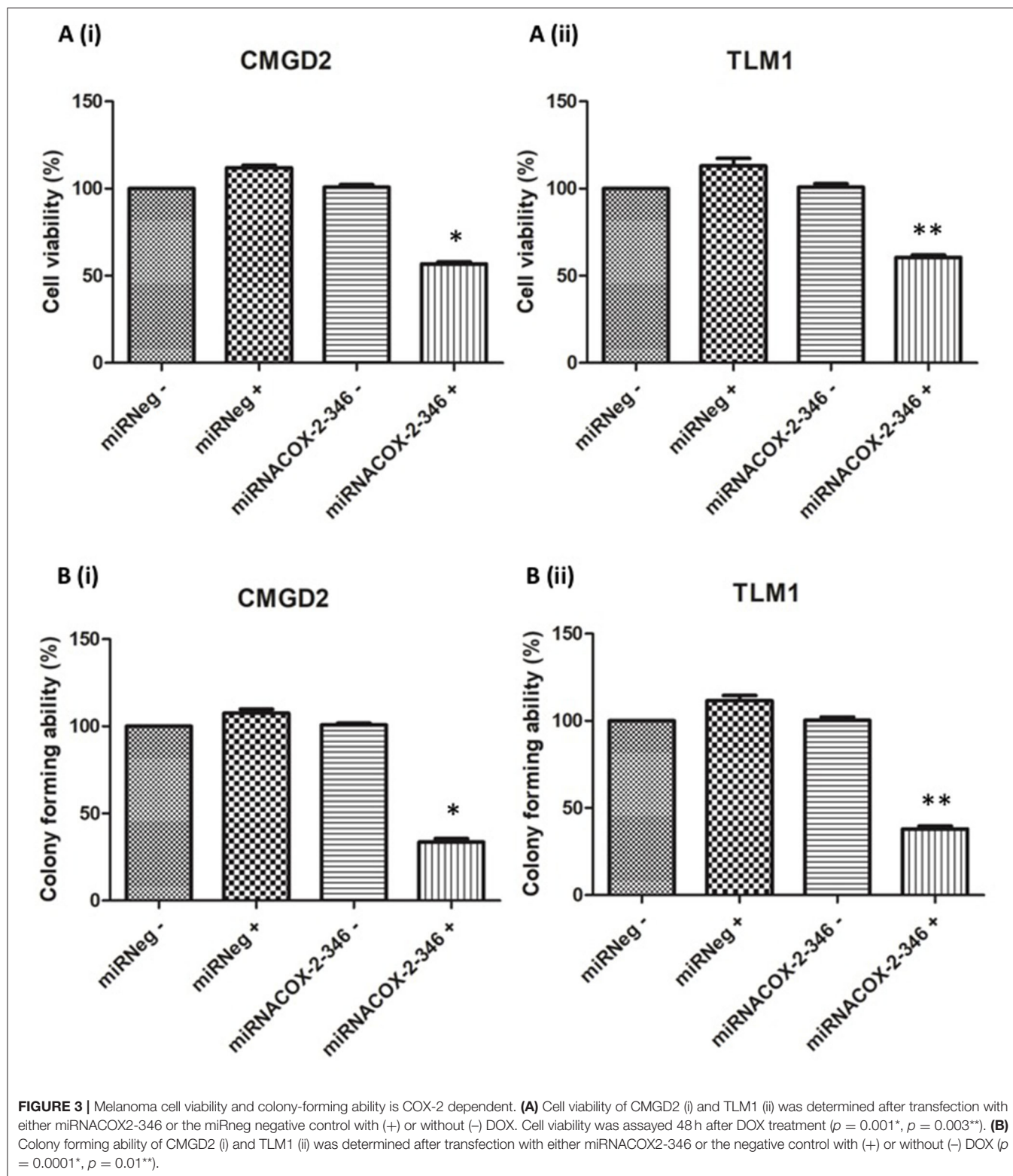

interestingly they showed that COX-2 may be important for tumour initiation whereas progression and malignancy is driven by COX-1 (35). This is consistent with previous work from

our lab showing that COX-2 is overexpressed in the canine osteosarcoma stem cells and that inhibition of COX-2 may be sufficient to inhibit tumour initiation (10). At what times,



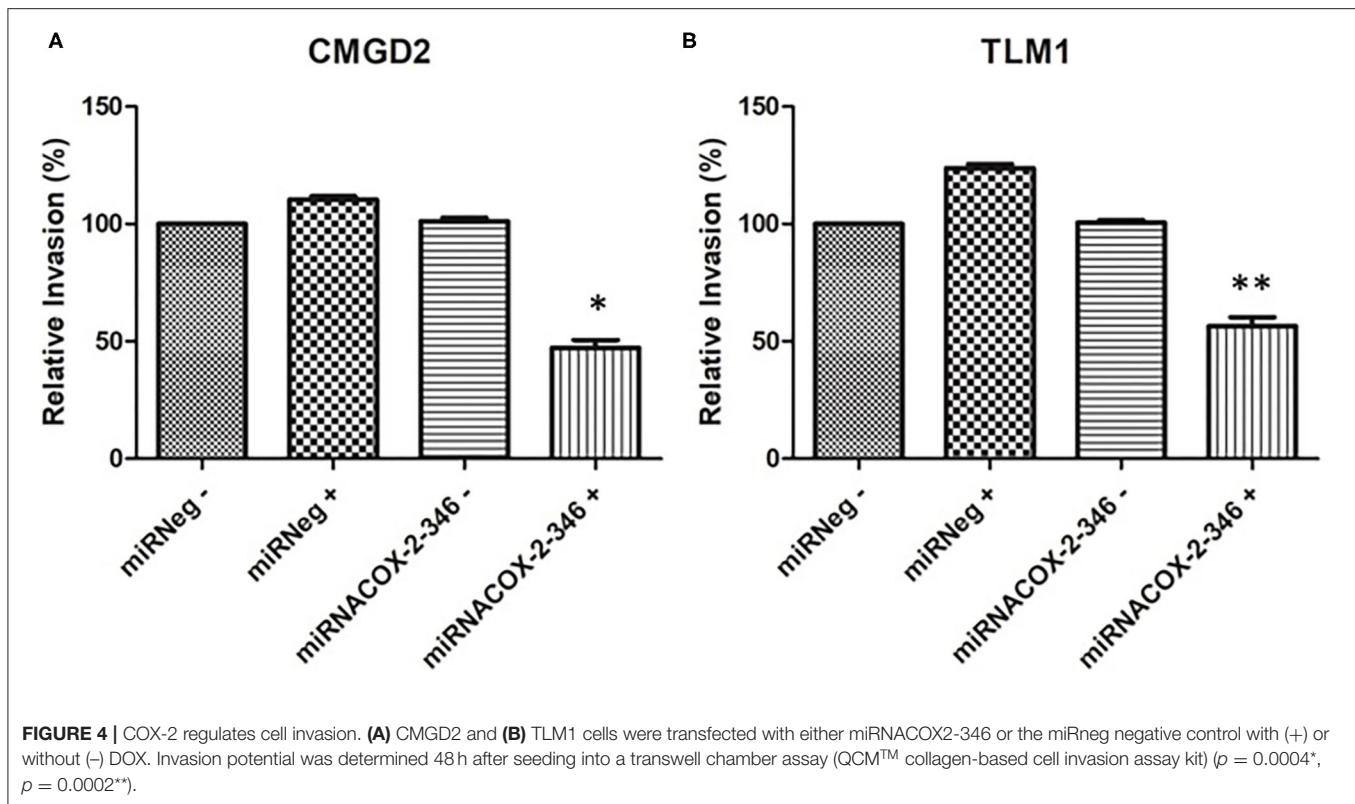

and in which sub-set of cells, COX-2 expression is required to promote tumourigenesis is unclear. A disadvantage of working with the canine model is a lack of the molecular tools to elucidate the varied roles of COX-2 in tumourigenesis. In this study we describe the creation of two canine melanoma cell lines in which COX-2 expression can be reversibly down-regulated by a doxycycline-inducible miRNA that targets the COX-2 transcript. The vector used has a red fluorescent reporter to allow investigators to assess the feasibility of the inducible system for the cell line specific applications. The ability to reversibly knock-down COX-2 gene expression allows for reversible manipulation of COX-2 expression at any time during tumour progression, in contrast to conventional COX-2 gene disruption strategies which permanently eliminate global COX-2 expression at all times. Here we utilised this system to show that, in the context of canine melanoma, COX-2 is required for cellular proliferation, migration and invasion. Previous studies, consistent with our data, have shown that, by immunohistochemical analysis of COX-2, there is a significant association between COX-2 levels and the proliferation status of cells within a tumour cell population (5, 7, 29, 31). Several studies have also revealed the inhibition of COX-2 by NSAIDs and COXIBs leads to a dose-dependent reduction in cell proliferation in a range of cancer cell lines (15, 36–38). Using CMGD2 and TLM1 cells we have shown that when COX-2 expression is knocked-down there is a significant decrease in cell proliferation and colony forming efficiency compared to the negative control. Although COX-2

has been observed to promote cell proliferation by regulating the activation of downstream oncogenic pathways (39), the underlying molecular mechanism of COX-2 driving cellular proliferation remains to be elucidated.

Melanoma is an aggressive and highly metastatic disease (28). The metastatic process involves the migration of a cell with tumour-initiating potential from the tumour microenvironment followed by the subsequent invasion and colonisation of a secondary site within the body. Here we showed that both the invasive capacity and migration potential of melanoma cells is dependent on COX-2. The epithelial-to-mesenchymal transition (EMT) is a key process involved in acquisition of metastatic potential in number of different types of cancer, including melanoma. During EMT of cancer cells, epithelial cells lose the apical-basal polarity and detach from surrounding cells and transition to invasive mesenchymal cells, which ultimately leads to the active entry of cancer cells into circulation (40). Previous studies have linked COX-2 to the EMT process: COX-2 overexpression has been associated with upregulation of mesenchymal markers and downregulation of epithelial markers (41); and in breast cancer, COX-2 induced production of PGE₂ inhibited Smad signalling thereby enhancing EMT progression and metastasis (42). Moreover, treatment with various COXIBs led to the reversion of EMT in several cancer cell lines (43, 44). EMT is a key mediator of cancer stem cell plasticity, where by non-cancer stem cells can dedifferentiate and acquire stem cell characteristics, and it is these cells that are responsible for



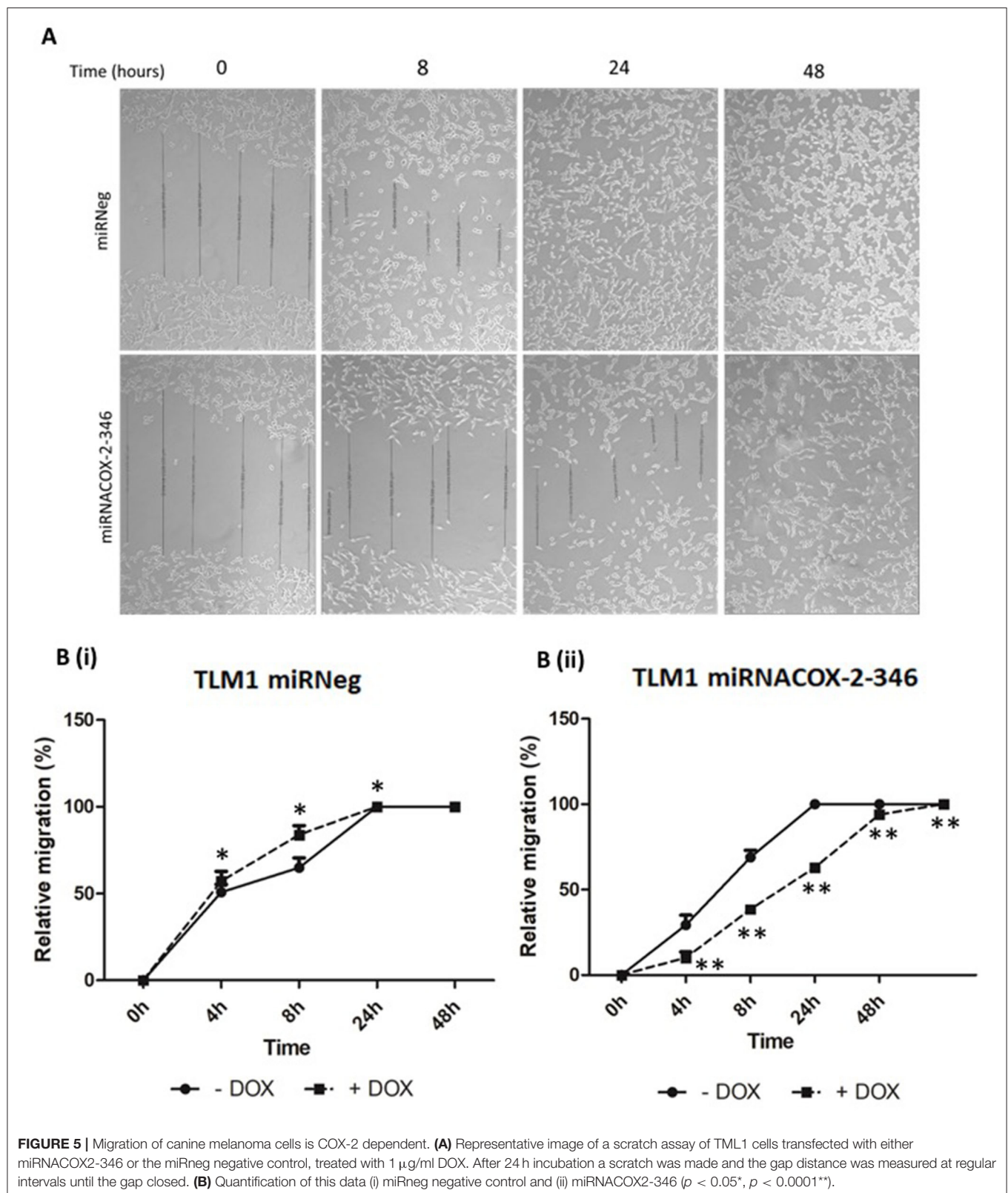

metastatic dissemination. Given that COX-2 has been shown to be overexpressed in cancer stem cells it is interesting to speculate that COX-2 may maintain the cancer stem cell population by

driving EMT. The presence of cancer stem cells in different melanoma cell lines and tumours has previously been reported for humans but not for dogs (45–48). To date an evaluation of the

role of COX-2 in melanoma stem cell biology has not yet been undertaken. By extension, future research should address the mechanistic role that COX-2/PGE₂ axis plays in melanoma biology and determining if pharmacological inhibition of COX-2 could prevent cancer stem cell survival, EMT and metastasis.

CONCLUSIONS

Our study provides empirical evidence that COX-2 protein expression is negatively correlated with a worse prognosis in canine patients with melanoma. Extensive clinical studies should be performed to determine the prognostic significance of COX-2 as a marker of canine melanoma. COX-2 is associated with almost all stages of tumour development including tumour initiation, immunosuppression, EMT and metastasis, which all contribute to therapeutic resistance. This is the first study to have developed and characterised a canine-specific DOX-inducible COX-2 miRNA vector. This is a valuable molecular tool for further understanding the mechanisms through which COX-2 effects melanoma progression. Here we have shown that cellular proliferation, invasion and migration are COX-2 dependent in an *in vitro* canine melanoma model. Further studies are required to establish COX-2 as a bona fide therapeutic target in the treatment of canine melanoma.

DATA AVAILABILITY STATEMENT

The original contributions presented in the study are included in the article/Supplementary Material, further inquiries can be directed to the corresponding author/s.

ETHICS STATEMENT

The animal study was reviewed and approved by Ethics Committee in Animal Experimentation (COMISSÃO DE ÉTICA NO USO DE ANIMAIS/UNIVERSIDADE FEDERAL DE MINAS GERAIS). Written informed consent was obtained from the owners for the participation of their animals in this study.

REFERENCES

1. Nishiya AT, Massoco CO, Felizzola CR, Perlmann E, Batschinski K, Tedardi MV, et al. Comparative aspects of canine melanoma. *Vet Sci.* (2016) 3:7. doi: 10.3390/vetsci3010007
2. Cummins DL, Cummins JM, Pantle H, Silverman MA, Leonard AL, Chanmugam A. Cutaneous malignant melanoma. *Mayo Clin Proc.* (2006) 81:500–7. doi: 10.4065/81.4.500
3. Marcus DM, Marcus RP, Prabhu RS, Owonikoko TK, Lawson DH, Switchenko J, et al. Rising incidence of mucosal melanoma of the head and neck in the united states. *J Skin Cancer.* (2012) 2012:231693. doi: 10.1155/2012/231693
4. van der Weyden L, Patton EE, Wood GA, Foote AK, Brenn T, Arends MJ, et al. Cross-species models of human melanoma. *J Pathol.* (2016) 238:152–65. doi: 10.1002/path.4632

AUTHOR CONTRIBUTIONS

LP wrote the manuscript with support from TS. TS and EF conducted and verified histological classification of patient samples. TS conducted all *in vitro* experiments. AD designed COX-2 miRNA expression vectors. LP and TS performed data analysis. All authors contributed to the article and approved the submitted version.

FUNDING

This research was supported by MRS (Medical Research Scotland), CAPES (Coordenação de Aperfeiçoamento de Pessoal de Nível Superior), CNPq (Conselho Nacional de Desenvolvimento e Pesquisa), and FAPEMIG (Fundação de amparo à pesquisa do Estado de Minas Gerais). AD acknowledges funding from the Daphne Jackson Trust (Grant No. J33654).

ACKNOWLEDGMENTS

We thank Mrs Rhona Muirhead for technical assistance and Dr. Peter Hohenstein for help designing the vectors.

SUPPLEMENTARY MATERIAL

The Supplementary Material for this article can be found online at: <https://www.frontiersin.org/articles/10.3389/fvets.2021.633170/full#supplementary-material>

Supplementary Figure 1 | Panel of negative and positive controls of immunohistochemistry. **(A)** Cutaneous melanoma, negative control. Ki-67 marker. Giemsa counterstain **(B)** Cutaneous melanoma, positive internal control. Ki-67 staining in the nucleus of epidermal cells. DAB staining of chromogen. Giemsa counterstain. **(C)** Cutaneous melanoma, negative control. Melan-A marker. Giemsa counterstain. **(D)** Cutaneous melanoma, positive internal control. Melan-A staining in the cytoplasm of melanocytes cells of the epidermis. DAB staining of chromogen. Giemsa counterstain. **(E)** Cutaneous melanoma. Melanoma Antigen (PNL-2) marker. Giemsa counterstain. **(F)** Cutaneous melanoma. Melanoma Antigen (PNL-2) staining in the cytoplasm of melanocytes cells of the epidermis. DAB staining of chromogen. Giemsa counterstain **(G)** Mucosal Melanoma, negative control. COX-2 marker. Giemsa counterstain. **(H)** Cutaneous melanoma, positive internal control. COX-2 staining in inflammatory cells. DAB staining to chromogen. Giemsa counterstain. All images are objective 40x. Scale bar represents 40 μM.

5. Becker MR, Siegelin MD, Rempel R, Enk AH, Gaiser T. Cox-2 expression in malignant melanoma: a novel prognostic marker? *Melanoma Res.* (2009) 19:8–16. doi: 10.1097/CMR.0b013e32831d7f52
6. Tudor DV, Baldea I, Lupu M, Kacso T, Kutasi E, Hopartean A, et al. Cox-2 as a potential biomarker and therapeutic target in melanoma. *Cancer Biol Med.* (2020) 17:20–31. doi: 10.20892/j.issn.2095-3941.2019.0339
7. Martinez CM, Penafiel-Verdu C, Vilafranca M, Ramirez G, Mendez-Gallego M, Buendia AJ, et al. Cyclooxygenase-2 expression is related with localization, proliferation, and overall survival in canine melanocytic neoplasms. *Vet Pathol.* (2011) 48:1204–11. doi: 10.1177/0300985810396517
8. Pang LY, Hurst EA, Argyle DJ. Cyclooxygenase-2: a role in cancer stem cell survival and repopulation of cancer cells during

- therapy. *Stem Cells Int.* (2016) 2016:2048731. doi: 10.1155/2016/2048731
9. Patrignani P, Patrono C. Cyclooxygenase inhibitors: from pharmacology to clinical read-outs. *Biochim Biophys Acta.* (2015) 1851:422–32. doi: 10.1016/j.bbaplp.2014.09.016
 10. Pang LY, Gatenby EL, Kamida A, Whitelaw BA, Hupp TR, Argyle DJ. Global gene expression analysis of canine osteosarcoma stem cells reveals a novel role for cox-2 in tumour initiation. *PLoS ONE.* (2014) 9:e83144. doi: 10.1371/journal.pone.0083144
 11. Chan AT, Ogino S, Fuchs CS. Aspirin use and survival after diagnosis of colorectal cancer. *JAMA.* (2009) 302:649–58. doi: 10.1001/jama.2009.1825
 12. Hussain M, Javeed A, Ashraf M, Al-Zaubai N, Stewart A, Mukhtar MM. Non-steroidal anti-inflammatory drugs, tumour immunity and immunotherapy. *Pharmacol Res.* (2012) 66:7–18. doi: 10.1016/j.phrs.2012.02.003
 13. Rayburn ER, Ezell SJ, Zhang R. Anti-inflammatory agents for cancer therapy. *Mol Cell Pharmacol.* (2009) 1:29–43. doi: 10.4255/mcpharmacol.09.05
 14. Korotkova M, Jakobsson PJ. Characterization of microsomal prostaglandin synthase 1 inhibitors. *Basic Clin Pharmacol Toxicol.* (2014) 114:64–9. doi: 10.1111/bcpt.12162
 15. Hurst EA, Pang LY, Argyle DJ. The selective cyclooxygenase-2 inhibitor mavacoxib (trocoxil) exerts anti-tumour effects *in vitro* independent of cyclooxygenase-2 expression levels. *Vet Comp Oncol.* (2019) 17:194–207. doi: 10.1111/vco.12470
 16. Pires I, Garcia A, Prada J, Queiroga FL. Cox-1 and cox-2 expression in canine cutaneous, oral and ocular melanocytic tumours. *J Comp Pathol.* (2010) 143:142–9. doi: 10.1016/j.jcpa.2010.01.016
 17. Gregorio H, Raposo TP, Queiroga FL, Prada J, Pires I. Investigating associations of cyclooxygenase-2 expression with angiogenesis, proliferation, macrophage and t-lymphocyte infiltration in canine melanocytic tumours. *Melanoma Res.* (2016) 26:338–47. doi: 10.1097/CMR.0000000000000262
 18. Seo KW, Coh YR, Rebhun RB, Ahn JO, Han SM, Lee HW, et al. Antitumor effects of celecoxib in cox-2 expressing and non-expressing canine melanoma cell lines. *Res Vet Sci.* (2014) 96:482–6. doi: 10.1016/j.rvsc.2014.03.003
 19. Goldschmidt MH, Stannard AA, Tschärner C, Walder EJ, Yager JA. *Histological Classification of Epithelial and Melanocytic Tumors of the Skin of Domestic Animals.* 2nd ed. Washington, DC: Armed Forces Institute of Pathology, American Registry of Pathology (1998).
 20. Meuten DJ, Moore FM, George JW. Mitotic count and the field of view area: time to standardize. *Vet Pathol.* (2016) 53:7–9. doi: 10.1177/0300985815593349
 21. Smedley RC, Spangler WL, Esplin DG, Kitchell BE, Bergman PJ, Ho HY, et al. Prognostic markers for canine melanocytic neoplasms: a comparative review of the literature and goals for future investigation. *Vet Pathol.* (2011) 48:54–72. doi: 10.1177/0300985810390717
 22. Silveira TL, Veloso ES, Gonçalves, I.N.N.; Ferreira E. Use of giemsa staining for the immunohistochemical counterstaining in canine melanomas: an “old and forgotten” method. *Braz J Vet Pathol.* (2020) 13:17–20. doi: 10.24070/bjvp.1983-0246.v13i1p17-20
 23. Smedley RC, Lamoureux J, Sledge DG, Kiupel M. Immunohistochemical diagnosis of canine oral amelanotic melanocytic neoplasms. *Vet Pathol.* (2011) 48:32–40. doi: 10.1177/0300985810387447
 24. Lavalie GE, Bertagnolli AC, Tavares WL, Cassali GD. Cox-2 expression in canine mammary carcinomas: correlation with angiogenesis and overall survival. *Vet Pathol.* (2009) 46:1275–80. doi: 10.1354/vp.08-VP-0226-C-FL
 25. Livak KJ, Schmittgen TD. Analysis of relative gene expression data using real-time quantitative pcr and the 2(-delta delta c(t)) method. *Methods.* (2001) 25:402–8. doi: 10.1006/meth.2001.1262
 26. Brozyna AA, Jozwicki W, Carlson JA, Slominski AT. Melanogenesis affects overall and disease-free survival in patients with stage iii and iv melanoma. *Hum Pathol.* (2013) 44:2071–4. doi: 10.1016/j.humpath.2013.02.022
 27. Mihajlovic M, Vlajkovic S, Jovanovic P, Stefanovic V. Primary mucosal melanomas: a comprehensive review. *Int J Clin Exp Pathol.* (2012) 5:739–53.
 28. Rastrelli M, Tropea S, Rossi CR, Alaibac M. Melanoma: epidemiology, risk factors, pathogenesis, diagnosis and classification. *In Vivo.* (2014) 28:1005–11.
 29. Denkert C, Kobel M, Berger S, Siegert A, Leclerc A, Trefzer U, et al. Expression of cyclooxygenase 2 in human malignant melanoma. *Cancer Res.* (2001) 61:303–8.
 30. Goulet AC, Einspahr JG, Alberts DS, Beas A, Burk C, Bhattacharyya A, et al. Analysis of cyclooxygenase 2 (cox-2) expression during malignant melanoma progression. *Cancer Biol Ther.* (2003) 2:713–8. doi: 10.4161/cbt.2.6.627
 31. de Souza do Nascimento J, Carlos R, Delgado-Azanero W, Mosqueda Taylor A, de Almeida OP, Romanach MJ, et al. Immunohistochemical expression of cyclooxygenase-2 (cox-2) in oral nevi and melanoma. *J Oral Pathol Med.* (2016) 45:440–3. doi: 10.1111/jop.12385
 32. Wang ZM, Liu J, Liu HB, Ye M, Zhang YF, Yang DS. Abnormal cox2 protein expression may be correlated with poor prognosis in oral cancer: a meta-analysis. *Biomed Res Int.* (2014) 2014:364207. doi: 10.1155/2014/364207
 33. Mohammed SI, Khan KN, Sellers RS, Hayek MG, DeNicola DB, Wu L, et al. Expression of cyclooxygenase-1 and 2 in naturally-occurring canine cancer. *Prostaglandins Leukot Essent Fatty Acids.* (2004) 70:479–83. doi: 10.1016/j.plefa.2003.10.002
 34. Silveira TL, Veloso ES, Gonçalves, I.N.N.; Costa RF, Rodrigues MA, Cassali GD, et al. Cyclooxygenase-2 expression is associated with infiltration of inflammatory cells in oral and skin canine melanomas. *Vet Comp Oncol.* (2020) 18:727–38. doi: 10.1111/vco.12601
 35. Yang WL, Cai KQ, Smedberg JL, Smith ER, Klein-Szanto A, Hamilton TC, et al. A reduction of cyclooxygenase 2 gene dosage counters the ovarian morphological aging and tumor phenotype in wv mice. *Am J Pathol.* (2007) 170:1325–36. doi: 10.2353/ajpath.2007.060769
 36. Chan MW, Wong CY, Cheng AS, Chan VY, Chan KK, To KF, et al. Targeted inhibition of cox-2 expression by rna interference suppresses tumor growth and potentiates chemosensitivity to cisplatin in human gastric cancer cells. *Oncol Rep.* (2007) 18:1557–62. doi: 10.3892/or.18.6.1557
 37. Nakanishi Y, Kamijo R, Takizawa K, Hatori M, Nagumo M. Inhibitors of cyclooxygenase-2 (cox-2) suppressed the proliferation and differentiation of human leukaemia cell lines. *Eur J Cancer.* (2001) 37:1570–8. doi: 10.1016/S0959-8049(01)00160-5
 38. Pang LY, Argyle SA, Kamida A, Morrison KO, Argyle DJ. The long-acting cox-2 inhibitor mavacoxib (trocoxil) has anti-proliferative and pro-apoptotic effects on canine cancer cell lines and cancer stem cells *in vitro*. *BMC Vet Res.* (2014) 10:184. doi: 10.1186/PREACCEPT-9511370941246208
 39. Sobolewski C, Cerella C, Dicato M, Ghibelli L, Diederich M. The role of cyclooxygenase-2 in cell proliferation and cell death in human malignancies. *Int J Cell Biol.* (2010) 2010:215158. doi: 10.1155/2010/215158
 40. Cervantes-Arias A, Pang LY, Argyle DJ. Epithelial-mesenchymal transition as a fundamental mechanism underlying the cancer phenotype. *Vet Comp Oncol.* (2013) 11:169–84. doi: 10.1111/j.1476-5829.2011.00313.x
 41. Bocca C, Ievoli M, Autelli R, Motta M, Mosso L, Torchio B, et al. Expression of cox-2 in human breast cancer cells as a critical determinant of epithelial-to-mesenchymal transition and invasiveness. *Expert Opin Ther Targets.* (2014) 18:121–35. doi: 10.1517/14728222.2014.860447
 42. Neil JR, Johnson KM, Nemenoff RA, Schiemann WP. Cox-2 inactivates smad signaling and enhances emt stimulated by tgf-beta through a pge2-dependent mechanisms. *Carcinogenesis.* (2008) 29:2227–35. doi: 10.1093/carcin/bgn202
 43. Fujii R, Imanishi Y, Shibata K, Sakai N, Sakamoto K, Shigetomi S, et al. Restoration of e-cadherin expression by selective cox-2 inhibition and the clinical relevance of the epithelial-to-mesenchymal transition in head and neck squamous cell carcinoma. *J Exp Clin Cancer Res.* (2014) 33:40. doi: 10.1186/1756-9966-33-40
 44. Liu XJ, Chen ZF, Li HL, Hu ZN, Liu M, Tian AP, et al. Interaction between cyclooxygenase-2, snail, and e-cadherin in gastric cancer cells. *World J Gastroenterol.* (2013) 19:6265–71. doi: 10.3748/wjg.v19.i37.6265
 45. Fang D, Nguyen TK, Leishear K, Finko R, Kulp AN, Hotz S, et al. A tumorigenic subpopulation with stem cell properties in melanomas. *Cancer Res.* (2005) 65:9328–37. doi: 10.1158/0008-5472.CAN-05-1343
 46. Monzani E, Facchetti F, Galmozzi E, Corsini E, Benetti A, Cavazzini C, et al. Melanoma contains cd133 and abcg2 positive

- cells with enhanced tumorigenic potential. *Eur J Cancer*. (2007) 43:935–46. doi: 10.1016/j.ejca.2007.01.017
47. Perego M, Tortoreto M, Tragni G, Mariani L, Deho P, Carbone A, et al. Heterogeneous phenotype of human melanoma cells with *in vitro* and *in vivo* features of tumor-initiating cells. *J Invest Dermatol*. (2010) 130:1877–86. doi: 10.1038/jid.2010.69
 48. Schatton T, Murphy GF, Frank NY, Yamaura K, Waaga-Gasser AM, Gasser M, et al. Identification of cells initiating human melanomas. *Nature*. (2008) 451:345–9. doi: 10.1038/nature06489

Conflict of Interest: The authors declare that the research was conducted in the absence of any commercial or financial relationships that could be construed as a potential conflict of interest.

Publisher's Note: All claims expressed in this article are solely those of the authors and do not necessarily represent those of their affiliated organizations, or those of the publisher, the editors and the reviewers. Any product that may be evaluated in this article, or claim that may be made by its manufacturer, is not guaranteed or endorsed by the publisher.

Copyright © 2021 Silveira, Pang, Di Domenico, Veloso, Silva, Puerto, Ferreria and Argyle. This is an open-access article distributed under the terms of the Creative Commons Attribution License (CC BY). The use, distribution or reproduction in other forums is permitted, provided the original author(s) and the copyright owner(s) are credited and that the original publication in this journal is cited, in accordance with accepted academic practice. No use, distribution or reproduction is permitted which does not comply with these terms.