



THE UNIVERSITY *of* EDINBURGH

## Edinburgh Research Explorer

### **Intracranial carotid calcification on cranial computed tomography: visual scoring methods, semiautomated scores, and volume measurements in patients with stroke**

**Citation for published version:**

Subedi, D, Zishan, UM, Chappell, F, Gregoriades, ML, Sudlow, C, Sellar, R & Wardlaw, J 2015, 'Intracranial carotid calcification on cranial computed tomography: visual scoring methods, semiautomated scores, and volume measurements in patients with stroke', *Stroke*, vol. 46, pp. 2504-2509.  
<https://doi.org/10.1161/STROKEAHA.115.009716>

**Digital Object Identifier (DOI):**

[10.1161/STROKEAHA.115.009716](https://doi.org/10.1161/STROKEAHA.115.009716)

**Link:**

[Link to publication record in Edinburgh Research Explorer](#)

**Document Version:**

Publisher's PDF, also known as Version of record

**Published In:**

Stroke

**Publisher Rights Statement:**

This is an open access article under the terms of the Creative Commons Attribution License, which permits use, distribution, and reproduction in any medium, provided that the original work is properly cited.

**General rights**

Copyright for the publications made accessible via the Edinburgh Research Explorer is retained by the author(s) and / or other copyright owners and it is a condition of accessing these publications that users recognise and abide by the legal requirements associated with these rights.

**Take down policy**

The University of Edinburgh has made every reasonable effort to ensure that Edinburgh Research Explorer content complies with UK legislation. If you believe that the public display of this file breaches copyright please contact [openaccess@ed.ac.uk](mailto:openaccess@ed.ac.uk) providing details, and we will remove access to the work immediately and investigate your claim.



## Intracranial Carotid Calcification on Cranial Computed Tomography Visual Scoring Methods, Semiautomated Scores, and Volume Measurements in Patients With Stroke

Deepak Subedi, FRCR; Umme Sara Zishan, MBBS; Francesca Chappell, PhD; Maria-Lena Gregoriades, FRCR; Cathie Sudlow, DPhil; Robin Sellar, FRCR; Joanna Wardlaw, FRCR, MD

**Background and Purpose**—Intracranial internal carotid artery calcification is associated with cerebrovascular risk factors and stroke, but few quantification methods are available. We tested the reliability of visual scoring, semiautomated Agatston score, and calcium volume measurement in patients with recent stroke.

**Methods**—We used scans from a prospective hospital stroke registry and included patients with anterior circulation ischemic stroke or transient ischemic stroke whose noncontrast cranial computed tomographic scans were available electronically. Two raters measured semiautomated quantitative Agatston score, and calcium volume, and performed qualitative visual scoring using the original 4-point Woodcock score and a modified Woodcock score, where each image on which the internal carotid arteries appeared was scored and the slice scores summed.

**Results**—Intra- and interobserver coefficient of variations were 8.8% and 16.5% for Agatston, 8.8% and 15.5% for calcium volume, and 5.7% and 5.4% for the modified Woodcock visual score, respectively. The modified Woodcock visual score correlated strongly with both Agatston and calcium volume quantitative measures (both  $R^2=0.84$ ;  $P<0.0001$ ); calcium volume increased by 0.47-mm/point increase in modified Woodcock visual score. Intracranial internal carotid artery calcification increased with age by all measures (eg, visual score, Spearman  $\rho=0.4$ ;  $P=0.005$ ).

**Conclusions**—Visual scores correlate highly with quantitative intracranial internal carotid artery calcification measures, with excellent observer agreements. Visual intracranial internal carotid artery scores could be a rapid and practical method for epidemiological studies. (*Stroke*. 2015;46:00-00. DOI: 10.1161/STROKEAHA.115.009716.)

**Key Words:** calcification, physiologic ■ carotid artery, internal ■ epidemiological studies ■ risk factors ■ stroke

Stroke is the second most common cause of death worldwide and commonest cause of dependency in adults.<sup>1</sup> Atherosclerosis of the cervical carotid arteries is an established cause of ipsilateral ischemic stroke, and vascular calcification is an indicator of advanced atherosclerosis.<sup>2</sup> Vascular calcification can be quantified noninvasively on a computed tomographic (CT) scan.<sup>3-5</sup>

Coronary artery calcification is an established marker of cardiovascular disease and is an independent predictor of future myocardial infarction.<sup>6</sup> Agatston coronary calcium scoring is a screening test that uses computational image analysis to quantify coronary calcium to test for coronary artery disease.<sup>7,8</sup> It has a sensitivity of >90% for detection of significant coronary arterial stenosis.<sup>9,10</sup> The widespread adoption of

Agatston coronary artery calcium scoring to screen cardiovascular disease opens the possibility of developing a similar tool for internal carotid artery (ICA) calcium scoring to predict ischemic stroke.

Several methods for assessing intracranial ICA calcium on brain CT have been described (Table 1; Table I in the online-only Data Supplement). Most used visual qualitative or semiquantitative scoring with only a few using specific software to obtain semiautomated quantitative measures. Quantitative methods need to be rapid, relevant, and reliable if they are to be used in large epidemiological studies, eg, to test the independent prognostic value of intracranial ICA calcification in prediction of stroke.

The purpose of this study was to test the inter- and intra-observer reliability and practicality of 2 visual calcium scoring

Received April 27, 2015; final revision received July 9, 2015; accepted July 9, 2015.

From the Department of Clinical Radiology, Royal Infirmary of Edinburgh, Edinburgh, United Kingdom (D.S., U.S.Z., M.-L.G.); Centre for Clinical Brain Sciences, University of Edinburgh, Edinburgh, United Kingdom (F.C., C.S., R.S., J.W.); and Brain Research Imaging Centre, Scottish Imaging Network—A Platform for Scientific Excellence (SINAPSE) Collaboration, Edinburgh, United Kingdom (R.S., J.W.).

The online-only Data Supplement is available with this article at <http://stroke.ahajournals.org/lookup/suppl/doi:10.1161/STROKEAHA.115.009716/-/DC1>.

Correspondence to Joanna Wardlaw, MD, Division of Neuroimaging Science, Centre for Clinical Brain Sciences, University of Edinburgh, Chancellor's Bldg, 49 Little France Crescent, Little France, Edinburgh EH16 4SB, United Kingdom. E-mail [Joanna.Wardlaw@ed.ac.uk](mailto:Joanna.Wardlaw@ed.ac.uk)

© 2015 The Authors. *Stroke* is published on behalf of the American Heart Association, Inc., by Wolters Kluwer. This is an open access article under the terms of the [Creative Commons Attribution](http://creativecommons.org/licenses/by/4.0/) License, which permits use, distribution, and reproduction in any medium, provided that the original work is properly cited.

*Stroke* is available at <http://stroke.ahajournals.org>

DOI: 10.1161/STROKEAHA.115.009716

methods and 2 semiautomated methods of quantifying ICA calcification in patients with recent stroke.

## Methods

### Study Population

We used data from prospectively recruited consecutive patients from the Edinburgh Stroke Study (ESS), who presented with anterior circulation stroke or TIA and underwent cranial CT. Briefly, ESS was a prospective, hospital-based register of 2160 stroke and TIA in- and out-patients, recruited between 2002 and 2005. All patients were assessed by stroke physicians to determine diagnosis. Both Lothian Research Ethics Committee and NHS Research and Development Department approved ESS.

To obtain representative data for the present analysis, we identified patients enrolled in the ESS in 2004 and 2005, excluding those with posterior circulation or hemorrhagic stroke. This yielded 499 patients. The most recent 132 of these patients with retrievable cranial CT scans were extracted for the study. Of these 132 patients, 71 had a gantry-tilted CT data set (which could not be used for Agatston scoring) and 7 had incomplete digital data (no posterior fossa images thus omitting the intracranial ICA), leaving 54 patients as the final study population.

### CT Protocol

Patients had cranial CT scans at first presentation with stroke or TIA on a Siemens Sensation 16 (16-slice CT scanner) at 120 kV and 294 mAs with sequential acquisition at section width of 3 mm for posterior fossa and 9 mm for the supratentorium. In all cases, the intracranial ICA was imaged at 3-mm section width.

Calcium scoring was done on each ICA separately, from the petrous apex to the terminal bifurcation, using 4 different methods: 2 semiautomated and 2 visual, as described below.

### Semiautomated Quantitative Calcium Scoring

The digital image data were transferred to Vitrea 2 workstation (Vital Images Inc, Plymouth, MN), and semiautomated coronary calcium scoring software (VScore) was used to calculate Agatston calcium score and calcium volume.

**Agatston Score.** To calculate Agatston score, the software identifies calcifications in the arteries within a region of interest (Figure 1A) in every slice as areas with density  $>130$  HU. At least 3 contiguous pixels with  $HU > 130$  are registered as calcification. Area of each of these calcifications is multiplied by a cofactor, which depends on the peak density of the individual plaque (130–199  $HU=1$ ; 200–299  $HU=2$ ; 300–399  $HU=3$ ; and  $>400$   $HU=4$ ). Thus, Agatston score is a measure of calcification weighted to a cofactor of peak density of individual plaques. Care was taken to draw the region of interest

(Figure 1A) around carotid calcifications on bone window setting to exclude bone from the region of interest, and the readers were allowed to manipulate the window level and width to avoid contamination from adjacent bone. Each ICA was assessed from the petrous apex to the terminal bifurcation (cavernous and supraclinoid portions). Agatston scores for right and left intracranial ICA and the combined total of right and left scores were calculated. The petrous portion of ICA was not assessed because of its close proximity to the bone limited the ability to draw a region of interest around calcifications without including the surrounding bone.

**Calcium Volume.** The software used to calculate Agatston score also provided an isotropically interpolated calcium volume, measured in cubic millimeter, by calculating the products of numbers of voxels with attenuation  $>130$  HU and summing the total voxel volumes. This calcium volume was recorded for both right and left ICAs separately.

Two raters independently and blindly performed Agatston score and calcium volume measurement on each patient. The raters were radiology trainees with a minimum of 4 years of general training that included neuroradiology. Apart from learning to use the software, no additional special training was given. The first rater performed all measurements twice; the second rater performed all measurements once. First rater performed each of the 2 measurements 1 week apart to avoid memory bias. The raters were blinded to each other's scores and all clinical/other data.

### Qualitative Visual Calcium Scores

For qualitative visual scoring, we used 2 methods: Woodcock visual scoring and a modified version of the Woodcock visual scoring. The Woodcock Visual Scoring (Table 1)<sup>16</sup> originally characterized the ICA siphon calcification as absent, mild (thin, discontinuous), moderate (thin, continuous or thick, discontinuous), or severe (thick, continuous) on axial CT. Woodcock method has demonstrated excellent inter- and intrarater agreements<sup>16</sup> and is more straightforward and less time consuming than some of the other visual methods previously described (Table 1; Table 1 online-only Data Supplement). In the Modified Woodcock Visual Scoring (Table 1; Figure 1B), we modified Woodcock's visual scoring method to provide a more detailed assessment of the burden of calcification in each ICA while retaining speed and practicality. In this modification, we assigned a number to the severity of calcification (0 for no calcification; 1 for thin, discontinuous calcification; 2 for thin, continuous or thick, discontinuous calcification; and 3 for thick, continuous calcification) on each axial CT slice. The number assigned for each axial slice was summed to create a total score for each ICA.

**Table 1. Calcium Visual Scoring Methods in the Literature**

Scale	Studies
Binary (absent or present)	Ptak et al, <sup>11</sup> Chen et al, <sup>12</sup> Bugnicourt et al <sup>13</sup>
3 points (1: thin, discontinuous or punctuate; 2: thin, continuous or thick, discontinuous; 3: thick, continuous or tubular)	Savy et al, <sup>14</sup> Suzuki et al <sup>15</sup>
4 points (absent, mild, moderate, and severe)	Woodcock et al, <sup>16*</sup> Erbay et al, <sup>17</sup> Erbay et al, <sup>18</sup> Bleeker et al <sup>19</sup>
5 points (0: none, 1: stippled, 2: thin, continuous or thick, discontinuous, 3: thick, continuous, and 4: double tracts)	Babiarz et al, <sup>20</sup> Hong et al 2011, <sup>21</sup> Kassab et al <sup>22</sup>
Multiple scales used	Ahn et al <sup>23</sup>

\*The Woodcock score considers all slices on which the internal carotid artery is visible and assigns the closest fitting category. The Modified Woodcock score applies the numeric score for each slice and sums the scores to provide a total score per side; both sides can be combined. Additional study details are available in Table 1 in the online-only Data Supplement.



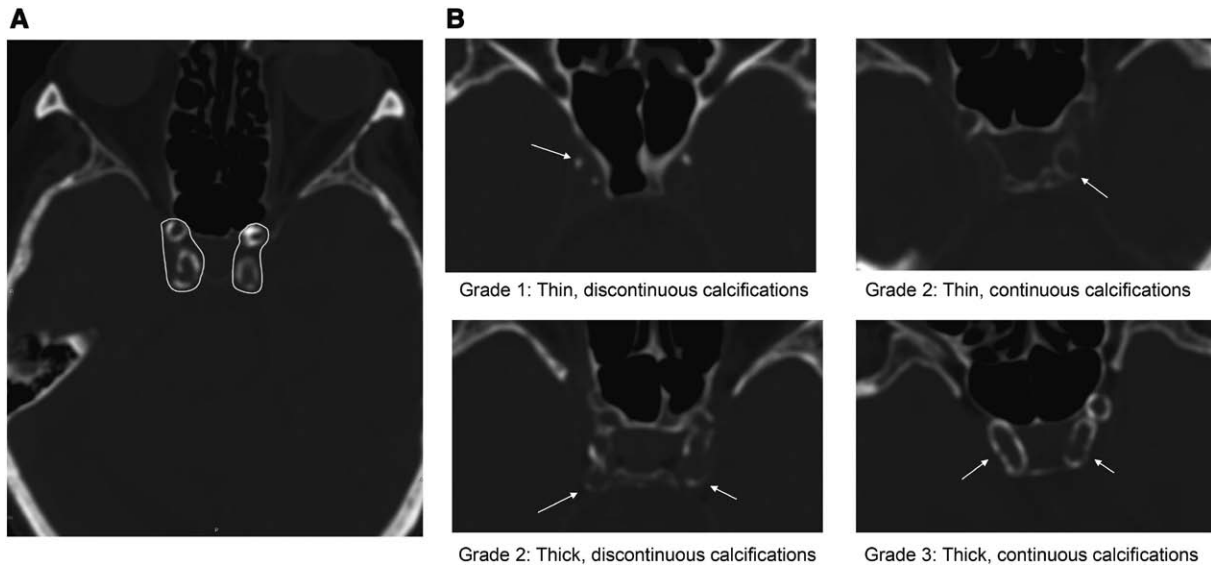

**Figure 1.** **A**, Measurement of internal carotid artery (ICA) calcification by semiquantitative methods. A region of interest is drawn around the calcified artery in a wide window setting, from the petrous apex to the internal carotid bifurcation. **B**, Modified Woodcock visual calcium score. Data derived from Woodcock et al.<sup>16</sup> Assessment done per side on each slice and then the slice scores are summed to give an overall calcium grade for each ICA.<sup>16</sup>

For the 2 visual methods, the CT images were viewed on a Carestream PACS workstation (Carestream Health, Rochester, NY), using a fixed bone window setting (window level 800 and window width 2000) without manipulation of the window level or width. As with semiautomated scoring, the segment of each ICA from the petrous apex to the ICA bifurcation was assessed.

Two raters performed both the Woodcock and the modified Woodcock visual calcium scores on each subject. The modified Woodcock score was performed first followed by Woodcock score. The first rater performed the visual scores twice (at least 1 week apart), and second rater performed the visual scores once.

### Statistical Analysis

We performed all numeric analyses with SPSS version 14.0. We calculated intra- and interobserver agreement using the coefficient of variation, Bland–Altman method for continuous variables, and  $\kappa$  for categorical variables. We correlated visual scores, Agatston, and calcium volume using Spearman  $\rho$ . Plots of Agatston score or calcium volume and modified Woodcock visual score suggested nonlinear relationships. We investigated this nonlinearity with transformations and linear regression, using linear regression model diagnostics (scatter plots, QQ plots, and residual plots) to check for linearity. We used cube root as the transformation for calcium volume and Agatston score because this can be interpreted as a length if the raw data can be interpreted as a volume. All transformations, regression analyses, and graphs used R 2.13.1 (<http://cran.r-project.org/>)

### Results

The sample included 54 CT scans, from 30 men (56%) and 24 women (44%), mean age 76 (range, 45–92) years.

The mean Agatston score was 372 (SD $\pm$ 354) right, 357 (SD $\pm$ 309) left, and 729 (SD $\pm$ 644) combined right left. The mean calcium volume (mm<sup>3</sup>) was 298.5 (SD $\pm$ 268) right, 289 (SD $\pm$ 232) left, and 588 (SD $\pm$ 487) combined right left. The median modified Woodcock visual score was 7.0 (range, 0–15) right, 7.0 (range, 0–13) left, and 14.0 (range, 0–28) combined right left. The most frequent Woodcock score was moderate for both right and left.

The intra- and interobserver measures of agreement for Agatston score, calcium volume, and modified and original Woodcock visual scores are presented in Table 2. The absolute difference between observers was low for Agatston score, calcium volume, and modified Woodcock visual score and was not influenced by the amount of calcification, as shown on Bland–Altman plots (Figures I and II in the online-only Data Supplement).

The Woodcock score correlated well with (Table 2) the Agatston score (right: Spearman  $\rho=0.81$ ,  $P=0.01$  and left: Spearman  $\rho=0.79$ ;  $P=0.01$ ), calcium volume (right: Spearman  $\rho=0.81$ ;  $P=0.01$  and left: Spearman  $\rho=0.80$ ;  $P=0.01$ ), and modified Woodcock score (Figures I and II in the online-only Data Supplement; right: Spearman  $\rho=0.81$ ;  $P=0.01$  and left: Spearman  $\rho=0.83$ ;  $P=0.01$ ). The total modified Woodcock visual score (combined left and right) also correlated well with total Agatston score and total calcium volume (Figure 2; Spearman  $\rho=0.89$ ;  $P=0.01$  and Spearman  $\rho=0.91$ ;  $P=0.01$ , respectively). The cube root transformation of Agatston score and calcium volume successfully linearized the relationships with the modified Woodcock visual score (Figure IIIA and IIIB in the online-only Data Supplement). All linear regression model diagnostics were satisfactory. This translated to an increase in calcium volume of 0.476 mm (95% confidence interval, 0.368–0.466;  $P<0.0001$ ) for each point increase in the modified Woodcock visual score.

Increasing age was associated with higher Agatston score (combined left and right, Spearman  $\rho=0.31$ ;  $P=0.05$ ), higher calcium volume (combined left and right: Spearman  $\rho=0.33$ ;  $P=0.05$ ), and higher modified Woodcock visual calcium score (combined left and right: Spearman  $\rho=0.38$ ;  $P=0.01$ ).

### Discussion

We tested an existing, simple visual ICA calcification score against the computational Agatston score, calcium volume,



**Table 2. Comparison of Observers: Semiautomated Calcium Measures and Visual Calcium Scores**

Measurement	Right ICA	Left ICA	Combined Right and Left ICA
Rater A intraobserver coefficient of variation, %			
Agatston score	9.80	13.80	8.80
Calcium volume	9.10	13.60	8.80
Modified Woodcock visual score	6.90	7.50	5.70
Rater A 1st reading vs rater B, interobserver coefficient of variation, %			
Agatston score	19.80	17.70	16.50
Calcium volume	18.70	15.60	15.50
Modified Woodcock visual score	7.10	7.20	5.40
Rater A 2nd reading vs rater B interobserver coefficient of variation, %			
Agatston score	17.30	19.60	15.60
Calcium volume	17.10	16.00	14.50
Modified Woodcock visual score	8.00	8.50	6.60
Rater A intraobserver $\kappa$			
Woodcock visual scoring	0.9 (95% CI, 0.8–1.0); $P<0.001$	0.8 (95% CI, 0.7–0.9); $P<0.001$	...
Rater A 1st reading vs rater B interobserver $\kappa$			
Woodcock visual scoring	0.7 (95% CI, 0.6–0.9); $P<0.001$	0.8 (95% CI, 0.7–0.9); $P<0.001$	...
Rater A 2nd reading vs rater B interobserver $\kappa$			
Woodcock visual scoring	0.8 (95% CI, 0.6–0.9); $P<0.001$	0.7 (95% CI, 0.6–0.9); $P<0.001$	...

CI indicates confidence interval; and ICA, internal carotid artery.

and modified visual score in 54 patients presenting with stroke. We demonstrated very good correlation between visual calcium score and both calcium volume and Agatston scores, which were linear once transformed. We have shown that both semiautomated and visual scoring methods are reliable, with good intra- and interobserver agreements. The absolute differences in the values obtained were not dependent on the severity of calcifications. We also demonstrated good to very good inter- and intraobserver agreements for the original and modified Woodcock's visual scores. The modified Woodcock visual score is quick and reliable for quantifying ICA calcifications, translates to an increase of  $\approx 0.5$ -mm calcium volume per point increase in visual score. Hence, the original and modified Woodcock visual scores are suitable for large studies and can be performed on electronic or printed x-ray film, making existing cohort studies' data accessible for analysis.

The ESS provided a sample of stroke patients representative of stroke in general, large enough for a method comparison study. We calculated intrarater variability by doing paired readings at least 1 week apart to reduce memory bias and inter-rater variability by blinding the 2 raters to each other's scores.

There are strengths and limitations to our study and the Agatston software. Although the software that was originally designed to measure Agatston scores and calcium volumes of coronary arteries can be used to measure intracranial ICA calcifications, it requires the slice thickness to be 3 mm and images acquired without a gantry tilt. The retrospective sample meant that many patients had to be excluded because of gantry tilt. The method also could not be used for the petrous part of the ICA because of its position within a bony canal. Both raters felt that the visual scoring methods, although simpler, posed difficulty in correct differentiation of arterial



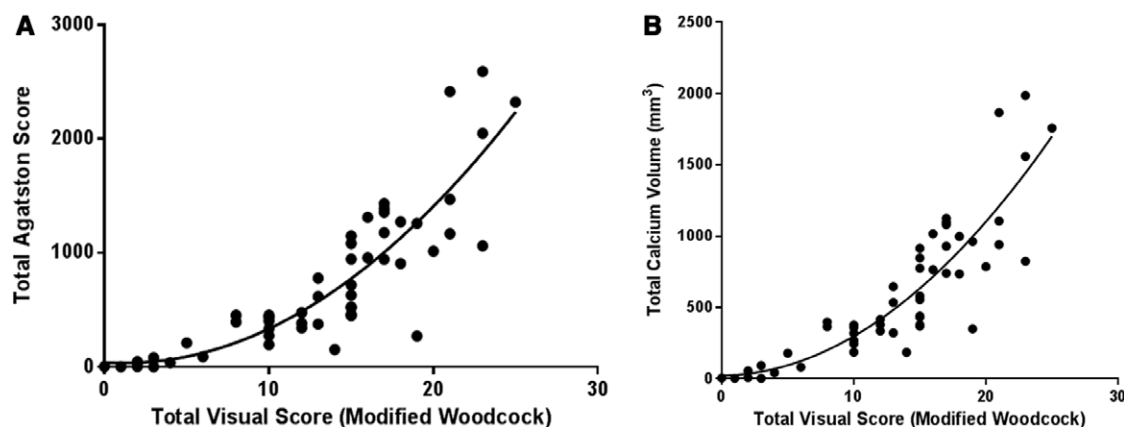

**Figure 2.** A, Modified Woodcock visual score vs Agatston score:  $R^2=0.83$ ,  $P<0.0001$  (cube root-transformed linear plot; Figure IIIA in the online-only Data Supplement). B, Modified Woodcock visual score vs calcium volume:  $R^2=0.84$ ,  $P<0.0001$  (cube root-transformed linear plot; Figure IIIB in the online-only Data Supplement).

calcification from adjacent osseous structures even on wide window settings. A larger sample and more raters would be helpful although we note that our study is more comprehensive than other studies to date (Table I in the online-only Data Supplement) by testing 2 visual grading and 2 computational ICA calcium measurement methods in the same patients and provided intra- and interobserver agreements for all methods. Locations of calcification may be as important as total calcium burden; our study did not test location. Further score development could consider incorporating location information.

Several previous studies tested correlations between intracranial calcification and systemic diseases,<sup>11,14,24,25</sup> brain ischemic changes,<sup>13,17,20,21,25–27</sup> and carotid stenosis.<sup>15,16,19,22,28</sup> Only 2 studies compared visual calcium scoring and semiautomatic calcium volume measurement.<sup>19,23</sup> Bleeker et al<sup>19</sup> used CT angiography and categorized intracranial calcification visually into absent, mild, moderate, or severe (similar to Woodcock approach) and found good interobserver agreement for visual calcium score (linear-weighted  $\kappa=0.62$ ; 95% confidence interval, 0.54–0.70), excellent interobserver agreement for semiautomatic quantitative calcium volume (Pearson correlation coefficient, 0.99;  $P<0.01$ ; 95% limit of agreement  $0.3\pm 8.5$  mm<sup>3</sup>). It did not, however, provide data for visual score versus quantitative calcium volume or for intraobserver agreement. The use of CT angiography can lead to more difficulty in delineating carotid calcification from intraluminal contrast and adjacent bone. Ahn et al,<sup>23</sup> using 2 raters, compared 4 visual grading scores (Babiarz [0–4], Kassab [0–4], Erbay [1–4], and Hong [0–4]) to semiautomatic calcium volume measurement, but did not assess interobserver agreement. Spearman correlation coefficients for visual grading scales versus volume measurement were 0.857 for Babiarz, 0.856 for Kassab, 0.849 for Erbay, and 0.881 for Hong scales although the same visual score could have a wide range of volumes. We also found that the modified Woodcock visual score (which scores each axial slice and then creates a total sum score) shows a high correlation with total calcium volume, the association being steeper for higher calcium burdens (Figure 2B); using the cube root of the calcium volume linearizes the relationship, turning the visual score into a reliable quantitative estimate of calcium volume ( $\approx 0.5$ -mm calcium/modified Woodcock score point) while retaining speed and practicality, making it suitable for epidemiology and potentially (with more testing) for clinical practice. Three studies assessed semiautomated quantitative scoring of intracranial ICA, 2 using Agatston scoring<sup>26,28</sup> by a single reader. Neither study assessed inter- or intraobserver agreement. The third study by de Weert et al<sup>25</sup> had 2 observers and used a custom-designed software as a plug-in to the freely downloadable software Image J with 2 observers. The interobserver coefficient of variation was 7%, intraclass correlation coefficient was 0.99, showing excellent interobserver agreement. Although the interobserver agreement appeared better than ours, the method is time consuming and impractical for large epidemiological studies.

More studies are needed to validate the modified Woodcock method of assessment of intracranial ICA calcification in a wide range of subjects (eg, without stroke but without and with vascular risk factors) to determine the contribution of

ICA calcium scoring to diagnosing vascular health and predicting future stroke.

## Summary

We have shown excellent correlation between both visual and semiautomated computational methods of assessing intracranial ICA calcification with excellent inter- and intraobserver agreements. Furthermore, the modified Woodcock visual score estimates calcium volume. Thus, we conclude that a simple 4-point slice-by-slice overall visual calcium grade can reliably be used to provide a rapid, practical method for large epidemiological studies, eg, to evaluate the strength of association between ICA calcification and stroke risk. Further testing is required before introduction into clinical use.

## Sources of Funding

The Edinburgh Stroke Study was funded by the Wellcome Trust. The project was undertaken as part of the SE Scotland Radiology Training Programme Critical Thinking Skills Course.

## Disclosures

None.

## References

1. The top 10 causes of death. World Health Organisation Web site. <http://www.who.int/mediacentre/factsheets/fs310/en/>. Accessed January 29, 2015.
2. Stary HC, Chandler AB, Dimsmore RE, Fuster V, Glagov S, Insull W Jr, et al. A definition of advanced types of atherosclerotic lesions and a histological classification of atherosclerosis. A report from the Committee on Vascular Lesions of the Council on Arteriosclerosis, American Heart Association. *Circulation*. 1995;92:1355–1374.
3. Hoffmann U, Kwait DC, Handwerker J, Chan R, Lamuraglia G, Brady TJ. Vascular calcification in ex vivo carotid specimens: precision and accuracy of measurements with multi-detector row CT. *Radiology*. 2003;229:375–381. doi: 10.1148/radiol.2292021016.
4. Denzel C, Lell M, Maak M, Höckl M, Balzer K, Müller KM, et al. Carotid artery calcium: accuracy of a calcium score by computed tomography-an *in vitro* study with comparison to sonography and histology. *Eur J Vasc Endovasc Surg*. 2004;28:214–220. doi: 10.1016/j.ejvs.2004.05.004.
5. Sangiorgi G, Rumberger JA, Severson A, Edwards WD, Gregoire J, Fitzpatrick LA, et al. Arterial calcification and not lumen stenosis is highly correlated with atherosclerotic plaque burden in humans: a histologic study of 723 coronary artery segments using nondecalcifying methodology. *J Am Coll Cardiol*. 1998;31:126–133.
6. Pletcher MJ, Tice JA, Pignone M, Browner WS. Using the coronary artery calcium score to predict coronary heart disease events: a systematic review and meta-analysis. *Arch Intern Med*. 2004;164:1285–1292. doi: 10.1001/archinte.164.12.1285.
7. Agatston AS, Janowitz WR, Kaplan G, Gasso J, Hildner F, Viamonte M Jr. Ultrafast computed tomography-detected coronary calcium reflects the angiographic extent of coronary arterial atherosclerosis. *Am J Cardiol*. 1994;74:1272–1274.
8. Agatston AS, Janowitz WR, Hildner FJ, Zusmer NR, Viamonte M Jr, Detrano R. Quantification of coronary artery calcium using ultrafast computed tomography. *J Am Coll Cardiol*. 1990;15:827–832.
9. Shemesh J, Apter S, Rozenman J, Lusky A, Rath S, Itzhak Y, et al. Calcification of coronary arteries: detection and quantification with double-helix CT. *Radiology*. 1995;197:779–783. doi: 10.1148/radiology.197.3.7480756.
10. Fallavollita JA, Brody AS, Bunnell IL, Kumar K, Canty JM Jr. Fast computed tomography detection of coronary calcification in the diagnosis of coronary artery disease. Comparison with angiography in patients < 50 years old. *Circulation*. 1994;89:285–290.
11. Ptak T, Hunter GH, Avakian R, Novelline RA. Clinical significance of cavernous carotid calcifications encountered on head computed

- tomography scans performed on patients seen in the emergency department. *J Comput Assist Tomogr*. 2003;27:505–509.
12. Chen XY, Lam WW, Ng HK, Fan YH, Wong KS. Intracranial artery calcification: a newly identified risk factor of ischemic stroke. *J Neuroimaging*. 2007;17:300–303. doi: 10.1111/j.1552-6569.2007.00158.x.
  13. Bugnicourt JM, Leclercq C, Chillon JM, Diouf M, Deraumont H, Canaple S, et al. Presence of intracranial artery calcification is associated with mortality and vascular events in patients with ischemic stroke after hospital discharge: a cohort study. *Stroke*. 2011;42:3447–3453. doi: 10.1161/STROKEAHA.111.618652.
  14. Savy LE, Moseley IF. Intracranial arterial calcification and ectasia in visual failure. *Br J Radiol*. 1996;69:394–401. doi: 10.1259/0007-1285-69-821-394.
  15. Suzuki M, Ozaki Y, Komura S, Nakanishi A. Intracranial carotid calcification on CT images as an indicator of atheromatous plaque: analysis of high-resolution CTA images using a 64-multidetector scanner. *Radiat Med*. 2007;25:378–385. doi: 10.1007/s11604-007-0153-3.
  16. Woodcock RJ Jr, Goldstein JH, Kallmes DF, Cloft HJ, Phillips CD. Angiographic correlation of CT calcification in the carotid siphon. *AJNR Am J Neuroradiol*. 1999;20:495–499.
  17. Erbay S, Han R, Baccei S, Krakov W, Zou KH, Bhadelia R, et al. Intracranial carotid artery calcification on head CT and its association with ischemic changes on brain MRI in patients presenting with stroke-like symptoms: retrospective analysis. *Neuroradiology*. 2007;49:27–33. doi: 10.1007/s00234-006-0159-z.
  18. Erbay SH, O'Callaghan M, Shah P, Kini J, Bassett Midle J, Polak JF. Prospective evaluation of the role of atherosclerosis on cerebral atrophy: pilot study. *J Neuroimaging*. 2008;18:375–380. doi: 10.1111/j.1552-6569.2007.00149.x.
  19. Bleeker L, Marquering HA, van den Berg R, Nederkoorn PJ, Majoie CB. Semi-automatic quantitative measurements of intracranial internal carotid artery stenosis and calcification using CT angiography. *Neuroradiology*. 2012;54:919–927. doi: 10.1007/s00234-011-0998-0.
  20. Babiarz LS, Yousem DM, Bilker W, Wasserman BA. Middle cerebral artery infarction: relationship of cavernous carotid artery calcification. *AJNR Am J Neuroradiol*. 2005;26:1505–1511.
  21. Hong NR, Seo HS, Lee YH, Kim JH, Seol HY, Lee NJ, et al. The correlation between carotid siphon calcification and lacunar infarction. *Neuroradiology*. 2011;53:643–649. doi: 10.1007/s00234-010-0798-y.
  22. Kassab MY, Gupta R, Majid A, Farooq MU, Giles BP, Johnson MD, et al. Extent of intra-arterial calcification on head CT is predictive of the degree of intracranial atherosclerosis on digital subtraction angiography. *Cerebrovasc Dis*. 2009;28:45–48. doi: 10.1159/000219296.
  23. Ahn SS, Nam HS, Heo JH, Kim YD, Lee SK, Han K, et al. Quantification of intracranial internal carotid artery calcification on brain unenhanced CT: evaluation of its feasibility and assessment of the reliability of visual grading scales. *Eur Radiol*. 2013;23:20–27. doi: 10.1007/s00330-012-2586-z.
  24. Sohn YH, Cheon HY, Jeon P, Kang SY. Clinical implication of cerebral artery calcification on brain CT. *Cerebrovasc Dis*. 2004;18:332–337. doi: 10.1159/000080772.
  25. de Weert TT, Cakir H, Rozie S, Cretier S, Meijering E, Dippel DW, et al. Intracranial internal carotid artery calcifications: association with vascular risk factors and ischemic cerebrovascular disease. *AJNR Am J Neuroradiol*. 2009;30:177–184. doi: 10.3174/ajnr.A1301.
  26. Thomas BP, Larson Iii TC. Quantitative carotid calcium scoring and cerebral ischemia - a pilot study and review of recent literature. *Cerebrovasc Dis*. 2007;23:453–456. doi: 10.1159/000101746.
  27. Chung PW, Park KY, Moon HS, Kim YB, Youn YC, Byun JS, et al. Intracranial internal carotid artery calcification: a representative for cerebral artery calcification and association with white matter hyperintensities. *Cerebrovasc Dis*. 2010;30:65–71. doi: 10.1159/000314622.
  28. Taoka T, Iwasaki S, Nakagawa H, Sakamoto M, Fukusumi A, Takayama K, et al. Evaluation of arteriosclerotic changes in the intracranial carotid artery using the calcium score obtained on plain cranial computed tomography scan: Correlation with angiographic changes and clinical outcome. *J Comput Assist Tomogr*. 2006;30:624–628.



# Stroke

## **SUPPLEMENTAL MATERIAL**



**Table I. Studies from literature their sample size and results**

Study	Sample size	Selection of patients	Age range	Average age	Imaging modality and part of internal carotid artery used for study	Method of scoring used	Aim of the study	Number of readers	Intra observer agreement	Inter observer agreement
Woodcock et al. 1999 <sup>1</sup>	64	Referred for conventional diagnostic angiogram	18-82	53	Non-CECT  Both bone and brain windows 5 mm slice thickness.	4-point (1-4): 1-absent; 2-mild; 3-moderate; 4-severe	Correlation of angiography findings with calcification in carotid siphon.	2	NS	117/128 vessels (91%) agreement
Ptak et al, 2003 <sup>2</sup>	295	Referred for head CT from ED (excluding thrombolysis patients)	2-95	51	Non-CECT	Binary Present or absent	General significance of calcification and correlation with multiple risk factors like age, HTN, alcohol, gender, etc.	2	NS	NS
Babiarz et al. 2005 <sup>3</sup>	168	40 MCA infarction; 34 non-MCA infarction; 94 age-matched-healthy controls	41-86(MCA); 42-83(non-MCA); 41-86(control)	64.3(MCA); 64.2 (non-MCA); 63.8(control)	Non-CECT  Bone window with 3mm slice thickness	5-point (0-4) for extent and thickness each	Relationship of cavernous carotid artery calcification to MCA infarction.	1	38/40 re-review agreed (95%)	NA
Taoka et al 2006 <sup>4</sup>	72	>50-yr-olds who underwent CT and DSA for various indications specified	NS	66	Non-CECT  3mm slice thickness on bone window	Agaston method using commercial software	Agatston calcium score correlated to angiographic changes and clinical outcome.	1 (unclear whether blinded) Not specified intra- observer agreement	NA	NA

Chen et al 2007 <sup>5</sup>	357	175 ischaemic stroke; 182 age-sex-matched controls	37-101(overall )	65.9(overall); 70.2 (stroke); 69.6 (controls)	MDCT  0.625 mm slice thickness ? Bone window	Binary (Calcification present or absent)	Correlation of intra-cranial artery calcification and stroke.	NS	NS	NA
Erbay et al. 2007 <sup>6</sup>	65	Presenting to ED with stroke-like symptoms	NS	64.6	Non-CECT  Bone window, 5mm	4-point (1-4): 1-absence or near absence; 2-tiny, scattered ca++; 3-thick interrupted or thin confluent ca++; 4-thick contiguous ca++	Internal carotid calcification and association with MR ischaemic changes.	1	NS	NS
Suzuki et al. 2007 <sup>7</sup>	259	Patients who underwent 3-D CTA on 64-MDCT scanner for various indications specified	19-88	62	CTA  Bone window Slice thickness 0.5 mm	3-point scale (1-3): 1-thin discontinuous or punctuate; 2-thin continuous or thick discontinuous ; 3-thick continuous or tubular	Internal carotid artery calcification as an indicator of atheromatous plaque, compared to CTA stenosis.	2	NS	NS (differences resolved by consensus)
Thomas and Larson 2007 <sup>8</sup>	40	20 anterior circulation ischaemic stroke or TIA; 20 age-matched controls with no h/o ischaemic events	NS	62 (symptomatic); 65 (asymptomatic)	CTA  3 mm slice thickness. Bone window setting not specified.	Modified Agatston. Commercial software	Quantitative carotid calcium scoring and cerebral ischemia	1 (unblended)  Not specified agreement.	NA	NA

Erbay et al. 2008 <sup>9</sup>	20	Stroke-like symptoms (patients with independent risks factors for stroke and atrophy excluded)	49-96	70	Non-CECT Slice thickness and window setting not specified.	4-point (1-4): 1-absent or near absence; 2-tiny, scattered; 3-thick, interrupted or thin confluent; 4-thick, contiguous	Correlation of Intra-cranial ICA calcification with MRI atrophy pattern.	1	NA	NA
Bugnicourt et al 2011 <sup>10</sup>	511	Consecutive ischaemic stroke patients (340) Controls – non-stroke pts with neurologic disorders (171)	NS	65.2 (+/-14.0) (overall); 65.7 (+/-13.6) (stroke); NS (controls)	MDCT, Not specified type of CT, 0.625 bone window	2-point (0-1): 0-absence or tiny scattered foci of ca++ on only one slice; 1-thick contiguous, thick interrupted, thin confluent or tiny scattered ca++ in at least 2 adjacent slices	Internal carotid artery calcification, its association with mortality and vascular events in patients with ischaemic stroke.	2	NS	Re-review of 50 pts, k=1 for patients free of Ca++ and k= 0.9 for patients with Ca++
de Weert et al. 2009 <sup>11</sup>	406	Minor ischaemic cerebrovascular symptoms	NS	62	CTA 1 mm slice thickness ? Bone (Not explicitly stated)	Custom designed software for calcium volume measurement	Internal carotid artery calcification, its association with vascular risk factors and ischaemic cerebrovascular disease.	2	NS	Co-efficient of variation for inter observer differences was low (7%)
Kassab et al. 2009 <sup>12</sup>	108	Retrospective Compared calcification to degree of CTA stenosis	NS	56+/-12	CT with DSA	5 point	Correlation of intra-arterial calcification on CT head and atherosclerosis	1	NS	NA

							on DSA			
Hong et al. 2011 <sup>13</sup>	445	Retrospective . Compared CT carotid siphon calcification correlating with MRI lacunar infarcts.	41-98	60+/-12.3	CT and MRI within an interval of 6 months. Carotid siphon calcification observed.	5-point scale. (0- none, 1- stippled, 2- thin continuous or thick discontinuous, 3 thick and continuous, 4- double tracts) Calcification score on both sides summed. Lacunar infarcts classified into 1- zero infracts, II- one to three infracts, III- 4 or more infarcts.	Correlation of carotid siphon calcification and lacunar infarct.	1	NS	NA
Bleeker et al. <sup>14</sup>	88	Retrospective	NS	67	Patients- who had stenosis on US, then got CTA to assess before intervention.	Absent, mild, moderate and severe.	Comparative b/w quantitative and qualitative measurements of calcification of internal carotid arteries on CTA	2	NS	1. The interobserver agreement expressed as the linear weighted kappa of the qualitative visual scoring was 0.62 (95% CI 0.54–0.70).

										2. The interobserver agreement of the semi-automatically quantitative calcium score was excellent, with a Pearson's correlation coefficient of 0.99 (P<0.01) with a 95% limit of agreement of 0.3±8.5 mm3.
Ahn et al. 2013 <sup>15</sup>	49	Retrospective .	NS	>50	Unenhanced CT  1.25mm slice thickness	Multiple methods Compared different studies, i.e. Kasab et al., Hong et al., Erbay et al., Babiarz et al. and compared these to semi quantitative	Comparison of various visual calcification-scoring methods.	2	NS	1. Babiarz's scale - 0.9 2. Erbay's scale - 0.841 3. Kassab's - 0.901 4. Hong's- 0.876



**Figure I. Bland-Altman plots of intra-observer agreement**



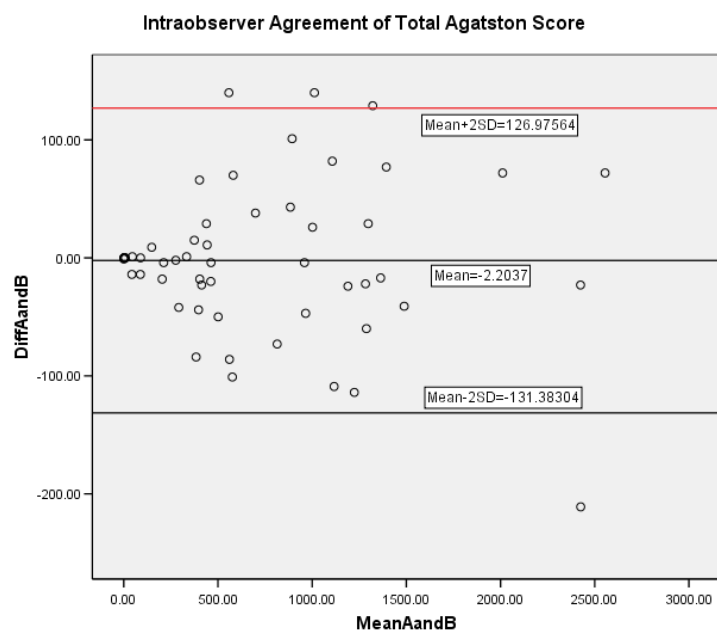

**Figure Ia. Bland-Altman plot of intra-observer agreement for total Agatston score**



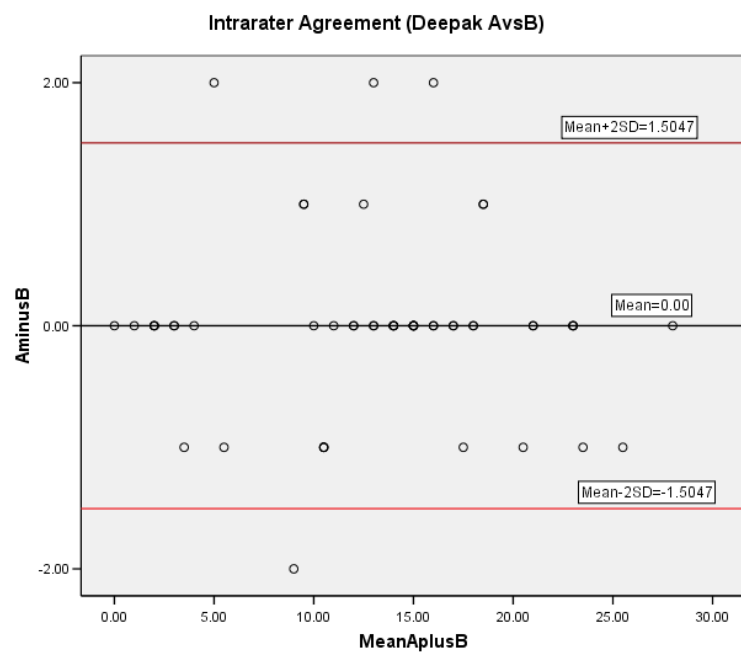

**Figure Ib. Bland-Altman plot of intra-observer agreement for total calcium volume**

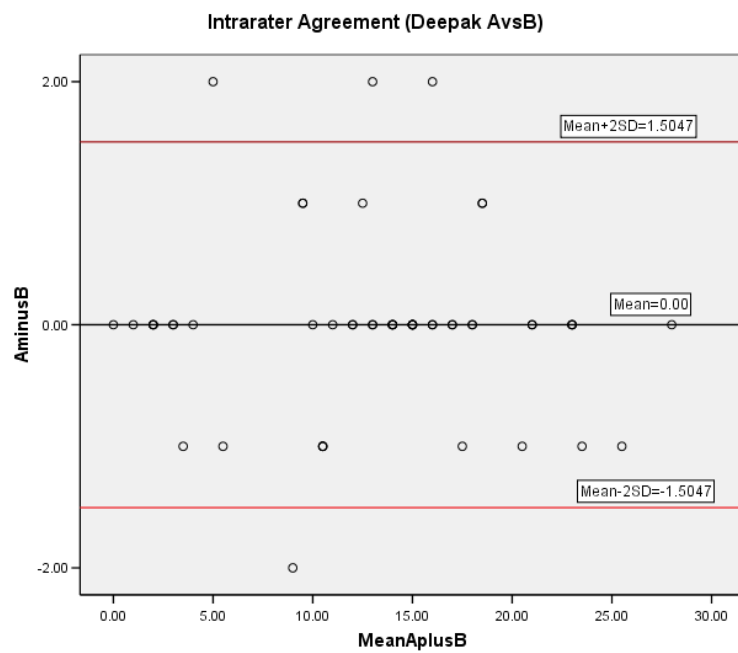

Figure 1c. Bland-Altman plot of intra-observer agreement for total visual score

**Figure II. Bland-Altman plots of inter-observer agreement**



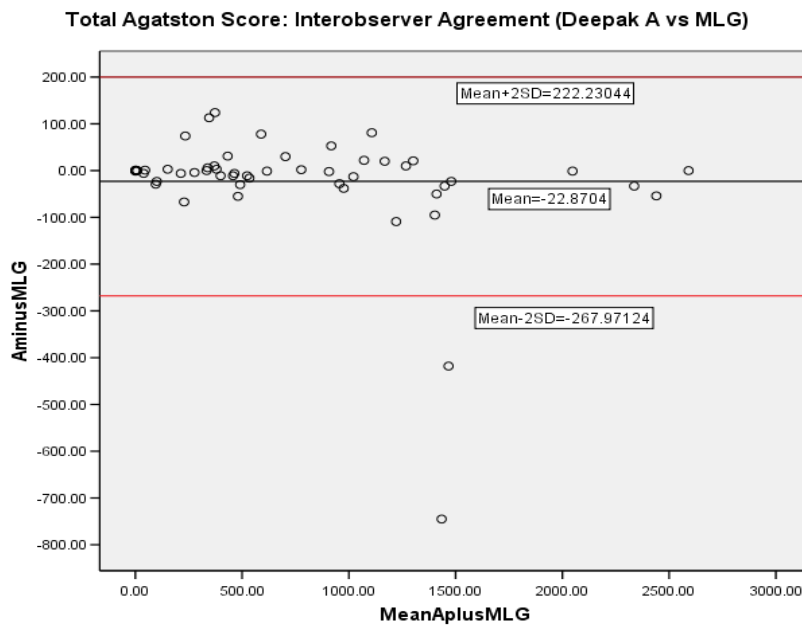

**Figure IIa. Bland-Altman plot of inter-observer agreement for total Agatston score**



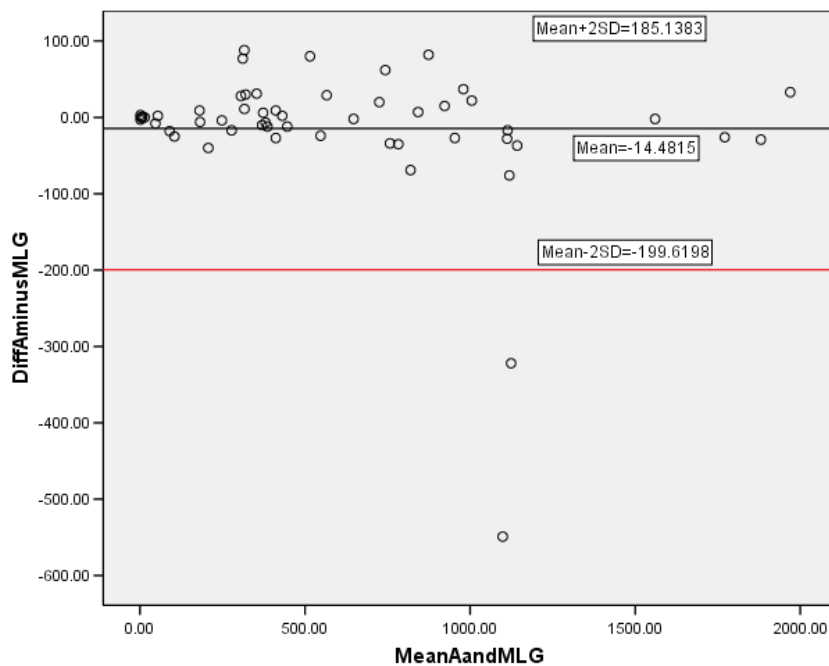

**Figure IIb. Bland-Altman plot of inter-observer agreement for total calcium volume**

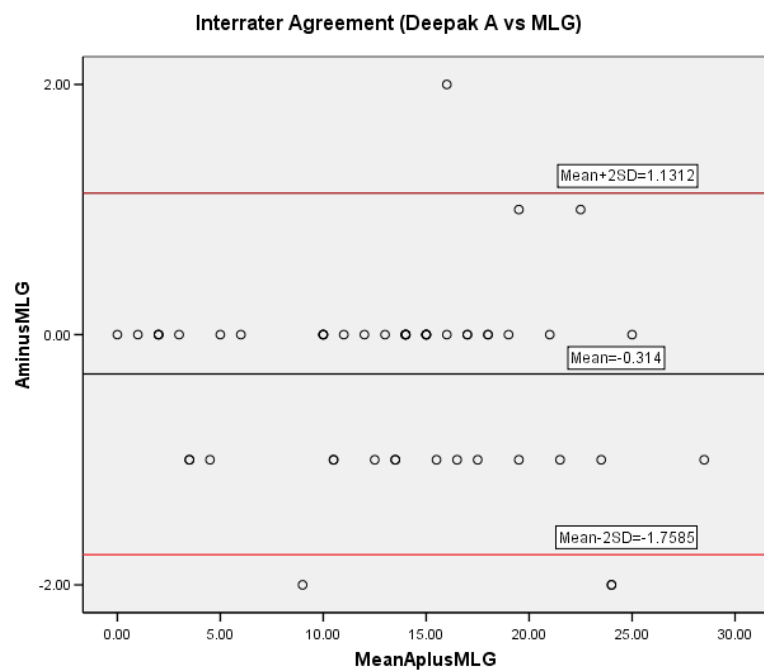

Figure IIc. Bland-Altman plot of inter-observer agreement for total visual score

**Figure III. Plots of modified Woodcock score versus transformed calcium volume (cube root)**



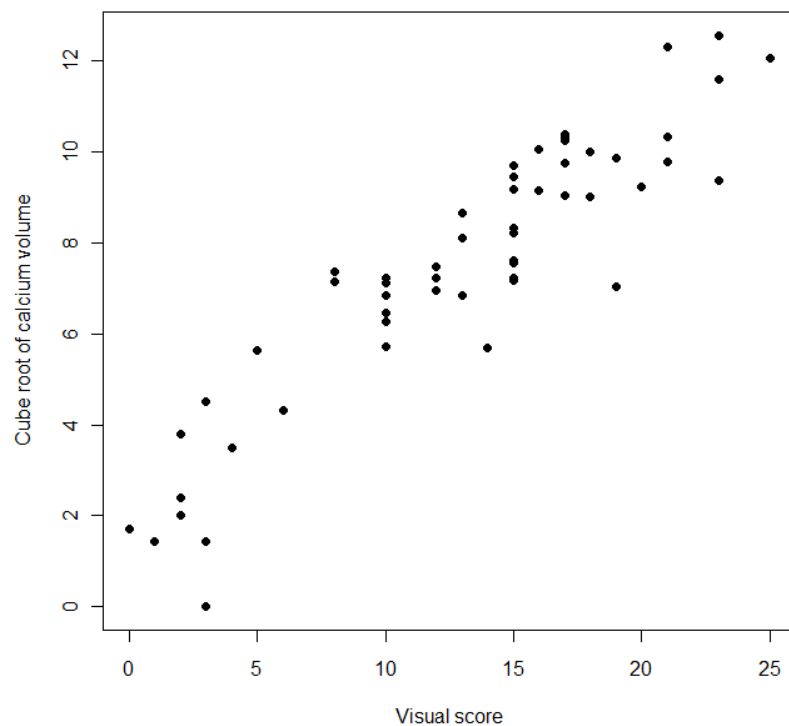

**Figure IIIa. Transformed Agatston score (cube root) and modified Woodcock visual score**



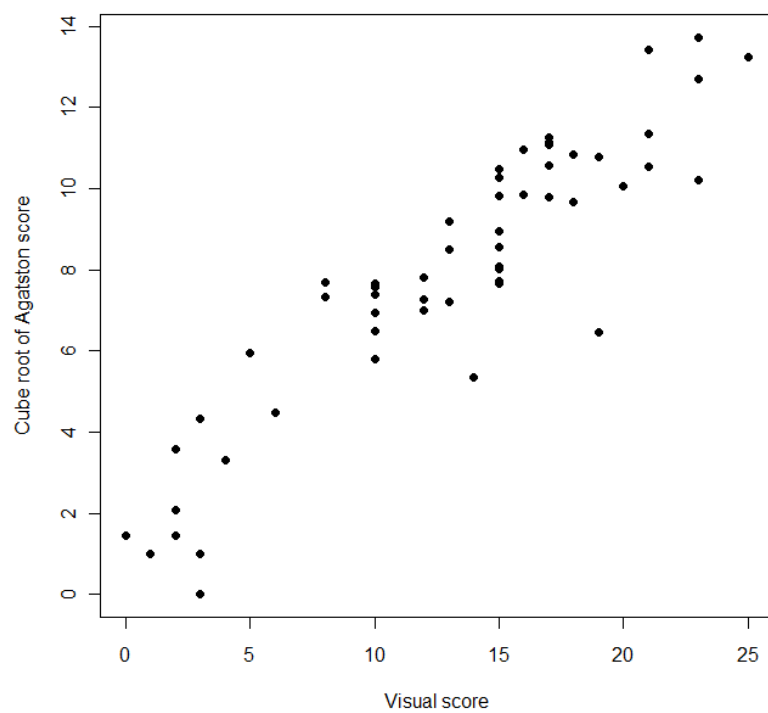

**Figure IIIb. Transformed calcium volume (cube root) and modified Woodcock score**



## References

1. Woodcock RJ, Jr., Goldstein JH, Kallmes DF, Cloft HJ, Phillips CD. Angiographic correlation of CT calcification in the carotid siphon. *AJNR Am J Neuroradiol*. 1999;20:495-499.
2. Ptak T, Hunter GH, Avakian R, Novelline RA. Clinical significance of cavernous carotid calcifications encountered on head computed tomography scans performed on patients seen in the emergency department. *J Comput Assist Tomogr*. 2003;27:505-509.
3. Babiarz LS, Yousem DM, Bilker W, Wasserman BA. Middle cerebral artery infarction: relationship of cavernous carotid artery calcification. *AJNR Am J Neuroradiol*. 2005;26:1505-1511.
4. Taoka T, Iwasaki S, Nakagawa H, Sakamoto M, Fukusumi A, Takayama K, et al. Evaluation of arteriosclerotic changes in the intracranial carotid artery using the calcium score obtained on plain cranial computed tomography scan: Correlation with angiographic changes and clinical outcome. *J Comput Assist Tomogr*. 2006;30:624-628.
5. Chen XY, Lam WW, Ng HK, Fan YH, Wong KS. Intracranial artery calcification: a newly identified risk factor of ischemic stroke. *J Neuroimaging*. 2007;17:300-303.
6. Erbay S, Han R, Baccei S, Krakov W, Zou KH, Bhadelia R, et al. Intracranial carotid artery calcification on head CT and its association with ischemic changes on brain MRI in patients presenting with stroke-like symptoms: retrospective analysis. *Neuroradiology*. 2007;49:27-33.
7. Suzuki M, Ozaki Y, Komura S, Nakanishi A. Intracranial carotid calcification on CT images as an indicator of atheromatous plaque: analysis of high-resolution CTA images using a 64-multidetector scanner. *Radiat Med*. 2007;25:378-385.
8. Thomas BP, Larson Iii TC. Quantitative carotid calcium scoring and cerebral ischemia - a pilot study and review of recent literature. *Cerebrovasc Dis*. 2007;23:453-456.
9. Erbay SH, O'Callaghan M, Shah P, Kini J, Bassett MJ, Polak JF. Prospective evaluation of the role of atherosclerosis on cerebral atrophy: pilot study. *J Neuroimaging*. 2008;18:375-380.
10. Bugnicourt JM, Leclercq C, Chillon JM, Diouf M, Deramond H, Canaple S, et al. Presence of intracranial artery calcification is associated with mortality and vascular events in patients with ischemic stroke after hospital discharge: a cohort study. *Stroke*. 2011;42:3447-3453.
11. de Weert TT, Cakir H, Rozie S, Cretier S, Meijering E, Dippel DW, et al. Intracranial internal carotid artery calcifications: association with vascular risk factors and ischemic cerebrovascular disease. *AJNR Am J Neuroradiol*. 2009;30:177-184.
12. Kassab MY, Gupta R, Majid A, Farooq MU, Giles BP, Johnson MD, et al. Extent of intra-arterial calcification on head CT is predictive of the degree of intracranial atherosclerosis on digital subtraction angiography. *Cerebrovasc Dis*. 2009;28:45-48.
13. Hong NR, Seo HS, Lee YH, Kim JH, Seol HY, Lee NJ, et al. The correlation between carotid siphon calcification and lacunar infarction. *Neuroradiology*. 2011;53:643-649.
14. Bleeker L, Marquering HA, van den Berg R, Nederkoorn PJ, Majoie CB. Semi-automatic quantitative measurements of intracranial internal carotid artery stenosis and calcification using CT angiography. *Neuroradiology*. 2012;54:919-927.
15. Ahn SS, Nam HS, Heo JH, Kim YD, Lee SK, Han K, et al. Quantification of intracranial internal carotid artery calcification on brain unenhanced CT: evaluation of its feasibility and assessment of the reliability of visual grading scales. *Eur Radiol*. 2013;23:20-27.

## **Intracranial Carotid Calcification on Cranial Computed Tomography: Visual Scoring Methods, Semiautomated Scores, and Volume Measurements in Patients With Stroke**

Deepak Subedi, Umme Sara Zishan, Francesca Chappell, Maria-Lena Gregoriades, Cathie Sudlow, Robin Sellar and Joanna Wardlaw

*Stroke*. published online August 6, 2015;

*Stroke* is published by the American Heart Association, 7272 Greenville Avenue, Dallas, TX 75231

Copyright © 2015 American Heart Association, Inc. All rights reserved.

Print ISSN: 0039-2499. Online ISSN: 1524-4628

The online version of this article, along with updated information and services, is located on the World Wide Web at:

<http://stroke.ahajournals.org/content/early/2015/08/06/STROKEAHA.115.009716>

Free via Open Access

Data Supplement (unedited) at:

<http://stroke.ahajournals.org/content/suppl/2015/08/07/STROKEAHA.115.009716.DC1.html>

**Permissions:** Requests for permissions to reproduce figures, tables, or portions of articles originally published in *Stroke* can be obtained via RightsLink, a service of the Copyright Clearance Center, not the Editorial Office. Once the online version of the published article for which permission is being requested is located, click Request Permissions in the middle column of the Web page under Services. Further information about this process is available in the [Permissions and Rights Question and Answer](#) document.

**Reprints:** Information about reprints can be found online at:

<http://www.lww.com/reprints>

**Subscriptions:** Information about subscribing to *Stroke* is online at:

<http://stroke.ahajournals.org/subscriptions/>