



THE UNIVERSITY *of* EDINBURGH

Edinburgh Research Explorer

Presentation of a PTHrP-secreting pancreatic neuroendocrine tumour, with hypercalcaemic crisis, pre-eclampsia, and renal failure

Citation for published version:

Abraham, P, Ralston, SH, Hewison, M, Fraser, WD & Bevan, JS 2002, 'Presentation of a PTHrP-secreting pancreatic neuroendocrine tumour, with hypercalcaemic crisis, pre-eclampsia, and renal failure', *Postgraduate Medical Journal*, vol. 78, no. 926, pp. 752-3. <https://doi.org/10.1136/pmj.78.926.752>

Digital Object Identifier (DOI):

[10.1136/pmj.78.926.752](https://doi.org/10.1136/pmj.78.926.752)

Link:

[Link to publication record in Edinburgh Research Explorer](#)

Document Version:

Peer reviewed version

Published In:

Postgraduate Medical Journal

General rights

Copyright for the publications made accessible via the Edinburgh Research Explorer is retained by the author(s) and / or other copyright owners and it is a condition of accessing these publications that users recognise and abide by the legal requirements associated with these rights.

Take down policy

The University of Edinburgh has made every reasonable effort to ensure that Edinburgh Research Explorer content complies with UK legislation. If you believe that the public display of this file breaches copyright please contact openaccess@ed.ac.uk providing details, and we will remove access to the work immediately and investigate your claim.



Presentation of a PTHrP-secreting pancreatic neuroendocrine tumour, with hypercalcaemic crisis, pre-eclampsia, and renal failure

1. **P Abraham¹,**
2. **S H Ralston¹,**
3. **M Hewison²,**
4. **W D Fraser³,**
5. **J S Bevan¹**

1. ¹Departments of Endocrinology, Aberdeen Royal Infirmary, Foresterhill, Aberdeen

2. ²Department of Medicine, University of Birmingham, Queen Elizabeth Hospital, Birmingham

3. ³Department of Clinical Chemistry, Royal Liverpool University Hospital, Liverpool

1. Correspondence to: Dr P Abraham, Ward 27/28, Aberdeen Royal Infirmary, Foresterhill, Aberdeen AB25 2ZN, UK; p.abraham@arh.grampian.scot.nhs.uk

Abstract

Severe hypercalcaemia during pregnancy is rare and most cases are secondary to hyperparathyroidism. This is the first report of a parathyroid hormone related protein (PTHrP) secreting neuroendocrine tumour of the pancreas manifesting with severe hypercalcaemia during pregnancy. Measurement of PTHrP was useful in both the diagnosis and follow up of our patient and should be considered in the diagnostic workup of patients with unexplained hypercalcaemia. A raised PTHrP concentration is a strong indicator of malignancy.

Severe hypercalcaemia is rare during pregnancy. Most cases are due to hyperparathyroidism but there are fewer than 150 patients reported in world literature.¹ There have been two reports of the milk alkali syndrome² and four reported cases of parathyroid carcinoma during pregnancy.³ Other cases of malignancy related hypercalcaemia in pregnancy are very rare.

Parathyroid hormone related protein (PTHrP) was first isolated in 1987 from cancer cell lines and a tumour associated with hypercalcaemia, and is now considered to be the main mediator of humoral hypercalcaemia of malignancy.^{4,5} The placenta (during pregnancy) and mammary glands (postpartum) are important physiological sources of PTHrP.⁶

We report a case of extreme hypercalcaemia manifesting during pregnancy. The hypercalcaemia was associated with raised levels of 1,25-dihydroxyvitamin D₃ (1,25(OH)₂D₃) and was eventually found to be due to a PTHrP secreting pancreatic neuroendocrine tumour.

CASE REPORT

A 25 year old woman presented at 29 weeks' gestation with altered consciousness, headache, hypertension and proteinuria, and was initially thought to have pre-eclampsia. She was noted to have taken 1 g of mefenamic acid in divided doses during the two days before presentation.

Her initial investigations showed a serum calcium adjusted for albumin of 5.9 mmol/l (reference range 2.2–2.6). A retrospective measurement of calcium at 19 weeks' gestation was obtained at 2.33 mmol/l. Her serum phosphate was raised at 2.07 mmol/l (reference range 0.7–1.2), probably as a result of her renal impairment. She had renal failure with a serum creatinine of 328 µmol/l (reference range 60–110) and her 24 hour urinary protein was 9.09 g. Parathyroid hormone was undetectable using a two site immunoradiometric assay (Diagnostic Product Corporation Immulite, Los Angeles USA).

Her early management consisted of an emergency caesarean section followed by transfer to the intensive therapy unit. She was given five intravenous doses of pamidronate 15 mg twice daily. In the postpartum period calcium decreased rapidly after pamidronate and she required calcium supplements for one month. The calcium decreased to a nadir of 1.9 mmol/l then subsequently steadily increased to 2.68 mmol/l at 12 months and 2.76 mmol/l at 15 months. Her renal function improved rapidly with serum creatinine decreasing to 99 µmol/l at 10 days but the proteinuria took six months to normalise.

Serum parathyroid hormone concentrations were undetectable on three occasions between three and 12 months postpartum while the patient remained significantly hypercalcaemic at the time (fig 1). Measurement of serum vitamin D metabolites showed a normal 25-hydroxyvitamin D₃ (25(OH)D₃) at 19 nmol/l (reference range 15–100) with a 1,25(OH)₂D₃ level in the upper end of the normal range at 97 nmol/l (reference range 20–120). Because of these results, extrarenal vitamin D₃ production secondary to granulomatous disease or lymphoma was considered as a possible cause of the hypercalcaemia. Serum angiotensin converting enzyme was normal at 38 U/l (reference range 8–52U/l) and chest radiography did not suggest sarcoidosis. An ultrasound of her abdomen was normal and isotope bone scans performed at one and eight months postpartum were both normal. A myeloma screen was negative. Transilical bone biopsy showed increased osteoclastic activity but no evidence of lymphoma. A whole body computed tomogram at 14 months postpartum showed a 9 cm pancreatic mass and an ultrasound guided fine needle aspiration of this mass showed results consistent with a neuroendocrine tumour. An octreoscan showed increased uptake in the region of the distal pancreas with no evidence of metastases.

A vitamin D challenge test was performed by administering 2000 IU of 25(OH)D₃ for 10 days with alternate day measurement of calcium and vitamin D metabolites (see table 1). This suggested inappropriate activation of vitamin D since the levels of 1,25(OH)₂D₃ remained raised despite the hypercalcaemia. PTHrP (Diasorin Stillwater, USA) measured immediately and two months postpartum was 3.3 pmol/l and 3.9 pmol/l (reference value <0.5 pmol/l). A somatostatin challenge test was performed using octreotide 100 µg subcutaneously and the PTHrP decreased from 3.3 to 2.1 pmol/l in one hour followed by normalisation of the serum calcium.

The patient underwent laparotomy and removal of the pancreatic mass in November 1998. For effective tumour removal a splenectomy was also required. Histology and PTHrP immunostaining showed a neuroendocrine tumour with positive immunocytochemical staining using a PTHrP antibody. Staining for the 1 α -hydroxylase enzyme was negative.

Postoperatively serum calcium (fig 1) and PTHrP levels normalised and remained normal after two years of follow up. Gut hormones were normal and vitamin D metabolites returned to reference values.

The baby was also noted to have hypercalcaemia immediately after birth (calcium 3.03 mmol/l) but subsequently became hypocalcaemic over the next two days (calcium 1.59

mmol/l) and required calcium supplementation for about a month. The baby had other problems related to prematurity and required mechanical ventilation for four days along with surfactant. On discharge from the neonatal unit two months after the delivery all metabolic problems had settled, and on subsequent follow up a diagnosis of mild asymmetric cerebral palsy was made which was felt to be mainly due to prematurity.

DISCUSSION

This is the first reported case of a PTHrP secreting pancreatic neuroendocrine tumour manifesting with a hypercalcaemic crisis during pregnancy. The combination of non-steroidal anti-inflammatory drugs with hypercalcaemia combined to produce a severe acute renal failure and acute deterioration leading to her presentation during pregnancy.

The role of vitamin D metabolites in the pathogenesis of humoral hypercalcaemia of malignancy is a controversial area. While PTHrP binds to the parathyroid hormone type I receptor and mimics virtually all the biological actions of parathyroid hormone,⁷ serum levels of 1,25(OH)₂D₃ in humoral hypercalcaemia of malignancy are frequently suppressed and much lower than in primary hyperparathyroidism.⁸⁻¹⁰ This has led many workers to suggest that PTHrP does not stimulate renal 1 α -hydroxylase activity in patients with humoral hypercalcaemia of malignancy.^{11,12} However Schweitzer *et al*,¹² Sato and Takahashi,¹³ and Ralston *et al*⁸ have commented on the fact that 1,25(OH)₂D₃ levels are frequently not suppressed in humoral hypercalcaemia of malignancy, consistent with a stimulatory effect of PTHrP on 1 α -hydroxylase activity. In keeping with this hypothesis, serum 1,25(OH)₂D₃ levels are increased in various animal models of PTHrP mediated humoral hypercalcaemia of malignancy.^{14,15} Reasons that have been put forward to explain the lower levels of 1,25(OH)₂D₃ in humoral hypercalcaemia of malignancy compared with primary hyperparathyroidism include the fact that humoral hypercalcaemia of malignancy is often associated with very severe hypercalcaemia and renal failure which can suppress 1 α -hydroxylase activity¹⁶ and that many patients with humoral hypercalcaemia of malignancy have low levels of the precursor 25(OH)D₃.⁸

Inappropriate activation of 1,25(OH)₂D₃ production was found in our patient, which almost certainly represented a stimulatory effect of PTHrP on renal 1 α -hydroxylase activity. Increased production of 1,25(OH)₂D₃ by the tumour itself was excluded by the fact that we found no evidence of 1 α -hydroxylase activity within the tumour.

The reduction in PTHrP and calcium after administration of the somatostatin analogue octreotide is interesting and has been documented previously in other neuroendocrine tumours.^{17,18} This may have therapeutic potential if surgical clearance is not possible. PTHrP measurements were useful in this case in clarifying the diagnosis of the hypercalcaemia and also in follow up as the PTHrP remained reassuringly normal over two years of follow up. PTHrP measurement should be considered in the diagnostic workup of hypercalcaemia of obscure aetiology. A raised PTHrP concentration is strong evidence for the presence of malignancy.

Acknowledgments

The PTHrP was measured at the Department of Clinical Chemistry, Royal Liverpool Hospital.

References

- Kelly TR. Primary hyperparathyroidism during pregnancy. *Surgery*1991;110:1028–33.
- Kleinman GE, Rodriguez H, Good MC, et al. Hypercalcemic crisis in pregnancy associated with excessive ingestion of calcium carbonate antacid (milk-alkali syndrome): successful treatment with hemodialysis. *Obstet Gynecol*1991;78(3 pt 2):496–9.
- Montoro MN, Paller RJ, Goodwin TM, et al. Parathyroid carcinoma during pregnancy. *Obstet Gynecol*2000;96(5 pt 2):841.
- Suva LJ, Winslow GA, Wettenhall RE, et al. A parathyroid hormone-related protein implicated in malignant hypercalcemia: cloning and expression. *Science*1987;237:893–6.
- Ralston SH, Boyce BF, Cowan RA, et al. Contrasting mechanisms of hypercalcemia in patients with early and advanced humoral hypercalcemia of malignancy. *J Bone Miner Res*1989;4:103–11.
- Ardawi MS, Nasrat HA, BA'Aqueel HS. Calcium-regulating hormones and parathyroid hormone-related peptide in normal human pregnancy and postpartum: a longitudinal study. *Eur J Endocrinol*1997;137:402–9.
- Martin TJ, Suva LJ. Parathyroid hormone-related protein in hypercalcaemia of malignancy. *Clin Endocrinol (Oxf)*1989;31:631–47.
- Ralston SH, Cowan RA, Robertson AG, et al. Circulating vitamin D metabolites and hypercalcaemia of malignancy. *Acta Endocrinol (Copenh)*1984;106:556–63.
- Schilling T, Pecherstorfer M, Blind E, et al. Parathyroid hormone-related protein (PTHrP) does not regulate 1,25-dihydroxyvitamin D serum levels in hypercalcemia of malignancy. *J Clin Endocrinol Metab*1993;76:801–3.
- Stewart AF, Horst R, Deftos LJ, et al. Biochemical evaluation of patients with cancer-associated hypercalcemia: evidence for humoral and nonhumoral groups. *N Engl J Med*1980;303:1377–83.
- Broadus AE, Mangin M, Ikeda K, et al. Humoral hypercalcemia of cancer. Identification of a novel parathyroid hormone-like peptide. *N Engl J Med*1988;319:556–63.
- Schweitzer DH, Hamdy NA, Frolich M, et al. Malignancy-associated hypercalcaemia: resolution of controversies over vitamin D metabolism by a pathophysiological approach to the syndrome. *Clin Endocrinol (Oxf)*1994;41:251–6.
- Sato H, Takahashi M. Non-Hodgkin's malignant lymphoma of the bone with intracavitary cardiac involvement. *Intern Med*1993;32:502–7.
- Gkonos PJ, Hayes T, Burtis W, et al. Squamous carcinoma model of humoral hypercalcemia of malignancy. *Endocrinology*1984;115:2384–90.

- Insogna KL, Stewart AF, Vignery AM, et al. Biochemical and histomorphometric characterization of a rat model for humoral hypercalcemia of malignancy. *Endocrinology*1984;114:888–96.
- Shaker JL, Krawczyk KW, Findling JW. Primary hyperparathyroidism and severe hypercalcemia with low circulating 1,25-dihydroxyvitamin D. *J Clin Endocrinol Metab*1990;71:1305–9.
- Barhoum M, Hutchins L, Fonseca VA. Intractable hypercalcemia due to a metastatic carcinoid secreting parathyroid hormone-related peptide and interleukin-6: response to octreotide. *Am J Med Sci*1999;318:203–5.
- Mantzoros CS, Suva LJ, Moses AC, et al. Intractable hypercalcaemia due to parathyroid hormone-related peptide secretion by a carcinoid tumour. *Clin Endocrinol (Oxf)*1997;46:373–5.

Figure 1

Summary of PTHrP (reference value <0.5 pmol/l) and serum calcium (reference range 2.2–2.6 mmol/l) concentrations over two years (PAM, pamidronate).

Table 1

Vitamin D challenge test (performed by administering 2000 IU of 25-hydroxyvitamin D₃(25(OH)D₃) for 10 days with alternate day measurement of calcium and vitamin D metabolites).

Fig.1



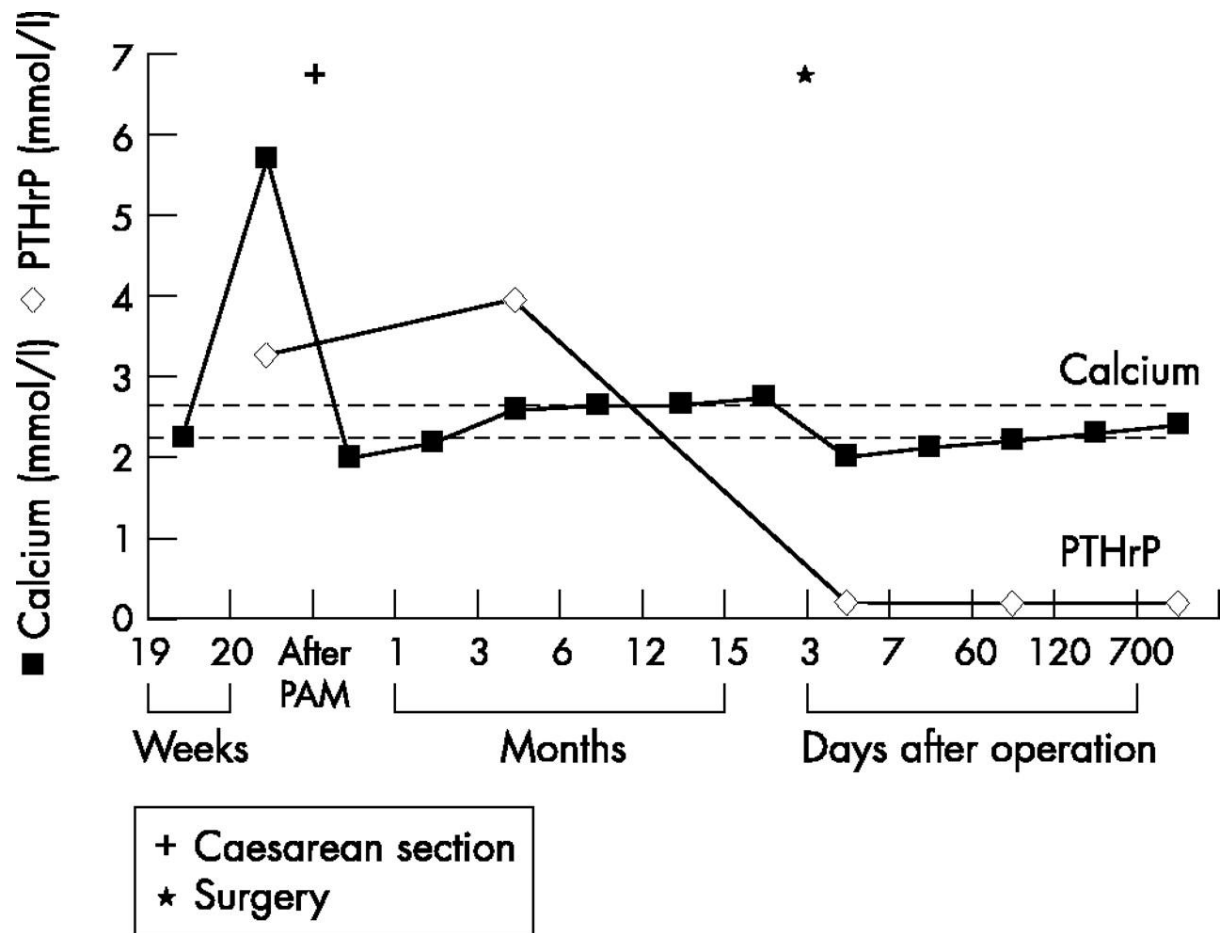

Tab.1

Day	Calcium (RR 2.2–2.6 mmol/l)	25(OH)D ₃ (RR 15–100 pmol/l)	1,25(OH) ₂ D ₃ (RR 20–120 pmol/l)
–2	2.13	62	160
0	2.66	41	239
2	2.89	66	208
4	2.97	80	187
6	2.68	75	212
8	3.08	85	205
10	3.15	97	231

1,25(OH)₂D₃, 1,25-dihydroxyvitamin D₃; RR, reference range.