



THE UNIVERSITY *of* EDINBURGH

Edinburgh Research Explorer

In vitro administration of sodium arsenite in mouse prepubertal testis induces germ cell loss and apoptosis

Citation for published version:

Anwar, N, Qureshi, IZ, Spears, N & Lopes, F 2020, 'In vitro administration of sodium arsenite in mouse prepubertal testis induces germ cell loss and apoptosis', *Toxicology in Vitro*.
<https://doi.org/10.1016/j.tiv.2020.104924>

Digital Object Identifier (DOI):

[10.1016/j.tiv.2020.104924](https://doi.org/10.1016/j.tiv.2020.104924)

Link:

[Link to publication record in Edinburgh Research Explorer](#)

Document Version:

Peer reviewed version

Published In:

Toxicology in Vitro

General rights

Copyright for the publications made accessible via the Edinburgh Research Explorer is retained by the author(s) and / or other copyright owners and it is a condition of accessing these publications that users recognise and abide by the legal requirements associated with these rights.

Take down policy

The University of Edinburgh has made every reasonable effort to ensure that Edinburgh Research Explorer content complies with UK legislation. If you believe that the public display of this file breaches copyright please contact openaccess@ed.ac.uk providing details, and we will remove access to the work immediately and investigate your claim.



***In vitro* administration of sodium arsenite in mouse prepubertal testis induces germ cell loss and apoptosis**

Naureen Anwar^a, Irfan Zia Qureshi^a, Norah Spears^b, Federica Lopes^{b,*}

^a Quaid-i-Azam University, Department of Animal Sciences, Laboratory of Animal and Human Physiology, PO Box 45320, Islamabad, Pakistan.

^b University of Edinburgh, School of Biomedical Sciences, Edinburgh, United Kingdom.

*Corresponding author: Centre for Reproductive Health, Queen's Medical Research Institute, University of Edinburgh, 47 Little France, Edinburgh EH16 4TJ, Scotland, UK.

E-mail: Federica.Lopes@ed.ac.uk ; Tel: +44 (0)131 242 9126

Abstract

High levels of arsenic contamination in drinking water pose serious health risks in numerous countries. The documentation reporting arsenic toxicity on reproduction and development is increasing, with evidence of arsenic inducing fertility and developmental issues. Nonetheless, the impact of arsenic exposure on the development of the male reproductive system is not fully elucidated. In the present study, we have investigated the direct effects of arsenic on prepubertal mouse testis using an *in vitro* testicular organ culture system. Culture medium was supplemented with a range of concentrations of sodium arsenite, examining effects of low (0.5 and 1 μ M) and high (10, 50, 100 μ M) concentrations, in cultures of post-natal day 5 CD1 mouse testis. *In vitro* exposure of low arsenic concentrations (0.5 or 1 μ M) for 6 days did not cause any change in the testicular morphology, germ cells density, or apoptotic marker cleaved

caspase 3 (CC3) expression. In contrast, exposure of prepubertal testis to high arsenic concentrations (10, 50 or 100 μ M) induced drastic changes: severe destruction of testicular morphology, with loss of seminiferous tubule integrity; a dose-dependent decrease in germ cell density, and a hundred-fold increase in CC3 expression after 50 μ M arsenic exposure. In conclusion, high arsenic treatment induced a dose-dependent induction of apoptosis and germ cell loss in prepubertal mouse testis.

Keywords:

Sodium arsenite; *in vitro*; prepubertal mouse; testis; toxicity.

1. Introduction

Arsenic is a metalloid naturally present in food, soil, and water (Duker et al., 2005; Huang et al., 2004) with a toxicity defined by its binding state; inorganic arsenic compounds are more toxic than organic compounds (Maitani et al., 1987; Styblo et al., 2000). Usually, natural water contains inorganic arsenic forms such as trivalent (As III) and pentavalent arsenic (As V) (Feng et al., 2001). Trivalent arsenic, such as sodium arsenite, is more toxic than the pentavalent form, for example sodium arsenate (Styblo et al., 2000; Vega et al., 2001). Arsenic is a potent carcinogen, its chronic exposure can lead to adverse effects on skin and on the cardiovascular, neurological and respiratory systems (reviewed in Abdul et al., 2015; Ratnaike, 2003).

Arsenic poisoning has become an escalating problem in many developing countries. Usually the contamination of drinking waters with arsenic occurs due to natural environmental

sources seeping into aquifers, mining, and other industrial activities (Sulanjari et al., 2015). In particular, in the past few decades its exposure through drinking water has vastly increased in Bangladesh, India, China, and Cambodia (Smith, 2003; Xie, 2011). Recently, the risk of arsenic exposure has also been reported to have worsened in Pakistan, exposing almost 50 million people to high levels of arsenic through drinking groundwater (Podgorski et al., 2017). Overall, more than 150 million people around the world are affected by drinking arsenic-contaminated water (Munoz et al., 2015): its chronic exposure is therefore a major concern for public health (Abhyankar et al., 2012).

There is a clear link between exposure to inorganic arsenic and male reproductive dysfunction (Feng et al., 2001; Kim and Kim, 2015; Lima et al., 2018; Wang et al., 2006). In the testis, exposure to arsenic can alter spermatogenesis, interrupt steroidogenesis, and reduce gonadotrophin as well as testosterone levels (Kim and Kim, 2015). *In vivo* studies investigating the reproductive toxicity of arsenic have shown effects on adult rodent reproductive system. For instance, Chang et al. (2007) reported reduced testicular weight and sperm count in mice after subchronic exposure to 20 or 40 mg/l sodium arsenite. Similarly, mice exposed to sodium arsenite via drinking water at concentration of around 530 μ mol/l presented with a significant reduction in sperm count and motility (Pant et al., 2001). A comparative study in male rats exposed to arsenite or arsenate suggested a higher reproductive toxicity of the inorganic form (Lima et al., 2018). A small number of *in vitro* studies have assessed effects of arsenic on embryonic development and reproduction. Different concentrations of sodium arsenite exert toxic effects on preimplantation development of mouse embryos, with 100 μ M arsenic concentration rapidly killing two-cell embryos, while 1 μ M impairs blastocyst formation (Muller et al., 1986). *In vitro* studies of arsenic on post-implantation mouse embryo development confirmed that sodium arsenite possesses higher toxicity compared to sodium

arsenate (Chaineau et al., 1990; Tabocova et al., 1996). Moreover, Sertoli cell lines undergo apoptosis after arsenic trioxide exposure (Kim et al., 2011).

In general, children are considered more sensitive to toxicants than adults (Scheuplein et al., 2002). There is an accumulating evidence of a strong negative impact of arsenic exposure in early life, includes link to increased mortality rates during both childhood (Rahman et al., 2013) and also adulthood (Yuan et al., 2007). Prepubertal testicular development is a highly sensitive stage and it is possible that toxicants such as arsenic may act differently on testis of young compared to adult males. Presently, only a few animal studies have examined the effects of arsenic on the reproductive axis of the prepubertal mammal: prepubertal rat prostate development has been found to be affected (Aquino et al., 2019), but that study provides little information about the testicular cell populations that could be damaged (i.e. somatic and/or germ cells); in one other study, prepubertal rats exposed to sodium arsenite (0.01 or 10 mg/l) for 30 days in the drinking water showed a significant disruption of normal testicular morphology (da Cunha de Medeiros et al., 2019).

Here, we have investigated the effect of sodium arsenite exposure on immature mouse testis using an *in vitro* culture system that supports the developing neonatal testis. *In vitro* models have been commonly used to elucidate the metabolism of arsenic (Drobna et al., 2009), and the testis culture model has already been used for other toxicological studies on the male gonad (Allen et al., 2020; Lopes et al., 2016; Nakamura et al., 2019; Smart et al., 2018).

2. Materials and Methods:

2.1. Animals

This work was approved by the Local Ethical Review Committee of the University of Edinburgh and conducted according to UK home office regulations. CD1 male mice, obtained

from University of Edinburgh breeding stock, were kept at 14 h:10 h light and dark photoperiod, provided *ad libitum* food (expanded RM3 diet, SDS; DMB Scotland) and water. All mice used in the experiments were euthanized by decapitation at post-natal day (PND) 5 for tissue collection or by cervical dislocation at PND 12 for age-matched control, with the day of the pup delivery considered as PND 0.

2.2. Tissue culture

PND 5 testes were collected, fragmented and cultured according to Lopes et al. (2016). In brief, for each culture run, testes from at least two mice were dissected, pooled together and placed into dissection medium Leibovitz L-15 (Invitrogen, UK) supplemented with 3mg/ml of bovine serum albumin (BSA; Sigma-Aldrich Ltd, UK) at 37°C. After removal of epididymis and tunica albuginea, testes were fragmented into approximately 0.5mm³ pieces, using a scalpel blade. Fragments that were homogeneous in size were randomly distributed on a 24-well culture plate (Greiner Bio-one, UK), with testes obtained from two pups per litter for each culture run. On the first day of culture (Day 1), each testicular fragment was placed on a floating polycarbonate membrane (Whatman, Camlab Ltd, Cambridge, UK) per each well, containing 1 ml α -Minimal Essential Medium (MEM; Invitrogen, UK) supplemented with 10% Knockout Serum Replacement (Invitrogen, UK); half of the medium was replaced with fresh medium on Days 4 and 6. The culture plate was incubated at 34°C, 5% CO₂. Fragments were left untreated for the first 24 h (Day 1). From Day 2 of culture, testicular fragments were exposed to different concentrations of sodium arsenite prepared from a stock solution of 0.05 mol/l (0.1N) Tritipur®reag. (Merck, Germany). Sodium arsenite solution was diluted in culture medium and final concentrations were prepared through serial dilutions. Two sets of experiments (low and high arsenic doses) were performed with cultures maintained for seven days, of which six days were with arsenic exposure (Days 2-7): the *in vitro* study on mouse embryos arsenic exposure was used as a reference for selection of the highest dose (Muller et al., 1986). The first

experiment (low arsenic doses) comprised of 0.5 and 1 μ M sodium arsenite concentrations, whereas the second experiment (high arsenic doses) included concentrations of 10, 50 and 100 μ M arsenic. In each culture run, the arsenic effect was compared to a culture control that had been maintained throughout in arsenite-free medium. Each experiment was repeated six times, including six culture runs, six histological and immunohistochemistry (IHC) runs and six sets of image analysis. On Day 7, tissues were fixed for 1 h in 10% neutral buffered formalin (Sigma Aldrich, UK) prior to IHC, or in Bouin's fluid (Sigma Aldrich Ltd, UK) prior to histological examination. Tissues were placed in 3% agar (Sigma Aldrich Ltd, UK) blocks and then embedded in paraffin wax prior to sectioning.

2.3. Histology/ Immunohistochemistry

Five μ m thick serial sections were cut. A middle section from each tissue fragment was dewaxed, rehydrated through a series of decreasing alcohol concentrations, stained with hematoxylin and eosin (H&E), and used for morphological analysis. A serial section next to the middle section used for histological examination was selected for IHC reactions. Sections were dewaxed, rehydrated, and processed for antigen retrieval with citrate buffer (10mM sodium citrate, pH 6, Fisher Scientific, UK). In between each step, slides were washed with phosphate-buffered saline (Fisher Scientific, UK) with 0.1% Triton X (PBSTx, Sigma-Aldrich, UK). Blocking used 20% normal goat serum diluted in PBSTx supplemented with 5% w/v BSA for 1 h at room temperature. Primary antibodies were applied and incubated overnight in a humidified environment: (i) rabbit anti-cleaved caspase 3 (CC3) antibody (9661S, 1:500 dilution; Cell Signaling Technology, USA) and (ii) mouse anti-DEAD-box helicase 4 (DDX4)/Mouse Vasa Homologue (MVH) antibody (ab27591, 1:100 dilution; Abcam, UK). After washing, appropriate secondary antibodies were applied (both 1:200 dilution): (i) goat anti-rabbit biotinylated (E0432, DakoCytomation, Denmark) and (ii) Alexafluor goat anti-mouse IgG1 568nm (A-21124, Invitrogen, UK). Omission of primary or secondary antibodies

were used as technical negative controls. For CC3, the visualization reagent Streptavidin Alexa Fluor 488 conjugate (S-32354, Invitrogen, UK) was subsequently applied at 1:200 dilution. All sections were counterstained with 4,6-Diamidino-2-phenylindole (DAPI; Invitrogen, UK) and mounted with Vectashield hard-set mounting medium (Vector Laboratories, USA).

2.4. Image attainment and analysis

H&E stained sections were photomicrographed (DMLB Leica microscope, Leica Microsystems Ltd, UK), with images taken using a DFC369FX camera on a Leica DM5500B microscope (Leica Microsystem Ltd, UK), using filters for DAPI, A4 (BP 360/40); for Alexa Fluor 488, N3 (BP 546/12); for Alexa Fluor 568, Y5 (BP 620/60). Image J software was used for image analysis, with the assessor blind as to treatment. Germ cells (MVH⁺) were analyzed by manual counting and the total number given relative to the area of seminiferous tubule, in order to obtain a value for germ cell density (number of cells that were MVH-positive divided by seminiferous tubule area in mm²). Density was also determined for whole section area (number of MVH positive cells divided by the area of section in mm²) to allow determination of germ cell density even where tubule integrity had been disrupted to the extent that precluded measurement of tubule area. For CC3, fluorophore area was measured as a percentage of tubule, interstitium and section area (proportion of CC3-positive area in mm² relative to area of seminiferous tubule, interstitium or whole section, all in mm²).

2.5. Statistical analysis

GraphPad Prism was used for statistical analyses. The statistical significance of any difference between the control group and the arsenic-treated groups was determined by one-way ANOVA, followed by Dunnett's *post hoc* test where the ANOVA was statistically significant. For analyses including only 2 experimental groups (comparison of the control group to the 10 µM sodium arsenite treatment group for: density of germ cells in the

seminiferous tubules, and percentage of seminiferous tubule or interstitium area positive for CC3), paired T-test was performed. Data is expressed as mean \pm SEM, with $p \leq 0.05$ considered statistically significant.

3. Results

3.1. Morphological analysis

To assess the impact of sodium arsenite on the developing testis of prepubertal (PND 5) mouse, testis fragments were exposed *in vitro* for six days to low or high concentrations of sodium arsenite, compared with arsenite-free culture control testicular fragments in each case. Morphological changes were evaluated on H&E stained sections (Fig. 1).

Figure 1

A: Uncultured control



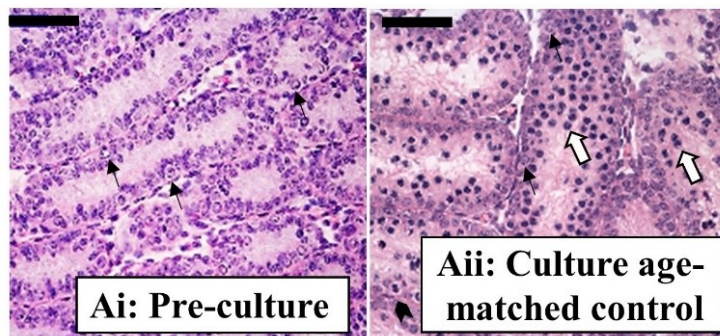

B: Low Sodium Arsenite Doses Experiment



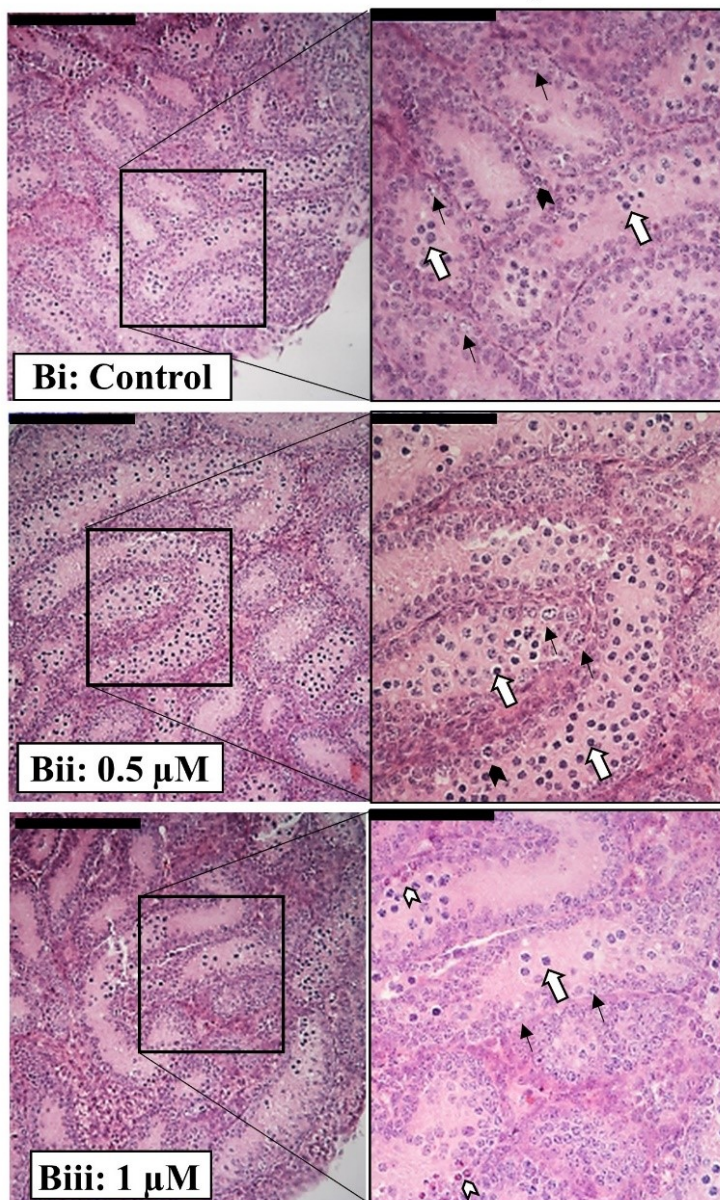

C: High Sodium Arsenite Doses Experiment

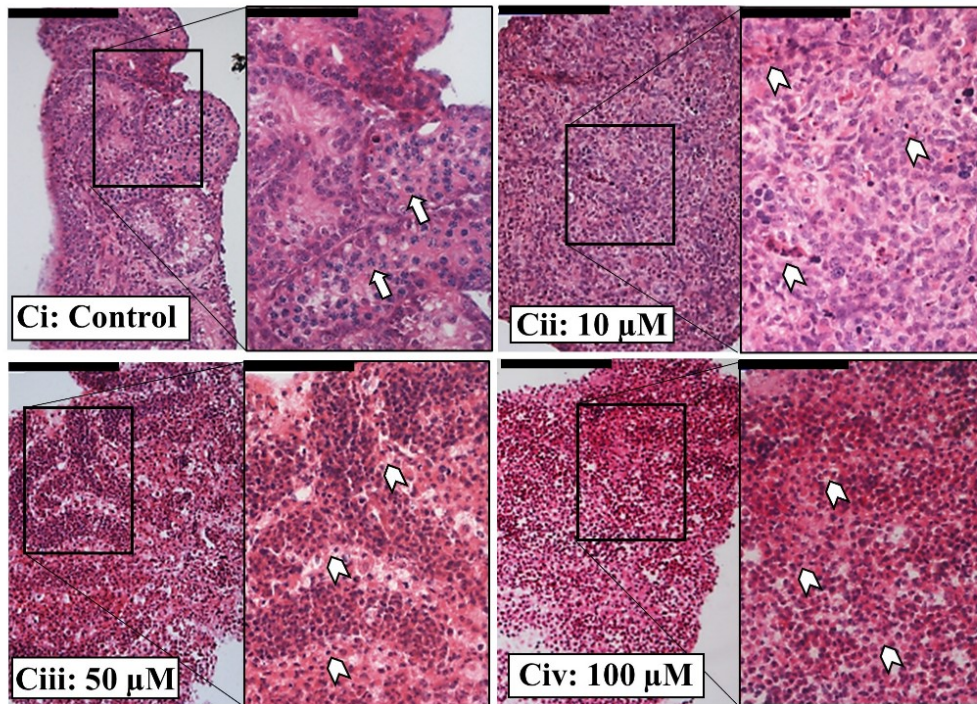

Figure 1. Morphological changes of prepubertal mouse testis induced by *in vitro* exposure to sodium arsenite. Representative images of hematoxylin and eosin stained sections of uncultured and cultured testis fragments. Pre-culture control tissue (**Ai**) obtained from PND 5 mouse showed germ cells only at the spermatogonial stage (**black arrow**), while testes from mice age-matched to be equivalent to end of culture control testis (PND 12: **Aii**) showed germ cells that have entered meiosis (spermatocytes, **white arrow**). Representative images showing the effect on testis morphology of low (**B**) and high (**C**) concentrations of arsenic. Control tissues in both the low dose (**Bi**) and high dose experiment (**Ci**), as well as low doses of arsenic (**Bii**: 0.5 μ M sodium arsenite; **Biii**: 1 μ M sodium arsenite) preserved normal morphology, with germ cells lining the basal membrane (**black arrow**), some cells undergoing mitosis (**black arrow head**) and several differentiating germ cells (spermatocytes, **white arrow**) accumulating in the forming lumen of well-defined seminiferous tubules. High doses of arsenic caused dramatic morphological changes, starting at 10 μ M sodium arsenite (**Cii**) with evidence

of apoptotic/necrotic cells (**white arrowhead**), and with disruption or loss of seminiferous tubule integrity at 50 μ M (**Ciii**) and 100 μ M sodium arsenite (**Civ**). B-C: scale bars represent 100 μ m; A and insets: scale bars represent 50 μ m.

The morphology of control testicular fragments was well preserved at the end of the six day culture period for both sets of experiments: necrosis was not present in the centre of the section, seminiferous tubule structure and integrity was maintained, with many germ cells lined along the basement membrane of all tubules, several actively undergoing a mitotic division (Fig. 1 Bi and Ci). Control tissues closely resembled the morphology of equivalent age-matched PND 12 testis (Fig. 1 Aii), with mitotically active spermatogonia lining the basal lamina and spermatocytes in the lumen of the seminiferous tubules, showing that the culture system supports physiological testicular development, given that pre-culture control testis displayed presence of germ cells only at the spermatogonial stage (Fig. 1 Ai). Exposure to low sodium arsenite concentrations did not cause any morphological changes in seminiferous tubules when compared to the control group: seminiferous tubules maintained their physiological shape with abundant spermatogonial germ cells present in tissues treated with both low arsenic doses (0.5 or 1 μ M; Fig. 1 Bii and Biii). In contrast, higher concentrations of sodium arsenite severely disrupted normal testicular morphology (Fig. 1 Cii, Ciii, and Civ). Apoptotic/necrotic cells were present, as evidenced by dense dark staining of the chromatin and more intense pink/red staining of the cytoplasm, and seminiferous tubules were irregularly defined, particularly at the 50 or 100 μ M arsenic doses.

3.2. Germ cell density

Density of spermatogonial germ cells (MVH⁺) was assessed at the end of the culture period for both sets of experiments, low and high arsenic doses (Figs 2 and 3 respectively).

219

220

Figure 2

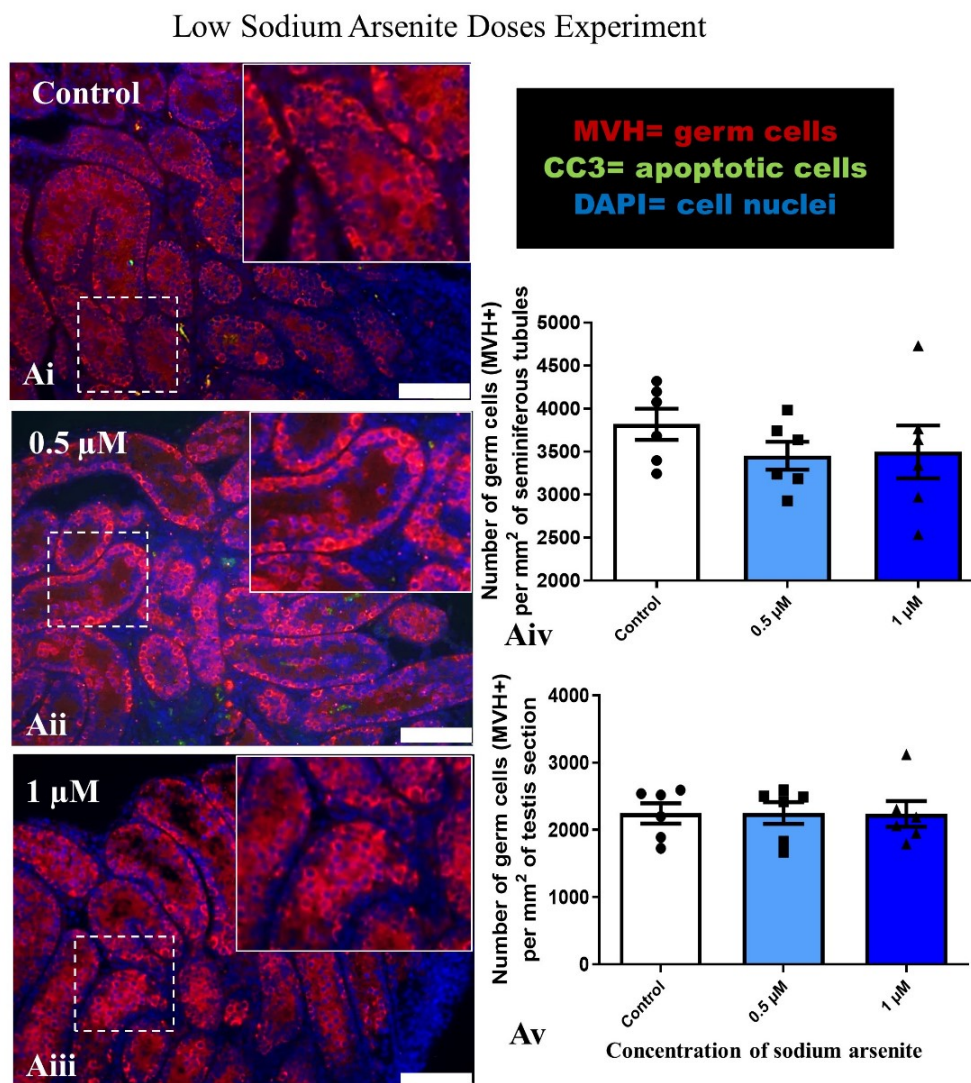

221

222 **Figure 2. Effect of low sodium arsenite concentrations *in vitro* exposure on germ cell**
 223 **density and apoptosis in the prepubertal mouse testis.** Photomicrographs showing
 224 immunohistochemical localization of MVH (red) and CC3 (green) expression, counterstained
 225 with DAPI (blue) in representative images of low dose arsenic experiment. In control tissue
 226 (**Ai**), as well as in the testis fragments exposed to low doses of arsenic (**Aii**, 0.5 μM sodium
 227 arsenite; **Aiii**, 1 μM sodium arsenite), germ (MVH⁺) cells were abundant and apoptotic (CC3⁺)

228 areas were sparse. Scale bars represent 100 μm . Graphs show germ cell density: the number of
229 MVH⁺ cells per mm^2 of seminiferous tubules (**Aiv**) and per mm^2 of section (**Av**). Density of
230 germ cells was unaffected in the low arsenic dose treated testis fragments compared to that of
231 control tissue. Data represents individual data points (N=6), mean \pm SEM.

232

233 **Figure 3**

High Sodium Arsenite Doses Experiment

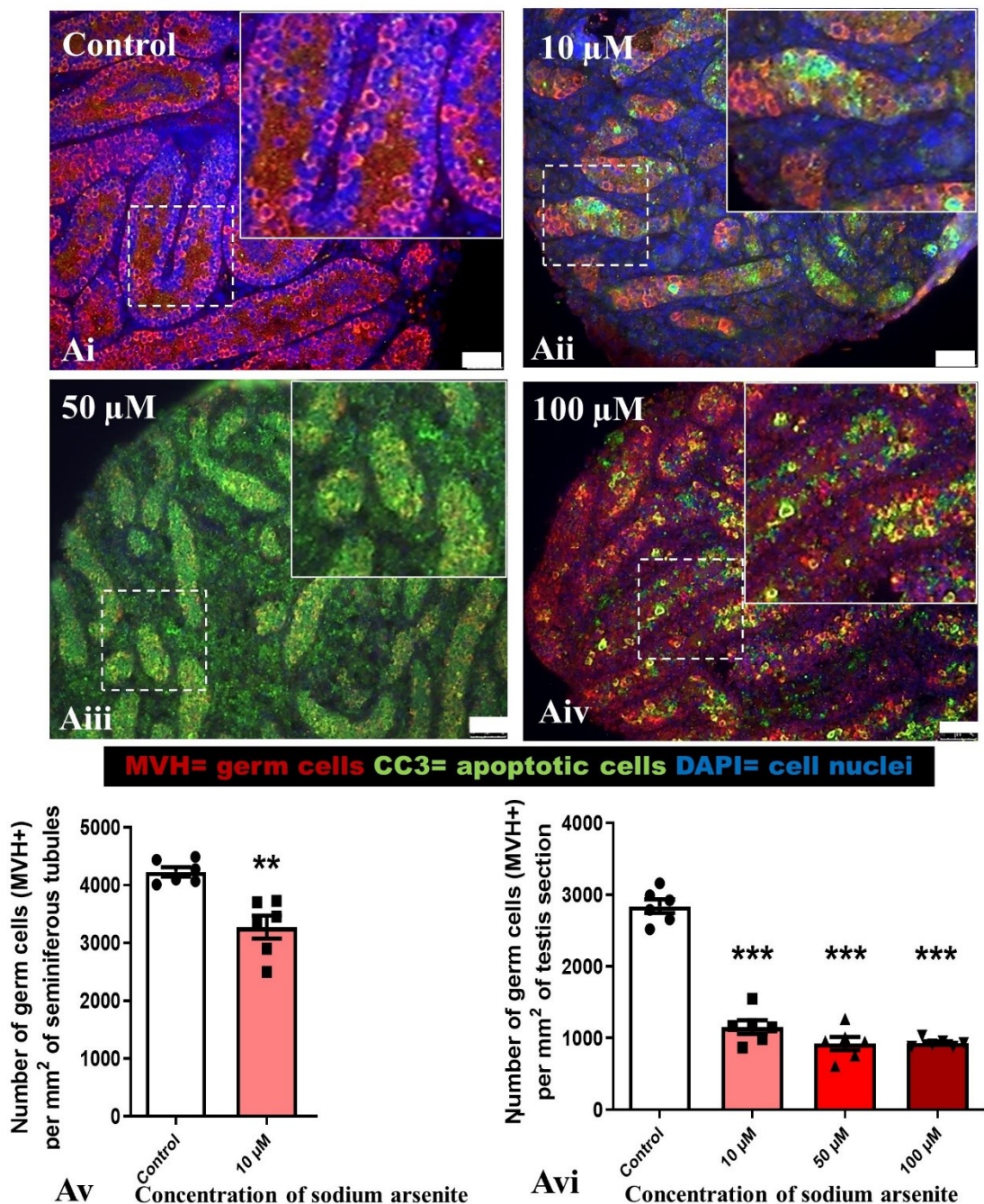

Figure 3. Effect of high sodium arsenite concentrations *in vitro* exposure on germ cell density and apoptosis in the prepubertal mouse testis. Photomicrographs showing immunohistochemical localization of MVH (red) and CC3 (green) expression, counterstained with DAPI (blue) in representative images of high dose arsenic experiment. In control tissue

(Ai), germ (MVH⁺) cells were abundant, and apoptotic (CC3⁺) areas were sparse. In contrast, in all arsenic treated groups (Aii, 10 μ M; Aiii, 50 μ M; Aiv, 100 μ M sodium arsenite) a lower density of germ cells was present, with vast areas of CC3 expression. Graphs show germ cell density: the number of MVH⁺ cells per mm² of seminiferous tubules (Av) and per mm² of section (Avi). A significant reduction in germ cell density occurred in all three groups exposed to high concentrations of sodium arsenite compared to control tissue. Note that it was not possible to obtain data about germ cell density within seminiferous tubules in the 50 and 100 μ M arsenic dose groups due to severe loss of tubule integrity. Data represent individual data points (N=6), mean \pm SEM. ** and *** indicate $p < 0.01$ and 0.001 , respectively.

Control tissues had many MVH⁺ cells lining the seminiferous tubule basal membrane (Fig. 2 Ai and 3 Ai). Similarly, germ cells were numerous in testis fragments exposed to low doses of sodium arsenite (Fig. 2 Aii and Aiii). In contrast, testis exposed to high doses of arsenic contained only sparsely distributed germ cells (Fig. 3 Aii, Aiii, and Aiv). Analysis confirmed that, in comparison to control tissue, germ cell density per tubule area and per section area of treated tissues in the low arsenic dose experiment remained unaffected (p -value 0.47 and 0.99 for 0.5 and 1 μ M respectively; Fig. 2 Aiv and Avi); in contrast, in the high arsenic doses experiment, sodium arsenite exposure caused a significant decrease in germ cell density (Fig. 3 Av and Avi). Compared to the control group, germ cell density per tubule area was significantly reduced in 10 μ M arsenic treated tissues, even though tubule integrity was still maintained ($p < 0.01$) (Fig. 3 Av). Due to seminiferous tubule disruption in tissues exposed to higher doses of sodium arsenite, it was not possible to accurately define tubule margins: as a consequence, in these cases density of MVH⁺ cells was assessed only relative to testis section area (Fig. 3 Avi): germ cell density per area of testis section decreased by a 2.5-fold magnitude

after 10 μ M arsenic treatment, while after 50 or 100 μ M exposure the decrease was 3-fold for all three doses ($p < 0.001$ for all).

3.2. Analysis of apoptosis

Activation of the apoptotic marker CC3 was measured at the end of the culture period. In the experiment using low arsenic doses, expression of CC3 was low overall, with arsenic exposed tissues (Fig. 2 Aii and Aiii) similar to those of control tissues (Fig. 2 Ai). In contrast, exposure to high doses of sodium arsenite induced increased CC3 expression (Fig. 3 Aii, Aiii, and Aiv) compared to control tissue (Fig. 3 Ai).

Analysis of apoptosis after exposure to low arsenic doses, revealed that the treatment did not affect the area of CC3 expression (Fig. 4 A): the percentage of the seminiferous tubule (Fig 4 Ai), interstitium (Fig 4 Aii) and total section (Fig 4 Aiii) area expressing CC3 was similar to that of control tissue ($p = 0.968, 0.88$ and 0.958 , respectively).

Figure 4

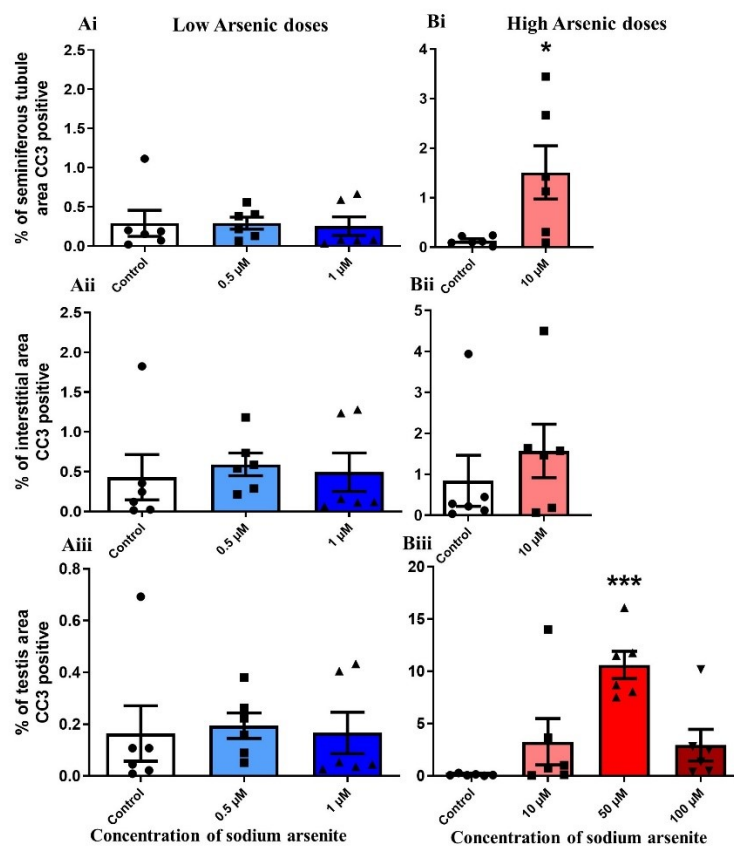

Figure 4. Apoptosis of the prepubertal mouse testis was induced by *in vitro* exposure to high arsenic doses. Percentage of CC3 positive area of testicular fragments was not affected by low arsenic doses exposure compared to control (**Ai**, **Aii**, **Aiii**). However, exposure to 10 μ M arsenic increased the CC3 positive area of seminiferous tubules (**Bi**). In the interstitium, exposure to 10 μ M did not affect CC3 expression compared to control tissue (**Bii**). The percentage of CC3 expression per total section area was increased compared with control after 50 μ M arsenic exposure only (**Biii**). Note that it was not possible to obtain data about apoptosis within seminiferous tubules in the 50 and 100 μ M arsenic dose groups due to the severe loss of tubule integrity. Data represent individual data points (N=6), mean \pm SEM. * and *** indicate p < 0.05 and 0.001, respectively.

As per the analysis of germ cell density, in the high arsenic dose experiment, the loss of the seminiferous tubule integrity after exposure to 50 and 100 μ M sodium arsenite rendered it impossible to analyze CC3 expression per unit tubule area. In the 10 μ M treatment group, 1.5% of the seminiferous tubule area expressed CC3, significantly increased over expression in the control tissue ($p < 0.05$; Fig. 4 Bi). No change was seen outside of the tubule areas, with the percentage of the interstitium expressing CC3 unaffected by treatment ($p = 0.43$; Fig. 4 Bii). When examining the tissue as a whole, CC3 expression increased a hundred-fold in tissues exposed to 50 μ M sodium arsenite compared to control tissue (Fig. 4 Biii). All three of the high arsenic doses exhibited increased CC3 expression compared to control tissue (3.2%, 10.5%, and 2.9% of the section area CC3-positive in the 10, 50, and 100 μ M treatment groups respectively, compared to 0.1% of the tissue CC3-positive in the control tissue), although only the 50 μ M sodium arsenite group reached statistical significance ($p < 0.001$; Fig. 4 Biii).

4. Discussion

Arsenic is a well-known carcinogen present naturally in the Earth's crust. Human and animal exposure to arsenic is a common consequence of consumption of contaminated food or water, or arising from the use of contaminated water for crop irrigation. Arsenic is also used in a variety of industrial processes, contributing to its environmental distribution as well as representing a risk of occupational exposure. Both chronic and acute exposure to arsenic can contribute to a spectrum of diseases in humans. Effects of arsenic on adult male reproduction has been studied, with reports that arsenic inhibits steroidogenesis, causes spermatotoxicity, and adversely impacts on the weight of the reproductive organs of mice *in vivo* (Pant et al., 2004; Sarkar et al., 2003). Similarly, *in vivo* arsenic exposure induces biochemical and

314 morphological changes in adult rat testis (de Araujo Ramos et al., 2017). Given the marked
315 differences between the pre- and post-pubertal testis, it is important to investigate effects of
316 sodium arsenite directly on the developing male reproductive tissues; with, in contrast, little
317 information available: thirty-day administration of sodium arsenite to prepubertal rats induced
318 dysfunction of normal prostate development (Aquino et al., 2019), spermatogenesis and
319 epididymal structure (da Cunha de Medeiros et al., 2019). Here, we have used an *in vitro* culture
320 system of prepubertal mouse testis to assess the impact of arsenic on the testicular development.
321 The culture system used is capable of supporting testicular development (Sato et al., 2011) and
322 has already been used by our group (Allen et al., 2020; Lopes et al., 2016; Smart et al., 2018)
323 as well as others (Chapin et al., 2016; Nakamura et al., 2019; Park et al., 2020) for toxicological
324 studies on the prepubertal testis. In the results reported here, consistency and health of the
325 control tissue, along with the presence of active spermatogenesis within the vast majority of
326 seminiferous tubules and the absence of any necrotic central area, strengthens the suitability of
327 this culture model for the evaluation of the short-term impact of a toxicant on the immature
328 testis (Chapin et al., 2016; Nakamura et al., 2019). Use of such *in vitro* models, in addition to
329 allowing strict control over exposure conditions, also complies with regulations requiring
330 reduction of animal suffering by avoiding *in vivo* administration. This is particularly important
331 here because there is little information about the toxicological effect of arsenic upon neonatal
332 mice and because it allows examination of the effects of arsenic on the early reproductive
333 system whilst avoiding the inherent difficulties that come with administration of a toxicant to
334 early neonatal animals (Twaddle et al., 2019). Nonetheless, the absence of physiological
335 pharmacokinetics of arsenic in the body, inevitably influencing circulating and tissue arsenic
336 levels, needs to be taken into account when extrapolating data from the present work, as for
337 any *in vitro* study. It is known that some metabolic processes, such as methylation, increase
338 renal clearance, reducing arsenic toxicity, although it can also produce even more cytotoxic

compounds (Drobna et al., 2009; Twaddle et al., 2018a). Furthermore, a non-linear relationship has been observed between dose of arsenic administered to experimental animals and its metabolism and toxicity, given which it could be difficult to interpret *in vivo* experiments that use doses higher than human exposure (Twaddle et al., 2018b).

Exposure to low sodium arsenite concentrations (0.5 or 1 μ M) for six days did not appear to affect mouse testis integrity, with regularly shaped seminiferous tubules lined by germ cells at spermatogonial and spermatocyte phases. On the other hand, high arsenic concentrations (10, 50, or 100 μ M) caused significant changes in the testicular structure, with a dose-response pattern: sodium arsenite at 10 μ M concentration induced a significant damage with a number of degenerating cells, despite leaving the seminiferous tubule morphology reasonably well distinguishable, while both 50 and 100 μ M sodium arsenite treatments drastically compromised seminiferous tubule structure. In all three high arsenic doses, the germ cell population was drastically reduced. The extensive disorganization along with loss of germ cells, shape, as well as shrinkage of the seminiferous tubule observed in the present study after high arsenic exposure is in line with similar observations previously reported in the adult testis after arsenic exposure *in vivo* (Baltaci et al., 2016; Ferreira et al., 2012). A study on the effect of arsenic on prepubertal rats showed abnormal testicular structure with impairment of Sertoli cell number (da Cunha de Medeiros et al., 2019). That study revealed no dose-response pattern, with the both low and high doses administered causing similar effect on the testis, in contrast with results here where a difference effects are observed in low and high concentrations. Nonetheless, a direct comparison between the two studies is challenging, as the *in vivo* study on rats used only two arsenic doses and for an extended (30-day) period of exposure (da Cunha de Medeiros et al., 2019), while our *in vitro* study exposed mouse tissues to five different concentrations for six days. A dose-dependent reduction of germ cells has been already

reported in adult mice exposed *in vivo* to sodium arsenite both short- and long-term (Sanghamitra et al., 2008; Zeng et al., 2019).

Results here also showed an increase in the density of apoptotic cells present within seminiferous tubules after exposure to 10 μ M sodium arsenite, with an increase in apoptosis also seen in the 50 μ M sodium arsenite treatment group: in the latter case, tubules were ill defined, and so analysis could only examine density of apoptotic cells across the entire testicular section. Paradoxically, the increased expression of CC3 after exposure to 100 μ M of sodium arsenite did not reach statistical significance. One possible explanation could be that at the top dose, apoptotic cells died shortly after arsenic administration and the CC3 signal had disappeared relatively rapidly, long before the six days culture end point: the entire apoptotic cell death process can be complete within as short a time as 2-3 hours (Elmore, 2007). Apoptosis is self-destruction process which can occurs by intrinsic and/or extrinsic pathways (Dua et al., 2015). Reactive oxygen species (ROS) produced by mitochondria are considered as the biochemical mediators of apoptosis (reviewed in Orrenius et al., 2015), thus a high enough accumulation of ROS can initiate apoptosis (reviewed in Redza-Dutordoir and Averill-Bates, 2016). Arsenic is known to cause oxidative stress by increasing ROS production and reducing antioxidant defense systems (Yamanaka et al., 1991). Available literature indicates that *in vivo* arsenic exposure can cause an increase in testicular oxidative stress and apoptosis (Das et al., 2009; Uygur et al., 2016). Here, it is possible that high arsenic exposure to the prepubertal testis culture might have induced ROS generation and oxidative stress, thus resulting in cleaved caspase-3-mediated apoptosis.

According to the World Health Organization (WHO), water is safe for drinking only where there are concentrations of arsenic that are less than 10 parts per billion (ppb) (Brown and Ross, 2002), but the concentrations of arsenic in the drinking water in some areas of developing countries such as Pakistan, Bangladesh, Bihar and India are well above that limit

(Brammer and Ravenscroft, 2009; Sanjrani et al., 2017). For instance, in Bangladesh, the national standard for arsenic in drinking water is set at 50 ppb, although survey results have shown that 25% of wells providing domestic water exceed even that level (Ravenscroft, 2005). Analysis of water from irrigation shallow tube wells in Bangladesh has revealed that most of them produce water with levels above 100 ppb arsenic, in several instances even above 200 ppb arsenic (Islam, 2005). Top arsenic concentrations of 1891 ppb have been found in Bihar and India (Ghosh, 2007), with the highest of all in Nepal, 2629 ppb arsenic (Shrestha, 2003). The doses of sodium arsenite used in the present study are greater than the WHO safe limits of arsenic in the drinking water, but the doses used in the low arsenic study are well within the range of arsenic concentrations found in drinking water in several developing countries (Ghosh, 2007); our low arsenic doses of 0.5 and 1 μ M correspond to 64 and 129 ppb, respectively. In the present study, lower doses administered for the short period of six days did not affect testicular development. These results cannot, however, exclude the possibility that chronic long-term exposure to such concentrations of arsenic may be detrimental to the prepubertal testis, and further longer term studies are advisable. Several studies on rodents have revealed arsenic accumulation in the testis and other accessory sex organs (Dua et al., 2015; Pant et al., 2001; Prathima et al., 2018). Such persistent nature after accumulation in the reproductive organs can also adversely impact the developing testis in both human and animals. Furthermore, it is possible that other physiological processes have been compromised outside those assessed in the present study that might influence fertility in the adulthood. In the high arsenic doses experiment here, the lowest concentration of 10 μ M, corresponding to 1299 ppb arsenic, was highly detrimental to normal testicular physiology even after six days of exposure, with increased cell death and a reduction in spermatogonial germ cell density. Such dose is below the top concentrations of arsenic found in irrigation shallow tube wells, wells that are used as a source of drinking water for local populations in rural areas of developing countries.

Data here suggest a potential concerning scenario for the population living in the highly arsenic contaminated rural areas. Caution needs to be exercised before extrapolating data obtained from an *in vitro* mouse study such as this to the situation in human and animal populations, in light of the limitations previously discussed: as such, further studies are required in order to confirm the translational risk of future fertility impairment for young boys. This is likely to include the need for *in vivo* studies, in order to fully evaluate the long-term impact, and the effect of metabolic processes on arsenic circulating levels and toxicity. Comparative *in vivo* studies would also be required to validate the *in vitro* system. Such investigation should be extended to the fertility of large animals; in areas where animal husbandry is an important economic factor, arsenic-induced infertility of farm animals could represent a further financial burden for the unstable economy of farmers in developing countries.

In conclusion, using a short term culture system of mouse prepubertal testis, this study shows that exposure to high levels of arsenic for six days caused a dose dependent reduction of spermatogonial germ cells and a marked increase in testicular cell apoptosis.

Conflict of Interest

The authors declare no conflict of interest.

Funding

The present work was funded by Higher Education Commission, Pakistan.

435 **References**

- 436 Abdul, K.S., Jayasinghe, S.S., Chandana, E.P., Jayasumana, C., De Silva, P.M., 2015. Arsenic and human
437 health effects: A review. *Environ Toxicol Pharmacol* 40, 828-846.
- 438 Abhyankar, L.N., Jones, M.R., Guallar, E., Navas-Acien, A., 2012. Arsenic exposure and hypertension: a
439 systematic review. *Environ Health Perspect* 120, 494-500.
- 440 Allen, C.M., Lopes, F., Mitchell, R.T., Spears, N., 2020. Comparative gonadotoxicity of the
441 chemotherapy drugs cisplatin and carboplatin on prepubertal mouse gonads. *Mol Hum Reprod* 26,
442 129-140.
- 443 Aquino, A.M., Salata, G.C., Pinho, C.F., de Freitas, A., Perico, L.L., de Lion Siervo, G.E.M., Mendes, L.O.,
444 Da Cunha De Medeiros, P., Justulin, L.A., Fernandes, G.S.A., Perobelli, J.E., Scarano, W.R., 2019. Arsenic
445 exposure during prepuberty alters prostate maturation in pubescent rats. *Reprod Toxicol* 89, 136-144.
- 446 Baltaci, B.B., Uygur, R., Caglar, V., Aktas, C., Aydin, M., Ozen, O.A., 2016. Protective effects of quercetin
447 against arsenic-induced testicular damage in rats. *Andrologia* 48, 1202-1213.
- 448 Brammer, H., Ravenscroft, P., 2009. Arsenic in groundwater: a threat to sustainable agriculture in
449 South and South-east Asia. *Environ Int* 35, 647-654.
- 450 Brown, K.G., Ross, G.L., 2002. Arsenic, drinking water, and health: a position paper of the American
451 Council on Science and Health. *Regul Toxicol Pharmacol* 36, 162-174.
- 452 Chaîneau, E., Binet, S., Pol, D., Chatellier, G., Meininger, V., 1990. Embryotoxic effects of sodium
453 arsenite and sodium arsenate on mouse embryos in culture. *Teratology* 41, 105-112.
- 454 Chang, S.I., Jin, B., Youn, P., Park, C., Park, J.D., Ryu, D.Y., 2007. Arsenic-induced toxicity and the
455 protective role of ascorbic acid in mouse testis. *Toxicol Appl Pharmacol* 218, 196-203.
- 456 Chapin, R.E., Winton, T., Nowland, W., Danis, N., Kumpf, S., Johnson, K., Coburn, A., Stukenborg, J.B.,
457 2016. Lost in translation: The search for an in vitro screen for spermatogenic toxicity. *Birth Defects*
458 *Res B Dev Reprod Toxicol* 107, 225-242.
- 459 da Cunha de Medeiros, P., Samelo, R.R., Silva, A.P.G., da Silva Araujo Santiago, M., Duarte, F.A., de
460 Castro, I.B., Perobelli, J.E., 2019. Prepubertal exposure to low doses of sodium arsenite impairs
461 spermatogenesis and epididymal histophysiology in rats. *Environ Toxicol* 34, 83-91.
- 462 Das, J., Ghosh, J., Manna, P., Sinha, M., Sil, P.C., 2009. Taurine protects rat testes against NaAsO₂-
463 induced oxidative stress and apoptosis via mitochondrial dependent and independent pathways.
464 *Toxicol Lett* 187, 201-210.
- 465 de Araujo Ramos, A.T., Diamante, M.A.S., de Almeida Lamas, C., Dolder, H., de Souza Predes, F., 2017.
466 Morphological and morphometrical changes on adult Wistar rat testis caused by chronic sodium
467 arsenite exposure. *Environ Sci Pollut Res Int* 24, 27905-27912.
- 468 Drobna, Z., Styblo, M., Thomas, D.J., 2009. An Overview of Arsenic Metabolism and Toxicity. *Curr*
469 *Protoc Toxicol* 42, 4.31.31-34.31.36.
- 470 Dua, T.K., Dewanjee, S., Gangopadhyay, M., Khanra, R., Zia-Ul-Haq, M., De Feo, V., 2015. Ameliorative
471 effect of water spinach, *Ipomea aquatica* (Convolvulaceae), against experimentally induced arsenic
472 toxicity. *J Transl Med* 13, 81.
- 473 Duker, A.A., Carranza, E.J., Hale, M., 2005. Arsenic geochemistry and health. *Environ Int* 31, 631-641.
- 474 Elmore, S., 2007. Apoptosis: a review of programmed cell death. *Toxicol Pathol* 35, 495-516.
- 475 Feng, Z., Xia, Y., Tian, D., Wu, K., Schmitt, M., Kwok, R.K., Mumford, J.L., 2001. DNA damage in buccal
476 epithelial cells from individuals chronically exposed to arsenic via drinking water in Inner Mongolia,
477 China. *Anticancer Res* 21, 51-57.
- 478 Ferreira, M., Matos, R.C., Oliveira, H., Nunes, B., Pereira Mde, L., 2012. Impairment of mice
479 spermatogenesis by sodium arsenite. *Hum Exp Toxicol* 31, 290-302.
- 480 Ghosh, A.S., S.K. Bose, N. Chowdhary, S., 2007. Arsenic contaminated aquifers: a study of the Ganga
481 levee zone in Bihar, India. Symposium on Arsenic: the geography of a global problem, Royal
482 Geographical Society, London.
- 483 Huang, C., Ke, Q., Costa, M., Shi, X., 2004. Molecular mechanisms of arsenic carcinogenesis. *Mol Cell*
484 *Biochem* 255, 57-66.

485 Islam, M.R.J., M. Rahman, G.K.M.M, Miah, M.A.M. Farid, A.T.M. Panaullah, G.M. Loeppert, R.H.
 486 Duxbury, J.M. Meisner, C.A. , 2005. Arsenic in paddy soils of Bangladesh: Levels, distribution and
 487 contribution of irrigation and sediments. . Symposium on the Behaviour of Arsenic in Aquifers, Soils
 488 and Plants: Implications for Management, Dhaka.
 489 Kim, Y.J., Chung, J.Y., Lee, S.G., Kim, J.Y., Park, J.E., Kim, W.R., Joo, B.S., Han, S.H., Yoo, K.S., Yoo, Y.H.,
 490 Kim, J.M., 2011. Arsenic trioxide-induced apoptosis in TM4 Sertoli cells: the potential involvement of
 491 p21 expression and p53 phosphorylation. *Toxicology* 285, 142-151.
 492 Kim, Y.J., Kim, J.M., 2015. Arsenic Toxicity in Male Reproduction and Development. *Dev Reprod* 19,
 493 167-180.
 494 Lima, G.D.A., Sertorio, M.N., Souza, A.C.F., Menezes, T.P., Mouro, V.G.S., Goncalves, N.M., Oliveira,
 495 J.M., Henry, M., Machado-Neves, M., 2018. Fertility in male rats: Disentangling adverse effects of
 496 arsenic compounds. *Reprod Toxicol* 78, 130-140.
 497 Lopes, F., Smith, R., Nash, S., Mitchell, R.T., Spears, N., 2016. Irinotecan metabolite SN38 results in
 498 germ cell loss in the testis but not in the ovary of prepubertal mice. *Mol Hum Reprod* 22, 745-755.
 499 Maitani, T., Saito, N., Abe, M., Uchiyama, S., Saito, Y., 1987. Chemical form-dependent induction of
 500 hepatic zinc-thionein by arsenic administration and effect of co-administered selenium in mice. *Toxicol*
 501 *Lett* 39, 63-70.
 502 Muller, W.U., Streffer, C., Fischer-Lahdo, C., 1986. Toxicity of sodium arsenite in mouse embryos in
 503 vitro and its influence on radiation risk. *Arch Toxicol* 59, 172-175.
 504 Munoz, A., Chervona, Y., Hall, M., Kluz, T., Gamble, M.V., Costa, M., 2015. Sex-specific patterns and
 505 deregulation of endocrine pathways in the gene expression profiles of Bangladeshi adults exposed to
 506 arsenic contaminated drinking water. *Toxicol Appl Pharmacol* 284, 330-338.
 507 Nakamura, N., Sloper, D.T., Del Valle, P.L., 2019. Evaluation of an in vitro mouse testis organ culture
 508 system for assessing male reproductive toxicity. *Birth Defects Res* 111, 70-77.
 509 Orrenius, S., Gogvadze, V., Zhivotovsky, B., 2015. Calcium and mitochondria in the regulation of cell
 510 death. *Biochem Biophys Res Commun* 460, 72-81.
 511 Pant, N., Kumar, R., Murthy, R.C., Srivastava, S.P., 2001. Male reproductive effect of arsenic in mice.
 512 *Biometals* 14, 113-117.
 513 Pant, N., Murthy, R.C., Srivastava, S.P., 2004. Male reproductive toxicity of sodium arsenite in mice.
 514 *Hum Exp Toxicol* 23, 399-403.
 515 Park, H.J., Lee, W.Y., Zhang, M., Hong, K.H., Park, C., Kim, J.H., Song, H., 2020. Evaluation of Resmethrin
 516 Toxicity to Neonatal Testes in Organ Culture. *Toxicol Sci* 173, 53-64.
 517 Podgorski, J.E., Eqani, S., Khanam, T., Ullah, R., Shen, H., Berg, M., 2017. Extensive arsenic
 518 contamination in high-pH unconfined aquifers in the Indus Valley. *Sci Adv* 3, e1700935.
 519 Prathima, P., Pavani, R., Sukeerthi, S., Sainath, S.B., 2018. alpha-Lipoic acid inhibits testicular and
 520 epididymal oxidative damage and improves fertility efficacy in arsenic-intoxicated rats. *J Biochem Mol*
 521 *Toxicol* 32.
 522 Rahman, M., Sohel, N., Yunus, M., Chowdhury, M.E., Hore, S.K., Zaman, K., Bhuiya, A., Streatfield, P.K.,
 523 2013. Increased childhood mortality and arsenic in drinking water in Matlab, Bangladesh: a
 524 population-based cohort study. *PLoS One* 8, e55014.
 525 Ratnaike, R.N., 2003. Acute and chronic arsenic toxicity. *Postgrad Med J* 79, 391-396.
 526 Ravenscroft, B.W., Ahmed K.M., Burren M. , Perrin J., 2005. Arsenic in groundwater of the Bengal
 527 Basin, Bangladesh: distribution, field relations and hydrogeological setting. *Hydrogeology Journal* 13,
 528 727-751.
 529 Redza-Dutordoir, M., Averill-Bates, D.A., 2016. Activation of apoptosis signalling pathways by reactive
 530 oxygen species. *Biochim Biophys Acta* 1863, 2977-2992.
 531 Sanghamitra, S., Hazra, J., Upadhyay, S.N., Singh, R.K., Amal, R.C., 2008. Arsenic induced toxicity on
 532 testicular tissue of mice. *Indian J Physiol Pharmacol* 52, 84-90.
 533 Sanjrani, M., Mek, T., Sanjrani, N., Leghari, S., Moryani, H., Shabnam, A., 2017. Current situation of
 534 aqueous arsenic contamination in Pakistan, focused on Sindh and Punjab Province, Pakistan: A review.
 535 *J Pollut Eff Cont* 5, 2.

536 Sarkar, M., Chaudhuri, G.R., Chattopadhyay, A., Biswas, N.M., 2003. Effect of sodium arsenite on
 537 spermatogenesis, plasma gonadotrophins and testosterone in rats. *Asian J Androl* 5, 27-31.
 538 Sato, T., Katagiri, K., Gohbara, A., Inoue, K., Ogonuki, N., Ogura, A., Kubota, Y., Ogawa, T., 2011. In vitro
 539 production of functional sperm in cultured neonatal mouse testes. *Nature* 471, 504-507.
 540 Scheuplein, R., Charnley, G., Dourson, M., 2002. Differential sensitivity of children and adults to
 541 chemical toxicity. I. Biological basis. *Regul Toxicol Pharmacol* 35, 429-447.
 542 Shrestha, B.R., Witney, J.W. and Shrestha, K.B., 2003. The state of arsenic in Nepal –2003. Kathmandu:
 543 National Arsenic Steering Committee. Environment and Public Health Organisation, Kathmandu, Nepal
 544 126.
 545 Smart, E., Lopes, F., Rice, S., Nagy, B., Anderson, R.A., Mitchell, R.T., Spears, N., 2018. Chemotherapy
 546 drugs cyclophosphamide, cisplatin and doxorubicin induce germ cell loss in an in vitro model of the
 547 prepubertal testis. *Sci Rep* 8, 1773.
 548 Smith, J., Jankowski & Sammut, 2003. Vertical distribution of As(III) and As(V) in a coastal sandy aquifer:
 549 factors controlling the concentration and speciation of arsenic in the Stuarts Point groundwater
 550 system, northern New South Wales, Australia. *Applied Geochemistry* 18, 1479–1496.
 551 Styblo, M., Del Razo, L.M., Vega, L., Germolec, D.R., LeCluyse, E.L., Hamilton, G.A., Reed, W., Wang, C.,
 552 Cullen, W.R., Thomas, D.J., 2000. Comparative toxicity of trivalent and pentavalent inorganic and
 553 methylated arsenicals in rat and human cells. *Arch Toxicol* 74, 289-299.
 554 Sulanjari, D., Handryani, E., Setiyono, A., 2015. Subchronic accumulation of arsenic (Arsenic Acid) on
 555 sprague dawley rats. *American-Eurasian Journal of Toxicological Sciences* 7, 88-94.
 556 Tabocova, S., Hunter, E.S., 3rd, Gladen, B.C., 1996. Developmental toxicity of inorganic arsenic in
 557 whole embryo: culture oxidation state, dose, time, and gestational age dependence. *Toxicol Appl*
 558 *Pharmacol* 138, 298-307.
 559 Twaddle, N.C., Vanlandingham, M., Beland, F.A., Doerge, D.R., 2018a. Metabolism and disposition of
 560 arsenic species after repeated oral dosing with sodium arsenite in drinking water. II. Measurements
 561 in pregnant and fetal CD-1 mice. *Food Chem Toxicol* 115, 178-184.
 562 Twaddle, N.C., Vanlandingham, M., Beland, F.A., Fisher, J.W., Doerge, D.R., 2019. Metabolism and
 563 disposition of arsenic species from oral dosing with sodium arsenite in neonatal CD-1 mice. IV.
 564 Toxicokinetics following gavage administration and lactational transfer. *Food Chem Toxicol* 123, 28-
 565 41.
 566 Twaddle, N.C., Vanlandingham, M., Churchwell, M.I., Doerge, D.R., 2018b. Metabolism and disposition
 567 of arsenic species from controlled oral dosing with sodium arsenite in adult female CD-1 mice. I. Pilot
 568 study to determine dosing, analytical measurements, and sampling strategies. *Food Chem Toxicol* 111,
 569 482-493.
 570 Uygur, R., Aktas, C., Caglar, V., Uygur, E., Erdogan, H., Ozen, O.A., 2016. Protective effects of melatonin
 571 against arsenic-induced apoptosis and oxidative stress in rat testes. *Toxicol Ind Health* 32, 848-859.
 572 Vega, L., Styblo, M., Patterson, R., Cullen, W., Wang, C., Germolec, D., 2001. Differential effects of
 573 trivalent and pentavalent arsenicals on cell proliferation and cytokine secretion in normal human
 574 epidermal keratinocytes. *Toxicol Appl Pharmacol* 172, 225-232.
 575 Wang, A., Holladay, S.D., Wolf, D.C., Ahmed, S.A., Robertson, J.L., 2006. Reproductive and
 576 developmental toxicity of arsenic in rodents: a review. *Int J Toxicol* 25, 319-331.
 577 Xie, X., Wang, Y., Ellis, A., Su, C., Li, J., Li, M., 2011. The sources of geogenic arsenic in aquifers at Datong
 578 basin, northern China: Constraints from isotopic and geochemical data. *Journal of Geochemical*
 579 *Exploration*. 110, 155-166.
 580 Yamanaka, K., Hasegawa, A., Sawamura, R., Okada, S., 1991. Cellular response to oxidative damage in
 581 lung induced by the administration of dimethylarsinic acid, a major metabolite of inorganic arsenics,
 582 in mice. *Toxicol Appl Pharmacol* 108, 205-213.
 583 Yuan, Y., Marshall, G., Ferreccio, C., Steinmaus, C., Selvin, S., Liaw, J., Bates, M.N., Smith, A.H., 2007.
 584 Acute myocardial infarction mortality in comparison with lung and bladder cancer mortality in arsenic-
 585 exposed region II of Chile from 1950 to 2000. *Am J Epidemiol* 166, 1381-1391.

586 Zeng, Q., Yi, H., Huang, L., An, Q., Wang, H., 2019. Long-term arsenite exposure induces testicular
587 toxicity by redox imbalance, G2/M cell arrest and apoptosis in mice. *Toxicology* 411, 122-132.
588