



THE UNIVERSITY *of* EDINBURGH

Edinburgh Research Explorer

Benign peripheral nerve sheath tumor of the perianal region in a young pony

Citation for published version:

Sturgeon, BPR, Milne, EM & Smith, KC 2008, 'Benign peripheral nerve sheath tumor of the perianal region in a young pony', *Journal of Veterinary Diagnostic Investigation*, vol. 20, no. 1, pp. 93-96.
<https://doi.org/10.1177/104063870802000120>

Digital Object Identifier (DOI):

[10.1177/104063870802000120](https://doi.org/10.1177/104063870802000120)

Link:

[Link to publication record in Edinburgh Research Explorer](#)

Document Version:

Publisher's PDF, also known as Version of record

Published In:

Journal of Veterinary Diagnostic Investigation

Publisher Rights Statement:

Copyright © 2008 by American Association of Veterinary Laboratory Diagnosticians

General rights

Copyright for the publications made accessible via the Edinburgh Research Explorer is retained by the author(s) and / or other copyright owners and it is a condition of accessing these publications that users recognise and abide by the legal requirements associated with these rights.

Take down policy

The University of Edinburgh has made every reasonable effort to ensure that Edinburgh Research Explorer content complies with UK legislation. If you believe that the public display of this file breaches copyright please contact openaccess@ed.ac.uk providing details, and we will remove access to the work immediately and investigate your claim.



Journal of Veterinary Diagnostic Investigation

<http://vdi.sagepub.com/>

Benign Peripheral Nerve Sheath Tumor of the Perianal Region in a Young Pony

Ben P. R. Sturgeon, Elspeth M. Milne and Kenneth C. Smith

J VET Diagn Invest 2008 20: 93

DOI: 10.1177/104063870802000120

The online version of this article can be found at:

<http://vdi.sagepub.com/content/20/1/93>

Published by:



<http://www.sagepublications.com>

On behalf of:



Official Publication of the American Association of Veterinary Laboratory Diagnosticians, Inc.

Additional services and information for *Journal of Veterinary Diagnostic Investigation* can be found at:

Email Alerts: <http://vdi.sagepub.com/cgi/alerts>

Subscriptions: <http://vdi.sagepub.com/subscriptions>

Reprints: <http://www.sagepub.com/journalsReprints.nav>

Permissions: <http://www.sagepub.com/journalsPermissions.nav>

>> [Version of Record](#) - Jan 1, 2008

[What is This?](#)

Benign peripheral nerve sheath tumor of the perianal region in a young pony

Ben P. R. Sturgeon, Elspeth M. Milne,¹ Kenneth C. Smith

Abstract. A 20 × 10 cm, lobulated mass was present in the perianal region of a 4-year-old Dales pony. Histopathology revealed an unencapsulated, loose arrangement of sheets and whorls of narrow mesenchymal cells, situated in the deep dermis. Intervening areas had a myxomatous appearance. The whorls were often arranged around a central structure resembling an axon or a vascular structure. Immunohistochemistry revealed that the elongated mesenchymal cells and central axon-like structures expressed vimentin, S-100, and neuron-specific enolase, but not pancytokeratin, glial fibrillary acid protein, and the neurofilament markers, NR4 and 2F11. On the basis of the histopathology and immunohistochemistry, a diagnosis of benign peripheral nerve sheath tumor (schwannoma type) was made. This case was unusual in that the concentric laminations of Schwann cells were very loosely arranged, with an intervening myxomatous stroma (Antoni type B appearance) and despite its benign histological appearance, the mass extended deeply to the proximal sacral vertebrae. Its exact origin was unclear; it may have arisen from cutaneous nerves with deep extension or from neural structures in the sacral region. Due to the incomplete surgical removal, regrowth of the mass occurred.

Key words: Horses; immunohistochemistry; peripheral nerve sheath tumor; schwannoma.

Peripheral nerve sheath tumors (PNSTs) are derived from Schwann cells, axons, and perineural connective tissue elements and can be benign or malignant. In humans, PNSTs are subclassified as benign (BPNSTs) or malignant (MPNSTs). Neoplasms subclassified as BPNSTs include schwannomas and neurofibromas.¹⁵ In veterinary literature, these subclassifications are less well recognized, and mesenchymal tumors of the skin and soft tissues in domestic animals often combine malignant and benign forms of neurofibroma and schwannoma under the title of peripheral nerve sheath tumor,¹⁰ although more recently, clearer distinctions have been proposed.³

Benign peripheral nerve sheath tumors are relatively common in humans but occur infrequently in domestic animals, with most frequent reports in cattle and dogs.^{3,5,8,16} In humans, the schwannoma type of BPNST account for an estimated 8% of intracranial² and 29% of primary spinal tumors.^{5,18} Benign peripheral nerve sheath tumors generally present as slow growing tumors that can be located anywhere in the peripheral nervous system (PNS) but are most frequent at the intracranial segment of the eighth cranial nerve.¹⁵ They occur very rarely in horses but have been described in the periorbital region,¹² extradurally in the cranium,¹⁷ in the small intestine,⁹ in

the skin, and in the spinal cord.¹⁵ This paper describes the histopathological and immunohistological features of an unusual BPNST affecting the perianal and sacral region of a young pony.

A 4-year-old crossbred Dales pony gelding weighing approximately 450 kg was presented with a mass located at the junction between the left lateral aspect of the tail head and the perianal region (Fig. 1). The mass had been present for approximately 3 months and had slowly increased in size during this period, without any other clinical signs. The mass was approximately 20 × 10 cm, smooth, partially alopecic, nonulcerated, firm on palpation, movable locally, and appeared to be dermal to subcutaneous. No lymphadenopathy was identified on external and internal (rectal) lymph node palpation, and no further significant clinical abnormalities were evident. Ultrasonographic examination identified a multilobulated, homogeneous structure present within the deep dermis and extending deep into the gluteal musculature. The deepest margins of the mass could not be visualized adequately on ultrasonographic evaluation.

After discussion with the owner, surgical resection was carried out under general anesthesia with the horse in dorsal recumbency, by blunt dissection of the mass from the surrounding tissues. Despite removal of the more superficial margins of the mass, further dissection revealed that the mass involved the proximal sacral vertebrae and complete excision was not possible. The wound was allowed to heal by secondary intention. Over the following 3 years, the mass has slowly regrown.

The resected tissue was fixed in 10% phosphate-buffered formalin (pH 7.4). Tissues were embedded in paraffin wax and sections (4 µm) were cut, processed by routine methods, and stained with hematoxylin and eosin and Masson's trichrome. Consecutive sections to those used for

From the Castle Veterinary Surgeons, Barnard Castle, Durham, United Kingdom (Sturgeon); the Veterinary Pathology Unit, Royal (Dick) School of Veterinary Studies, University of Edinburgh, Easter Bush Veterinary Centre, Roslin, Midlothian, United Kingdom (Milne); and the Department of Pathology and Infectious Diseases, The Royal Veterinary College, North Mymms, Hatfield, Hertfordshire, United Kingdom (Smith).

¹ Corresponding Author: Elspeth M. Milne, Veterinary Pathology Unit, Royal (Dick) School of Veterinary Studies, University of Edinburgh, Easter Bush Veterinary Centre, Roslin, Midlothian, EH25 9RG, United Kingdom. Elspeth.Milne@ed.ac.uk



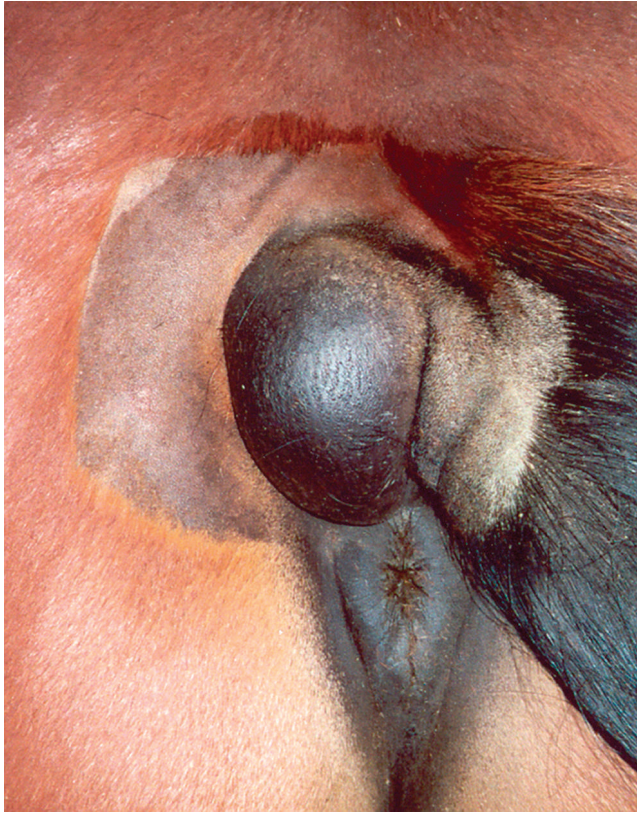

Figure 1. Mass located at the junction between the left lateral aspect of the tail head and the perianal region of a 4-year-old Dales pony.

the histopathological examination were immunolabeled for vimentin,^a pancytokeratin (CK),^b S-100,^c glial fibrillary acid protein (GFAP),^d neuron-specific enolase (NSE),^e and the neurofilament markers NR4^f and 2F11.^g

Immunolabeling was carried out on fixed paraffin wax-embedded sections (4 μ m). For vimentin, CK, S-100, GFAP, and NSE, sections were cut onto coated slides.^h The sections were dewaxed, hydrated, and pretreated in citrate buffer for 4 minutes in a plastic pressure cookerⁱ followed by quenching in H₂O₂ 1.0% in methanol for 20 minutes. To prevent nonspecific binding, sections were treated with 2.5% normal horse serum for 20 minutes. They were then incubated for 1 hour with the appropriate primary antibody diluted 1/50 (vimentin), 1/100 (CK), 1/1000 (S-100), 1/50 (GFAP), or 1/6 (NSE). The secondary antibody (biotinylated horse antimouse IgG)^j was then applied for 30 minutes, followed by the avidin-biotin complex^j for 30 minutes. Immunoreactivity was then visualized with horseradish peroxidase using diaminobenzidine (DAB) as the substrate.^k

For NR4 and 2F11 immunohistochemistry, sections were cut onto capillary gap slides, incubated overnight, dewaxed, and hydrated. Those for NR4 were pretreated by placing the slides in distilled water and gently heating in running tap water. The slides were then transferred to preheated citrate target retrieval solution,^l microwaved on medium-high for 10 minutes, and then incubated at room temper-

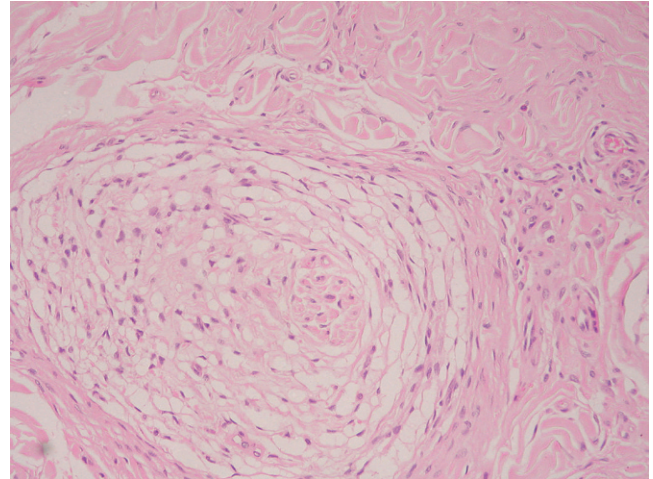

Figure 2. Benign peripheral nerve sheath tumor showing loose whorls of mesenchymal cells with small, elongated hyperchromatic nuclei (Antoni type B appearance) arranged around a central structure resembling a focus of epithelioid tumor cells. Hematoxylin and eosin, 20 \times .

ature for 20 minutes. The slides were then cooled in running tap water and washed in Tris buffered saline Tween-20 (TBST). The anti-NR4 antibody was optimized at 1:50. For 2F11, no antigen retrieval was required, and the anti-2F11 antibody was optimized at 1:200. For NR4 and 2F11, peroxidase blocking^m was used to prevent nonspecific staining due to endogenous peroxidase. This was followed by detection using DAB.ⁿ All immunohistochemical sections were counterstained with hematoxylin.

Negative controls were prepared by replacing the primary antisera (vimentin, CK, S-100, GFAP, NSE, NF4, or 2F11) with normal rabbit or mouse serum, as appropriate. This resulted in complete absence of immunolabeling. Positive

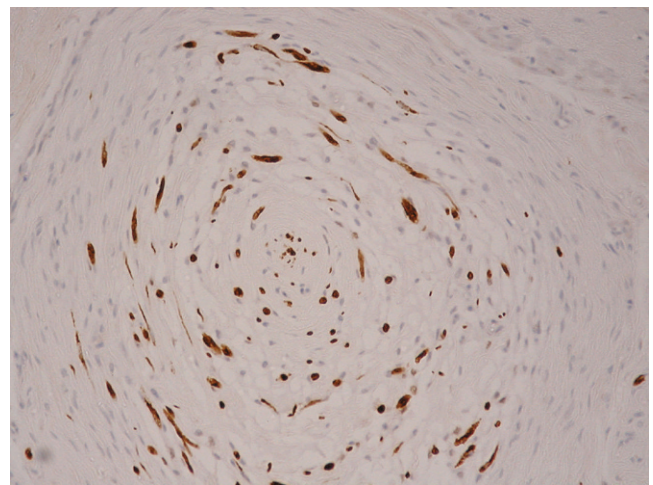

Figure 3. Benign peripheral nerve sheath tumor showing loose whorl of mesenchymal cells with small, elongated hyperchromatic nuclei (Antoni type B appearance) arranged around a central structure resembling a focus of epithelioid tumor cells. S-100, 40 \times .

controls were based on the use of tissue from normal control animals in which abundant immunoreactivity for these antigens had previously been demonstrated.

Histopathology revealed a neoplastic mass extending from the deep dermis into the subcutaneous tissues. Overlying hair follicles and adnexal glands were normal, and the epidermis was intact. The mass was unencapsulated and consisted of multiple lobules with an intervening collagenous stroma (Fig. 2). Within the lobules was a loose arrangement of sheets and whorls of mesenchymal cells with a pale eosinophilic, extended, poorly defined cytoplasm and small, elongated hyperchromatic nuclei (Antoni type B appearance). Short linear arrangements of more plump mesenchymal cells were also present. In some areas, a pale eosinophilic, finely granular material was present within the spaces formed by the loose stroma, giving a myxomatous appearance. The whorls were often arranged around a central structure resembling an axon (Fig. 2) or, in some areas, a vascular structure. No mitoses were seen. Staining with Masson's trichrome showed moderate amounts of collagen forming an irregular, loose stroma with occasional denser collagen bundles within the lobules and surrounding the nuclei of the central axon-like structures. Dense collagen was present in the interlobular connective tissue.

Immunohistochemistry showed that the elongated mesenchymal cells and the central axon-like structures expressed vimentin, S-100 (Fig. 3), and NSE, but not CK, GFAP, NR4, and 2F11. Vimentin expression was also present in the connective tissue between the lobules. On the basis of the histopathology and immunohistochemistry, a diagnosis of BPNST (schwannoma type) was made.

PNSTs are recorded in horses worldwide although their prevalence appears very low, with a wide age range of cases ranging from 1 month to 24 years old.¹⁵ The distribution of lesions is equally variable with extradural, cervical spinal cord, mediastinal, gastrointestinal, cutaneous, cardiac, and periorbital sites recorded.^{1,9,14,15,17}

In humans, clinical signs associated with PNSTs are variable and relate both to space-occupying or conductive effects. The latter is influenced by whether their origin is proximal or distal to the affected ganglion.¹⁹ In horses, the clinical manifestations reflect this with records of colic,⁹ central nervous signs,^{15,17} or space-occupying effects.¹⁵ The clinical progression of this case was insidious due to its ability to expand without major alteration in function of surrounding structures and without causing obvious pain. The differential diagnosis on presentation included sarcoid, fibroma, fibrosarcoma, leiomyoma, leiomyosarcoma, melanoma, and lymphoma in addition to BPNSTs and MPNSTs.^{3,4,11,12,16}

Macroscopically, benign schwannomas of domesticated animals are usually encapsulated, globoid, lobulated masses of variable size and shape, depending on location of the neoplasm and animal species affected.^{1,13,16} Malignant schwannomas are usually nonencapsulated and infiltrative. Microscopically, the classical description of schwannomas is characterized by Antoni type A and B patterns and Verocay body formation.⁴ Antoni type A pattern is characterized by a parallel arrangement of

Schwann cell fusiform nuclei, giving a palisaded pattern. Antoni type B areas are more loosely arranged with fewer cells, smaller, round dark nuclei, separated by dense, closely aligned, eosinophilic cell processes¹; this pattern predominated in the current case. Peripheral nerve sheath tumors lacking these classical morphologic patterns are often difficult to differentiate from other spindle cell tumors without recourse to immunohistochemistry. In addition, BPNSTs and MPNSTs can be difficult to differentiate, and in 1 study in dogs, mitotic index, growth pattern, cellularity, cellular pleomorphism, and necrotic foci were found to be useful criteria.³ In the present study, the benign histological appearance of the lesion (low mitotic index, lack of cellular pleomorphism or necrosis) occurred in conjunction with deeply infiltrative growth and recurrent behavior. This illustrates how histological assessment of recurrent potential for this type of tumor requires both assessment of the cellular characteristics and the marginal behavior, which may necessitate collection of several incisional biopsies (from the center and from the edge of the lesion) or collection of an excisional biopsy.

The criteria used in this study for diagnosis of a BPNST of the schwannoma subclassification were based on a grossly encapsulated, globoid, and lobulated mass with loosely arranged sheets and whorls of typical tumor cells (Antoni type B). Additional immunohistochemistry revealed that the tumor expressed vimentin, S-100, and NSE, consistent with previous reports.³ Positive staining for GFAP was not present in the whorls of neoplastic cells and is known to be variable in PNSTs.^{3,15} However, the central structures, which resembled axons on routine stains, were negative for GFAP and neurofilament markers. Possible explanations for this negative staining were that these structures were not axons, were axons that were not showing expected immunohistochemical characteristics, or were foci of epithelioid tumor cells seen in some PNSTs.³ Concentric laminations of perineural cells around individual axons occurs in perineuromas, giving some histological similarities to the present case, but perineuromas are negative for S-100⁶ and that diagnosis was therefore discounted.

This case was unusual in 2 respects: the concentric laminations of Schwann cells were very loosely arranged, with an intervening myxomatous stroma containing a moderate amount of collagen and despite its benign histological appearance, the mass extended deeply to the proximal sacral vertebrae. Thus its exact origin was unclear; it may have arisen from cutaneous nerves with deep extension or from neural structures in the sacral region. Due to the incomplete surgical removal, regrowth of the mass is unsurprising.

Sources and manufacturers

- Vimentin, mouse monoclonal antibody, NCL-L VIM-V9, Novocastra, Newcastle, UK.
- Pancytokeratin, mouse monoclonal antibody, MNF116, M0821, Dako, Ely, UK.
- S-100, rabbit polyclonal antibody, Z0311, Dako, Ely, UK.
- GFAP, mouse monoclonal antibody, M07651, Dako, Ely, UK.

- e. NSE, mouse monoclonal antibody, AM055-5M, BioGenex, San Ramon, CA.
- f. Mouse antineurofilament protein NR4, M0726, Dako, Ely, UK.
- g. Mouse antineurofilament protein 2F11, M0762, Dako, Ely, UK.
- h. Thermo Electron, Runcorn, Cheshire, UK.
- i. Menarini Diagnostics Ltd., Wokingham, Berks, UK.
- j. RTU Vectastain Universal Elite ABC kit, PK7200, Vector Laboratories, Burlingame, CA.
- k. Peroxidase Substrate kit, SK4100, Vector Laboratories, Burlingame, CA.
- l. REAL Target Retrieval Solution Citrate pH 6 ($\times 10$), S2369, Dako, Ely, UK.
- m. REAL Peroxidase Blocking Solution, S2023, Dako, Ely, UK.
- n. REAL Envision Detection Kit HRP Mouse/Rabbit, K5007, Dako, Ely, UK.

References

1. Andreasen CB, Hedstrom OR, Allison P: 1993, Mediastinal schwannoma in a horse—cytological, histological and immunohistochemical evaluation. *Vet Clin Pathol* 22:54–57.
2. Casadei GP, Komori T, Scheithauer BW, et al.: 1993, Intracranial parenchymal schwannoma. A clinicopathological and neuroimaging study of nine cases. *J Neurosurg* 79: 217–222.
3. Chijiwa K, Uchida K, Tateyama S: 2004, Immunohistochemical evaluation of canine peripheral nerve sheath tumours and other soft tissue sarcomas. *Vet Pathol* 41:307–318.
4. Cordy DR: 1990, Tumors of the nervous system and eye. *In: Tumors in domestic animals*, ed. Moulton JE, 2nd ed., pp. 52–654. University of California Press, Berkeley, CA.
5. Herregodts P, Vloeberghs M, Schmedding E, et al.: 1991, Solitary dorsal intramedullary schwannoma. *J Neurosurg* 74:816–820.
6. Higgins RJ, Dickinson PJ, Jimenez DF, et al.: 2006, Canine intraneural perineuroma. *Vet Pathol* 43:50–54.
7. Jackman BR, Baxter GM, Doran RE, et al.: 1993, Palmar digital neurectomy in horses. 57 cases (1984–1990). *Vet Surg* 22:285–288.
8. Kindler-Rohborn A, Kolsch BU, Fisher C, et al.: 1999, Ethylnitrosourea-induced development of malignant schwannomas in the rat: two distinct loci on chromosome 10 involved in tumor susceptibility and oncogenesis. *Cancer Res* 59:1109–1114.
9. Kirchhof N, Scheidemann W, Baumagartner W: 1996, Multiple PNS tumors in the small intestine of a horse. *Vet Pathol* 33:727–730.
10. Koestner A, Bilzer T, Fatzer R, et al.: 1999, Histological classification of tumors of the nervous system of domestic animals. *In: The WHO international histological classification of tumors of domestic animals*, 2nd series, vol. 5, pp. 37–38. Armed Forces Institute of Pathology, Washington, DC.
11. Koestner A, Higgins RL: 2002, Tumors of the nervous system. *In: Tumors in domestic animals*, Meuten DJ, 4th ed., pp. 697–738. Iowa State Press, Ames, IA.
12. Lavach JD, Severin GA: 1977, Neoplasia of the equine eye, adnexa, and orbit: a review of 68 cases. *J Am Vet Med Assoc* 170:202–203.
13. Omi K, Kitano Y, Agawa H, et al.: 1994, An immunohistochemical study of peripheral and ganglioneuroblastoma, Schwannoma and neurofibroma in cattle. *J Comp Pathol* 111:1–14.
14. Quinn GC, Fews D, Scase TJ, et al.: 2005, Malignant peripheral nerve sheath tumor of the heart in a horse. *Vet Rec* 157:847–849.
15. Stoica G, Tasca SI, Kim T: 2001, Point mutation of neu Oncogene in animal peripheral nerve sheath tumors. *Vet Pathol* 38:679–688.
16. Summers BA, Cummings JF, de Lahunta A, eds.: 1995, Neoplasia and the peripheral nervous system. *In: Veterinary neuropathology*, pp. 472–481. Mosby-Year Book, St Louis, MO.
17. Williamson LH, Farrell RL: 1990, Intracranial schwannoma in a horse. *Cornell Vet* 80:135–141.
18. Woodruff JM, Kourea HP, Louise DN: 1997, Tumors of cranial and peripheral nerves. *In: Pathology and genetics of tumors of the nervous system*, ed. Kleihues P, Cavenee WK, pp. 126–128. International Agency for Research and Cancer, Lyon, France.
19. Yamaki T, Morimoto S, Ohtaki M: 1998, Intracranial facial nerve neuroma. *Surg Neurol* 49:538–556.