



THE UNIVERSITY *of* EDINBURGH

## Edinburgh Research Explorer

### **Simultaneous use of a lateral caudal and caudal superficial epigastric axial pattern flap for wound closure in a dog**

**Citation for published version:**

Simpson, M & Welsh, E 2019, 'Simultaneous use of a lateral caudal and caudal superficial epigastric axial pattern flap for wound closure in a dog', *Vet Record Case Reports*. <https://doi.org/10.1136/vetreccr-2019-001025>

**Digital Object Identifier (DOI):**

[10.1136/vetreccr-2019-001025](https://doi.org/10.1136/vetreccr-2019-001025)

**Link:**

[Link to publication record in Edinburgh Research Explorer](#)

**Document Version:**

Peer reviewed version

**Published In:**

Vet Record Case Reports

**General rights**

Copyright for the publications made accessible via the Edinburgh Research Explorer is retained by the author(s) and / or other copyright owners and it is a condition of accessing these publications that users recognise and abide by the legal requirements associated with these rights.

**Take down policy**

The University of Edinburgh has made every reasonable effort to ensure that Edinburgh Research Explorer content complies with UK legislation. If you believe that the public display of this file breaches copyright please contact [openaccess@ed.ac.uk](mailto:openaccess@ed.ac.uk) providing details, and we will remove access to the work immediately and investigate your claim.



# VetRecordCaseReports

## Simultaneous use of a lateral caudal and caudal superficial epigastric axial pattern flap for wound closure in a dog

Journal:	<i>Veterinary Record Case Reports</i>
Manuscript ID	vetreccr-2019-001025.R1
Manuscript Type:	Companion or pet animals
Species:	Dogs
Date Submitted by the Author:	11-Dec-2019
Complete List of Authors:	Simpson, Matthew; Vets Now 24/7 Emergency and Speciality Hospital; The University of Edinburgh Royal Dick School of Veterinary Studies Welsh, Elizabeth; Vets Now 24/7 Emergency and Speciality Hospital
Keywords:	Reconstruction surgery, Soft tissue surgery, Wound management, Trauma
Topics:	Surgery, Trauma, Education
Abstract:	A dog presented following a suspected dog bite with a large area of necrotic skin centred over the caudo-dorsal lumbar area extending laterally to the left and right thigh and to the level of the vulva on the right side. This case report describes the successful use of a lateral caudal axial pattern flap used simultaneously with a caudal superficial epigastric axial pattern flap to provide complete closure of the wound. Skin flap survival was 100% with no reported complications.

1  
2  
3  
4  
5  
6  
7  
8  
9  
10  
11  
12  
13  
14  
15  
16  
17  
18  
19  
20  
21  
22  
23  
24  
25  
26  
27  
28  
29  
30  
31  
32  
33  
34  
35  
36  
37  
38  
39  
40  
41  
42  
43  
44  
45  
46  
47  
48  
49  
50  
51  
52  
53  
54  
55  
56  
57  
58  
59  
60

# Veterinary Record casereports

Submission template for full cases

- All case reports MUST be submitted online using this Word template. Please refer to the [Hints and Tips template](#) so you know what to include in each section
- o <http://mc.manuscriptcentral.com/vetreccr>
  - o You will be asked for more detailed information on submission where you can also upload images, multimedia files, etc
  - o Further details are available in the [Instructions for authors](#)

For studies using client-owned animals the article must demonstrate a high standard (best practice) of veterinary care and have informed client consent

- You, your practice or institution must be a subscriber to Veterinary Record Case Reports in order to submit. Subscribers can submit as many cases as they like, access all the published material, and re-use any published material for personal use and teaching without further permission.
- o For more information on rates and how to purchase your subscription visit <https://vetrecordcasereports.bmj.com/pages/subscribe/>
  - o Contact your librarian, head of department or practice owner to see if your institution already has a subscription

<b>TITLE OF CASE</b> <i>Do not include “a case report”</i>
Simultaneous use of a lateral caudal and caudal superficial epigastric axial pattern flap for wound closure in a dog.
<b>SUMMARY</b> <i>Up to 150 words summarising the case presentation and outcome (this will be freely available online)</i>
A dog presented following a suspected dog bite with a large area of necrotic skin centred over the caudo-dorsal lumbar area extending laterally to the left and right thigh and to the level of the vulva on the right side. This case report describes the successful use of a lateral caudal axial pattern flap used simultaneously with a caudal superficial epigastric axial pattern flap to provide complete closure of the wound. Skin flap survival was 100% with no reported complications.
<b>BACKGROUND</b> <i>Why you think this case is important – why did you write it up?</i>
Treating large skin defects in the caudo-dorsal lumbar and perineal regions can be challenging, both in respect of their immediate management and achieving wound closure. This is the first reported case where a caudal superficial epigastric axial pattern skin flap (APF) has been used in conjunction with a lateral caudal APF in a dog to successfully repair a large caudo-dorsal and

perineal skin defect. The simultaneous use of two APFs, described in this case, provides a further treatment option for managing large wounds in challenging locations.

#### **CASE PRESENTATION** *Presenting features, clinical and environmental history*

A three-year-old, female neutered, German Shepherd dog was referred with a three-day history of lethargy and reluctance to move. There were no previous health concerns reported. Prior to referral the dog had been treated empirically with antibiotics and non-steroidal anti-inflammatory drugs, but her clinical condition had not improved.

On presentation the dog was reluctant to stand and move. She was tachycardic and pyrexic (41.2°C) with pain elicited on palpation of the lumbosacral spine and pelvis. Matting of the haircoat was noticed at this area.

Under general anaesthesia the dog's hair coat was clipped revealing several large areas of ischaemia and necrosis (Figure 1 and Figure 2) extending from the caudo-dorsal lumbar area laterally to the left and right thigh and to the level of the vulva on the right side. A dog bite was suspected and the owner confirmed that the dog had recently been attacked by another dog in the house, although no wounds or blood had been noted at the time of the incident. Staged sharp, surgical, hydrosurgical (Versajet®, Smith and Nephew) and mechanical (Debrisoft Pad®, Lohmann and Rauscher, and wet to dry dressings) debridement of the wound was performed over the following two days until the necrotic tissue had been removed revealing the full extent of the wound (Figure 3). Thereafter, the wound was managed using polyurethane foam dressings until a healthy granulation bed had formed (Figure 4). A swab was taken from the wound and sent for culture and sensitivity thirteen days after initial presentation. Reconstructive surgery was performed fifteen days after initial presentation.

#### **INVESTIGATIONS** *If relevant*

On initial presentation there was a marked monocytosis ( $5.78 \times 10^9/L$ ; reference range:  $0.16 - 1.12 \times 10^9/L$ ). Thoracic radiographs were unremarkable, while abdominal radiographs showed soft tissue swelling over the affected region and ventral lumbar spondylosis. Bacterial culture was negative.

1  
2  
3  
4  
5  
6  
7  
8  
9  
10  
11  
12  
13  
14  
15  
16  
17  
18  
19  
20  
21  
22  
23  
24  
25  
26  
27  
28  
29  
30  
31  
32  
33  
34  
35  
36  
37  
38  
39  
40  
41  
42  
43  
44  
45  
46  
47  
48  
49  
50  
51  
52  
53  
54  
55  
56  
57  
58  
59  
60

<b>DIFFERENTIAL DIAGNOSIS</b> <i>If relevant</i>

**TREATMENT** *If relevant*

The dog was anaesthetised and aseptically prepared for reconstructive surgery of the wound.

The hair coat was clipped from the caudal thorax and abdomen circumferentially including both hindlimbs and the tail. An indwelling urinary catheter was placed aseptically and connected to a closed collection system. A purse string suture was placed in the anus and removed at the end of surgery. The dog was initially positioned in dorsal recumbency, but was subsequently repositioned intraoperatively into left lateral and then ventral recumbency.

With the dog in dorsal recumbency, a peninsular right caudal superficial epigastric APF was raised caudal to the second nipple using the technique described by Pavletic.<sup>1</sup> The donor site was closed routinely in two layers (Figure 5). A bridging incision was made and the flap rotated without tension by 180 degrees into the wound on the right perineum and thigh. The dog was repositioned into left lateral recumbency and the flap was secured to the bridging incision, vulvar skin and the ventral aspect of the right thigh wound in two layers (Figure 6) after excising the margins of the wound bed. All wounds were closed in two layers using an absorbable suture material using polyglecaprone (3-0 Monocryl; Ethicon) in a simple continuous pattern in the subcutaneous layer and using a combination of both cruciate mattress sutures using monofilament nylon (3-0 Ethilon; Ethicon) and skin staples in the skin.

The dog was repositioned into ventral recumbency and a lateral caudal APF was created.<sup>1</sup> A skin incision was made in dorsal midline along the tail incorporating approximately 40-50% of the length of the tail. The caudal vertebrae were fileted out carefully to avoid damaging the lateral caudal vessels and a high caudectomy performed by disarticulation (Figure 7). The remaining skin around the tail base and the margins of the wound over the left dorsal thigh were undermined, once again after excising the margins of the wound bed. Two ½" Penrose drains were placed prior to wound closure. The lateral caudal axial pattern flap was secured dorsally at the recipient site, with the skin being closed in two layers as before (Figure 8).

Non-adherent dressings (Primapore; Smith and Nephew) were applied to the caudo-dorsal wounds, caudal superficial epigastric donor site and around the Penrose drains. An Elizabethan

collar was placed to minimise self-trauma.

Medetomidine (Domitor, 1mg/ml; Vétoquinol) and ketamine (Anesketin, 100mg/ml; Dechra) constant rate infusions (1-2µg/kg/hr and 2-3µg/kg/hr respectively), buprenorphine (0.02mg/kg, iv, qid, Alvegesic, 10mg/ml; Dechra), paracetamol (10mg/kg, po, bid) and gabapentin (15mg/kg, po, bid, Gabapentin; Sandoz) provided analgesia with sedation for six days post operatively. The wound dressings and those covering the Penrose drains were changed as dictated by the level of adherence, soiling and exudate. Amoxycillin/clavulanic acid (20mg/kg, po, qid, Noroclav; Norbrook) was continued peri-operatively. The urinary catheter was removed four days post operatively. A urine sample, collected by cystocentesis, was sent for culture and sensitivity; a negative culture was obtained. The Penrose drains were removed sequentially: the right after five days and the left after six days once the level of exudate on the dressings covering the drains had subjectively reduced to that expected due to the presence of the drains alone. The dog was discharged eight days post operatively. The paracetamol, gabapentin and amoxycillin/clavulanic acid were continued orally for seven days.

## OUTCOME AND FOLLOW-UP

Skin sutures and staples were removed fifteen days post operatively. At this time there was no evidence of wound dehiscence or necrosis of the skin flaps. Three weeks post operatively the axial pattern flap survival was 100% (Figure 9). The patient was subsequently lost to follow-up. Management of large wounds in the caudo-dorsal and perineal region can be challenging because the skin is relatively less mobile than in other regions of the body making simple appositional wound closure difficult.<sup>2, 3</sup> The close proximity to the anus and vulva, with the associated risk of urine and faecal soiling of the wounds and dressings, can also be problematic.

## DISCUSSION *Include a very brief review of similar published cases*

Axial pattern skin flaps incorporate direct cutaneous arteries and veins and are consequently useful in the management of large wounds because they allow for mobilisation of large areas of full thickness skin.<sup>3, 4</sup> The presence of an independent blood supply also means they are useful in wound beds which may be infected or otherwise compromised.<sup>3</sup>

Many APFs have been described, but the caudal superficial epigastric axial pattern flap is one of the most adaptable and commonly used.<sup>3, 5</sup> It can be used for closure of wounds to the caudal abdomen, flank, perineum, prepuce and hindlimbs.<sup>4, 6, 7</sup> The superficial epigastric vein and artery, a branch of the external pudendal artery, pass through the inguinal canal, providing blood supply to this flap.<sup>6</sup> The flap commonly incorporates three to four caudal mammary glands that will remain functional and so ovariohysterectomy is recommended.<sup>6</sup> The caudal superficial epigastric flap has a wide arc of rotation and is most commonly used as a peninsular flap retaining a cutaneous connection at the base of the flap.<sup>3</sup> It can also be used as an island flap whereby the cutaneous connection is cut and the flap's only attachment to the donor site is the vascular bundle increasing the flap's arc of rotation. This was not required in this case because the length of the flap created avoided tension on the flap as it was rotated, and the vessels were well protected by fat.

The lateral caudal axial pattern flap incorporates the lateral caudal arteries, which arise from the caudal gluteal artery.<sup>2</sup> They run parallel along the length of the tail. This flap can be used for wounds affecting the dorsal, gluteal and perineal areas.<sup>8</sup> To reduce the risk of necrosis of the distal portion of the flap, the length of the flap should not exceed 78% of the length of the tail.<sup>9</sup> In this case, only 40-50% of the length of the tail was used similar to the average tail length reported by Montinaro et al.<sup>8</sup> of 51%.

There is a high complication rate reported for axial pattern flaps.<sup>5, 7, 10</sup> The most common complication reported in a recent retrospective study was incisional dehiscence.<sup>7</sup> Other reported complications include infection, seroma formation and oedema.<sup>1, 5, 10</sup> Passive wound drains were used in this case to minimise the risk of seroma formation and were effective in that regard. However, active closed suction drains are preferred wherever possible to avoid the risk of ascending infection.<sup>6, 7</sup>

The versatility of axial pattern skin flaps including both caudal superficial epigastric and lateral caudal axial pattern flaps to manage caudal and perineal wounds has been documented in both



dogs and cats.<sup>11 – 14</sup> However, this is the first report of the simultaneous use of both axial pattern flaps to close a large caudodorsal and perineal wound successfully.

#### LEARNING POINTS/TAKE HOME MESSAGES **3 to 5 bullet points – this is a required field**

- Axial pattern flaps are an extremely versatile and robust method of wound reconstruction.
- The simultaneous use of caudal superficial epigastric and lateral caudal axial pattern flaps should be considered an option for closing large wounds to the caudo-dorsal and perineal area.
- Axial pattern flaps have high survival rates and the majority of complications encountered are relatively minor.

#### REFERENCES **Vancouver style**

1. Pavletic, M. *Atlas of Small Animal Wound Management and Reconstructive Surgery*. 1st ed. New York, NY: John Wiley & Sons. 2011; 13; 417-461
2. Bellah J. Tail and Perineal Wounds. *Veterinary Clinics of North America: Small Animal Practice* 2006; 36(4); 913-929.
3. Remedios A. Axial Pattern Flaps. In: Fowler, D. and Williams, J.M. *Manual of Small Animal Wound Management and Reconstruction, British Small Animal Veterinary Association (BSAVA)*. London: British Small Animal Veterinary Association. 1999; 69-81.
4. Charlesworth T. The use of skin flaps in small animal reconstructive surgery. *Companion Animal* 2015; 20(12); 686-693
5. Trevor PB, Smith MM, Waldron DR. & Hedlund CS. Clinical evaluation of axial pattern flaps in dogs and cats: 19 cases (1981-1990). *Journal of the American Veterinary Medical Association* 1992; 201(4); 608-612
6. Fossum TW. *Small Animal Surgery*. 4th ed. Missouri: Elsevier Mosby. 2013; 235-245.
7. Field E, Kelly G, Pleuvry D, Demetriou J. and Baines S. Indications, outcome and complications with axial pattern skin flaps in dogs and cats: 73 cases. *Journal of Small Animal Practice*, 2015; 56(12); 698-706.
8. Montinaro V, Massari F, Vezzoni L, Liptak J, Straw R, Allen L, Cavanaugh R, Berg J, Doyle R, Buracco P. and Romanelli G. Lateral caudal axial pattern flap in 13 dogs. *Veterinary Surgery*. 2015; 44(5); 642-647.
9. Saifzadeh S, Hobbenaghi R. and Noorabadi M. Axial Pattern Flap Based on the Lateral Caudal Arteries of the Tail in the Dog: An Experimental Study. *Veterinary Surgery*. 2005; 34(5); 509-513.
10. Aper R and Smeak, D. Complications and outcome after thoracodorsal axial pattern flap reconstruction of forelimb skin defects in 10 dogs. *Veterinary Surgery* 2003; 32; 378-384

11. Mayhew P. and Holt D. Simultaneous use of bilateral caudal superficial epigastric axial pattern flaps for wound closure in a dog. *Journal of Small Animal Practice*. 2003; 44(12); 534-538.
12. Woods S, Marques AIC, and Yool D. Simultaneous bilateral caudal superficial epigastric skin flaps in a cat. *Veterinary Record*. 2009; 164(14); 434-435.
13. Clarke B. and Findji L. Bilateral caudal superficial epigastric skin flap and perineal urethrostomy for wound reconstruction secondary to traumatic urethral rupture in a cat. *Veterinary and Comparative Orthopaedics and Traumatology*, 2011; 24(2); 142-145.
14. Watrous G, Martin D, Plesman R. and Ringwood B. Rotational and Axial Pattern Flaps in a Cat for Wound Reconstruction Secondary to Urethral Rupture. *Journal of the American Animal Hospital Association*. 2016; 52(1); 52-56.

#### **FIGURE/VIDEO CAPTIONS** *figures should NOT be embedded in this document*

Figure 1 – There was extensive ischaemic necrosis of the skin affecting the patient's right proximal thigh, caudal dorsum and perineum.

Figure 2 – The ischaemic necrosis of the skin also extended to the patients left proximal thigh.

Figure 3 – Staged debridement revealed the full extent of the patient's wound. The wound extended around to the perineum on the right hand side.

Figure 4 – Healthy granulation bed formed after extensive wound management over a fifteen day period.

Figure 5 – Closure of the right caudal superficial epigastric APF donor site with the APF rotated by 180 degrees, in preparation for its attachment to the recipient site.

Figure 6 – The patient was repositioned in left lateral recumbency and the caudal superficial epigastric flap secured to the recipient site.

Figure 7 – A high caudectomy was performed to create a lateral caudal APF.

Figure 8 – The lateral caudal APF reflected and secured dorsally at the caudo-dorsal and left lateral thigh recipient sites.

Figure 9 – The patient three weeks post operatively showing 100% survival of the APFs and hair regrowth.

#### **OWNER'S PERSPECTIVE** *Optional*

Welsh, E. retains copyright for all images.

**Conflict of Interest:** None

#### **Copyright Statement**

I, *Matthew Simpson*, The Corresponding Author, has the right to assign on behalf of all authors and does assign on behalf of all authors, a full assignment of all intellectual property rights for all content within the submitted case report (other than as agreed with the BMJ Publishing Group Ltd and the British Veterinary Association) ("BMJ" and "BVA") in any media known now or created in the future, and permits this case report (if accepted) to be published on Veterinary

1  
2  
3  
4  
5  
6  
7  
8  
9  
10  
11  
12  
13  
14  
15  
16  
17  
18  
19  
20  
21  
22  
23  
24  
25  
26  
27  
28  
29  
30  
31  
32  
33  
34  
35  
36  
37  
38  
39  
40  
41  
42  
43  
44  
45  
46  
47  
48  
49  
50  
51  
52  
53  
54  
55  
56  
57  
58  
59  
60

Record Case Reports and to be fully exploited within the remit of the assignment as set out in the assignment which has been read <https://vetrecordcasereports.bmj.com/pages/wp-content/uploads/sites/51/2016/12/vetreccrcopyright.pdf>

**Date: 20/11/19**

---

**PLEASE SAVE YOUR TEMPLATE WITH THE FOLLOWING FORMAT:**

Corresponding author's last name and date of submission, eg,

Smith\_June\_2017.doc



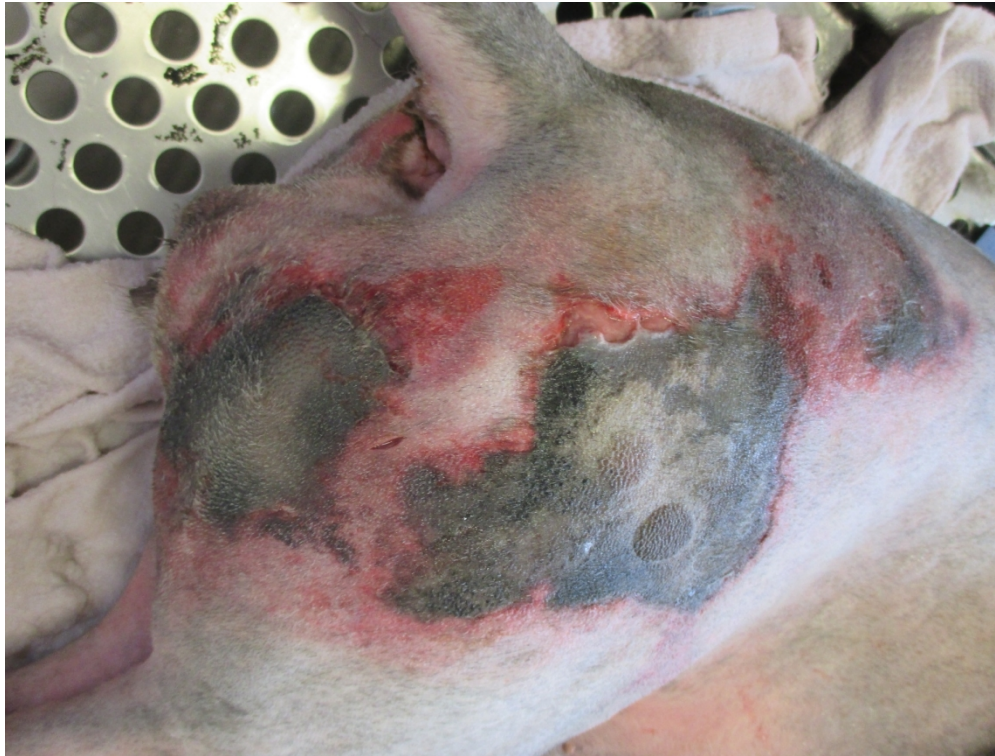

Figure 1 – There was extensive ischaemic necrosis of the skin affecting the patient's right proximal thigh, caudal dorsum and perineum.

161x122mm (300 x 300 DPI)



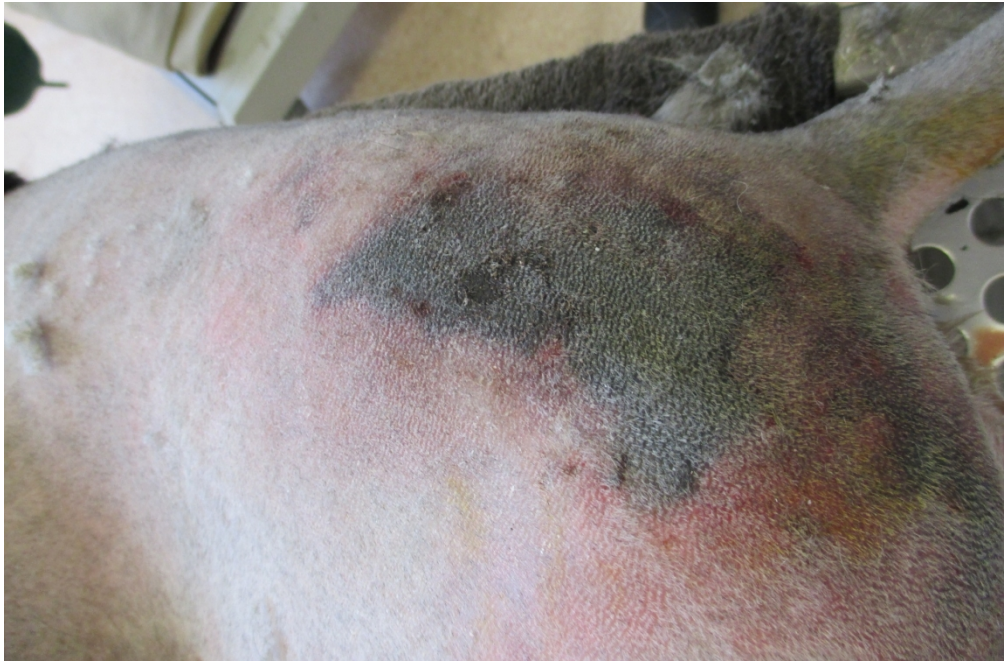

Figure 2 – The ischaemic necrosis of the skin also extended to the patients left proximal thigh.

172x114mm (300 x 300 DPI)





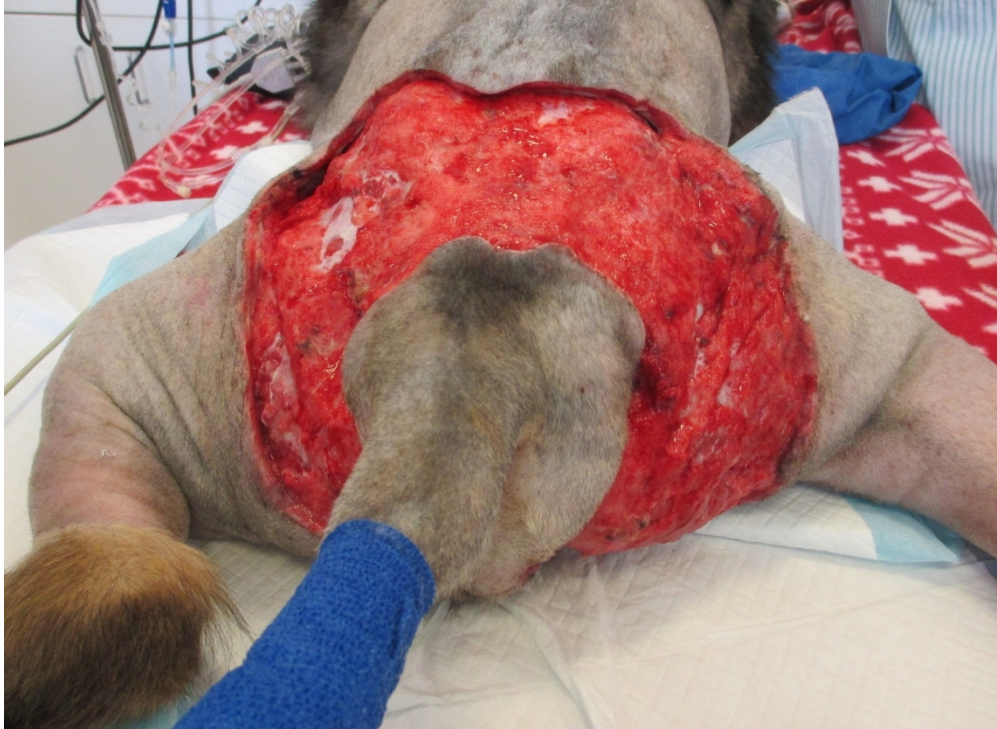

Figure 3 – Staged debridement revealed the full extent of the patient's wound. The wound extended around to the perineum on the right hand side.

161x117mm (300 x 300 DPI)



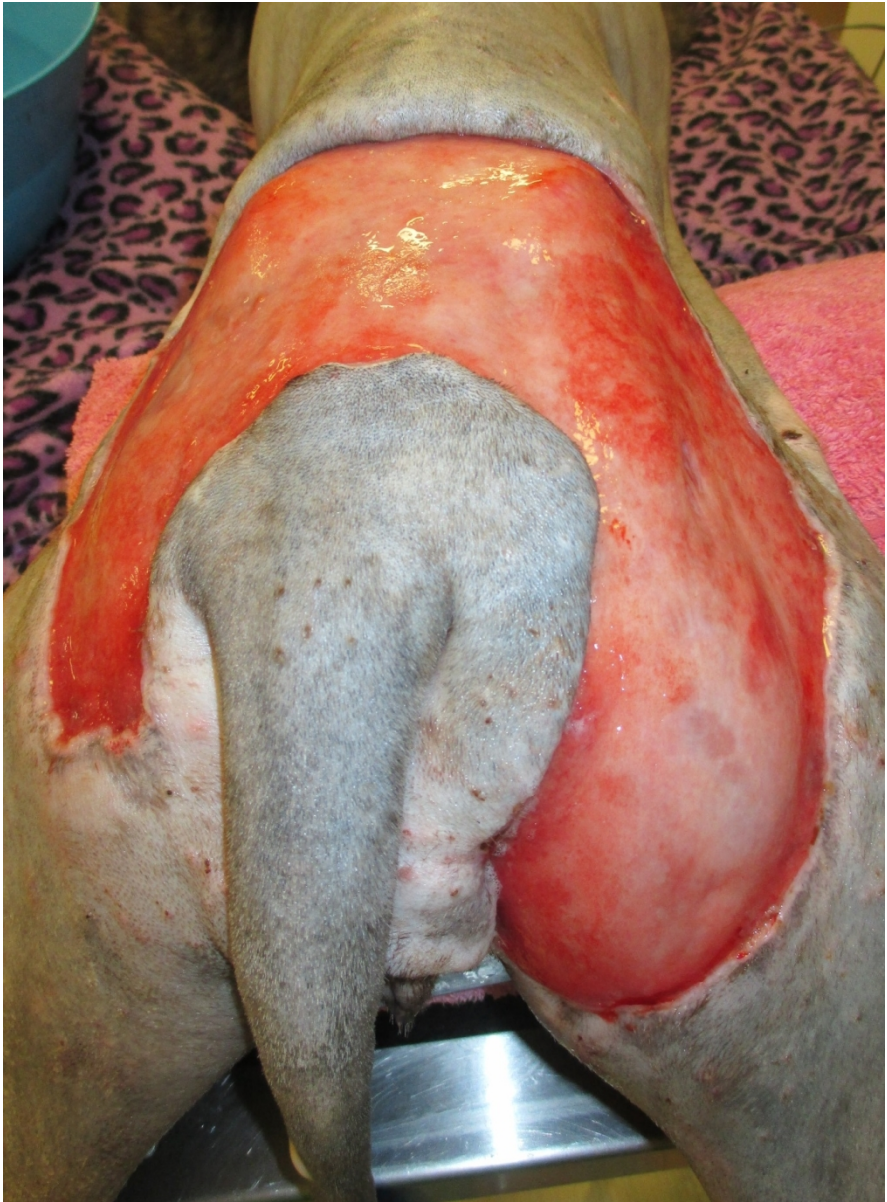

Figure 4 – Healthy granulation bed formed after extensive wound management over a fifteen day period.  
115x156mm (300 x 300 DPI)

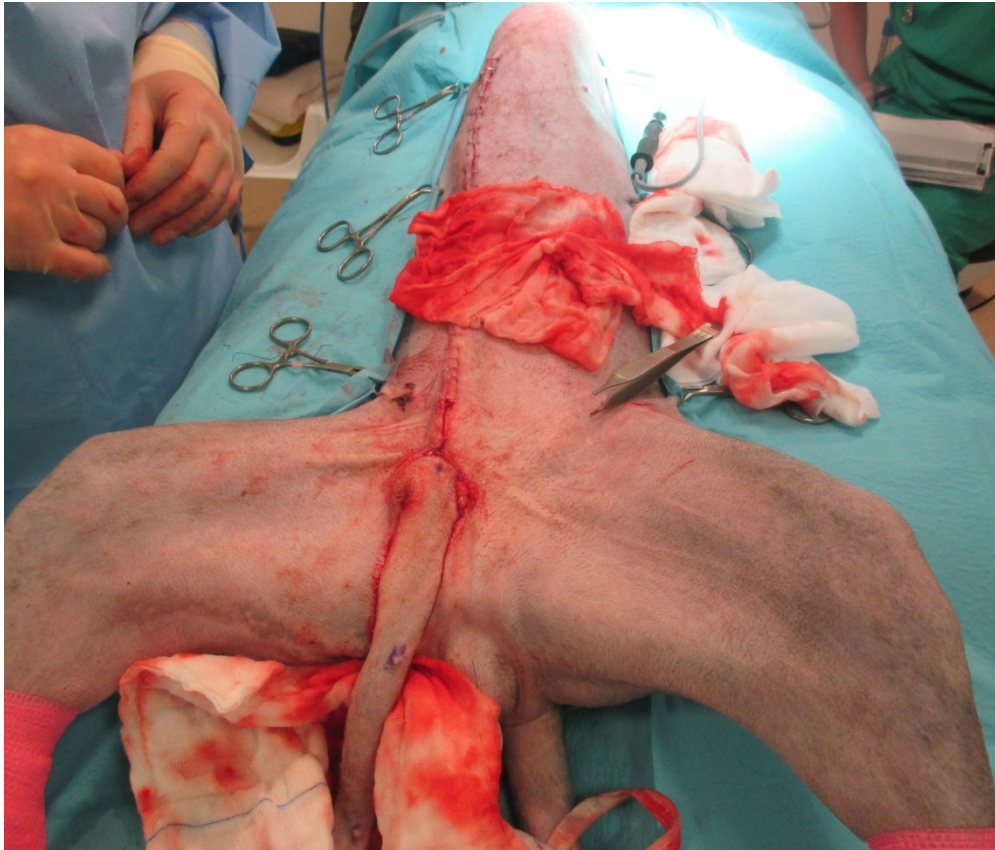

Figure 5 – Closure of the right caudal superficial epigastric APF donor site with the APF rotated by 180 degrees, in preparation for its attachment to the recipient site.

150x127mm (300 x 300 DPI)



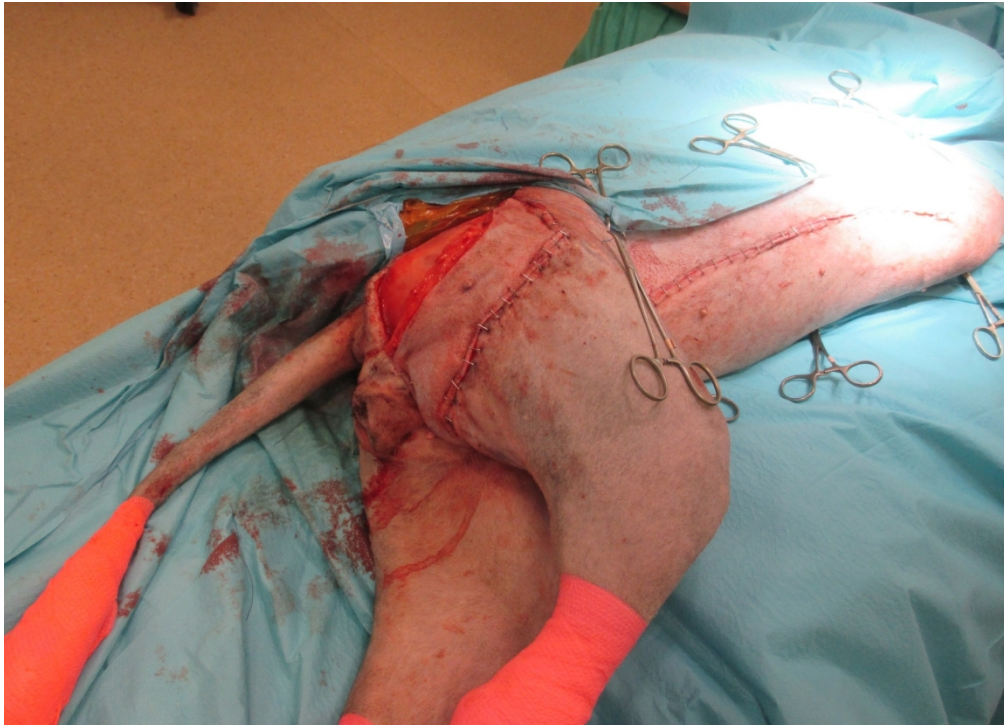

Figure 6 – The patient was repositioned in left lateral recumbency and the caudal superficial epigastric flap secured to the recipient site.

163x117mm (300 x 300 DPI)



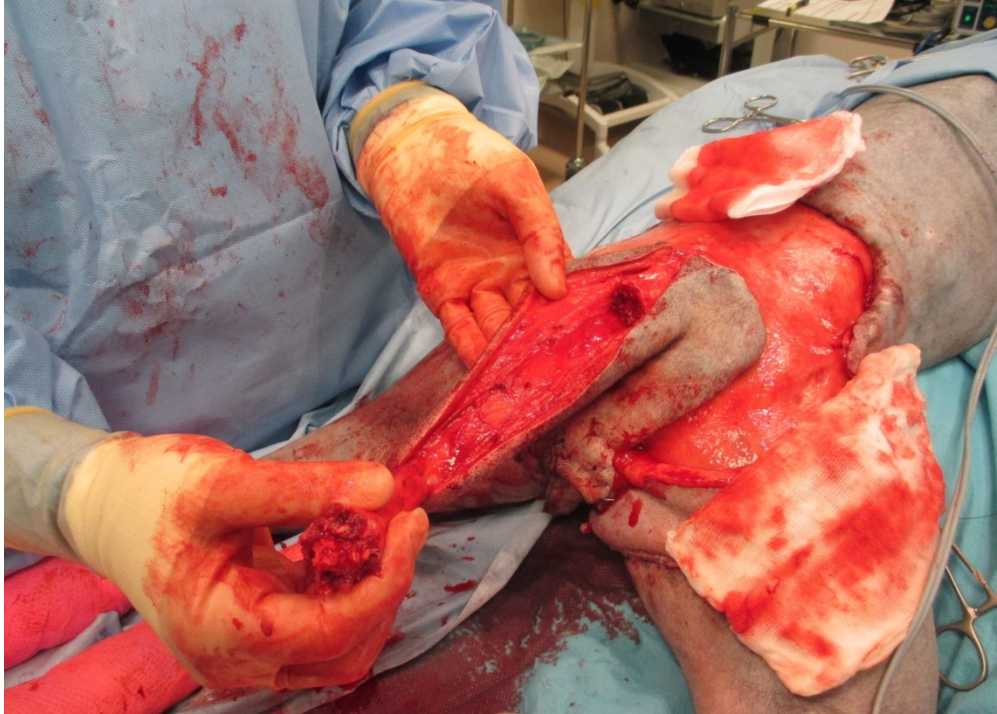

Figure 7 – A high caudectomy was performed to create a lateral caudal APF.

166x119mm (300 x 300 DPI)

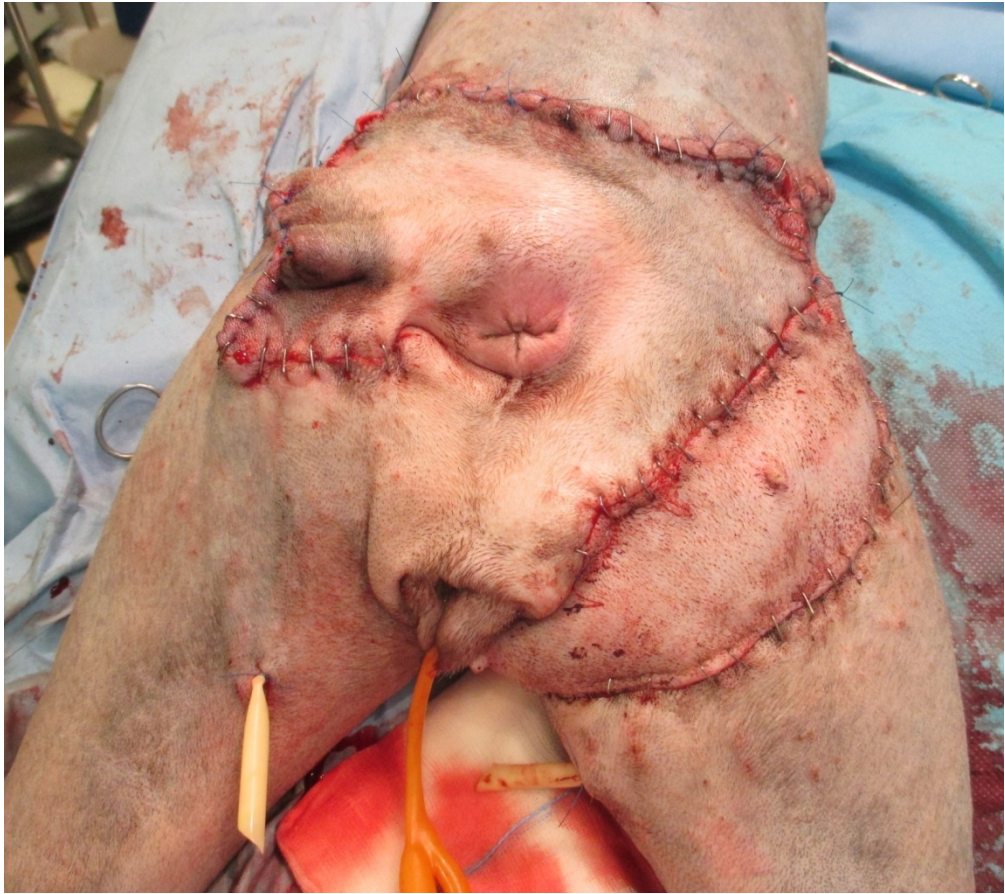

Figure 8 – The lateral caudal APF reflected and secured dorsally at the caudo-dorsal and left lateral thigh recipient sites.

141x126mm (300 x 300 DPI)





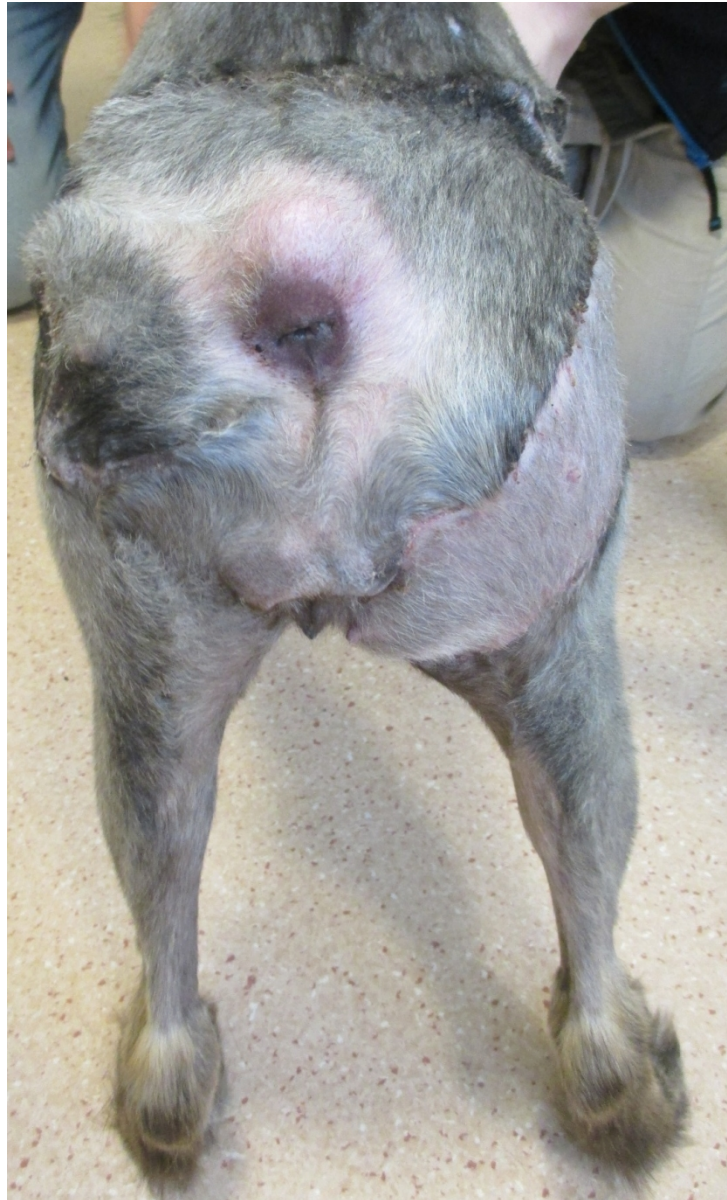

Figure 9 – The patient three weeks post operatively showing 100% survival of the APFs and hair regrowth.

91x151mm (300 x 300 DPI)

# Veterinary Record casereports

## Submission template for full cases

All case reports MUST be submitted online using this Word template. Please refer to the [Hints and Tips template](#) so you know what to include in each section

- <http://mc.manuscriptcentral.com/vetreccr>
- You will be asked for more detailed information on submission where you can also upload images, multimedia files, etc
- Further details are available in the [Instructions for authors](#)

For studies using client-owned animals the article must demonstrate a high standard (best practice) of veterinary care and have informed client consent

You, your practice or institution must be a subscriber to Veterinary Record Case Reports in order to submit. Subscribers can submit as many cases as they like, access all the published material, and re-use any published material for personal use and teaching without further permission.

- For more information on rates and how to purchase your subscription visit <https://vetrecordcasereports.bmj.com/pages/subscribe/>
- Contact your librarian, head of department or practice owner to see if your institution already has a subscription

<b>TITLE OF CASE</b> <i>Do not include "a case report"</i>
Simultaneous use of a lateral caudal and caudal superficial epigastric axial pattern flap for wound closure in a dog.
<b>SUMMARY</b> <i>Up to 150 words summarising the case presentation and outcome (this will be freely available online)</i>
A dog presented following a suspected dog bite with a large area of necrotic skin centred over the caudo-dorsal lumbar area extending laterally to the left and right thigh and to the level of the vulva on the right side. This case report describes the successful use of a lateral caudal axial pattern flap used simultaneously with a caudal superficial epigastric axial pattern flap to provide complete closure of the wound. Skin flap survival was 100% with no reported complications.
<b>BACKGROUND</b> <i>Why you think this case is important – why did you write it up?</i>
Treating large skin defects in the caudo-dorsal lumbar and perineal regions can be challenging, both in respect of their immediate management and achieving wound closure. This is the first reported case where a caudal superficial epigastric axial pattern skin flap (APF) has been used in conjunction with a lateral caudal APF in a dog to successfully repair a large caudo-dorsal and

perineal skin defect. The simultaneous use of two APFs, described in this case, provides a further treatment option for managing large wounds in challenging locations.

#### **CASE PRESENTATION** *Presenting features, clinical and environmental history*

A three-year-old, female neutered, German Shepherd dog was referred with a three-day history of lethargy and reluctance to move. There were no previous health concerns reported. Prior to referral the dog had been treated empirically with antibiotics and non-steroidal anti-inflammatory drugs, but her clinical condition had not improved.

On presentation the dog was reluctant to stand and move. She was tachycardic and pyrexia (41.2°C) with pain elicited on palpation of the lumbosacral spine and pelvis. Matting of the haircoat was noticed at this area.

Under general anaesthesia the dog's hair coat was clipped revealing several large areas of ischaemia and necrosis (Figure 1 and Figure 2) extending from the caudo-dorsal lumbar area laterally to the left and right thigh and to the level of the vulva on the right side. A dog bite was suspected and the owner confirmed that the dog had recently been attacked by another dog in the house, although no wounds or blood had been noted at the time of the incident. Staged sharp, surgical, hydrosurgical (Versajet®, Smith and Nephew) and mechanical (Debrisoft Pad®, Lohmann and Rauscher, and wet to dry dressings) debridement of the wound was performed over the following two days until the necrotic tissue had been removed revealing the full extent of the wound (Figure 3). Thereafter, the wound was managed using polyurethane foam dressings until a healthy granulation bed had formed (Figure 4). A swab was taken from the wound and sent for culture and sensitivity thirteen days after initial presentation. Reconstructive surgery was performed fifteen days after initial presentation.

#### **INVESTIGATIONS** *If relevant*

On initial presentation there was a marked monocytosis ( $5.78 \times 10^9/L$ ; reference range:  $0.16 - 1.12 \times 10^9/L$ ). Thoracic radiographs were unremarkable, while abdominal radiographs showed soft tissue swelling over the affected region and ventral lumbar spondylosis. Bacterial culture was negative.

1  
2  
3  
4  
5  
6  
7  
8  
9  
10  
11  
12  
13  
14  
15  
16  
17  
18  
19  
20  
21  
22  
23  
24  
25  
26  
27  
28  
29  
30  
31  
32  
33  
34  
35  
36  
37  
38  
39  
40  
41  
42  
43  
44  
45  
46  
47  
48  
49  
50  
51  
52  
53  
54  
55  
56  
57  
58  
59  
60

<b>DIFFERENTIAL DIAGNOSIS</b> <i>If relevant</i>

**TREATMENT** *If relevant*

The dog was anaesthetised and aseptically prepared for reconstructive surgery of the wound.

The hair coat was clipped from the caudal thorax and abdomen circumferentially including both hindlimbs and the tail. An indwelling urinary catheter was placed aseptically and connected to a closed collection system. A purse string suture was placed in the anus and removed at the end of surgery. The dog was initially positioned in dorsal recumbency, but was subsequently repositioned intraoperatively into left lateral and then ventral recumbency.

With the dog in dorsal recumbency, a peninsular right caudal superficial epigastric APF was raised caudal to the second nipple using the technique described by Pavletic.<sup>1</sup> The donor site was closed routinely in two layers (Figure 5). A bridging incision was made and the flap rotated without tension by 180 degrees into the wound on the right perineum and thigh. The dog was repositioned into left lateral recumbency and the flap was secured to the bridging incision, vulvar skin and the ventral aspect of the right thigh wound in two layers (Figure 6) after excising the margins of the wound bed. All wounds were closed in two layers using an absorbable suture material using polyglecaprone (3-0 Monocryl; Ethicon) in a simple continuous pattern in the subcutaneous layer and using a combination of both cruciate mattress sutures using monofilament nylon (3-0 Ethilon; Ethicon) and skin staples in the skin.

The dog was repositioned into ventral recumbency and a lateral caudal APF was created.<sup>1</sup> A skin incision was made in dorsal midline along the tail incorporating approximately 40-50% of the length of the tail. The caudal vertebrae were fileted out carefully to avoid damaging the lateral caudal vessels and a high caudectomy performed by disarticulation (Figure 7). The remaining skin around the tail base and the margins of the wound over the left dorsal thigh were undermined, once again after excising the margins of the wound bed. Two ½" Penrose drains were placed prior to wound closure. The lateral caudal axial pattern flap was secured dorsally at the recipient site, with the skin being closed in two layers as before (Figure 8).



Non-adherent dressings (Primapore; Smith and Nephew) were applied to the caudo-dorsal wounds, caudal superficial epigastric donor site and around the Penrose drains. An Elizabethan collar was placed to minimise self-trauma.

Medetomidine (Domitor, 1mg/ml; Vétoquinol) and ketamine (Anesketin, 100mg/ml; Dechra) constant rate infusions (1-2µg/kg/hr and 2-3µg/kg/hr respectively), buprenorphine (0.02mg/kg, iv, qid, Alvegesic, 10mg/ml; Dechra), paracetamol (10mg/kg, po, bid) and gabapentin (15mg/kg, po, bid, Gabapentin; Sandoz) provided analgesia with sedation for six days post operatively. The wound dressings and those covering the Penrose drains were changed as dictated by the level of adherence, soiling and exudate. Amoxycillin/clavulanic acid (20mg/kg, po, qid, Noroclav; Norbrook) was continued peri-operatively. The urinary catheter was removed four days post operatively. A urine sample, collected by cystocentesis, was sent for culture and sensitivity; a negative culture was obtained. The Penrose drains were removed sequentially: the right after five days and the left after six days once the level of exudate on the dressings covering the drains had subjectively reduced to that expected due to the presence of the drains alone. The dog was discharged eight days post operatively. The paracetamol, gabapentin and amoxycillin/clavulanic acid were continued orally for seven days.

**OUTCOME AND FOLLOW-UP**

Skin sutures and staples were removed fifteen days post operatively. At this time there was no evidence of wound dehiscence or necrosis of the skin flaps. Three weeks post operatively the axial pattern flap survival was 100% (Figure 9). The patient was subsequently lost to follow-up. Management of large wounds in the caudo-dorsal and perineal region can be challenging because the skin is relatively less mobile than in other regions of the body making simple appositional wound closure difficult.<sup>2, 3</sup> The close proximity to the anus and vulva, with the associated risk of urine and faecal soiling of the wounds and dressings, can also be problematic.

**DISCUSSION** *Include a very brief review of similar published cases*

Axial pattern skin flaps incorporate direct cutaneous arteries and veins and are consequently useful in the management of large wounds because they allow for mobilisation of large areas of

1 full thickness skin.<sup>3, 4</sup> The presence of an independent blood supply also means they are useful  
2 in wound beds which may be infected or otherwise compromised.<sup>3</sup>

3  
4 Many APFs have been described, but the caudal superficial epigastric axial pattern flap is one of  
5 the most adaptable and commonly used.<sup>3, 5</sup> It can be used for closure of wounds to the caudal  
6 abdomen, flank, perineum, prepuce and hindlimbs.<sup>4, 6, 7</sup> The superficial epigastric vein and artery,  
7 a branch of the external pudendal artery, pass through the inguinal canal, providing blood supply  
8 to this flap.<sup>6</sup> The flap commonly incorporates three to four caudal mammary glands that will  
9 remain functional and so ovariohysterectomy is recommended.<sup>6</sup> The caudal superficial epigastric  
10 flap has a wide arc of rotation and is most commonly used as a peninsular flap retaining a  
11 cutaneous connection at the base of the flap.<sup>3</sup> It can also be used as an island flap whereby the  
12 cutaneous connection is cut and the flap's only attachment to the donor site is the vascular  
13 bundle increasing the flap's arc of rotation. This was not required in this case because the length  
14 of the flap created avoided tension on the flap as it was rotated, and the vessels were well  
15 protected by fat.

16  
17  
18  
19  
20  
21  
22  
23  
24  
25  
26  
27  
28  
29  
30  
31 The lateral caudal axial pattern flap incorporates the lateral caudal arteries, which arise from the  
32 caudal gluteal artery.<sup>2</sup> They run parallel along the length of the tail. This flap can be used for  
33 wounds affecting the dorsal, gluteal and perineal areas.<sup>8</sup> To reduce the risk of necrosis of the  
34 distal portion of the flap, the length of the flap should not exceed 78% of the length of the tail.<sup>9</sup> In  
35 this case, only 40-50% of the length of the tail was used similar to the average tail length  
36 reported by Montinaro et al.<sup>8</sup> of 51%.

37  
38  
39  
40  
41  
42  
43  
44  
45  
46 There is a high complication rate reported for axial pattern flaps.<sup>5, 7, 10</sup> The most common  
47 complication reported in a recent retrospective study was incisional dehiscence.<sup>7</sup> Other reported  
48 complications include infection, seroma formation and oedema.<sup>1, 5, 10</sup> Passive wound drains were  
49 used in this case to minimise the risk of seroma formation and were effective in that regard.  
50  
51 However, active closed suction drains are preferred wherever possible to avoid the risk of  
52 ascending infection.<sup>6, 7</sup>

The versatility of axial pattern skin flaps including both caudal superficial epigastric and lateral caudal axial pattern flaps to manage caudal and perineal wounds has been documented in both dogs and cats.<sup>11 – 14</sup> However, this is the first report of the simultaneous use of both axial pattern flaps to close a large caudodorsal and perineal wound successfully.

#### LEARNING POINTS/TAKE HOME MESSAGES *3 to 5 bullet points – this is a required field*

- Axial pattern flaps are an extremely versatile and robust method of wound reconstruction.
- The simultaneous use of caudal superficial epigastric and lateral caudal axial pattern flaps should be considered an option for closing large wounds to the caudo-dorsal and perineal area.
- Axial pattern flaps have high survival rates and the majority of complications encountered are relatively minor.

#### REFERENCES *Vancouver style*

1. Pavletic, M. *Atlas of Small Animal Wound Management and Reconstructive Surgery*. 1st ed. New York, NY: John Wiley & Sons. 2011; 13; 417-461
2. Bellah J. Tail and Perineal Wounds. *Veterinary Clinics of North America: Small Animal Practice* 2006; 36(4); 913-929.
3. Remedios A. Axial Pattern Flaps. In: Fowler, D. and Williams, J.M. *Manual of Small Animal Wound Management and Reconstruction, British Small Animal Veterinary Association (BSAVA)*. London: British Small Animal Veterinary Association. 1999; 69-81.
4. Charlesworth T. The use of skin flaps in small animal reconstructive surgery. *Companion Animal* 2015; 20(12); 686-693
5. Trevor PB, Smith MM, Waldron DR. & Hedlund CS. Clinical evaluation of axial pattern flaps in dogs and cats: 19 cases (1981-1990). *Journal of the American Veterinary Medical Association* 1992; 201(4); 608-612
6. Fossum TW. *Small Animal Surgery*. 4th ed. Missouri: Elsevier Mosby. 2013; 235-245.
7. Field E, Kelly G, Pleuvry D, Demetriou J. and Baines S. Indications, outcome and complications with axial pattern skin flaps in dogs and cats: 73 cases. *Journal of Small Animal Practice*, 2015; 56(12); 698-706.
8. Montinaro V, Massari F, Vezzoni L, Liptak J, Straw R, Allen L, Cavanaugh R, Berg J, Doyle R, Buracco P. and Romanelli G. Lateral caudal axial pattern flap in 13 dogs. *Veterinary Surgery*. 2015; 44(5); 642-647.
9. Saifzadeh S, Hobbenaghi R. and Noorabadi M. Axial Pattern Flap Based on the Lateral Caudal Arteries of the Tail in the Dog: An Experimental Study. *Veterinary Surgery*. 2005; 34(5); 509-513.

10. Aper R and Smeak, D. Complications and outcome after thoracodorsal axial pattern flap reconstruction of forelimb skin defects in 10 dogs. *Veterinary Surgery* 2003; 32; 378-384
11. Mayhew P. and Holt D. Simultaneous use of bilateral caudal superficial epigastric axial pattern flaps for wound closure in a dog. *Journal of Small Animal Practice*. 2003; 44(12); 534-538.
12. Woods S, Marques AIC, and Yool D. Simultaneous bilateral caudal superficial epigastric skin flaps in a cat. *Veterinary Record*. 2009; 164(14); 434-435.
13. Clarke B. and Findji L. Bilateral caudal superficial epigastric skin flap and perineal urethrostomy for wound reconstruction secondary to traumatic urethral rupture in a cat. *Veterinary and Comparative Orthopaedics and Traumatology*, 2011; 24(2); 142-145.
14. Watrous G, Martin D, Plesman R. and Ringwood B. Rotational and Axial Pattern Flaps in a Cat for Wound Reconstruction Secondary to Urethral Rupture. *Journal of the American Animal Hospital Association*. 2016; 52(1); 52-56.

#### **FIGURE/VIDEO CAPTIONS** *figures should NOT be embedded in this document*

Figure 1 – There was extensive ischaemic necrosis of the skin affecting the patient's right proximal thigh, caudal dorsum and perineum.

Figure 2 – The ischaemic necrosis of the skin also extended to the patients left proximal thigh.

Figure 3 – Staged debridement revealed the full extent of the patient's wound. The wound extended around to the perineum on the right hand side.

Figure 4 – Healthy granulation bed formed after extensive wound management over a fifteen day period.

Figure 5 – Closure of the right caudal superficial epigastric APF donor site with the APF rotated by 180 degrees, in preparation for its attachment to the recipient site.

Figure 6 – The patient was repositioned in left lateral recumbency and the caudal superficial epigastric flap secured to the recipient site.

Figure 7 – A high caudectomy was performed to create a lateral caudal APF.

Figure 8 – The lateral caudal APF reflected and secured dorsally at the caudo-dorsal and left lateral thigh recipient sites.

Figure 9 – The patient three weeks post operatively showing 100% survival of the APFs and hair regrowth.

#### **OWNER'S PERSPECTIVE** *Optional*

Welsh, E. retains copyright for all images.

**Conflict of Interest:** None

#### **Copyright Statement**

I, *Matthew Simpson*, The Corresponding Author, has the right to assign on behalf of all authors and does assign on behalf of all authors, a full assignment of all intellectual property rights for all

content within the submitted case report (other than as agreed with the BMJ Publishing Group Ltd and the British Veterinary Association) (“BMJ” and “BVA”)) in any media known now or created in the future, and permits this case report (if accepted) to be published on Veterinary Record Case Reports and to be fully exploited within the remit of the assignment as set out in the assignment which has been read <https://vetrecordcasereports.bmj.com/pages/wp-content/uploads/sites/51/2016/12/vetreccrcopyright.pdf>

**Date: 20/11/19**

---

**PLEASE SAVE YOUR TEMPLATE WITH THE FOLLOWING FORMAT:**

Corresponding author’s last name and date of submission, eg,

Smith\_June\_2017.doc

1  
2  
3  
4  
5  
6  
7  
8  
9  
10  
11  
12  
13  
14  
15  
16  
17  
18  
19  
20  
21  
22  
23  
24  
25  
26  
27  
28  
29  
30  
31  
32  
33  
34  
35  
36  
37  
38  
39  
40  
41  
42  
43  
44  
45  
46  
47  
48  
49  
50  
51  
52  
53  
54  
55  
56  
57  
58  
59  
60