



THE UNIVERSITY *of* EDINBURGH

## Edinburgh Research Explorer

# Alcoholic liver disease and bilateral multifocal central serous retinopathy

### Citation for published version:

Gkotsi, D, Gupta, M, Lascaratos, G, Syrogiannis, A & Dhillon, B 2013, 'Alcoholic liver disease and bilateral multifocal central serous retinopathy: a case report', *Journal of Medical Case Reports*, vol. 7, no. 1, pp. 43. <https://doi.org/10.1186/1752-1947-7-43>

### Digital Object Identifier (DOI):

[10.1186/1752-1947-7-43](https://doi.org/10.1186/1752-1947-7-43)

### Link:

[Link to publication record in Edinburgh Research Explorer](#)

### Document Version:

Publisher's PDF, also known as Version of record

### Published In:

Journal of Medical Case Reports

### Publisher Rights Statement:

© 2013 Gkotsi et al.; licensee BioMed Central Ltd.

This is an Open Access article distributed under the terms of the Creative Commons Attribution License (<http://creativecommons.org/licenses/by/2.0>), which permits unrestricted use, distribution, and reproduction in any medium, provided the original work is properly cited.

### General rights

Copyright for the publications made accessible via the Edinburgh Research Explorer is retained by the author(s) and / or other copyright owners and it is a condition of accessing these publications that users recognise and abide by the legal requirements associated with these rights.

### Take down policy

The University of Edinburgh has made every reasonable effort to ensure that Edinburgh Research Explorer content complies with UK legislation. If you believe that the public display of this file breaches copyright please contact [openaccess@ed.ac.uk](mailto:openaccess@ed.ac.uk) providing details, and we will remove access to the work immediately and investigate your claim.



CASE REPORT

Open Access

# Alcoholic liver disease and bilateral multifocal central serous retinopathy: a case report

Despoina Gkotsi<sup>1\*</sup>, Manish Gupta<sup>2</sup>, Gerassimos Lascaratos<sup>3</sup>, Andreas Syrogiannis<sup>3</sup> and Baljean Dhillon<sup>3</sup>

## Abstract

**Introduction:** We present a unique case of a patient with bilateral, multifocal central serous retinopathy in a patient with alcoholic liver disease.

**Case presentation:** A 58-year-old Caucasian man with alcoholic liver disease, liver cirrhosis and ascites presented to the eye clinic. The ophthalmoscopic examination of both eyes revealed a symmetrical pattern of variably sized, slightly yellowish, translucent, raised lesions throughout the fundi which were confirmed to be caused by multifocal central serous retinopathy after optical coherence tomography and autofluorescence tests.

**Conclusion:** This case highlights the possible link between central serous retinopathy and end-stage liver disease, with potential implications for the pathogenesis of central serous retinopathy in these patients.

**Keywords:** Alcoholic liver disease, Ascites, Central serous retinopathy

## Introduction

Central serous retinopathy (CSR) is an exudative chorioretinopathy characterized by an exudative neurosensory retinal detachment with or without an associated detachment of the retinal pigment epithelium (RPE). It typically occurs in young, healthy adults and is usually idiopathic. The age range at the time of first diagnosis is generally from 22 to 83 years, and patients older than 50 years of age tend to have bilateral disease, systemic hypertension and a history of corticosteroid use [1]. Rare variants of CSR with chronic, bilateral, extrafoveal, multifocal and bullous retinal detachments have also been observed in patients undergoing cardiac transplantation [2]. Liver disease may be involved in sight-threatening eye diseases. The ophthalmic pathologies of cirrhosis in the literature include xerophthalmia, vitamin A deficiency and color blindness [3]. Abe *et al.* found retinopathy with hemorrhages and exudates in 31.8% of patients with hepatitis C, irrespective of liver cirrhosis [4]. According to Onder *et al.*, retinopathy can be present not only in hepatitis C-positive patients but also in patients with other causes of liver cirrhosis, and soft exudates may develop in cirrhotic patients, probably due to loss of the synthetic function of the liver and the hemodynamic effects of portal hypertension [3]. Haimovici *et al.* showed a

statistically significant relationship between alcohol intake and CSR [5]. Experimental studies have shown serous retinal detachment secondary to alteration of choroidal vascular permeability [6]. One of the studies suggests that ischemia at the level of the choroid can cause capillary and venous congestion with increased fluid transudation [7]. We report a unique case of bilateral multifocal CSR secondary to alcoholic chronic liver disease in a 58-year-old man.

## Case presentation

A 58-year-old Caucasian man was referred to the eye clinic in view of multiple raised yellowish lesions in both fundi. He had originally visited his optician for occasional flashes and floaters. He had recently been diagnosed with diet controlled type 2 diabetes mellitus and was on a low dose of amlodipine (5mg/day) for well controlled hypertension. His other drug history included analgesics (paracetamol, dihydrocodeine) and omeprazole. He admitted to heavy alcohol consumption in the past and had chronic liver disease with ascites.

His examination revealed that he had hepatomegaly with a palpable liver edge three fingerbreadths below the right costal margin, but no splenomegaly. An ultrasound of the liver showed generally increased echogenicity suggestive of liver cirrhosis. A computed tomography (CT) scan confirmed the presence of liver cirrhosis and

\* Correspondence: [despgotsi@yahoo.co.uk](mailto:despgotsi@yahoo.co.uk)

<sup>1</sup>Institute of Ophthalmology, 11-43 Bath Street, London EC1V 9EL, UK  
Full list of author information is available at the end of the article

showed evidence of esophageal varices, in keeping with decompensated chronic liver disease.

There was no evidence of a localized lesion in the liver, ruling out the possibility of both hepatocellular carcinoma and metastatic disease as causes of decompensation. His liver function tests (LFTs), including alkaline phosphatase (ALP), alanine aminotransferase (ALT) and  $\gamma$ -glutamyl transferase (GGT), had been elevated for several years. Interestingly, he was also found to have a marginally elevated plasma viscosity of 1.81mPa/s (normal range 1.5 to 1.72mPa/s) with no evidence of paraprotein.

His ocular examination was within normal limits for the anterior segment. His visual acuity was 6/6 in both eyes. Ophthalmoscopic examination of both eyes revealed a symmetrical pattern of dozens of variably sized, slightly yellowish, translucent raised lesions throughout the fundi (Figures 1A and 1B). These lesions were confirmed as multiple neurosensory retinal detachments on optical coherence tomography (OCT) (Figure 2) and fundus autofluorescence (Figures 3A and 3B). The patient was followed-up in the eye clinic and was asymptomatic until his last follow-up. Visual acuity, fundus and OCT findings were unchanged. As the visual acuity was good and there was no evidence of choroidal neovascularization, conservative management was recommended.

## Discussion

From a pathophysiological aspect, we hypothesize that in our patient the damaged liver produced less blood protein. This may have disturbed the body's fluid balance, leading to alteration of choroidal vascular permeability, increased fluid transudation, serous fluid accumulation in the neurosensory retina and thus multifocal CSR [6]. Ammonia dysmetabolism has also been noted in patients with liver cirrhosis. It is perhaps interesting to note that patients

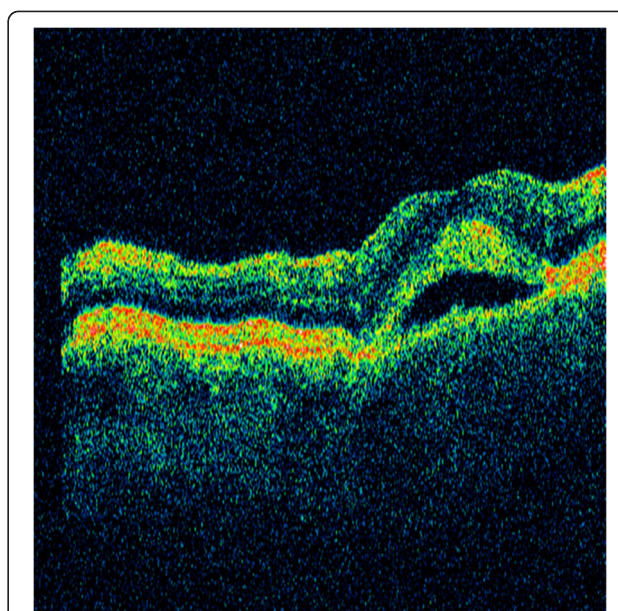

**Figure 2 Optical coherence tomography image.** Optical coherence tomography performed through the posterior pole demonstrated serous sensory detachment without any suggestion of retinal pigment epithelial detachment or retinal thinning. The image was obtained at presentation.

with minimal hepatic encephalopathy, despite their presenting with normal mental and neurological status upon clinical examination, have been found to demonstrate inflammation and raised levels of ammonia in the blood caused by diminished clearance by the liver [8]. The increased serum levels of inflammatory markers (such as C-reactive protein, white blood cell count and IL-6) found in patients with liver cirrhosis [8] have been implicated in the breakdown of the blood-brain barrier. IL-6 and TNF- $\alpha$  are known to enhance fluid-phase permeability of isolated brain endothelial cells *in vitro* [9], suggesting that



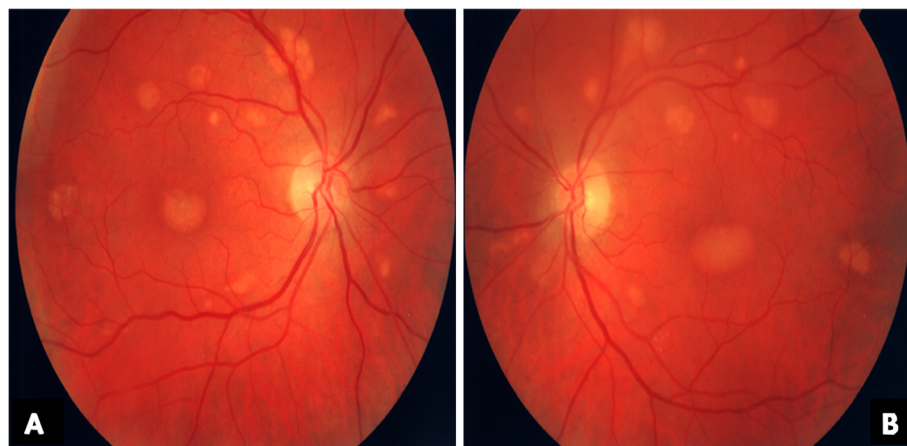

**Figure 1 (A) and (B) Fundal images.** Variably sized, slightly yellowish, translucent raised lesions throughout the fundi in both the right eye (A) and the left eye (B). Images were obtained at presentation.



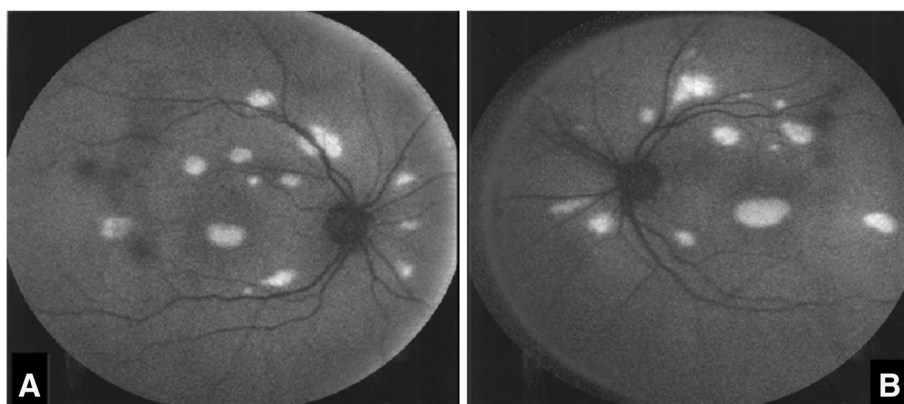

**Figure 3 (A) and (B) Fundus autofluorescence images.** Fundus autofluorescence recorded using a confocal scanning laser ophthalmoscope showed autofluorescence, which corresponds with the detached sensory retina in the right eye (A) and the left eye (B). The images were obtained at presentation.

these and other inflammatory markers could also potentially contribute to changes in the outer blood–retina barrier and to an increase in choroidal vascular permeability, leading to CSR. Moreover, alcohol has been shown to be associated with nitric oxide–related abnormalities of choroidal blood flow autoregulation [10], thus providing an additional mechanism for the change in choroidal vascular permeability and the associated fluid leakage in the sub-RPE space and CSR development. Oxidative stress has also been implicated in liver cirrhosis [11]. Enhanced production of reactive oxygen species is thought to be involved in the nitration of tyrosine residues in intracellular proteins, thus affecting transastrocytic substrate transport and selective degradation of the permeability of the blood–brain barrier and potentially the outer blood–retina barrier [12,13].

## Conclusion

To the best of our knowledge, this is the first case of multifocal CSR related to alcoholic liver disease to be reported in the literature and has potential implications for the pathogenesis of CSR in these patients. Our patient had no other risk factors for CSR [5], such as systemic steroid, antihistamine or antibiotic use; history of autoimmune disease; untreated hypertension; or tobacco use. The differential diagnoses of acute exudative polymorphous paraneoplastic vitelliform maculopathy [14] and acute exudative polymorphous vitelliform maculopathy [15] could not be excluded in the absence of fluorescein angiography and electroretinography, although the non-progressive nature of the lesions during follow-up in our patient, the absence of subretinal yellowish deposits gravitating as a meniscus below the macula, and the normal visual acuity were not supportive of these diagnoses.

## Consent

Written informed consent was obtained from the patient for publication of this case report and any accompanying images. A copy of the written consent is available for review by the Editor-in-Chief of this journal.

## Abbreviations

ALP: Alkaline phosphatase; ALT: Alanine aminotransferase; CSR: Central serous retinopathy; CT: Computed tomography; GGT:  $\gamma$ -glutamyl transferase; IL: Interleukin; LFT: Liver function test; OCT: Optical coherence tomography; RPE: Retinal pigment epithelium; TNF: Tumor necrosis factor.

## Competing interests

The authors declare that they have no competing interests.

## Authors' contributions

DG conceived and wrote the manuscript. MG wrote and reviewed the manuscript and provided final approval of the manuscript for publication. GL reviewed the manuscript and collected the references with final approval. AS followed up the patient and reviewed the manuscript. BD suggested changes and gave final approval of the manuscript for publication. All authors read and approved the final manuscript.

## Author details

<sup>1</sup>Institute of Ophthalmology, 11-43 Bath Street, London EC1V 9EL, UK. <sup>2</sup>NHS Greater Glasgow and Clyde, Stobhill and Gartnavel Hospital, 1053 Great Western Road, Glasgow G12 0YN, UK. <sup>3</sup>Princess Alexandra Eye Pavilion, Edinburgh EH3 9HA, UK.

Received: 4 June 2012 Accepted: 28 November 2012

Published: 13 February 2013

## References

- Spaide RF, Campeas L, Haas A, Yannuzzi LA, Fisher YL, Guyer DR, Slakter JS, Sorenson JA, Orlock DA: **Central serous chorioretinopathy in younger and older adults.** *Ophthalmology* 1996, **103**:2070–2080.
- Friberg TR, Eller AW: **Serous retinal detachment resembling central serous chorioretinopathy following organ transplantation.** *Graefes Arch Clin Exp Ophthalmol* 1990, **228**:305–309.
- Onder C, Bengur T, Selcuk D, Bulent S, Belkis U, Ahmet M, Eser P, Leyla AS: **Relationship between retinopathy and cirrhosis.** *World J Gastroenterol* 2005, **11**:2193–2196.
- Abe T, Nakajima A, Satoh N, Koizumi T, Sakuragi S, Ono T, Komatsu M, Masamune O: **Clinical characteristics of hepatitis C virus-associated retinopathy.** *Jpn J Ophthalmol* 1995, **39**:411–419.



5. Haimovici R, Koh S, Gagnon DR, Lehrfeld T, Wellik S: **Central Serous Chorioretinopathy Case-Control Study Group. Risk factors for central serous chorioretinopathy: a case-control study.** *Ophthalmology* 2004, **111**:244–249.
6. Chon CH, Yao XY, Dalal R, Takeuchi A, Kim RY, Marmor MF: **An experimental model of retinal pigment epithelial and neurosensory serous detachment.** *Retina* 1996, **16**:139–144.
7. Prunte C, Flammer J: **Choroidal capillary and venous congestion in central serous chorioretinopathy.** *Am J Ophthalmol* 1996, **121**:26–34.
8. Shawcross DL, Wright G, Olde Damink SW, Jalan R: **Role of ammonia and inflammation in minimal hepatic encephalopathy.** *Metab Brain Dis* 2007, **22**:125–138.
9. Duchini A, Govindarajan S, Santucci M, Zampi G, Hofman FM: **Effects of tumor necrosis factor- $\alpha$  and interleukin-6 on fluid-phase permeability and ammonia diffusion in CNS-derived endothelial cells.** *J Invest Med* 1996, **44**:474–482.
10. Tittl MK, Spaide RF, Wong D, Pilotto E, Yannuzzi LA, Fisher YL, Freund B, Guyer DR, Slakter JS, Sorenson JA: **Systemic findings associated with central serous chorioretinopathy.** *Am J Ophthalmol* 1999, **128**:63–68.
11. Wu D, Cederbaum AI: **Oxidative stress and alcoholic liver disease.** *Semin Liver Dis* 2009, **29**:141–154.
12. Murthy CR, Rama Rao KV, Bai G, Norenberg MD: **Ammonia-induced production of free radicals in primary cultures of rat astrocytes.** *J Neurosci Res* 2001, **66**:282–288.
13. Häussinger D, Schliess F: **Pathogenetic mechanisms of hepatic encephalopathy.** *Gut* 2008, **57**:1156–1165.
14. Grunwald L, Kligman BE, Shields CL: **Acute exudative polymorphous paraneoplastic vitelliform maculopathy in a patient with carcinoma, not melanoma.** *Arch Ophthalmol* 2011, **129**:1104–1106.
15. Chan CK, Gass JD, Lin SG: **Acute exudative polymorphous vitelliform maculopathy syndrome.** *Retina* 2003, **23**:453–462.

doi:10.1186/1752-1947-7-43

**Cite this article as:** Gkotsi et al.: Alcoholic liver disease and bilateral multifocal central serous retinopathy: a case report. *Journal of Medical Case Reports* 2013 **7**:43.

**Submit your next manuscript to BioMed Central and take full advantage of:**

- Convenient online submission
- Thorough peer review
- No space constraints or color figure charges
- Immediate publication on acceptance
- Inclusion in PubMed, CAS, Scopus and Google Scholar
- Research which is freely available for redistribution

Submit your manuscript at  
www.biomedcentral.com/submit

