



THE UNIVERSITY *of* EDINBURGH

Edinburgh Research Explorer

Defects in the IFT-B Component IFT172 Cause Jeune and Mainzer-Saldino Syndromes in Humans

Citation for published version:

UK10K Consortium, Halbritter, J, Bizet, AA, Schmidts, M, Porath, JD, Braun, DA, Gee, HY, McInerney-Leo, AM, Krug, P, Filhol, E, Davis, EE, Airik, R, Czarnecki, PG, Lehman, AM, Trnka, P, Nitschké, P, Bole-Feysot, C, Schueler, M, Knebelmann, B, Burtey, S, Szabó, AJ, Tory, K, Leo, PJ, Gardiner, B, McKenzie, FA, Zankl, A, Brown, MA, Hartley, JL, Maher, ER, Li, C, Leroux, MR, Scambler, PJ, Zhan, SH, Jones, SJ, Kayserili, H, Tuysuz, B, Moorani, KN, Constantinescu, A, Krantz, ID, Kaplan, BS, Shah, JV, Hurd, TW, Doherty, D, Katsanis, N, Duncan, EL, Otto, EA, Beales, PL, Mitchison, HM, Saunier, S & Hildebrandt, F 2013, 'Defects in the IFT-B Component IFT172 Cause Jeune and Mainzer-Saldino Syndromes in Humans', *American Journal of Human Genetics*, vol. 93, no. 5, pp. 915-25. <https://doi.org/10.1016/j.ajhg.2013.09.012>

Digital Object Identifier (DOI):

[10.1016/j.ajhg.2013.09.012](https://doi.org/10.1016/j.ajhg.2013.09.012)

Link:

[Link to publication record in Edinburgh Research Explorer](#)

Document Version:

Publisher's PDF, also known as Version of record

Published In:

American Journal of Human Genetics

Publisher Rights Statement:

Cell press open access

General rights

Copyright for the publications made accessible via the Edinburgh Research Explorer is retained by the author(s) and / or other copyright owners and it is a condition of accessing these publications that users recognise and abide by the legal requirements associated with these rights.

Take down policy

The University of Edinburgh has made every reasonable effort to ensure that Edinburgh Research Explorer content complies with UK legislation. If you believe that the public display of this file breaches copyright please contact openaccess@ed.ac.uk providing details, and we will remove access to the work immediately and investigate your claim.



Defects in the IFT-B Component IFT172 Cause Jeune and Mainzer-Saldino Syndromes in Humans

Jan Halbritter,^{1,38} Albane A. Bizet,^{2,3,38} Miriam Schmidts,^{4,38} Jonathan D. Porath,^{1,38} Daniela A. Braun,¹ Heon Yung Gee,¹ Aileen M. McNerney-Leo,⁵ Pauline Krug,^{2,3} Emilie Filhol,^{2,3} Erica E. Davis,⁶ Rannar Airik,¹ Peter G. Czarnecki,^{7,8,9} Anna M. Lehman,¹⁰ Peter Trnka,¹¹ Patrick Nitschké,¹² Christine Bole-Feysot,¹³ Markus Schueler,¹ Bertrand Knebelmann,¹⁴ Stéphane Burtey,¹⁵ Attila J. Szabó,¹⁶ Kálmán Tory,^{2,16} Paul J. Leo,⁵ Brooke Gardiner,⁵ Fiona A. McKenzie,^{17,18} Andreas Zankl,^{5,19,20,21} Matthew A. Brown,⁵ Jane L. Hartley,²² Eamonn R. Maher,^{23,24} Chunmei Li,²⁵ Michel R. Leroux,²⁵ Peter J. Scambler,⁴ Shing H. Zhan,²⁶ Steven J. Jones,^{10,26} Hülya Kayserili,²⁷ Beyhan Tuysuz,²⁸ Khemchand N. Moorani,²⁹ Alexandru Constantinescu,³⁰ Ian D. Krantz,³¹ Bernard S. Kaplan,³² Jagesh V. Shah,^{7,9,33} UK10K Consortium, Toby W. Hurd,³⁴ Dan Doherty,³⁵ Nicholas Katsanis,⁶ Emma L. Duncan,^{5,18,36} Edgar A. Otto,³⁴ Philip L. Beales,⁴ Hannah M. Mitchison,^{4,39} Sophie Saunier,^{2,3,39,*} and Friedhelm Hildebrandt^{1,37,39,*}

Intraflagellar transport (IFT) depends on two evolutionarily conserved modules, subcomplexes A (IFT-A) and B (IFT-B), to drive ciliary assembly and maintenance. All six IFT-A components and their motor protein, DYNC2H1, have been linked to human skeletal ciliopathies, including asphyxiating thoracic dystrophy (ATD; also known as Jeune syndrome), Sensenbrenner syndrome, and Mainzer-Saldino syndrome (MZSDS). Conversely, the 14 subunits in the IFT-B module, with the exception of IFT80, have unknown roles in human disease. To identify additional IFT-B components defective in ciliopathies, we independently performed different mutation analyses: candidate-based sequencing of all IFT-B-encoding genes in 1,467 individuals with a nephronophthisis-related ciliopathy or whole-exome resequencing in 63 individuals with ATD. We thereby detected biallelic mutations in the IFT-B-encoding gene *IFT172* in 12 families. All affected individuals displayed abnormalities of the thorax and/or long bones, as well as renal, hepatic, or retinal involvement, consistent with the diagnosis of ATD or MZSDS. Additionally, cerebellar aplasia or hypoplasia characteristic of Joubert syndrome was present in 2 out of 12 families. Fibroblasts from affected individuals showed disturbed ciliary composition, suggesting alteration of ciliary transport and signaling. Knockdown of *ift172* in zebrafish recapitulated the human phenotype and demonstrated a genetic interaction between *ift172* and *ift80*. In summary, we have identified defects in IFT172 as a cause of complex ATD and MZSDS. Our findings link the group of skeletal ciliopathies to an additional IFT-B component, IFT172, similar to what has been shown for IFT-A.

Cilia are hair-like structures that project from the surface of most mammalian cells and are involved in diverse signaling pathways. Mutations in genes encoding ciliary proteins lead to “ciliopathies,” a collection of complex developmental disorders of multiple organ systems.^{1–3} Although there is broad clinical overlap, ciliopathies

¹Division of Nephrology, Department of Medicine, Boston Children’s Hospital and Harvard Medical School, Boston, MA 02115, USA; ²Institut National de la Santé et de la Recherche Médicale U-983, Necker Hospital, 75015 Paris, France; ³Paris Descartes University, Sorbonne Paris Cité, Imagine Institute, 75015 Paris, France; ⁴Molecular Medicine Unit and Birth Defects Research Centre, University College London Institute of Child Health, London, WC1N 1EH, UK; ⁵Translational Research Institute, The University of Queensland Diamantina Institute, Level 7, 37 Kent Street, Woolloongabba, QLD 4102, Australia; ⁶Center for Human Disease Modeling, Duke University, Durham, NC 27710, USA; ⁷Department of Systems Biology, Harvard Medical School, Boston, MA 02115, USA; ⁸Division of Nephrology, Department of Medicine, Beth Israel Deaconess Medical Center, Boston, MA 02215, USA; ⁹Harvard-MIT Health Sciences and Technology, Boston, MA 02139, USA; ¹⁰Department of Medical Genetics, University of British Columbia, Vancouver, BC V6H 3N1, Canada; ¹¹School of Paediatrics and Child Health, The University of Queensland, Herston, QLD 4029, Australia; ¹²Bioinformatic Platform, Paris Descartes University, Sorbonne Paris Cité, 75270 Paris, France; ¹³Genomic Platform, Imagine Institute, 75015 Paris, France; ¹⁴Department of Nephrology, Necker Hospital, Assistance Publique – Hôpitaux de Paris, 75015 Paris, France; ¹⁵Centre de Néphrologie et Transplantation Rénale, Hôpital de la Conception, Marseille 13005, France; ¹⁶1st Department of Pediatrics, Semmelweis University, 1083 Budapest, Hungary; ¹⁷Genetic Services of Western Australia, Subiaco, WA 6008, Australia; ¹⁸School of Paediatrics and Child Health, The University of Western Australia, Crawley, WA 6009, Australia; ¹⁹UQ Centre for Clinical Research, The University of Queensland, Herston, QLD 4029, Australia; ²⁰Genetic Medicine, The University of Sydney, Sydney, NSW 2006, Australia; ²¹Academic Department of Medical Genetics, The Children’s Hospital at Westmead, Sydney, NSW 2145, Australia; ²²Birmingham Children’s Hospital, Birmingham B4 6NH, UK; ²³Centre for Rare Diseases and Personalised Medicine, University of Birmingham, Edgbaston, Birmingham B15 2TT, UK; ²⁴Department of Medical Genetics, University of Cambridge, Cambridge Biomedical Campus, Cambridge CB2 0QQ, UK; ²⁵Department of Molecular Biology and Biochemistry, Simon Fraser University, Burnaby, BC V5A 1S6, Canada; ²⁶Genome Sciences Centre, British Columbia Cancer Agency, Vancouver, BC V5Z 4S6, Canada; ²⁷Medical Genetics Department, Istanbul Medical Faculty, Istanbul University, Istanbul 34093, Turkey; ²⁸Division of Pediatric Genetics, Department of Pediatrics, Cerrahpasa Medical School, Istanbul University, Istanbul 34098, Turkey; ²⁹Department of Paediatric Nephrology, National Institute of Child Health, Karachi 75510, Pakistan; ³⁰Division of Pediatric Nephrology, Joe DiMaggio Children’s Hospital, Hollywood, FL 33021, USA; ³¹Division of Human Genetics, The Children’s Hospital of Philadelphia, Philadelphia, PA 19104, USA; ³²Division of Nephrology, The Children’s Hospital of Philadelphia, Philadelphia, PA 19104-4399, USA; ³³Renal Medicine, Brigham and Women’s Hospital, Boston, MA 02215, USA; ³⁴Department of Pediatrics, University of Michigan, Ann Arbor, MI 48109, USA; ³⁵Department of Pediatrics, University of Washington, Seattle, WA 98195-6320, USA; ³⁶Department of Endocrinology, Royal Brisbane and Women’s Hospital, James Mayne Building, Butterfield Road, Herston, QLD 4029, Australia; ³⁷Howard Hughes Medical Institute

³⁸These authors contributed equally to this work

³⁹These authors contributed equally to this work and are co-senior authors

*Correspondence: friedhelm.hildebrandt@childrens.harvard.edu (F.H.), sophie.saunier@inserm.fr (S.S.)

<http://dx.doi.org/10.1016/j.ajhg.2013.09.012>. ©2013 The Authors

This is an open-access article distributed under the terms of the Creative Commons Attribution License, which permits unrestricted use, distribution, and reproduction in any medium, provided the original author and source are credited.

have been divided into subgroups on the basis of their predominant clinical phenotype and major organ involvement; nephronophthisis-related ciliopathies (NPHP-RCs) and skeletal ciliopathies are such examples. Whereas by definition NPHP-RCs show cystic renal degeneration,² skeletal ciliopathies primarily manifest with a bone-related phenotype, such as polydactyly (e.g., in short-rib-polydactyly syndromes [SRPSs; MIM 263510] and Ellis-van-Creveld syndrome [EVC; MIM 225500]), thoracic dystrophy (e.g., in SRPSs and asphyxiating thoracic dystrophy [ATD], also known as Jeune syndrome [MIM 208500]), phalangeal cone-shaped epiphysis (e.g., in Mainzer-Saldino syndrome [MZSDS; MIM 266920]), or dolichocephaly and hypodontia and/or microdontia (e.g., in cranioectodermal dysplasia [CED], also known as Sensebrenner syndrome [MIM 218330]).⁴ Whereas proteins associated with NPHP-RCs mainly function at the ciliary transition zone,⁵ most proteins associated with skeletal ciliopathies have been shown to participate in intraflagellar transport (IFT). IFT is an evolutionarily conserved kinesin- and dynein-mediated bidirectional trafficking system essential for cilium assembly and maintenance and is facilitated by two major subcomplexes, A (IFT-A) and B (IFT-B). Ciliary proteins found to be defective in skeletal disorders currently encompass the following four main subgroups: (1) all six subunits of IFT-A^{6–11} and its motor protein, DYNC2H1,¹² whose defects have been shown to disrupt retrograde transport and cause IFT protein accumulation at the ciliary tip; (2) NEK1, a serine-threonine kinase involved in cell-cycle control and ciliogenesis;¹³ (3) EVC and EVC2, both located at the basal body as positive regulators of sonic hedgehog signaling;^{14,15} and (4) IFT80 (intraflagellar transport 80 homolog [*Chlamydomonas*]), one of 14 subunits of IFT-B, which is involved in anterograde IFT. Although all six IFT-A components are implicated in skeletal ciliopathies, none of the IFT-B components have been shown to play a role in human disease to date; the only exception is IFT80, encoded by *IFT80* (MIM 611263), the first gene identified as causing ATD when mutated.¹⁶ Given the fact that IFT-B is critical for ciliogenesis in mice,^{17,18} we sought to elucidate whether additional IFT-B proteins are defective in individuals with ciliopathies, particularly skeletal ciliopathies.

To identify additional genes mutated in ciliopathies, we applied targeted candidate-gene sequencing and whole-exome capture with next-generation sequencing (also known as whole-exome resequencing [WER]) to a large multicenter cohort of 1,530 individuals with ciliopathies. Written informed consent was obtained from all individuals enrolled in this study and approved by the institutional review boards at the University of Michigan, the University College London Institute of Child Health (in partnership with the Great Ormond Street NHS Hospital Trust), Paris Descartes University, University of British Columbia, University of Queensland, University of Birmingham, and Duke University Medical Center. The

diagnosis of NPHP-RCs and/or ATD was based on published clinical criteria.¹⁹ Mutation analysis was performed by three different approaches in five independent cohorts of individuals with NPHP-RCs or skeletal ciliopathies. In 12 families, we identified a total of 14 individuals who had biallelic mutations in *IFT172* (intraflagellar transport 172 homolog [*Chlamydomonas*], also known as SLB, selective LIM binding factor homolog [RefSeq accession number NM_015662.1, MIM 607386]) and who shared a phenotype including skeletal abnormalities, nephronophthisis (NPHP), and liver and eye involvement, consistent with the diagnosis of complex ATD or MZSDS (Table 1). Whenever available, we obtained parental DNA to show segregation of a recessive trait by Sanger sequencing (Figure S1, available online, and Table 1).

First, we performed a candidate-gene screening of all 14 genes encoding IFT-B complex proteins (Table S1) in 1,056 affected individuals with NPHP-RCs by applying a recently developed mutation-analysis method of microfluidic array-based multiplex PCR and consecutive barcoded next-generation sequencing (NGS).²⁰ As a result, we detected seven individuals with recessive *IFT172* mutations in five families. Three individuals from two families were homozygous for missense mutations (A3189-21, c.886C>T [p.Arg296Trp]; A2052-21 and A2052-22, c.4630C>T [p.Arg1544Cys]). Another four individuals from three families were compound heterozygous for a truncating and a missense mutation (A3215-21, c.2716C>T [p.Gln906*] and c.4607T>C [p.Leu1536Pro]; F108-21, c.3228+1G>A and c.4607T>C [p.Leu1536Pro]; A3037-21 and A3037-22, c.4925_4928delGAGA [p.Arg1642Lysfs*32] and c.5179T>C [p.Cys1727Arg]). All detected missense residues were highly conserved throughout evolution (Table 1). Most affected individuals exhibited NPHP with progressive renal insufficiency in childhood and reached end-stage renal disease (ESRD) by 20 years of age. Three subjects (A3215-21, A2052-21, and A2052-22) showed thoracic dystrophy with chronic respiratory distress, necessitating intermittent mechanical ventilation (Figure 1A). All three presented with the clinical characteristics of ATD: thoracic dystrophy with a trident acetabular roof and shortening of the long bones (Figure 1 and Table 1). The affected siblings from family A2052, as well as three other individuals (A3037-21, A3037-22, and F108-21), displayed phalangeal cone-shaped epiphysis, a hallmark of MZSDS (Figure 1G), in addition to liver fibrosis and retinal dystrophy. Interestingly, both siblings from family A2052 also exhibited cerebellar vermis hypoplasia, representing an exceedingly rare co-occurrence of ATD, MZSDS, and Joubert syndrome (JBTS [MIM 213300]).²¹ Three of the individuals with MZSDS (A3037-21, A3037-22, and F108-21) also presented with obesity and impaired glucose tolerance, suggesting a phenotypic overlap with Bardet-Biedl syndrome (BBS [MIM 209900]) (Table 1). Mutations in genes most frequently associated with NPHP (*NPHP1–NPHP13*) had been previously excluded in all affected individuals.²²

Table 1. *IFT172* Mutations in 14 Individuals from 12 Families Affected by Skeletal Ciliopathies, ATD and MZSDS

Individual ^a	Ethnic Origin	Nucleotide Mutation ^b	Deduced Protein Alteration	Exon or Intron (Zygosity, Segregation)	Amino Acid Evolutionary Conservation	PolyPhen-2 (HumVar)	Mutation Taster	Parental Consanguinity	Clinical Diagnosis	Skeletal Features	Renal Disease (ESRD)	Other Clinical Features
NPH2218	Hungarian	c.432delA	p.Lys144Asnfs*15	6 (het, p)	-	-	-	no	ATD, JBTS	TD, SS, SLB	NPHP (6 years)	RD, LF, OMA, CVH, ID, obesity
		c.4161G>A ^c	p.Arg1387Serfs*7	38 (het, m)	-	-	-					
A3189-21	Pakistani	c.886C>T ^d	p.Arg296Trp	9 (hom)	<i>D. melanogaster</i>	0.967	DC	yes	MZSDS	SS	NPHP (9 years)	RD, ID, died at 12 years
UCL-87	Turkish	c.1232T>A	p.Ile411Asn	13 (hom) (het, p/m)	<i>D. melanogaster</i>	0.890	DC	yes	ATD	TD, TA, PD (feet)	none (–)	LF, died at 18 months
UCL-107	Turkish	c.1232T>A	p.Ile411Asn	13 (hom)	<i>D. melanogaster</i>	0.890	DC	yes	ATD	TD, TA	none (–)	LF, died at 3 months
NPH2161	French	c.1390_1395del GATATT	p.Asp464_Ile465 del	14 (het)	<i>D. melanogaster</i> and <i>D. rerio</i>	-	-	ND	MZSDS	BD	NPHP (34 years)	RD, cholestasis
		c.5179T>C ^e	p.Cys1727Arg	48 (het)	<i>D. rerio</i>	0.648	DC					
B1	Belgian	c.1671_1672dupAG	p.Val558Glufs*12	16 (het, p)	-	-	-	no	ATD	TD, TA, PSCE, BD, PD	none (–)	RD, ID
		c.5179T>C ^e	p.Cys1727Arg	48 (het, m)	<i>D. rerio</i>	0.648	DC					
SKDP-44.3	British	c.2158delC	p.Arg720Valfs*28	21 (het, m)	-	-	-	no	ATD	TD, TA, SS, BD	mild structural abnormalities	RD, cholestasis, OMA, ID, obesity
		c.5179T>C ^e	p.Cys1727Arg	48 (het, p)	<i>D. rerio</i>	0.648	DC					
A3215-21	South American	c.2716C>T	p.Gln906*	25 (het, m)	-	-	-	no	ATD	TD, SS, GV	NPHP (12 years), RTX (13 years)	ID
		c.4607T>C	p.Leu1536Pro	42 (het, p)	<i>C. reinhardtii</i>	0.807	DC					
F108-21	German	c.3228+1G>A	5' splice site	29 (het, m)	-	-	-	no	MZSDS	PCSE, BD	NPHP (11 years)	RD, LF, IGT, obesity
		c.4607T>C	p.Leu1536Pro	42 (het, p)	<i>C. reinhardtii</i>	0.807	DC					
SKDP-165.3	Singaporean and Malaysian	c.3907C>T	p.Arg1303*	35 (het, p)	-	-	-	no	ATD	TD, TA, PD, SLB	early cystic dysplasia	LF, VSD, hydrocephalus, died by induced abortion
		c.4630C>T	p.Arg1544Cys	42 (het, m)	<i>D. melanogaster</i>	0.991	DC					
A2052-21 and A2052-22	Filipino	c.4630C>T	p.Arg1544Cys	42 (hom) (het, p/m)	<i>D. melanogaster</i>	0.991	DC	yes	ATD, MZSDS, JBTS	TD, TA, PCSE, BD	NPHP (2 years), RTX (4 years)	RD, LF, OMA, CVH, ID
A3037-21 and A3037-22	European American	c.4925_4928del GAGA	p.Arg1642Lysfs*32	46 (het, p)	-	-	-	no	MZSDS	PCSE, BD	NPHP (20 years)	RD, LF, obesity
		c.5179T>C ^e	p.Cys1727Arg	48 (het, m)	<i>D. rerio</i>	0.648	DC					

Abbreviations are as follows: BD, brachydactyly; ESRD, end-stage renal disease; CVH, cerebellar vermis hypoplasia; DC, predicted to be “disease causing”; GV, genu valgum; het, heterozygous; hom, homozygous; ID, intellectual disability; IGT, impaired glucose tolerance; ATD, asphyxiating thoracic dystrophy; JBTS, Joubert syndrome; LF, liver fibrosis; m, maternal; MZSDS, Mainzer-Saldino syndrome; ND, no data; NPHP, nephronophthisis; OMA, ocular motor apraxia; p, paternal; PD, polydactyly; PCSE, phalangeal cone-shaped epiphysis; RD, retinal degeneration; RTX, renal transplantation; SLB, short long bone; SS, short stature; TA, trident acetabulum; TD, thoracic dystrophy (small bell-shaped thorax); and VSD, ventriculoseptal defect.

^aIn sibling cases, clinical information refers to the underlined individual.

^bcDNA mutations are numbered according to human cDNA RefSeq NM_015662.1 (*IFT172*); +1 corresponds to the A of the ATG start translation codon.

^cThis variant abrogates the 3' splice site (Figure S2). It is in 1000 Genomes (its minor allele frequency is not annotated), but not in the National Heart, Lung, and Blood Institute (NHLBI) Exome Sequencing Project Exome Variant Server (EVS).

^dNHLBI EVS (n = 6,503 control subjects): T/T = 0; T/C = 1; C/C = 6,502.

^eNHLBI EVS (n = 6,503 control subjects): C/C = 0; C/T = 1; T/T = 6,502.

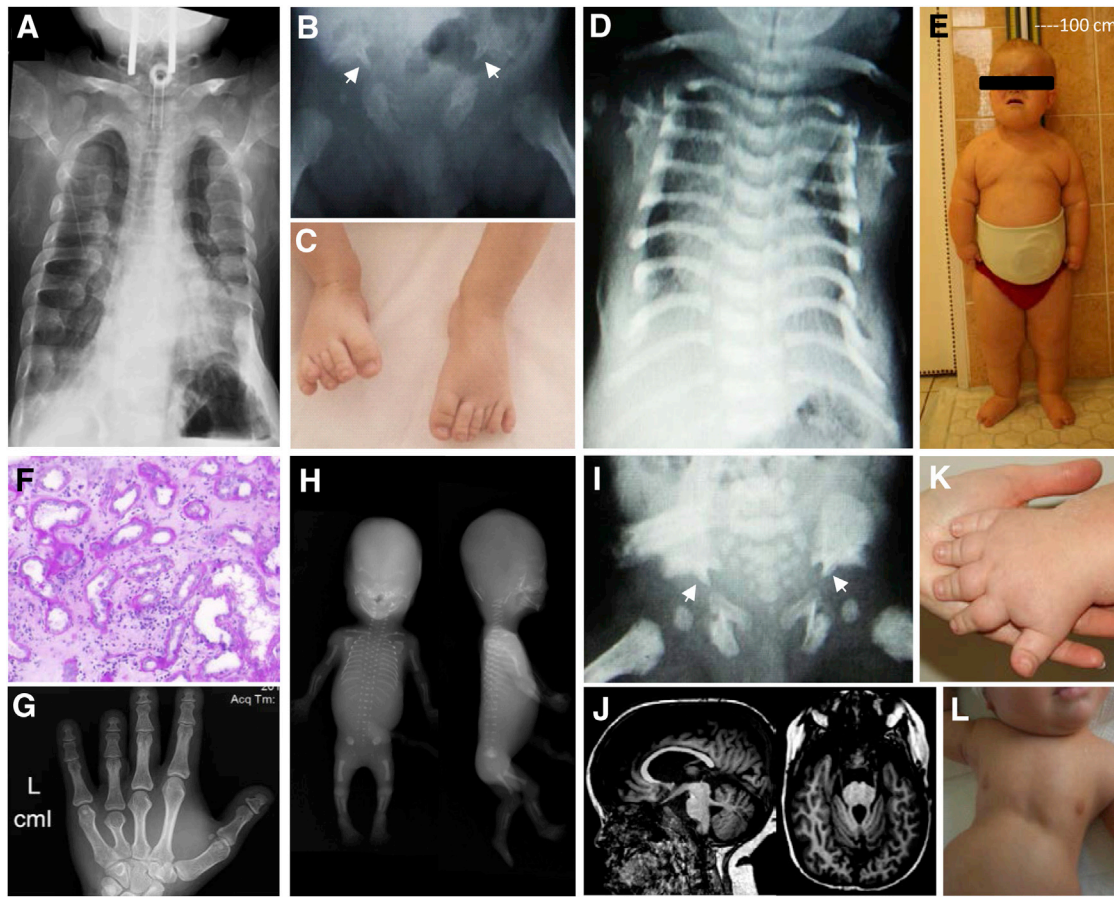

Figure 1. Clinical Characteristics of Individuals with Recessive Mutations in *IFT172*

- (A) A chest X-ray of individual A3215-21 shows a narrowed, bell-shaped thorax and short ribs. Note the tracheostomy for ventilation.
 (B) A hip X-ray of individual UCL-87 demonstrates a trident acetabular roof with spurs (white arrowheads).
 (C) Postaxial polydactyly of the feet in individual UCL-87.
 (D) A chest X-ray of individual UCL-107 shows a narrowed, bell-shaped thorax.
 (E) Obesity and short stature of individual NPH2218 at 10 years of age.
 (F) Renal histology of individual NPH2218 exhibits dilated tubules, disruption of the tubular basement membrane, and extensive interstitial fibrosis.
 (G) A hand X-ray of individual A3037-21 shows brachydactyly with cone-shaped epiphysis of the middle phalanges.
 (H) A babygram of individual SKDP-165.3 shows a turriccephaly-like skull shape, absent nasal bone, postaxial tetramelic hexadactyly, shortened and curved long bones, short ribs, mild platyspondyly, and spur-like projections of the acetabular roof.
 (I) A trident acetabular roof with spurs (white arrowheads) in individual UCL-107.
 (J) Cranial MRI depicts partial agenesis of the cerebellar vermis in individual NPH2218.
 (K) Brachydactyly of individual NPH2218.
 (L) Narrow thorax of individual UCL-107.

Similarly, we conducted bidirectional Sanger sequencing of the coding exons and intron-exon boundaries of all 14 IFT-B-encoding genes in another cohort of 296 individuals with ciliopathies. We thereby identified compound-heterozygous changes in *IFT172*: the previously identified missense mutation c.5179T>C (p.Cys1727Arg) and a frameshifting 2 bp deletion, c.1671_1672dupAG (p.Val558Glufs*12), in a Belgian female with ATD (B1, Table 1 and Figure S1). Notably, her initial symptoms were bilateral postaxial polydactyly of the hands at birth and night blindness at 5 years of age. Subsequent clinical evaluation revealed a mildly hypoplastic left thoracic cage, rhizomelic shortening of the limbs with brachydactyly, short phalanges, and a trident acetabulum. Ultraso-

nography at the time of ascertainment revealed no significant abnormalities in the kidneys, liver, or pancreas.²³

Second, by applying exon-enriched NGS of 1,209 ciliary candidate genes, including those encoding all 14 IFT-B components ("ciliome sequencing"),¹¹ in another 115 individuals with NPHP-RCs, we found two individuals with compound-heterozygous *IFT172* mutations. Individual NPH2218 carried two truncating mutations, a frameshift mutation in exon 6 (c.432delA [p.Lys144Asnfs*15]), and a nucleotide change that affected the first base of exon 38 and thus abrogated the acceptor splice site and led to a truncated protein (c.4161G>A [p.Arg1387Serfs*7]) (Figure S2). This individual exhibited a severe phenotype with shortened long bones, resulting in severe dwarfism,

obesity, brachydactyly, and NPHP with early-onset ESRD (Figures 1E, 1F, and 1K). Additionally, he also presented with liver failure, retinal degeneration, severe intellectual disability, oculomotor apraxia, and partial agenesis of the cerebellar vermis, consistent with JBTS (Figure 1J). In contrast, individual NPH2161 displayed a milder phenotype evoking MZSDS as a result of late-onset retinitis pigmentosa, NPHP with adult-onset ESRD (at 34 years), cholestasis, and short hands. This individual carried a missense allele (c.5179T>C [p.Cys1727Arg], conserved to *D. rerio*) and an in-frame deletion (c.1390_1395delGATATT [p.Asp464_Ile465del], conserved to *D. rerio* and *D. melanogaster*).

Third, WER was independently performed in two separate ATD cohorts, one from the United Kingdom and one from Australia. In the United Kingdom cohort, we performed WER in 56 individuals with the clinical diagnosis of ATD. We thereby identified a homozygous missense mutation in *IFT172* (c.1232T>A [p.Ile411Asn], conserved to *D. melanogaster*) in an individual of consanguineous Turkish descent (UCL-87). Parallel sequencing of 60 more ATD cases with the use of a NGS gene-panel approach revealed the same mutation in a second individual of consanguineous Turkish descent (UCL-107). In addition to showing characteristic ATD features, such as a bell-shaped narrow thorax with short ribs, handlebar clavicles, and a trident acetabulum (Figures 1B, 1D, 1I, and 1L), both individuals displayed hepatosplenomegaly, dilated intrahepatic bile ducts, and liver failure similarly to the previously detected individuals (F108-21, A3037-21, and A2052-21). In contrast to most of the described subjects, UCL-87 additionally presented with postaxial polydactyly of the feet (Figure 1C). Renal disease was not reported in either of them. However, because both individuals died within the first 18 months of life as a result of respiratory (UCL-107)²⁴ or liver (UCL-87) failure, renal involvement could not be completely excluded or might have developed later in life. WER variant analysis was performed as previously described.²⁵ In UCL-87, the above mutation was one out of three remaining homozygous missense variants found in three different genes. Only two variants, the one in *IFT172* and one in *ERCC6*, were located on a long homozygosity stretch corresponding to parental consanguinity.²⁶ *ERCC6* is known to cause Cockayne syndrome type B (MIM 133540), a recessive UV-sensitive nucleotide-excision-repair disorder characterized by neurological and sensory impairment, cachectic dwarfism, and photosensitivity.²⁷ Therefore, considering the individual's phenotype and taking the evolutionary conservation of both missense variants into account, *IFT172* remained the most likely disease-associated candidate (Table S2).

In the Australian cohort, we performed WER in seven individuals with ATD and identified two individuals with compound-heterozygous mutations in *IFT172* (SKDP-165.3 and SKDP-44.3). SKDP-165.3 carried a truncating mutation (c.3907C>T [p.Arg1303*]) and a missense

mutation (c.4630C>T [p.Arg1544Cys], conserved to *D. melanogaster*). SKDP-44.3 carried a single-base frame-shift deletion (c.2158delC [p.Arg720Valfs*28]) and a missense mutation (c.5179T>C [p.Cys1727Arg], conserved to *D. rerio*). Internal WER data of 993 unrelated control individuals did not demonstrate any other person with compound-heterozygous mutations in *IFT172*. An ultrasound scan of SKDP-165.3 at 16 weeks of gestation demonstrated a facial cleft with an absent nasal bone, hydrocephalus, cardiac malformation, tetramelic polydactyly, short long bones, and echogenic kidneys; the pregnancy was terminated at this stage. Postmortem examination demonstrated intrauterine growth restriction, a turriccephaly-like skull shape, upper-lip paramedian cleft extending into the palate, hypoplasia of the nasal bridge and nose, postaxial hexadactyly of all four limbs, hydrocephalus, possible brain heterotopia, a ventriculoseptal defect, bilateral adrenal hypoplasia, prominent hepatic ductal plates, and early renal cystic dysplasia (Table 1). Other skeletal changes included shortened and curved long bones, relatively short ribs, mild platyspondyly, and spur-like projections of the acetabular roof (Figure 1H). ATD was considered the most likely diagnosis. WER was performed as previously described.²⁵ Given parental non-consanguinity, compound heterozygosity was thought the most likely form of inheritance. Seven genes carried two or more novel (absent from public databases) or rare (minor allele frequency < 0.001) nonsynonymous SNPs, small insertions, or exon or splice-site deletions predicted to be damaging.

Two of these genes (*IFT172* and *STXBP5L*) were represented in the cilia proteome and had appropriate familial segregation of variants; however, only *IFT172* had two variants that were in highly conserved regions and had a deleterious effect predicted by PolyPhen-2, SIFT, and MutationTaster. Thus, *IFT172* was considered the most likely candidate (Tables S3 and S4).

SKDP-44.3, the last individual of the Australian cohort, had neonatal respiratory distress. Poor vision was noted from the age of 6 weeks, leading to the diagnosis of retinal dystrophy. Speech was delayed, and brain MRI revealed mild ventriculomegaly. Frequent and severe chest infections led to a skeletal survey, which showed narrowing of the thorax and resulted in a diagnosis of ATD. This individual was also noted to have mild renal structural abnormalities, obesity, marked rhizomelic shortening, and brachydactyly. WER data for SKDP-44.3 was similarly filtered; after Sanger sequencing for appropriate segregation within the family, only *IFT172* remained as a possible candidate gene (Tables S3 and S4).

IFT172 encodes IFT172, a 1,749-residue protein (the largest of all known IFT proteins) containing 9 N-terminal WD-40, 1 LIM, and 14 C-terminal TPR (tetratricopeptide repeat) domains. The detected mutations lead to protein changes in both principal domain structures and have a slight predominance toward the C-terminal end, which neighbors the loci of two extensively studied animal

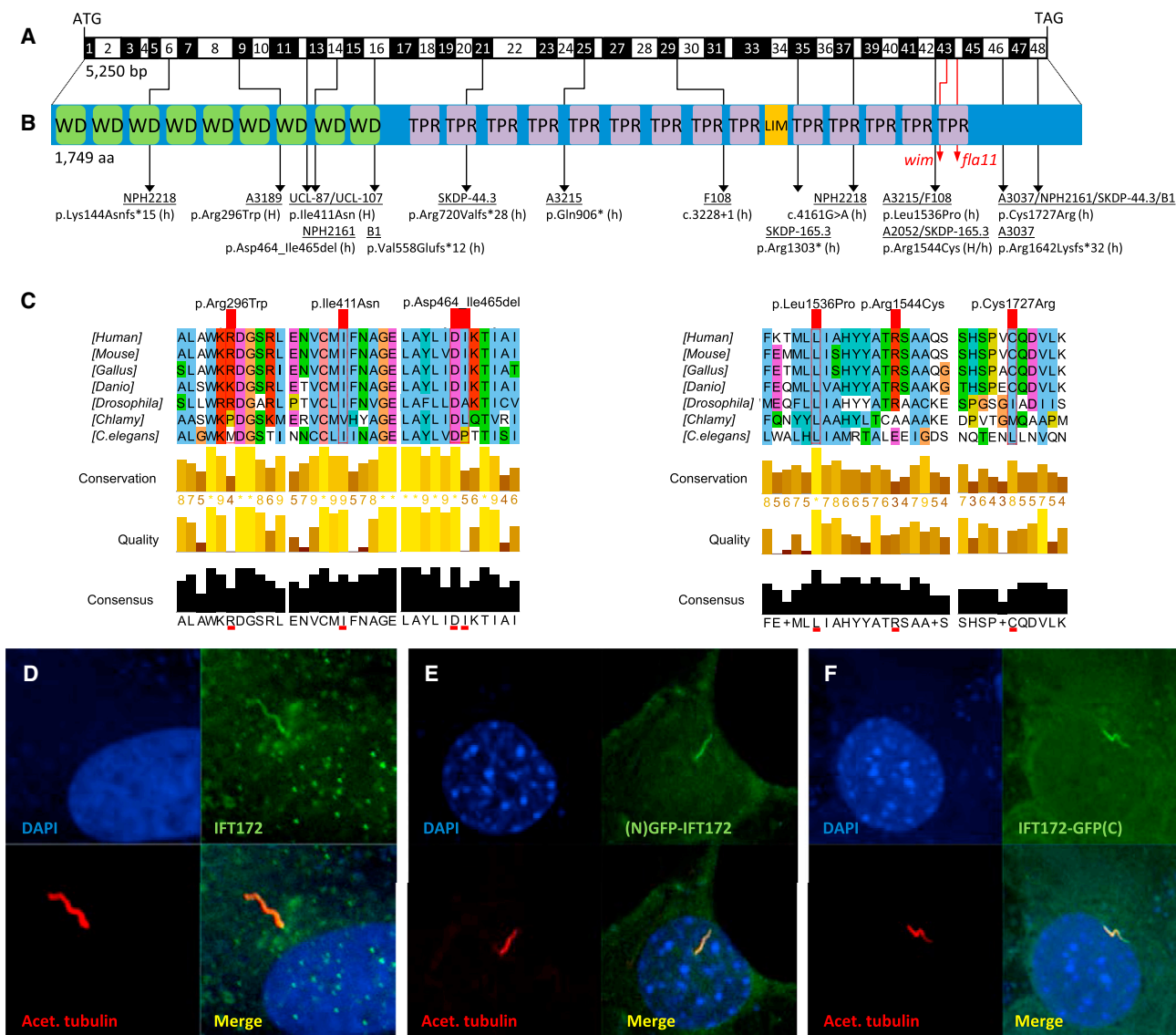

Figure 2. Biallelic *IFT172* Mutations, Deduced Impact at Protein Level, and Subcellular Localization of WT *IFT172*

(A) Exon structure of human *IFT172* cDNA. The positions of the start codon (ATG) and stop codon (TGA) are indicated. (B) Domain structure of IFT172, which contains 9 WD-40 repeats (WD), located N-terminal to 14 tetratricopeptide repeats (TPR) and 1 LIM domain. For the mutations detected, black arrows indicate positions in relation to exons and protein domains. Family numbers are underlined. Abbreviations are as follows: H, homozygous; and h, heterozygous. IFT172 animal mutants *wim* (mouse, p.Leu1564Pro) and *fla11* (*C. reinhardtii*, p.Leu1615Pro) are indicated by red arrows. Note the proximity of the detected missense changes p.Leu1536Pro and p.Arg1544Cys to the *wim* locus at position Leu1564.

(C) A partial protein alignment of IFT172 shows evolutionary conservation of the identified missense changes (p.Arg296Trp, p.Ile411Asn, p.Leu1536Pro, p.Arg1544Cys, and p.Cys1727Arg).

(D) Antibody staining (polyclonal rabbit antibody, Abcam, 1:100) of WT IFT172 in human control fibroblasts shows axonemal and pericentriolar localization in comparison to acetylated tubulin (anti-acetylated alpha tubulin, mouse monoclonal antibody, Abcam, 1:1000). (E and F) Localization of human WT IFT172 constructs, once with an N-terminal GFP tag (E) and once with a C-terminal GFP tag (F), after transfection of a 48 hr serum-starved NIH 3T3 cell line. Immunofluorescence on a confocal microscope (Zeiss, LSM 720) confirmed axonemal localization with enrichment at the ciliary base upon overexpression.

mutants, the wimple mouse (*wim*)¹⁷ and the thermosensitive *Chlamydomonas fla11*²⁸ (Figures 2A and 2B). Interestingly, although both mutants represent missense changes (p.Leu1564Pro for *wim* and p.Leu1615Pro for *fla11*), they result in severe phenotypes and, in the case of *wim*, embryonic lethality.¹⁷

In accordance with previously reported human mutations of genes encoding the IFT-A or IFT-B complex, most

affected individuals carried one highly conserved missense allele in *trans* with a functional null nonsense or frameshift allele (Figures 2B and 2C). Accordingly, the observed phenotypes of the subjects in this study, especially the phenotype of SKDP-165.3, are reminiscent of the hypomorphic *avc1* mouse, which displays shortening of the long bones, preaxial polydactyly, renal dysplasia, atrioventricular septal defect, and hydrocephalus.²⁹ Only NPH2218 carried

two truncating mutations, consequently associated with a severe phenotype of multiple organ involvement, notably malformations of the CNS. However, the homozygous c.1232T>A (p.Ile411Asn) mutation of UCL-87 and UCL-107 was also associated with a severe phenotype and early death. This might be due to the substitution's N-terminal localization, given that the N terminus was recently shown to be necessary for anterograde transport in *Tetrahymena*.³⁰ However, health-care standards in the individuals' respective countries have to be taken into account before a genotype-phenotype correlation can be considered. On the other hand, SKDP-165.3 also demonstrated an extremely severe phenotype; whether this would have been compatible with postnatal life is unknown. This individual carried one earlier truncating mutation and the same C-terminally located missense mutation as did family A2052. In conclusion, even missense mutations can result in a severe phenotype if located within a specific domain structure of crucial protein function, as already demonstrated for *wim* (Figures 2A and 2B).¹⁷

To investigate the subcellular localization of the wild-type (WT) protein, we first performed immunofluorescence in primary human skin fibroblasts of healthy controls. WT IFT172 localized to the axoneme and around the base of the cilium (Figure 2D). Similar to endogenous IFT172, N-terminally and C-terminally tagged constructs localized to the ciliary axoneme upon overexpression (Figures 2E and 2F).

To evaluate the impact of the identified human mutations on ciliogenesis, ciliary morphology, and composition, we examined cultured human fibroblasts from affected individuals A2052-21, NPH2161, and NPH2218 and compared them to those of healthy controls. No significant difference in the number of ciliated cells was observed between mutants and controls. Cilia from mutant fibroblasts were not shortened but unexpectedly appeared longer than those of the controls (Figure 3A). Similarly, we found that cilia from the remaining kidney tubules of individual NPH2218 also appeared longer (Figure S3). We next assessed the ciliary composition in the three human fibroblast cell lines (A2052-21, NPH2161, and NPH2218) and observed a partial loss of the IFT-A protein IFT140 along the cilium, accompanied by an accumulation of IFT140 at the basal body (Figure 3B). Interestingly, we also observed a significant decrease in adenylyl cyclase III (ACIII) staining along the axonemes of all three human fibroblast cell lines (Figure 3C). Reduced ciliary ACIII can result in defective cyclic AMP (cAMP) signaling and consequent reduction of the activity of protein kinase A (PKA), a negative regulator of mammalian Sonic hedgehog signaling. Indeed, we observed an abnormal accumulation of the catalytic subunits of PKA (PKAc) at the base of the cilium in affected individuals' fibroblasts that were treated with the adenylyl cyclase activator forskolin (Figure S4), suggesting altered cAMP-PKA signaling. Together, these results indicate that fibroblasts from affected individuals exhibit an

altered ciliary composition and potentially lead to defects in ciliary trafficking and cilia-mediated signaling.

To recapitulate the human phenotype and investigate defective IFT172 in vivo, we performed zebrafish knock-down with two morpholino oligonucleotides (MOs) targeting the exon 1-intron 1 and intron 1-exon 2 splice sites. Both MOs led to a similar phenotype comparable to that of the previously described *ift172* zebrafish mutants,^{31,32} displaying ventral body-axis curvature, formation of kidney cysts, otolith defects, and hydrocephalus (Figure 4B and Figures S5C and S5E). In addition, morphants exhibited cartilage defects, demonstrated by Alcian-blue staining of the craniofacial skeleton (Figure 4B). Furthermore, upon knock-down of *ift172* in a rhodopsin-GFP transgenic zebrafish line, we were able to visualize the impact on retinal rhodopsin expression. We thereby demonstrated that the level of rhodopsin-GFP was lower in *ift172* morphants than in controls, suggesting retinal degeneration (Figure S5A). Lastly, by scanning electron microscopy of the olfactory placode, we observed ciliogenesis defects, including shortened and truncated cilia, in *ift172* morphants compared to controls (Figure S5B). Ciliogenesis defects with fewer and shorter cilia have been previously described in *ift172* mutant zebrafish embryos,³³ as well as in the *ift172* mouse mutant *wim*.¹⁷ In contrast to these observations, the fibroblasts from the three individuals with *IFT172* mutations were normally ciliated. This discrepancy might be due to the nature of the identified human mutations, each carrying at least one hypomorphic allele that might partially conserve IFT172 function and thus result in an overall milder phenotype.

IFT80, a 777 amino acid protein, shows striking similarities to IFT172. Both proteins are part of the peripheral, non-core, IFT-B complex, feature multiple N-terminal WD-40 domains, and are implicated in individuals with ATD when defective.¹⁶ Therefore, we investigated whether *IFT172* and *IFT80* interact genetically with each other. When comparing the phenotypes of both zebrafish morphants, we observed striking similarities with regard to body-axis curvature, formation of kidney cysts, and pattern of cartilage defects (Figures 4B–4F). Moreover, the combined injection of subphenotypic doses of both *ift80* (1.5 ng) and *ift172* (1.5 ng) MOs resulted in the same phenotype as did injection of a full dose (3 ng) of each MO alone, indicating genetic interaction (Figures 4B–4F and Figures S5C and S5G).

In summary, we have identified mutations in *IFT172* as an additional cause of ATD and MZSDS in humans. In contrast to "classical" ATD, which is due to mutated *IFT80* and *DYNC2H1* and which typically manifests without any extraskeletal symptoms,^{16,34} ATD in these subjects with mutations in *IFT172* is characterized by a complex phenotype and is frequently associated with extraskeletal involvement, notably NPHP, liver fibrosis, retinal degeneration, obesity, and rarely, cerebellar vermis hypoplasia (in A2052-21, A2052-22, and NPH2218). None of the previously identified genes associated with

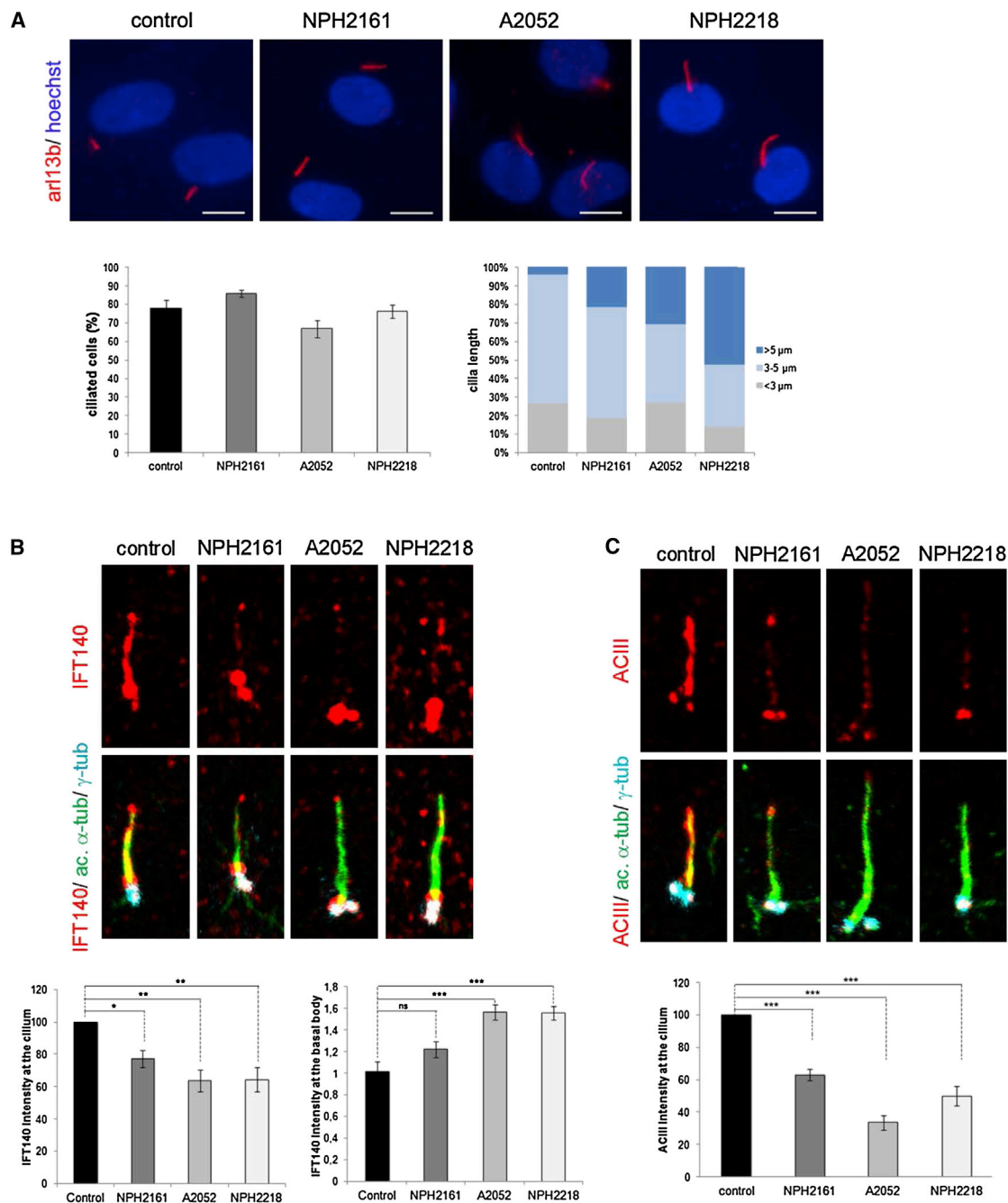

Figure 3. Alteration of Ciliogenesis and Ciliary Composition in Human Mutant Fibroblasts

Control and mutant fibroblasts from individuals NPH2161, A2052-21, and NPH2218 were starved for 48 hr for inducing ciliogenesis and were fixed with MeOH.

(A) Staining of ARL13B (polyclonal rabbit antibody, Proteintech; 1:400), quantification of ciliated cells, and measurement of cilia length with the use of Lucia G on Nikon DXM 1200 Software. Compared to controls, mutant fibroblasts displayed elongated cilia. The scale bar represents 10 μ m.

(B) Staining of acetylated-tubulin (mouse monoclonal antibody, Sigma Aldrich; 1:10,000), γ -tubulin (goat polyclonal antibody, Santa Cruz; 1:200), and IFT140 (polyclonal rabbit antibody, Proteintech; 1:100) showed a decrease in ciliary and an increase in basal body IFT140 staining intensity in mutant fibroblasts compared to controls.

(C) Staining of adenyl cyclase III (ACIII, rabbit polyclonal antibody, Santa Cruz; 1:100) showed a decrease in ciliary ACIII-staining intensity in mutant fibroblasts compared to controls.

Images in (B) and (C) were recorded with a Leica SP8 confocal microscope and analyzed with ImageJ. All graphs show the mean \pm SEM of at least three independent experiments. "ns" stands for not significant. * p < 0.05, ** p < 0.01, and *** p < 0.001 were calculated via Dunn's Multiple Comparison Test after the analysis of variance ANOVA test.

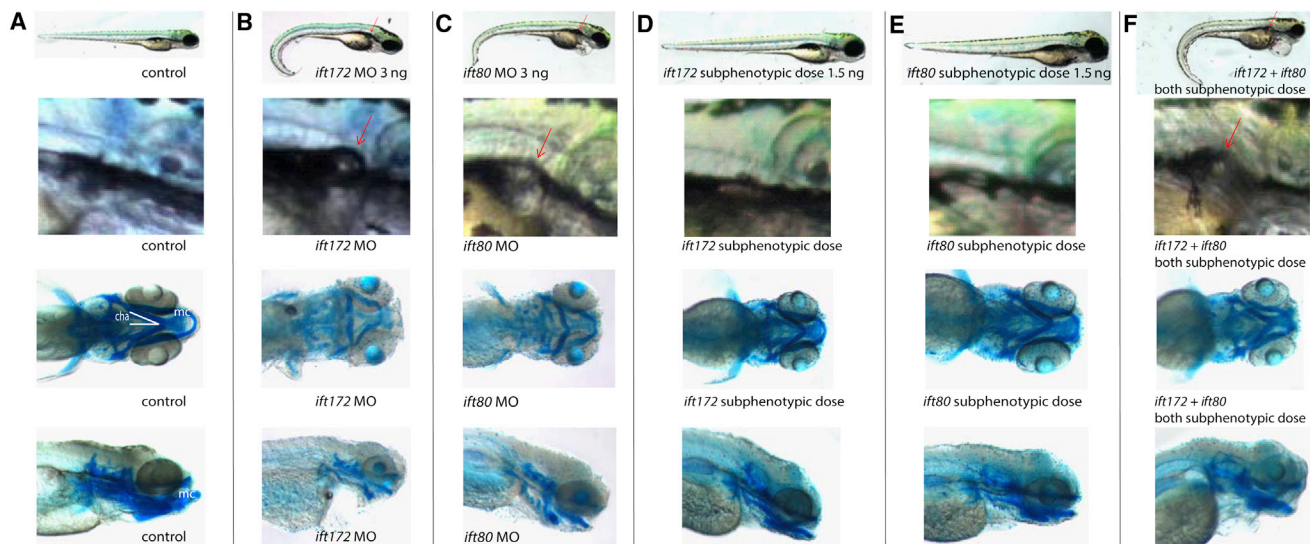

Figure 4. Knockdown of *ift172* and *ift80* and Genetic Epistasis between *ift172* and *ift80* in Zebrafish

(A–C) When compared to the control (A), both *ift172* (B) and *ift80* (C) morphants displayed similar ciliopathy phenotypes, including ventral body-axis curvature (first row), formation of renal cysts (red arrows, second row), and cartilage defects with hypoplasia of the Meckel's cartilage (mc) and widening of ceratohyal angle (cha), as shown by Alcian-blue staining (third and fourth row).

(D–E) Zebrafish injected with subphenotypic doses of either *ift172* (D) or *ift80* (E) MO appeared no different than the control (A).

(F) Similar to a full dose of each MO alone, combined injection of subphenotypic doses of *ift172* MO and subphenotypic doses of *ift80* MO resulted in body-axis curvature, formation of renal cysts, and cartilage defects.

ATD or MZSDS have been implicated in CNS dysplasia, underlying the special role of IFT172 in mammalian brain development as demonstrated by another *ift172*-null mouse model (*slb*).³⁵ Because of the significant overlap between the phenotypic features and other forms of NPHP-RC, we introduce the alias “NPHP17” for IFT172. The most similar phenotype, however, results from recessive mutations in *IFT140* (MIM 266920), encoding one of six IFT-A subunits. Defective IFT140 is a frequent cause of MZSDS and ATD with multiple extraskeletal involvements, including NPHP, retinal degeneration, and liver anomalies.^{11,36} Consistently, IFT172 is the only IFT-B protein shown to interact with IFT140 in a series of pull-down experiments in mice.³⁷ In that context, we have demonstrated here that mutations in *IFT172* lead to partial delocalization of IFT140 in fibroblasts of affected individuals, suggesting the necessity of functional IFT172 for sufficient IFT140 to enter the cilium. Taken together with the *Chlamydomonas* and *Tetrahymena* data on the importance of IFT172 for the transition from anterograde to retrograde transport and for the turnaround at the flagellar tip,^{28,30} our data strengthen the hypothesis that IFT172 is indeed involved in an interaction between the two subcomplexes, IFT-A and IFT-B. By characterization of *IFT172* as an additional gene associated with ATD and as the second gene identified to be associated with MZSDS in humans,^{11,36} we link a subset of peripheral IFT-B proteins, consisting of IFT172 and IFT80, to a phenotype that was also described in individuals with mutations in genes encoding IFT-A proteins. We hereby provide a further piece to the puzzle of correlating protein complexes to certain clinical phenotypes.

The BBSome was the first protein complex whose members were defined as defective in a distinct ciliopathy phenotype, BBS.³⁸ Similarly, the majority of NPHP- and JBTS-related proteins were mapped to four distinct protein modules located around the ciliary transition zone.³⁹ IFT-A has only recently been linked to a variety of human ciliopathies that specifically involve skeletal dysplasia. We have now shown that defects in the second IFT-B component, IFT172, also result in a well-defined group of ciliopathies with skeletal involvement. We therefore hypothesize that complete or partial loss of function of other IFT-B members might equally either lead to a bone-related disorder or turn out to be embryonically lethal.

Supplemental Data

Supplemental Data include Supplemental Acknowledgments, five figures, and four tables and can be found with this article online at <http://www.cell.com/AJHG>.

Acknowledgments

We are grateful to all individuals with nephronophthisis-related ciliopathies, asphyxiating thoracic dystrophy, and Mainzer-Saldino syndrome and their family members for their participation. We further thank the investigators of the UK10K Consortium (www.uk10k.org) and the FORGE Canada Consortium, as well as the following funding agencies that supported this work: the Howard Hughes Medical Institute, the National Institutes of Health, the Agence Nationale de la Recherche, the Fondation pour la Recherche Médicale, the Institut National de la Santé et de la Recherche Médicale, the Imagine Institute, the Wellcome Trust, the Dutch Kidney Foundation, the European Community,

the Royal Children's Hospital Brisbane Foundation, the Newlife Foundation for Disabled Children UK, and the Action Medical Research UK. Detailed Supplemental Acknowledgments can be found in the [Supplemental Data](#).

Received: July 29, 2013

Revised: September 6, 2013

Accepted: September 24, 2013

Published: October 17, 2013

Web Resources

The URLs for data presented herein are as follows:

1000 Genomes, <http://www.1000genomes.org/>
 BEAGLE 3.3.2, http://faculty.washington.edu/browning/beagle/beagle_3.3.2_31Oct11.pdf
 CASAVA, http://www.illumina.com/software/genome_analyzer_software.ilmn
 CiliaProteome, <http://www.ciliaproteome.org>
 Complete Genomics, <http://www.completegenomics.com/public-data/>
 Condel, <http://bg.upf.edu/condel/home>
 dbSNP, <http://www.ncbi.nlm.nih.gov/projects/SNP/>
 Family-based Exome Variants Analysis (FEVA), www.exome.info
 GATK, <http://www.broadinstitute.org/gatk>
 hapFaba (Bioconductor), <http://www.bioconductor.org/packages/2.11/bioc/html/hapFaba.html>
 Human Gene Mutation Database (HGMD) Professional, <http://www.biobase-international.com/product/hgmd>
 The Human Protein Atlas, <http://www.proteinatlas.org/>
 HomozygosityMapper, <http://www.homozygositymapper.org/HomozygosityMapper/>
 MutationTaster, <http://www.mutationtaster.org/>
 NHLBI Exome Sequencing Project (ESP) Exome Variant Server, <http://evs.gs.washington.edu/EVS/>
 Novoalign, <http://www.novocraft.com/main/page.php?s=novoalign>
 Online Mendelian Inheritance in Man (OMIM), <http://www.omim.org/>
 Picard, <http://picard.sourceforge.net>
 PolyPhen-2, <http://genetics.bwh.harvard.edu/pph2/>
 SeattleSeq Annotation 137, <http://snp.gs.washington.edu/SeattleSeqAnnotation137/>
 SIFT, <http://sift.jcvi.org/>
 UCSC Human Genome Browser, <http://genome.ucsc.edu/>
 UK10K project, <http://www.uk10k.org>
 UniProt, <http://www.uniprot.org/uniprot/>

References

- Baker, K., and Beales, P.L. (2009). Making sense of cilia in disease: the human ciliopathies. *Am. J. Med. Genet. C. Semin. Med. Genet.* 151C, 281–295.
- Hildebrandt, F., Benzing, T., and Katsanis, N. (2011). Ciliopathies. *N. Engl. J. Med.* 364, 1533–1543.
- Badano, J.L., Mitsuma, N., Beales, P.L., and Katsanis, N. (2006). The ciliopathies: an emerging class of human genetic disorders. *Annu. Rev. Genomics Hum. Genet.* 7, 125–148.
- Huber, C., and Cormier-Daire, V. (2012). Ciliary disorder of the skeleton. *Am. J. Med. Genet. C. Semin. Med. Genet.* 160C, 165–174.
- Czarnecki, P.G., and Shah, J.V. (2012). The ciliary transition zone: from morphology and molecules to medicine. *Trends Cell Biol.* 22, 201–210.
- Arts, H.H., Bongers, E.M.H.F., Mans, D.A., van Beersum, S.E.C., Oud, M.M., Bolat, E., Spruijt, L., Cornelissen, E.A.M., Schuurs-Hoeijmakers, J.H.M., de Leeuw, N., et al. (2011). C14ORF179 encoding IFT43 is mutated in Sensenbrenner syndrome. *J. Med. Genet.* 48, 390–395.
- Walczak-Sztulpa, J., Eggenschwiler, J., Osborn, D., Brown, D.A., Emma, F., Klingenberg, C., Hennekam, R.C., Torre, G., Garshasbi, M., Tzschach, A., et al. (2010). Cranioectodermal Dysplasia, Sensenbrenner syndrome, is a ciliopathy caused by mutations in the IFT122 gene. *Am. J. Hum. Genet.* 86, 949–956.
- Gilissen, C., Arts, H.H., Hoischen, A., Spruijt, L., Mans, D.A., Arts, P., van Lier, B., Stehouwer, M., van Reeuwijk, J., Kant, S.G., et al. (2010). Exome sequencing identifies WDR35 variants involved in Sensenbrenner syndrome. *Am. J. Hum. Genet.* 87, 418–423.
- Bredrup, C., Saunier, S., Oud, M.M., Fiskerstrand, T., Hoischen, A., Brackman, D., Leh, S.M., Midtbø, M., Filhol, E., Bole-Feysot, C., et al. (2011). Ciliopathies with skeletal anomalies and renal insufficiency due to mutations in the IFT-A gene WDR19. *Am. J. Hum. Genet.* 89, 634–643.
- Davis, E.E., Zhang, Q., Liu, Q., Diplas, B.H., Davey, L.M., Hartley, J., Stoetzel, C., Szymanska, K., Ramaswami, G., Logan, C.V., et al.; NISC Comparative Sequencing Program. (2011). TTC21B contributes both causal and modifying alleles across the ciliopathy spectrum. *Nat. Genet.* 43, 189–196.
- Perrault, I., Saunier, S., Hanein, S., Filhol, E., Bizet, A.A., Collins, F., Salih, M.A., Gerber, S., Delphin, N., Bigot, K., et al. (2012). Mainzer-Saldino syndrome is a ciliopathy caused by IFT140 mutations. *Am. J. Hum. Genet.* 90, 864–870.
- Dagoneau, N., Goulet, M., Genevieve, D., Sznajer, Y., Martinovic, J., Smithson, S., Huber, C., Baujat, G., Flori, E., Tecco, L., et al. (2009). DYNC2H1 mutations cause asphyxiating thoracic dystrophy and short rib-polydactyly syndrome, type III. *Am. J. Hum. Genet.* 84, 706–711.
- Thiel, C., Kessler, K., Giessler, A., Dimmler, A., Shalev, S.A., von der Haar, S., Zenker, M., Zahnleiter, D., Stöss, H., Beinder, E., et al. (2011). NEK1 mutations cause short-rib polydactyly syndrome type majewski. *Am. J. Hum. Genet.* 88, 106–114.
- Ruiz-Perez, V.L., Ide, S.E., Strom, T.M., Lorenz, B., Wilson, D., Woods, K., King, L., Francomano, C., Freisinger, P., Spranger, S., et al. (2000). Mutations in a new gene in Ellis-van Creveld syndrome and Weyers acrodermal dysostosis. *Nat. Genet.* 24, 283–286.
- Ruiz-Perez, V.L., Tompson, S.W., Blair, H.J., Espinoza-Valdez, C., Lapunzina, P., Silva, E.O., Hamel, B., Gibbs, J.L., Young, I.D., Wright, M.J., and Goodship, J.A. (2003). Mutations in two nonhomologous genes in a head-to-head configuration cause Ellis-van Creveld syndrome. *Am. J. Hum. Genet.* 72, 728–732.
- Beales, P.L., Bland, E., Tobin, J.L., Bacchelli, C., Tuysuz, B., Hill, J., Rix, S., Pearson, C.G., Kai, M., Hartley, J., et al. (2007). IFT80, which encodes a conserved intraflagellar transport protein, is mutated in Jeune asphyxiating thoracic dystrophy. *Nat. Genet.* 39, 727–729.
- Huangfu, D., Liu, A., Rakeman, A.S., Murcia, N.S., Niswander, L., and Anderson, K.V. (2003). Hedgehog signalling in the mouse requires intraflagellar transport proteins. *Nature* 426, 83–87.

18. Murcia, N.S., Richards, W.G., Yoder, B.K., Mucenski, M.L., Dunlap, J.R., and Woychik, R.P. (2000). The Oak Ridge Polycystic Kidney (orpk) disease gene is required for left-right axis determination. *Development* 127, 2347–2355.
19. Chaki, M., Hoefele, J., Allen, S.J., Ramaswami, G., Janssen, S., Bergmann, C., Heckenlively, J.R., Otto, E.A., and Hildebrandt, F. (2011). Genotype-phenotype correlation in 440 patients with NPHP-related ciliopathies. *Kidney Int.* 80, 1239–1245.
20. Halbritter, J., Diaz, K., Chaki, M., Porath, J.D., Tarrier, B., Fu, C., Innis, J.L., Allen, S.J., Lyons, R.H., Stefanidis, C.J., et al. (2012). High-throughput mutation analysis in patients with a nephronophthisis-associated ciliopathy applying multiplexed barcoded array-based PCR amplification and next-generation sequencing. *J. Med. Genet.* 49, 756–767.
21. Lehman, A.M., Eydoux, P., Doherty, D., Glass, I.A., Chitayat, D., Chung, B.Y.H., Langlois, S., Yong, S.L., Lowry, R.B., Hildebrandt, F., and Trnka, P. (2010). Co-occurrence of Joubert syndrome and Jeune asphyxiating thoracic dystrophy. *Am. J. Med. Genet. A.* 152A, 1411–1419.
22. Halbritter, J., Porath, J.D., Diaz, K.A., Braun, D.A., Kohl, S., Chaki, M., Allen, S.J., Soliman, N.A., Hildebrandt, F., and Otto, E.A.; GPN Study Group. (2013). Identification of 99 novel mutations in a worldwide cohort of 1,056 patients with a nephronophthisis-related ciliopathy. *Hum. Genet.* 132, 865–884.
23. Casteels, I., Demandt, E., and Legius, E. (2000). Visual loss as the presenting sign of Jeune syndrome. *Eur. J. Paediatr. Neurol.* 4, 243–247.
24. Tüysüz, B., Barış, S., Aksoy, F., Madazlı, R., Ungür, S., and Sever, L. (2009). Clinical variability of asphyxiating thoracic dystrophy (Jeune) syndrome: Evaluation and classification of 13 patients. *Am. J. Med. Genet. A.* 149A, 1727–1733.
25. McInerney-Leo, A.M., Schmidts, M., Cortés, C.R., Leo, P.J., Gener, B., Courtney, A.D., Gardiner, B., Harris, J.A., Lu, Y., Marshall, M., et al.; UK10K Consortium. (2013). Short-Rib Polydactyly and Jeune Syndromes Are Caused by Mutations in WDR60. *Am. J. Hum. Genet.* 93, 515–523.
26. Hildebrandt, F., Heeringa, S.F., Rüschenhoff, F., Attanasio, M., Nürnberg, G., Becker, C., Seelow, D., Huebner, N., Chernin, G., Vlangos, C.N., et al. (2009). A systematic approach to mapping recessive disease genes in individuals from outbred populations. *PLoS Genet.* 5, e1000353.
27. Troelstra, C., van Gool, A., de Wit, J., Vermeulen, W., Bootsma, D., and Hoeijmakers, J.H.J. (1992). ERCC6, a member of a subfamily of putative helicases, is involved in Cockayne's syndrome and preferential repair of active genes. *Cell* 71, 939–953.
28. Pedersen, L.B., Miller, M.S., Geimer, S., Leitch, J.M., Rosenbaum, J.L., and Cole, D.G. (2005). Chlamydomonas IFT172 is encoded by FLA11, interacts with CrEB1, and regulates IFT at the flagellar tip. *Curr. Biol.* 15, 262–266.
29. Friedland-Little, J.M., Hoffmann, A.D., Ocbina, P.J.R., Peterson, M.A., Bosman, J.D., Chen, Y., Cheng, S.Y., Anderson, K.V., and Moskowitz, I.P. (2011). A novel murine allele of Intraflagellar Transport Protein 172 causes a syndrome including VACTERL-like features with hydrocephalus. *Hum. Mol. Genet.* 20, 3725–3737.
30. Tsao, C.-C., and Gorovsky, M.A. (2008). Different effects of Tetrahymena IFT172 domains on anterograde and retrograde intraflagellar transport. *Mol. Biol. Cell* 19, 1450–1461.
31. Sun, Z., Amsterdam, A., Pazour, G.J., Cole, D.G., Miller, M.S., and Hopkins, N. (2004). A genetic screen in zebrafish identifies cilia genes as a principal cause of cystic kidney. *Development* 131, 4085–4093.
32. Sukumaran, S., and Perkins, B.D. (2009). Early defects in photoreceptor outer segment morphogenesis in zebrafish *ift57*, *ift88* and *ift172* Intraflagellar Transport mutants. *Vision Res.* 49, 479–489.
33. Lunt, S.C., Haynes, T., and Perkins, B.D. (2009). Zebrafish *ift57*, *ift88*, and *ift172* intraflagellar transport mutants disrupt cilia but do not affect hedgehog signaling. *Dev. Dyn.* 238, 1744–1759.
34. Schmidts, M., Arts, H.H., Bongers, E.M.H.F., Yap, Z., Oud, M.M., Antony, D., Duijkers, L., Emes, R.D., Stalker, J., Yntema, J.-B.L., et al.; UK10K. (2013). Exome sequencing identifies DYNC2H1 mutations as a common cause of asphyxiating thoracic dystrophy (Jeune syndrome) without major polydactyly, renal or retinal involvement. *J. Med. Genet.* 50, 309–323.
35. Gorivodsky, M., Mukhopadhyay, M., Wilsch-Braeuninger, M., Phillips, M., Teufel, A., Kim, C., Malik, N., Huttner, W., and Westphal, H. (2009). Intraflagellar transport protein 172 is essential for primary cilia formation and plays a vital role in patterning the mammalian brain. *Dev. Biol.* 325, 24–32.
36. Schmidts, M., Frank, V., Eisenberger, T., Al Turki, S., Bizet, A.A., Antony, D., Rix, S., Decker, C., Bachmann, N., Bald, M., et al. (2013). Combined NGS approaches identify mutations in the intraflagellar transport gene IFT140 in skeletal ciliopathies with early progressive kidney Disease. *Hum. Mutat.* 34, 714–724.
37. Follit, J.A., Xu, F., Keady, B.T., and Pazour, G.J. (2009). Characterization of mouse IFT complex B. *Cell Motil. Cytoskeleton* 66, 457–468.
38. Nachury, M.V., Loktev, A.V., Zhang, Q., Westlake, C.J., Peränen, J., Merdes, A., Slusarski, D.C., Scheller, R.H., Bazan, J.F., Sheffield, V.C., and Jackson, P.K. (2007). A core complex of BBS proteins cooperates with the GTPase Rab8 to promote ciliary membrane biogenesis. *Cell* 129, 1201–1213.
39. Sang, L., Miller, J.J., Corbit, K.C., Giles, R.H., Brauer, M.J., Otto, E.A., Baye, L.M., Wen, X., Scales, S.J., Kwong, M., et al. (2011). Mapping the NPHP-JBTS-MKS protein network reveals ciliopathy disease genes and pathways. *Cell* 145, 513–528.