



THE UNIVERSITY *of* EDINBURGH

## Edinburgh Research Explorer

### **Cholangiocarcinoma arising after biliary-enteric drainage procedures for benign disease**

**Citation for published version:**

Bettschart, V, Clayton, RAE, Parks, RW, Garden, OJ & Bellamy, COC 2002, 'Cholangiocarcinoma arising after biliary-enteric drainage procedures for benign disease', *Gut*, vol. 51, no. 1, pp. 128-9.  
<https://doi.org/10.1136/gut.51.1.128>

**Digital Object Identifier (DOI):**

[10.1136/gut.51.1.128](https://doi.org/10.1136/gut.51.1.128)

**Link:**

[Link to publication record in Edinburgh Research Explorer](#)

**Document Version:**

Publisher's PDF, also known as Version of record

**Published In:**

Gut

**Publisher Rights Statement:**

© Copyright 2002 by Gut

**General rights**

Copyright for the publications made accessible via the Edinburgh Research Explorer is retained by the author(s) and / or other copyright owners and it is a condition of accessing these publications that users recognise and abide by the legal requirements associated with these rights.

**Take down policy**

The University of Edinburgh has made every reasonable effort to ensure that Edinburgh Research Explorer content complies with UK legislation. If you believe that the public display of this file breaches copyright please contact [openaccess@ed.ac.uk](mailto:openaccess@ed.ac.uk) providing details, and we will remove access to the work immediately and investigate your claim.



# Gut file



## Cholangiocarcinoma arising after biliary-enteric drainage procedures for benign disease

### BACKGROUND

Although choledochoduodenostomy was widely performed for choledocholithiasis in the 1960s and 1970s, Roux-en-Y hepaticojejunostomy is currently the preferred biliary-enteric anastomosis for benign and malignant disease and is generally considered a low risk procedure, aside from the potential for cholangitis.

### AIMS

We report three cases referred over a 12 month period in which cholangiocarcinoma developed after previous biliary-enteric anastomosis, and review the literature to determine the likelihood of an association.

### PATIENTS

#### Case No 1

A 51 year old female developed obstructive jaundice 26 years after choledochoduodenostomy for a biliary stricture after iatrogenic bile duct injury. Endoscopic retrograde cholangiopancreatography (ERCP) showed neoplastic infiltration at the level of the anastomosis, biopsy of which revealed cholangiocarcinoma (fig 1). Percutaneous transhepatic cholangiography (PTC) demonstrated diffuse biliary strictures and biliary endoprostheses were inserted. Death occurred two months later.

#### Case No 2

A 73 year old female presented with obstructive jaundice 39 years after

biliary-enteric anastomosis for iatrogenic bile duct injury. Computed tomography scanning and PTC revealed cirrhosis and focal strictures of the biliary confluence and common bile duct, which were stented. The patient died two weeks later. Autopsy confirmed cirrhosis and multifocal cholangiocarcinoma.

#### Case No 3

A 72 year old male renal allograft recipient developed obstructive jaundice 15 years after choledochoduodenostomy for choledocholithiasis. ERCP and PTC demonstrated hilar stenosis and biopsy confirmed cholangiocarcinoma. A palliative surgical bypass was undertaken. The patient died four months after diagnosis.

### DISCUSSION

The occurrence of cholangiocarcinoma many years following surgical biliary-enteric bypass may be coincidental but it raises the possibility of an aetiological link. An alarming incidence of cholangiocarcinoma among a cohort 1003 patients has recently been reported,<sup>1</sup> while another study reported a 7.4% incidence of cholangiocarcinoma after sphincteroplasty.<sup>2</sup> Twelve other cases of cholangiocarcinoma occurring late (average 20 years) after biliary-enteric drainage have also been reported.<sup>3–9</sup> Mean survival was 3.3 months. This dismal outcome may be due to the multifocal nature of the tumours, supporting the hypothesis of toxic carcinogenesis affecting the biliary epithelium, causing a field change.

As for choledochal cysts where there is an abnormal pancreaticocholedochal junction, an activated mixture of pancreatic secretions and bile may contain cytotoxic components, and may result in chronic inflammation.<sup>10–11</sup> Bacterial infection is a further factor contributing to the chronic irritation of the mucosa. All three patients in this report demonstrated the known association between choledochoduodenostomy and cholangitis.<sup>12</sup> This strong relationship is supported in two previous reports.<sup>1,2</sup> Mucosal changes have been documented in humans late after choledochoduodenostomy,<sup>13</sup> and in two animal models biliary drainage procedures have induced premalignant or malignant changes to the biliary epithelium.<sup>14–15</sup>

It remains to be verified whether the recent epidemiological data which have shown a steady increase in the incidence of cholangiocarcinoma in England and Wales since the early 1980s<sup>16</sup> corresponds to the popularity of choledochoduodenostomy two decades previously.

### CONCLUSION

Experimental, clinical, and epidemiological data are available to support the hypothesis of a link between cholangiocarcinoma and biliary drainage procedures. We believe that the evidence is strong enough to prompt a reappraisal of policies regarding these procedures.

**V Bettschart, R A E Clayton, R W Parks, O J Garden,**

Department of Clinical and Surgical Sciences (Surgery), University of Edinburgh and Scottish Liver Transplant Unit, Royal Infirmary of Edinburgh, Edinburgh, UK

**C O C Bellamy,**

Department of Pathology, University of Edinburgh and Scottish Liver Transplant Unit, Royal Infirmary of Edinburgh, Edinburgh, UK

Correspondence to: V Bettschart, Department Surgery, University Of Edinburgh, Royal Infirmary of Edinburgh, Lauriston Place, Edinburgh EH3 9YW, UK; V.Bettschart@ed.ac.uk

### ACKNOWLEDGEMENT

V Bettschart was supported by the "Sicpa Foundation" and the "Fondation du 450<sup>ème</sup> Anniversaire de l'Université de Lausanne".

### REFERENCES

- 1 **Tocchi A, Mazzoni G, Liotta G, et al.** Late development of bile duct cancer in patients who had biliary-enteric drainage for benign disease: a follow-up study of more than 1,000 patients. *Ann Surg* 2001;**234**:210–14.
- 2 **Hakamada K, Sasaki M, Endoh M, et al.** Late development of bile duct cancer after sphincteroplasty: a ten- to twenty-two-year follow-up study. *Surgery* 1997;**121**:488–92.
- 3 **Shields HM.** Occurrence of an adenocarcinoma at the choledochenteric anastomosis 14 years after pancreatoduodenectomy for benign disease. *Gastroenterology* 1977;**72**:322–4.
- 4 **Haratake J, Horie A, Takeda N.** (Cancer of the intra-pancreatic common bile duct observed 9 years after choledochojunostomy). *Gan No Rinsho* 1983;**29**:1367–70.
- 5 **Leborgne J, Heloury Y, Lavignolle A, et al.** (Cancer of the bile ducts above the anastomosis following choledochoduodenal anastomosis for common bile duct lithiasis. 2 cases). *Ann Chir* 1984;**38**:369–73.
- 6 **Herba MJ, Casola G, Bret PM, et al.** Cholangiocarcinoma as a late complication of choledochenteric anastomoses. *AJR Am J Roentgenol* 1986;**147**:513–15.



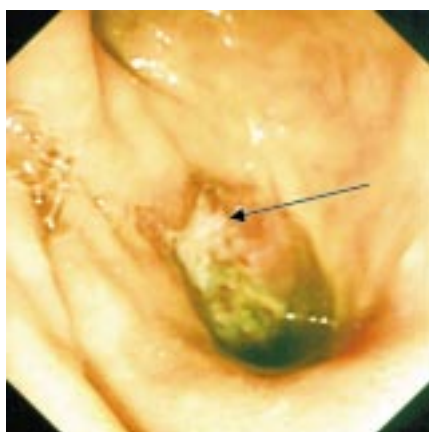

**Figure 1** Adenocarcinoma (arrow) on the biliary side of a choledochoduodenal anastomosis, as seen at endoscopic retrograde cholangiopancreatography.

- 7 **Perez RL**, Gabarrell OA, Vinas SJ, *et al*. (Biliary tract cancer following bilioenteric anastomosis). *Rev Esp Enferm Dig* 1994;**86**:853–5.
- 8 **Schumacher G**, Bechstein WO, Kling N, *et al*. (Bile duct carcinoma in an adenoma in the anastomotic area after hepaticojejunostomy—a case report). *Z Gastroenterol* 1997;**35**:1081–6.
- 9 **Strong RW**. Late bile duct cancer complicating biliary-enteric anastomosis for benign disease. *Am J Surg* 1999;**177**:472–4.
- 10 **Kobayashi S**, Asano T, Yamasaki M, *et al*. Risk of bile duct carcinogenesis after excision of extrahepatic bile ducts in pancreaticobiliary maljunction. *Surgery* 1999;**126**:939–44.
- 11 **Shimada K**, Yanagisawa J, Nakayama F. Increased lysophosphatidylcholine and pancreatic enzyme content in bile of patients with anomalous pancreaticobiliary ductal junction. *Hepatology* 1991;**13**:438–44.
- 12 **Madden JL**, Chun JY, Kandalaft S, *et al*. Choledochoduodenostomy: an unjustly maligned surgical procedure? *Am J Surg* 1970;**119**:45–54.
- 13 **Eleftheriadis E**, Tzioufa V, Kotzampassi K, *et al*. Common bile-duct mucosa in choledochoduodenostomy patients—histological and histochemical study. *HPB Surg* 1988;**1**:15–20.
- 14 **Kurumado K**, Nagai T, Kondo Y, *et al*. Long-term observations on morphological changes of choledochal epithelium after choledochoduodenostomy in rats. *Dig Dis Sci* 1994;**39**:809–20.
- 15 **Tajima Y**, Eto T, Tsunoda T, *et al*. Induction of extrahepatic biliary carcinoma by N-nitrosobis(2-oxopropyl)amine in hamsters given cholecystoduodenostomy with dissection of the common duct. *Jpn J Cancer Res* 1994;**85**:780–8.
- 16 **Taylor-Robinson SD**, Toledano MB, Arora S, *et al*. Increase in mortality rates from intrahepatic cholangiocarcinoma in England and Wales 1968–1998. *Gut* 2001;**48**:816–20.

## What's in the next issue

### Future content

See which articles have just been accepted for publication and preview the table of contents for the next issue a month before it is published

[www.gutjnl.com](http://www.gutjnl.com)